# Protective Effect of Camel Milk Against Aspirin Induced Oxidative Stress in Male Albino Rats MOHAMMED TALAT ABBAS

Department of Clinical Laboratory Science, College of Pharmacy, Kerbala, Iraq

Key words: Aspirin, Camil milk, Oxidative stress, Rats.

(Received :May 2014, Accept : Jun 2014)

#### **Abstract:**

The aim of this study is to evaluate the protective effect of camil milk on aspirin-induced oxidative stress in the liver of male albino rats. The current study included 24 male rats, which were divided into 4 groups, each group included 6 rats: group 1 as a control group, Group 2 was given aspirin at 100 mg/kg /day, orally via gavage ,Group 3 was given camil milk orally via gavage at 1 mL/kg/day and group 4 were given aspirin at 100 mg/kg/day and (after 3 hours) camil milk at 1 mL/kg/day, orally via gavage for 30 days. The results show significantly increase in serum aspartate aminotransferase and alanine aminotransferase activity, which is associated with histopathological damage of the liver. Aspirin increased oxidative stress through the increase in malodialdehyde level and decrease in superoxide dismutase , catalase and glutathione peroxidase enzymes. This modulation of the biological parameter histological damage is significantly neutralized by the administration of the camil milk. From which we can conduct that administer of the camil milk reduce the toxicity and damage caused by the aspirin.

الاثر الحافظ لحليب الجمل على الجهد المؤكسد الناتج من الاسبرين في ذكور الجرذان

محمد طلعت عباس قسم العلوم المختبرية السريرية, كلية الصيدلة, جامعة كربلاء مفتاح الكلمات: الاسبرين, حليب الجمل الجهد المؤكسد, الجرذان.

الملخص:

الهدف من الدراسة هي تقييم استخدام حليب الجمل لمعالجة جهد الاكسدة الناتج من استخدام الاسبرين. في هذه التجربة تم استخدام 24 جرذا وقسمت الى اربع مجاميع كل مجموعة ضمت 6 جرذا. المجموعة الاولى كانت المجموعة الضابطة المجموعة الثانية كانت مجموعة الاسبرين في هذه المجموعة اعطيت للجرذان عقار الاسبرين عن طريق الفم بواسطة الانبوب المعوي بتركيز 100ملغم/كغم يوميا والمجموعة الثالثة كانت مجموعة حليب الجمل في هذه المجموعة اعطيت للجرذان حليب الجمل عن طريق الفم بواسطة الانبوب المعوي بتركيز 1ملم/كغم يوميا اما المجموعة اعطيت للجرذان حليب الجمل عن طريق الفم بواسطة الانبوب المعوي الاسبرين بتركيز 200/ملغم/كغم يوميا بالاضافة الى ذلك وبعد ثلاث ساعات من تجريع الجرذان بعقار الاسبرين بركيز 1ملم/كغم يوميا اما المجموعة الرابعة كانت مجموعة الاسبرين+ حليب الجمل هذه المجموعة استقبلت وما الاسبرين بتركيز و100/ملغم/كغم يوميا بالاضافة الى ذلك وبعد ثلاث ساعات من تجريع الجرذان بعقار الاسبرين مرعت بحليب الجمل وبتركيز 1 ملم/كغم يوميا عن طريق الفم وبواسطة الانبوب المعوي ولمدة ثلاثون بوما اظهرت النتائج زيادة معنوية في فعالية مصل الالنين امينوتر اسفيريز و اسبارتيت تر انسفيريز و هذه الزيادة متزامنة مع التلف في معمارية خلايا الكبد. الاسبرين يزيد من الجهد المؤكسد في الجرذان من خلال زيادة مستوى المالونديهايد والنقصان في فعالية النزيميات السوبر اوكسايد, الكاتاليزوالكلوتاثيون بيروكسيديز و هذا الاختلاف في هذه التحاليل الحيوية عدلت باستخدام حليب الجمل بصورة معنوية.من خلال النتائج التي تم النوسل مستوى المالونديهايد والنقصان في فعالية الزيميات السوبر اوكسايد, الكاتاليزوالكلوتاثيون بيروكسيديز و هذا الاختلاف في هذه التحاليل الحيوية عدلت باستخدام حليب الجمل بصورة معنوية.من خلال النتائج التي تم التوصل مستوى المالونديهايد والنقصان في فعالية الزيميات السوبر اوكسايد, الكاتاليزوالكلوتاثيون بيروكسيديز و هذا الاختلاف في هذه التحاليل الحيوية عدلت باستخدام حليب الجمل بصورة معنوية.من خلال النتائج التي تم التوصل الاختلاف في هذه التحاليل الحيوية عدلت باستخدام حليب الجمل بصورة معنوية.من خلال النتائج التي تم الوصل

### **Introduction:**

Liver is the most important organ. It is a key organ regulating homeostasis within the body by various functions, such as metabolism, secretion, storage and detoxification. Liver injury caused by toxic chemicals and certain drugs has been recognized as a toxicological problem. Hepatotoxicity is one of very common aliment resulting into serious debilities ranging from severe metabolic disorders to even mortality. Most of the hepatotoxic chemicals damage liver cells mainly by inducing lipid peroxidation and other oxidative damages (1-4).

Aspirin is the most popular name of a salicylate ester of acetic acid. It has been used as one of the most famous, cheap, easily available and widely used non steroidal anti inflammatory drug (5,6). Aspirin is used as anti-inflammatory, antiplatelets, analgesic and antipyretic (6). Long-term therapeutic administration of aspirin is associated with hepatotoxicity (7,8). Aspirin affects antioxidant system by shifting the equilibrium between oxidants and antioxidants in favor of oxidants causing hepatic damages (5).

Milk plays a important role in human's nutrition for the wonderful cause that they are excellent source of various nutrients. Milk diet has been suggested in the management of many diseases (9). Camel milks reported to have antioxidant property ,this is due to contain high concentration of vitamins  $A,B_2,C$  and E and is very rich in magnesium and other trace elements, these vitamins act as antioxidants and have been found to be useful in preventing toxicant – induced tissue injury and was found to be effective in various models of oxidative stress. It is prevents oxidative injury and cell damage by several mechanisms, including scavenging free radicals and inhibiting lipid peroxidation (10,11). In addition to that camil milks have antibacterial , antiviral activity (which may be due to higher concentration of lactoferrin in camel's milk) (12,13).And anti-diabetic activity, (which may be due to insulin like activity content).The camel milk has been used as drug against , tuberculosis, autoimmune diseases ,asthma and antitoxic effect (14-20). Few studies have investigated the protective effect of camel milk against oxidative

stress in rats. For this reason, the aim of this study is to investigate the protective effects of camel's milk against aspirin -induced oxidative stress in rats by biochemical assaying and histopathology of liver tissues.

# Materials and methods:

All chemicals used in this study were purchased from Sigma Chemical Co. (St. Louis, MO, USA).Rats were treated with aspirin (100 mg/kg/day orally) via gavage for 30 days (21). Camel milk samples were collected daily early in the morning from a herd of camels, return to kerbala university, college of veterinary medicine. Milk was collected from camels by hand milking.The samples were collected in sterile screw bottles and kept in cool boxes until transported to the laboratory.Camil milk was given orally by intra gastric tube at a dose of (1mL/kg) as described (20).

The experimental protocols were conducted with the approval of the Animal Research Committee of Kerbala University, kerbala, Iraq. The study included 24 male albino rats, each weighing about 230 g. The animals were divided into 4 groups, each consisting of 6 members.

Group 1. Animals of this group were considered as controls (without any drugs).

**Group 2**. Animals of this group were given aspirin via gavage at a dose level of 100 mg/kg body weight, every day for 30 days.

**Group 3**. Animals of this group were given camil milk via gavage at a dose level of 1mL/kg body weight, every day for 30 days.

**Group 4**. Animals of this group were given aspirin at a dose level of 100mg/kg body weight plus (after 3 hours) camil milk at a dose level of 1mL/kg body weight via gavage every day for 30 days.

After 24 hours from the last treatment, blood were drawn from all rats by heart pincher method to determination of the biochemical tests, after that the rats were sacrificed the liver was removed immediately, washed with ice-cold 0.15 M phosphate buffer saline pH 7.4, a portion of ten percent of liver was homogenate with 1.15% KCl, the mixture centrifuged at 14000 rpm for 15 min and supernatant was used for measuring the parameters. liver is collected for assay the malondialdehyde (MDA) concentration and the activity of enzymatic antioxidant system in the tissue, and for histopathological study.

#### **Biochemical analysis:**

Serum alanine aminotrasferase (ALT) and aspartate aminotransferase (AST) activities were estimated according to Reitman and Frankel methods (22). Tissue protein levels were measured according to the method used by Lowry et al (23). Tissue MDA assays were performed according to the guidelines of Ohkawa et al (24).MDA is a product of lipid peroxidation that reacts with thiobarbituric acid (TBA) under acidic conditions at 95 °C, forming a pink complex that absorbs at 532 nm. 1,1,3,3-Tetraethoxypropane was used as the standard. The results are expressed as nmol/g tissue. Superoxide dismutase (SOD) activity was measured according to the method of Winterbourn (25). It is based on the ability of superoxide dismutase to inhibit the reduction of nitroblutetrazolum(NBT) by superoxide, absorbances were monitored at wave length 560 nm. Tissue catalase was assayed according to the method of Beers and Sizer (26).Catalase (CAT) catalyses the decomposition of hydrogen peroxide  $(H_2O_2)$  to water and oxygen. The enzyme activity was followed by the decreasing in absorbance at 240 nm at 15 second intervals. Tissue glutathione peroxidase was assayed according to the method of Leopold Flone etal (27). Oxidized glutathione formed during glutathione peroxidase reaction is instantly and continuously reduced by an excess of glutathione reductase activity for a constant level of glutathione. The concomitant oxidization of NADPH is monitored spectrophotometrically at 340 nm.

### Histological procedure

Small portion of liver tissue were fixed in 10% formalin, dehydrate in graded alcohol and embedded in paraffin wax, sectioned at 5  $\mu$ m thickness and stained with hematoxylin and eosin for light microscopic examination (28).

# Statistical analysis:

The statistical analysis was performed using SigmaPlot version 11. Differences among groups were determined by one-way analysis of variance (ANOVA) followed by Fisher's LSD test. All results are presented as means  $\pm$  SD and significance is accepted at *P* < 0.05 (29).

### **Results:**

As shown in table 1, there was a significant increase in the activity of ALT and AST in animal groups treated with aspirin as compared to control groups. However Co-administration of camil milk will decrease the rise in serum ALT and AST.

Table 1: The levels of serum AST and ALT in control, Aspirin inducedhepatic damage , Camil milk treated, Aspirin induced hepatic damage andCamil milk treated hepatic damage groups rats.

Groups	AST (U/ml)	ALT (U/ml)
Control	76.80 ±7.93	24.41 ± 2.78
Aspirin	219.13 ± 22.64*	78.46 ± 7.99*
Camil milk	75.83 ± 8.22	23.21 ± 3.09
Aspirin+Camil milk	77.13 ± 9.93	25.28 ± 5.31

Values are expressed as mean ± SD for six animals in each group. \*Level of significance p < 0.05. AST = Aspartate transaminase, ALT = Alanine transaminase

Aspirin caused significant increases in the MDA level of liver when compared to the control group. This rise in MDA was decreased by camil milk. In the liver tissues the enzymatic antioxidant activity shows that in the aspirin treated rats there was a significant decrease in the activity of SOD, CAT and G-P<sub>X</sub> enzymes as compared to control group. However, oral administration of camil milk 1mL/kg/day for 30 days significantly decreased these anti-inflammatory drugs-induced adverse effects and maintained the rats at near normal status (Table 2).

Groups	MDA(nmol/g)	SOD(U/mg)	CAT(U/mg)	$G-P_X(\mu \text{ mol/g})$
Control	21.13±13.98	11.44±2.01	0.90±0.23	3.13±0.49
Aspirin	201.6 ± 12.05*	3.2 ± 0.48*	0.26±0.08*	0.61±0.17*
Camil milk	117.68±14.12	11.65±1.88	1.04±0.42	4.37±1.11
Aspirin+Camil milk	123.38±13.12	10.65±1.67	0.86±0.12	3.12±1.10

 Table 2: Show the MDA and antioxidant enzymes parameters in hepatic tissue.

Values are expressed as mean  $\pm$  SD for six animals in each group. \*Level of significance p < 0.05.

Animals treated with aspirin (100 mg/kg orally) for 30 days showed necrosis, and fatty degeneration in liver (Figure 2). This effect was relatively decreased in animals co-administrated with camil milk (Figure 4). However histopathological changes were not observed on animals treated with camil milk when compared with the control group (Figure 3).

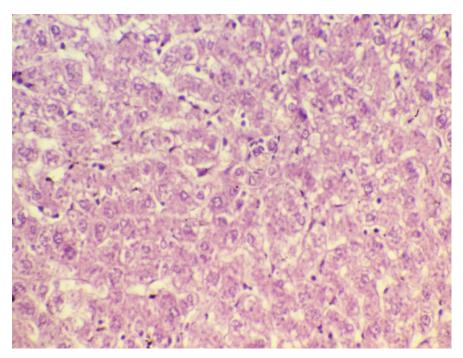

Figure (1): Control rat liver ; normal architecture of liver.

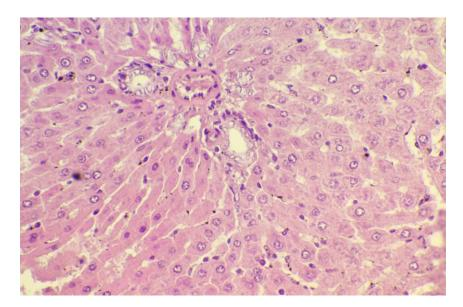

Figure (2): Aspirin treated rat liver; severe cellular infiltrations ,degenerative changes of hepatic cells with cell necrosis and disarrangement of normal hepatic cells.

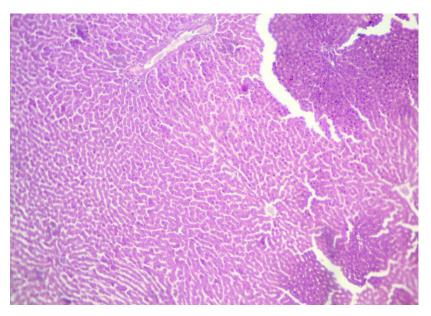

Figure:(3): Liver section from rat treated with camil milk showing normal morphology.

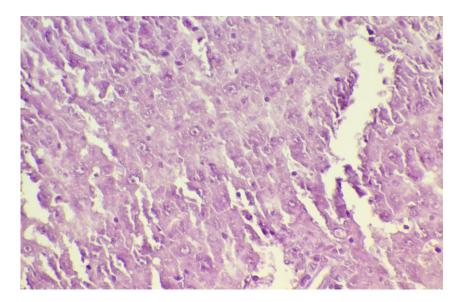

Figure (4): Aspirin + camil milk treated rat Liver ; near normal appearance of hepatocytes ( less cellular infiltrations and degenerative changes of hepatic cells with cell necrosis).

### **Discussion:**

Liver is a versatile organ of the body that regulates internal chemical environment, and it is target for toxicity because of its role in clearing and metabolizing chemicals through the process called detoxification (2,30-32).Drug induced liver disorders occurred frequently can be life threatening and mimic all forms of liver diseases (2,33).Aspirin being a drug capable of causing liver disorders if overdoses are consumed.

In the present study the damage of liver due to aspirin was confirmed by elevated levels of biochemical parameters like AST, ALT, total cholesterol and serum triglycerides. This is due to the hepatic cells possess a variety of metabolic activities & contain a host of enzymes. Serum glutamat pyruvate transaminase (SGPT),Serum glutamate:oxaloacetate transaminase (SGOT) found in higher concentration in cytoplasm & SGPT particularly in mitochondria. In liver injury the transport function of hepatocytes is disturbed, resulting in the leakage of plasma membrane (2,34), thereby causing leakage of such enzymes leading to the increased serum levels of them. And this result are in agreement with several studies (21,35-37).However ,the elevated levels of enzymes are decreased to near normal levels after 30 days treatment of camil milk indicates that it offered protection by preserving the structural integrity of the hepatocellular membrane against aspirin.

The increase in serum biochemical parameters were well directly correlated with the hepatic histological damage. The main causative factor of tissue damage is lipid peroxidation which is motivated by the reactive oxygen species (ROS) formation, and this process is associated with the formation of malodialdehyde (MDA) because it is the by-product of lipid peroxidation (38-41).

Aspirin treatment causes significant increase in the level of MDA as compared to control group. This increase in MDA level may be due to the association with a lose

of balance between prooxidation and antioxidation, energy depletion and accelerated aging in the target organs such as heart, kidney and brain (20,42). And these results are agree with Shyamal (34) have showed that aspirin administration increases lipid peroxidation in the rat tissues. However, adminstration of camil milk along with aspirin caused significant decrease in MDA levels suggested the protective effects of camil milk. The protective effect of camel milk against aspirin-induced oxidative stress in the rat is due to its antioxidant properties ,it was found to contain high concentrations of vitamins E,C,B2,C and A and is very rich in magnesium and other trace elements, these vitamins act as antioxidants and have been found to be useful in preventing toxicant-induced tissue injury (20,43,44). Magnesium protects the cell against damage from oxyradicals and helps in the absorption and metabolism of vitamins B,C and E, which play a large role in cell protection from free radicals by functioning as antioxidants (20,43-45).

The enzymatic antioxidant defense system, which includes SOD and CAT, helps protect cells from oxidative injuries (44,46).SOD catalyzes the rapid removal of superoxide radicals (44,47).Generating  $H_2O_2$ , which is eliminated by catalases (44,46) these enzymes are present in the peroxisomes of nearly all aerobic cells.CAT protects the cell from toxic effects of hydrogen peroxide by catalyzing its decomposition into molecular oxygen and water without the production of free radicals (44,48).

In the present study showed a significant decrease in SOD and CAT activity in liver tissues treated with aspirin. The inhibition of SOD and CAT activity during aspirin liver damage may be due to the increased generation of reactive oxygen radicals, which can create on oxidative stress in the cells. This results agree with others (36). On the other hand, there was a significant increase in SOD and CAT activities in liver tissues treated with camil milk. It has been reported that administration of camil milk significantly decreased lipid peroxidation and increased endogenous antioxidants, such as SOD and CAT (43,44).Our study shows that treatment with camil milk improved the activities of SOD and CAT in rat tissues. This improvement may have resulted from camil milk provided a significant recovery in the level of ROS in aspirin exposed animals in blood and tissues.

In the present study the above parameters analyzed, it was concluded that camil milk has significant hepatoprotective activity against aspirin induced oxidative stress in rat.

### **Reference:**

1.Hepatproteactive and Antioxidant activities of Fruit Pulp of Limonia acidissima Linn. International Journal of Health Research. 2(4):361-367.(2009)

2.N. Kanchanaa. Mohamed Sadiq . Hepatoprotective effect of *Plumbago Zeylanica* on paracetamol induced liver toxicity in rats. International Journal of Pharmacy and Pharmaceutical Sciences. 3, Is (1), (2011).

3.Patel RK, Patel MM, Patel MP, Kanzaria NR, Vaghela KR, Patel NJ. Hepatoprotective activity of *Moringa oleifera* Lam. Fruit on

isolated rat hepatocytes. Phcog mag .4:118-23,(2008).

4.Anitapal, Bhaskar banerjee, Tanushree banerjee, Manisha Masih, and Kailash pal. Hepatoprotective activity of *Chenopodium Album Lbumlinn*.Plant against paracetamol induced hepatic injury in rats. International Journal of Pharmacy and Pharmaceutical Sciences.3:(3), (2011).

5.O. Erdem, A. Aydın, A. Sayal, A. Cemal, V. Kesik, and A. E. Kurekc, i, "In vivo investigation of efficiency and preventive role of selenium and zinc on aspirin

induced impairment on antioxidant system, hepatic and renal toxicity," Toxicology Letters, 164, 131, (2006).

6. Adnan S, Janabi Al, Ahmad M, Izohyri A, Fouad K and Rubayai, Pharmacological effects of low dose of aspirin on corpus luteum functions in mature cycling female mice, Institute of the Embryo Research and Infertility Treatment; 10 (2),150-162,(2005).

7.Gilman EA, Langman MJ, Cheng KK and Lancashire RJ, Effect of antiinflammatory drugs on overall risk of common cancer: case-control study in general practice research database, BMJ; 320, 1642-1646,(2000).

8. Luigi DL, Laura G, Francesco R, Carlo B, and Domenico C, Aspirin, exercise and pituitary hormones, Official Journal of the American College of Sports Medicine; 2029-2035,(2001).

9.Kergoat, M., C. Gespach, G. Rosselin and B. Portha, Evaluation of in Vivo Insulin Action and Glucose Metabolism in Milk-Fed Rats. Bioscience Reports, 12: 273-280,(1992)

10Yousef, M.I. Aluminum-induced changes in hematobiochemical parameters, lipid peroxidation and enzyme activities of male rabbits: protective role of ascorbic acid. Toxicol., 199: 47-57,(2004).

11. Althnaian <sup>•</sup> Protective Effect of Camel Milk Against Carbon Tetrachloride Hepatotoxicity in Rats. Global Veterinaria 9 (5): 564-570, (2012).

12. El-Agamy, E.I., R. Ruppanner, A. Ismail, C.P. Champagne and R. Assaf. Antibacterial and Antiviral Activity of Camel Milk Protective Proteins. Journal of Dairy Research, 59: 169-75,(1992).

13. El-ouardy, K., I. Mohamed, M.P.C. Lorenzo, F.B. Paula, S.S. Nadia and A. Jamal. Antimicrobial Activities of the Bacteriocin-like Substances Produced by Lactic Acid Bacteria Isolated from Moroccan Dromedary Milk. African Journal of Biotechnology, 10: 10447-10455,(2011).

14. Yagil, R., O. Zagorski, C. Van Creveld and A. Saran. Science and Camel Milk Production. Chameaux et Dromadaire, Animaux Laitiers (Congress, Mauritania), Ed. Saint Marin, G. Expansion Scientifique Francais, Paris, 75-89 Part A: 75-89,(1994).

15.Rao, M.B., R.C. Gupta and N.N. Dastur. Camel milk and milk products. Ind. J. Dairy Sci, 23: 71-78,(1970).

16. El-Agamy, S.I., R. Ruppanner, A. Ismail, C.P. Champagne and R.J. Assaf, 1992. Antibacterial and Antiviral activity of camel milk protective proteins. J. Dairy Res., 59: 169-175,(1992).

17. Al-Hashem, F., 2009. Camel milk protects against aluminium chloride-induced toxicity in the liver and kidney of white albino rats. Am. J. Biochem. Biotechnol., 5: 98-108,(2009).

18. Dallak, M. Camel's Milk Protects Against Cadmium Chloride-Induced Hypocromic Microcytic Anemia and Oxidative Stress in Red Blood Cells of White Albino Rats. Am. J. Pharmacol. Toxicol., 4: 134-141,(2009).

19. Afifi, M.E.M., 2010. Effect of Camel's Milk on Cisplatin-Induced Nephrotoxicity in Swiss Albino Mice. Am. J. Biochem. Biotechnol., 6: 141-147,(2010).

20. Al-Fartosi, K.G., A. Majid, A.M. Auda and M.H. Hussein, 2012. The Role of Camel's Milk against Some Oxidant-Antioxidant Markers of Male Rats Treated With CCl . Int. J. Res. Pharmaceut. Biomed. Sci., 3: 385-389,(2012).

21. Nehajain , Renushri vastava, Arunkrag huwanshi and Vinoyk Shrivastava. Aspirin induced changes in serum ACP, ALP, GOT, GPT, Bilirubin and creatinine

correlation with histopathological changes in liver and kidney of female albino rat .International Journel of applied pharmaceutics. 4, (3), (2012).

22. Reitman S and Frankel S. A colorimetric method for the determination of serum glutamic oxaloacetic and glutamic pyruvic transaminase. Am J Clin.28:56-63,(1957).

23. Lowry OH, Rosebrough NJ, Farr AL, Randall RJ. Protein measurements with the folin phenol reagent. The Journal of Biological Chemistry . 193: 265-75,(1951).

24. Ohkawa H, Ohishi N, Yagi K. Assay for lipid peroxides in animal tissues by thiobarbituric acid reaction. Analytical Biochemistry . 95: 351-8,(1979).

25. Worthington. V. Worthington Enzyme Manual, Lakewood, New Jersey.5,20-21,(1975).

26. Beers R.F. Jrand I.W. Sizer. Journal of Biological Chemistry. 195:133-140,(1952).

27. Flohéand L. Günzler W.A.. Methods in enzymology.105:114-120,(1984).

28.N.A. Begum, Z.F. Dewan, N. Nahar, and M.I.R. Mamun. Bangladesh Journal of Pharmacology. 1:16-20 (2006).

29. Kasim Sakran Abass, "Experimental Measurements for the Effect of Dilution Procedure in Blood Esterases as Animals Biomarker for Exposure to OP Compounds," BioMed Research International,1-13(2014).

30. Arshed Iqbal Dar, R. C. Saxena and S. K. BansalAssessment of hepatoprotective activity of fruit pulp of Feronia limonia (Linn.) against paracetamol induced hepatotoxicity in albino rats. J. Nat. Prod. Plant Resour. 2 (2):226-233,(2012).

31.K. Prabu, N. Kanchana and A. Mohamed Sadiq. Hepatoprotective effect of *Eclipta alba* on paracetamol induced liver toxicity in rats. J. Microbiol. Biotech. Res. 1 (3): 75-79,(2011).

32. Larrey D. Drug induced liver disease. J Hepatol.32:77-88,(2003).

33. Watkins PB, Seef LB. Drug induced liver injury: Summary of a single topic research committee. Hepatology.43:618-31,(2006).

34. Rajesh MG & Latha MS. Journal of Ethnopharmacology, 91, 99-104,(2004).

35.Fatih Polat and TarJkDal. Investigating the Effect of Aspirin on Mercury Toxicity. Journal of Ecosystems. Article ID 737059, 6 pages,(2013).

36.Shyamal K. Das, Chandan Roy. The Protective Role of Aegle Marmelos on Aspirin–Induced Gastro-Duodenal Ulceration in Albino Rat Model: A Possible Involvement of Antioxidants. 18, (3) (2012).

37. Oyedeji K.O., Bolarinwa A.F., Adeyemo C.O. Effect Of Aspirin on Haematological and Plasma Biochemical Parameters in Male Albino Rats. Journal of Dental and Medical Sciences 3, (5), 80-83,(2013).

38.Mohammed Mustafa Hashim Zayni. Protective Effect of *Terfezia claveryi* Extract on Gentamicin-Induced oxidative stress in Rats. Kerbala Journal of Pharmaceutical Sciences. No. 4,(2012).

39. J. Gutteridge. Clinical chemistry. 41:1819-1828 (1995).

40. J.R. Requena, M.X. Fu, M.U. Ahmed, A.J. Jenkins, T.J. Lyons, and S.R. Thorpe. Nephrology Dialysis Transplantation. 11:48-53 (1996).

41. C. Richter. Chemistry and physics of lipids. 44:175 (1987).

42.Romero-Alvira D and Roche E. High blood pressure ,oxygen and radicals, and antioxidants.Med –Hyphothesis.46(4):414,(1996).

43.Yousef MI. Aluminum-induced changes in hematobiochemical parameters, lipid peroxidation and enzyme activities of male rabbits: Protective role of ascorbic acid. Toxicology.199:47-57,(2004).

44.Fahaid H.AL-HASHEM.Camils Alleviates Oxidative Stress and Lipid Peroxidation Induced by Chronic Aluminum Chloride Exposure in Rats Tests.American Journel of Applied Sciences 6(11):1868-1875,(2009).

45.Barbagallo M. Effects of vitamin E and glutathione on glucose metabolism: Role of magnesim. Hypertension.34:1002-1006,(1999).

46.Fraga, C.G., P.I.Oteiza, M.S.Golub, M.E.Gershwin and C.L.Keen.Effects of aluminum treated on brain lipid peroxidation.Toxicol.Lett., 51:213-219,(1990).

47.Sepe,A.,S.Costatini,L.Ciaralli,M.Ciprotti and R.GIORDAN.Evaluation of aluminum concentration in samples of chocolate and beverages by electrothermal atomic absorbtion spectrometry.Food Addit.Contam.,18:788-796,(2001).

48.Katyal,R.,B.Desigan,C.p.Sodhi and S.Ojha.Oral aluminium administration and oxidative injury.Biol.Tarce Elem.Res.,57:125-130,(1997).