A Prospective Study of Gestational Trophoblastic Disease in Al-Mosul City

Zhraa Abd-Alkader Taboo

ABSTRACT:

BACKGROUND:

Gestational trophoblastic tumors comprise a wide spectrum of neoplastic disorders that arise from placental trophoblastic epithelium after abnormal fertilization which is characterized by trophoblastic hyperplasia and overgrowth of placental villi. There are several histologically distinct types of gestational trophoblastic diseases GTD: hydatiform mole (complete or partial), persistant/invasive gestational trophoblastic neoplasia (GTN), choriocarcinoma and placenta site trophoblastic tumors.

OBJECTIVE:

Of the present study is to determine the incidence, clinical presentation and some of its relevant factors among women admitted to Al-Batool Hospital in Mosul-Iraq.

METHODS:

The study was conducted in Al-Batool Hospital, Department of Gynecology and Obstetrics, Iraq, Mosul city, from April 2009 to January 2011 as prospective study 9500 patients were analyzed regarding their history, clinical examination, investigations, risk factor.

RESULTS:

During the analysis, the peak incidence of age is between 21 - 25 years (31.2%). The most common clinical presentation bleeding per vaginal (100%). The peak incidence of the disease is with para two (36%). Complete hydatidiform mole forming (80%). Partial hydatidiform mole forming (18.4%). Invasive mole forming (1.6%). The mean level of B-hCGin partial mole before evacuation is between 3000-4000 mIU/ml. the mean level of B-hCG in complete mole before evacuation is between 7000-10000 mIU/ml.

CONCLUSION:

Frequency of GTD was higher compared to national and international studies. The disease was common in young ages, low para and grand multiparous women. Hydatidiform mole was the commonest type of trophoblastic disease in these patients. Most common presenting complaint was bleeding per vagina followed by pain in lower abdomen. It appears that the ultrasound is moderately sensitive in the diagnosis of hydatiform mole pregnancy **KEYWORDS**: gestational trophoblastic disease, hydatidiform mole.

INTRODUCTION:

Gestational trophoblastic disease (GTD) is one of several related disorders of fertilization. From histological point of view, it is specified by disorders of chorionic villi including trophoblastic proliferation and villous stromal swelling. GTD consists of a group of related tumors including complete and partial mole, placental site trophoblastic tumor choriocarcinoma which are inclined in to local invasion and metastasis. (1) A study done by Rozina et al., (2011) revealed that broad variations in the incidence of gestational trophoblastic diseases have been reported in

Department of anatomy-embryology -Nineveh Medical College

different parts of the world. (2) The chromosome arrangement in 85% of molar pregnancies is in the form of 46xx and they have paternal origin. Description and division of moles into complete and partial is used on the basis of the presence or absence of fetus or foetal parts which in many cases this division is difficult (3).

Maternal age and history of hydatiform mole have been established as strong risk factors for both hydatidiform mole and choriocacinoma. The evidence for the role of other factors, including diet, ethnicity, endogenous estrogen level, ABO blood group and environmental toxins, is weaker⁽⁴⁾. The role of high parity in the GTD is unclear, some authors said that the hydatidiform mole is more common in

primigravida. (5,6) A few studies suggest that increase of maternal age causes the risk to be increased. It is likely that the oocytes of the older are more apt to unnatural fertilization. (7) While other studies suggested that the incidence of hydatiform mole in younger or teenage mothers is more. Schroge, et al.,(2008) say in this regard: maternal age is connected with higher risk of gestational trophoblastic disease, in such a way that this risk among teenage women and those with 36-40 years age is nearly two times as much as among the women more than 40 years .Similarly, high paternal age may also increase the risk of GTD. Besides age, history of failed pregnancy increases the incidence of GTD. For Example, elective abortion and miscarriage are connected with increasing risk of molar pregnancy (8)

Symptoms are more likely to be dramatic with complete mole than with a partial mole (9). In early stages of pregnancy, the symptoms of the pregnancy are exaggerated, for example the uterus may grow more rapidly than usual. The first obvious symptom is vaginal bleeding and lower abdominal cramps. The blood may contain hydatid vesicles, hyperemesis is possible and signs and symptoms of preeclampsia are also possible. Other complications of GTD may include anemia, infection, trophblastic embolism uterine perforation and choriocarcinoma. (10)

Gestational trophoblastic neoplasm (GTN) may follow molar pregnancy or normal pregnancy, or develop after abortive outcomes, including ectopic pregnancy. Approximately half of cases follow a hydatidiform mole.25% follow an abortion, and 25% develop after an apparently normal pregnancy⁽¹¹⁾ Choriocacinoma is an extremely malignant form of GTD. (12) The distinguishing features of invasive mole are trophoblastic excessive overgrowth extensive penetration by the trophoblastic cells, including whole vili which penetrate into the depths of the myometrium, (13). Placental site trophoblastic tumors (PSTTs) rarely spread to distant sites. More often, they grow into the wall of the uterus (14).

The clinical presentation of molar pregnancy has changed appreciably during the past 20 years. The availability of ultrasonography and quantitative measurement of HCG levels now allows earlier diagnosis. Ultrasonography is the criterion standard for identifying both complete and partial molar pregnancies. The classic image, using older ultrasonographic technology, is of snowstorm pattern representing the

hydropic chorionic villi while high resolution ultrasonography shows a complex intrauterine mass containing many small cyst.(15) With available intrauterine pregnancy Beta hCG levels are found in 66% within 48hours. Excessively high serum B-hCG levels are found with GTDs (20 times the normal values). (4) Mohamed et al., 2011demonstrated that a significantly raised serum B-hCG level was only associated with severe preeclampsia. (16) B-hCG levels greater 100,000MIU/ml indicate exuberant trophoblastic growth and raise suspicion for a molar pregnancy, although levels with partial mole are only infrequently above the range of normal pregnancy. Furthermore, histological examination is a main tool in the diagnosis of molar pregnancy including the degree of trophoblastic hyperplasia, villous contours and scalloping, presence of distinct cisterns, trophoblastic inclusions, and the presence or absence of nucleated RBC in fetal vessels⁽¹⁸⁾. The aims of the study were to identify:-

- (1) Incidence of gestational trophoblastic disease in al-Mosul city and the effect of maternal age on these rates.
- (2) The presenting sign and symptoms of the disease and common complications.
- (3) The probable associated factors

PATIENT AND METHODS:

descriptive observational study was done during two years from April 2009 till January 2011 on 9500 patients complaining from vaginal bleeding who referred to emergency care unit in AL-Batool Teaching Hospital. All patients gave a verbal consent; the study was approved by the scientific committee in the hospital. A specially designed questionnaire form was filled for each patient by direct interview. The data requested includes: age, last menstrual cycle, parity, socioeconomic status. obstetrics gynaecological history, history of prior molar pregnancy, antecedent pregnancy, and clinical features like missed periods, vaginal bleeding, abdominal pain, excessive vomiting and inability to drink or eat any substance to the degree of dehydration(symptoms of hyperemesis gravidarum) then complete medical gynaecological examination of the patient was done including abdominal examination for fundal height, vaginal examination was done to assess the uterine size and vaginal bleeding. Complete investigations were done for each patient, such as complete blood picture, blood group and Rh Ketone bodies and albumin in urine, HCG level, B-hCG examination done

using minivida method-enzyme linked immuno flurecent assay. Pelvic and abdominal examination. All ultrasound patients complaining from vaginal bleeding undergo dilatation and curettage under general anesthesia. Patients who have B-hCG level higher than 1500 mIU/ml after dilatation and curettage send to histopathology exclude to Histopathological examination was done by using Microtome method using Hematoxiline and Eosine.

Analysis of data was done by SPSS version 13, aided by Excel. Two approaches were used; descriptive such as frequencies, percents, mean, S.D was done for some variables. While in the

second approach, Chi-square test was used for testing association between different variables. P value <0.05 was considered as statistically significant.

RESULT:

During the period of the study, 9500 pregnant women were admitted to the Albatool teaching hospital. The total number of GTD cases were(125), its frequency was 1 in every 76 pregnant women. The incidence of GTD in our study is 13.8 per 1000 live births. The age incidence of GTD is illustrated in table (1) and shows that the highest incidence was at age group of 21 - 25 years (31.2%). The mean age of the pregnant woman in this study was 31.2% ranging from 15-50 year.

Table 1: Age incidence of GTD out of 125 patients.

Age distribution(years)	No. of patient	% out of 125 patient
Less than 20	33	26.4
21-25	39	31.2
26-30	21	16.8
31-35	15	12
36-40	12	9.6
Above 41	5	4
Total	125	100

Analysis of parity in hydatidform mole pregnancy two, 21.6% para four, 13.6% para three.19.2% of (Table 2) shows that 36% of patients were para patient

primigravida were

Table 2: Analysis of parity in hydatidiform mole pregnancy out of 125 cases.

Parity in GTD	No. of patient	% out of 125
Primigravida	24	19.2
Para 2	45	36
Para 3	17	13.6
Para4	27	21.6
More than 4	12	9.6
Total	125	100

Table 3 shows that 65% of cases were of low

socioeconomic state and the remainder of cases (35%) were of high socioeconomic state.

Table 3: Distribution of cases according to socioeconomic state

Socioeconomic state	No. of cases	Percentage
High Socioeconomic	42	35
Low Socioeconomic	78	65
Total	125	100

The mean gestational age was 11, ranging from 6-23 weeks. The GTD was most commonly (56.8% of cases) diagnosed at the first trimester

while 43.2% of cases were diagnosis at second trimester(Table 4)

Table 4: Distribution of cases according to gestational age.\

Gestational Age	Frequancy	Percentage
1 st trimester	71	56.8%
2 nd trimester	54	43.2%
Total	125	100%

Analysis of symptomology in patients with GTD presenting symptoms include abdominal cramps (Table 5) showed that 100% of cases presented (68%), hyperemesis gravidarum (17.6) and with vaginal bleeding and 94.4 of patient toxemia of pregnancy(10.4%). presented with history of amenorrhea. Other

Table 5: Analysis of symptomatology in patient with GTD.

Syptomatology	No. of patient out of 125	%out of 125 patient
Bleeding per vaginal	170	1
amenorrhoea	114	94.4
Pain abdomen	٨٥	68
Hyperemesis gravidarum	77	17.6
Toxemia of pregnancy	١٣	10.4

The analysis of GTD cases through 2 years exhibited that there are 3 types: complete

hydatidiform mole 80%, partial hydatidiform mole 18.4% and invasive mole(1.6%) (Table, 6)

Table 6: Type of GTD.

Types of GTD	No. of patient	%Out of 125patient
Complete hydatidiform mole	100	80
Partial hydatidiform mole	23	18.4
Invasive mole	2	1.6
Total	125	100

The mean level of B-hCG ranged from 3000-4000 mIU/ml in partial hydatidiform mole,

7000-10000 mIU/ml in complete hydatidiform mol and >10000 mIU/ml in invasive mole.(Table 7).

Table 7: Mean level of B-hCG in GTD before evacuation

Partial hydatidiform mole			
Mean level of B-hCG (MIU/ml)	No. of patients out of 125	% Out of of 125 patients	
3000	11	8.8	
3500	٨	6.4	
4000	٤	3.2	
total	78	18.4	
Complete hydatidiform mole			
Mean level of B-hCG (MIU/ml)	No. of patients out of 125	% Out of of 125 patients	
1	01	40.8	
9000	70	۲.	
8000	١٤	11.2	
7000	١.	٨	
total	1	۸.	
Invasive mole			
Mean level of B-hCG (MIU/ml)	No. of patients out of 125	%Out of of 125 patients	
>10000	2	1.6	
Total	125	100	

The ultrasonic analysis of histologically confirmed GTD revealed hydatidform mole Figure 1: (50.4%), product of conception (26.4%), missed

abortion (20%) and finally cyst (3.2%), as shown

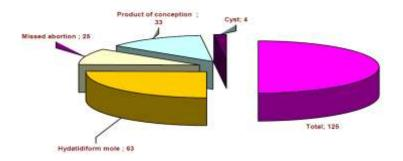

Figure1:Pie Chart Of Ultrasonic Analysis Of Histological Confirm GTD

Ultrasound analysis of 9500 patients presented (1.32%) and ectopic pregnancy(1.05%). Out of with vaginal bleeding (Table threatened abortion (70%),missed abortion(12.89%), incomplete abortion (8.25%), high risk of malignancy on subsequent complete abortion (5.79), haydatidiform mole

8)revealed 125 cases of hydatidform mole, 4 patients (3.2%)demonstrated theca lutein cysts, which had observation.

Table 8: Analysis of the vaginal bleeding out of 9500 patients

Cysts findings	No.of patient out of 9500	%out of 9500 patients
Threatened abortion	770.	٧٠
Missed abortion	1770	12.89
Incomplete abortion	۸٥٠	8.95
complete abortion	00.	5.79
Hydatidiform mole	125	1.32
Ectopic pregnancy	1	1.05
total	9500	100

65 cases (True +ve), 60 cases (False -ve), 250 cases (False +ve) and 9185cases (True -ve). The

Results of screening test (Table 9) exhibited that prevalence was 0.01, sensitivity (52%), specificity (97%) and accuracy (97%).

GESTATIONAL TROPHOBLASTIC DISEASE

	Present in hydatidiform mole (+ve)	Absent hydatidiform mole -ve)(
Present in ultrasound	a	b	315
	65(True +ve)	250(False+Ve)	Total test +ve
Absent in ultrasound	C False -Ve)\(\forall \)	D 9125(True-Ve)	Total test-ve
total	125	9375	9500
	Total disease +ve	Total disease-ve	Grand total

Table 9: Results of Screening tests.

Prevalence: 0.01 Sensitivity: 0.52 Specificity: 0.97 Accuracy: 0.97

Predictive value of +ve result : 0.21 Predictive value of -ve result : 0.99 McNemar Chi-square : 115.23

DISCUSSION:

Worldwide, true estimates of the incidence of molar pregnancies are difficult to obtain owing to the vast variation in the presentation and management of normal and pregnancies. Early observations suggest a 5- to 15-fold higher incidence in the Far East and Southeast Asian countries compared to that in the United States (19) The incidence of molar pregnancies has been reported to be as high as 1 in 120 pregnancies in the Far East. In Singapore, the incidence of molar pregnancy has been as high as 1 in 72 pregnancies (20,21,22) In another study carried out in Iran, the incidence of disease was seen in 1/314 pregnancies (23) and in Saudi Arabia it occurred 1/452 delivaries (24) In a study among women in Indonesia the incidence is 1/100 and 1/250 pregnancies in Philippines. Moreover, the highest incidence of 12.1/1000 deliveries is reported from Turkey. (25) In our study, frequency of GTD is 13.8 per 1000 which is quite significant. Perhaps the difference is related to nutrition, socio-economic, environmental, genetic factors, and sample volume and research methodology

Maternal reproductive age is the most consistent risk factor for GTD in every region and ethnic group. In the study done by Rozina (2011), stated that the disease was more common at extremes of reproductive ages. This is consistent with the findings of studies from Singapore, Karachi and Nawabshah. (26) The available evidence suggests that molar pregnancy arises as a consequence of defective ova. It is premature in young and post mature in old

GTD is below 25 years, i.e in young age (57.6%).

In this study the most frequency was seen in the women who were experiencing their second pregnancy 36%. In Altieri and Moodley studies, hydatidiform mole pregnancy was seen more among nulliparous women, (27,28) while in the Kabouze, (29) Nowak (30) and pang (31) studies, hydatidiform mole incidence among multiparous women was more. In Harma study there was not clear correlation between parity and hydatidiform mole incidence (32). Sixty five percent of cases were of low socioeconomic state, while 35% of the cases were of high socioeconomic status. Nutritional socioeconomic factors appear to be important risk factors for molar pregnancy in some populations. (33) Another study conducted by Tham stated that the high incidence in Asia is generally attributed to low socioeconomic status and malnutrition. (34) In a study done in Saudi Arabia by Felemban et al., (2003) revealed that; the mean gestational age at molar evacuation was 13.3weeks and 54.4% of patient were diagnosed in the first trimester (35) which coincide with the result of the current study. In a study done in Malaysia by aye and karali (2009) revealed that 75% of cases of GDT were diagnosed at first trimester (36), which mean that their facility for early detection and diagnosis of GTD were better.

Vaginal bleeding of varying severity occurred in all the patients. Abdominal pain and vomiting

ages. (2) In this series more than the half cases of

73 re other important presenting symptoms, thus icating the importance of these symptoms in

the diagnosis of molar pregnancy. Rozina in 2011stated that the most common classical symptom of a complete mole is vaginal bleeding due to early separation of molar tissue from the deciduas. The uterus may become distended by large amount of blood, and dark fluid may leak into the vagina. This symptom occurs in 50% of cases. Patients may also report severe nausea and vomiting. This is due to extremely high levels of HCG. (2) Another study done by Liliana (2011) revealed that the vaginal bleeding was found in (39.13%) of cases. (37) Histological examination is the main tool in the diagnosis of molar pregnancy including the degree of trophoblastic hyperplasia, villous contours and scalloping, presence of distinct cisterns, trophoblastic inclusions and presence or absence of nucleated RBC in fetal vessels. (38,39)

Khairunnisa (2009) found that the Hydatidiform mole was diagnosed in 21(70%) patients, invasive mole in 7 (23.3%) and choriocarcinoma in 2 (6.6%) patients. No patient had placental site trophoblastic tumour. (10) Chhabra and Qureshi, 2007 stated that out of 99 cases of the gestational trophoplastic neoplasm (GTN) managed in 10 years, there were 88.88% cases of hydatidiform mole, 8.08% of partial mole and 3.03% of invasive (40). The author Chawla, 2006 confirmed that Partial mole constitutes 15-25% of the molar pregnancies (41). In this series the incidence of complete mole percentage is (80 %), partial mole (18.4 %) and invasive mole is (1.6 %). This result was more or less parallel to the result of the above mentioned authors. No patient had placental site trophoblastic tumour. Regarding B-hCG levels, Al-Alaf and Ibrahim Omer 2010 stated that B-hCG level in partial mole was less than 2000 mIU/ml, in complete mole was more than 10000 mIU/ml and in invasive was more than 10000 mIU/ml. (42)Furthermore Muller and Cole (2008) confirmed that hydatidiform mole often presents with much higher hCG levels and can reach > 10000 mIU/ml (43). In this sequence the highest level of B-hCG in partial mole is up to 4000 mIU/ml, and in complete mole is 10000 mIU/ml and more, and in invasive mole is more than 10000 mIU/ml. This result was more or less

parallel to the results of the authors above.

ultrasonography was very useful in the diagnosis of GTN specially in the diagnosis of asymptomatic cases (57%), in detection of theca lutein cysts (20.20%) and in detecting invasive disease (8.08%)⁽⁴⁰⁾. Robert et al., (2008) found that ultrasounds were 68% diagnostic for molar pregnancy . ⁽⁴⁴⁾In our study, ultrasounds were (52%) diagnostic for molar pregnancy, 20% for missed abortion, (26.4%) for product of conception and 3.2% for cyst. This was more or less parallel to the result of the above authors.

CONCLUSION:

Frequency of GTD was higher compared to national and international studies. The disease was common in young ages, low para and grand multiparous women. Hydatidiform mole was the commonest type of trophoblastic disease in these patients. Most common presenting complaint was bleeding per vagina followed by pain in lower abdomen. It appears that the ultrasound is moderatly sensitive in the diagnosis of GDT and hydatiform mole

REFERENCE:

- 1. Garner E,. Gestational trophoblastic disease: Management of hydatidiform mole. PubMed, J. 2010;13: 65-67.
- 2. Rozina J, Pakistan R, Rahat K And Asmaa Q,. Histopathological Review Of Partial And Complete Hydatidiform Moles in A Tertiary Care Hospital, Lahore –Biomedica 2011;27:76 80.
- **3.** Cunnnigham F, Leveno k, Bloom S, Hauth J, Gilstrap L and wenstrom K.D Williams. Obstetrics and Gynecology. 22th .ed. New york: MC Graw-Hill Co.,2005:319-22.
- **4.** Cabill J, Wardle G, Bleeding and pain in early pregnancy and in high risk pregnancy.3rd ed. USA: Elsevier Inc:2006:84-104.
- Razieh M, Parvin A, Mitra Najafabady T, The Gestational Trophoblastic Diseases. In: A Ten Year Retrospective Study. 2010;4:1-4.
- 6. Mahrukh F, PashtoonM, Shahnaz N,Masoom K, ShahM and Mahwash K Incidence, Management, and Outcome of Molar Pregnancies at a Tertiary Care Hospital in Quetta, Pakistan International Scholarly Research Network ISRN. 2011; 5.
- Berek S, & Novak S, Gynecology. 14th ed .Philadelphia, Lippincott Williams & Wilkins Co: 2007:1427-28.

Concerning the ultrasonic analysis, the author Chhabra and Ambreen (2007) found that

- **8.** Schorge, Johno. et al.,. Williams Gynecology. New York: Mc Graw Hill Co.: 2008:755-56.
- 9. Mangili E, Garavaglia P, Cavoretto C, Gentile G, Scarfone and Rabaiotti E, Clinical presentation of hydatidiform mole in northern Italy: has it changed in the last 20 years? American Journal of Obstetrics and Gynecology,: 2008;198:302–2.e4.
- **10.** Seckl M, Sebire N, Berkowitz RS,. Gestational trophoblastic disease. *Lancet*; 2010;376:717-29. 28;376(9742):717-29.
- **11.** Amandeep K , Shashi G, Vikram M, Rajat G, Rajni G Invasive Mole presenting as Acute Abdomen GMC, Jammu, J&K-India; 2011;13:35-36.
- **12.** Ivo G, Leonidas Z and Ann S. Choroidal metastases in testicular choriocarcinoma, successful treatment with chemo and radiotherapy: a case report BMC Urology; 2011:11.
- 13. Mohammad A..Maternal Age-Related Rates of Gestational Trophoblastic Disease in a Sample from Department of Obstetrics & Gynecology at Damascus University European Journal of Scientific Research; 2011;55:521-26.
- 14. Takako O, Hiromitsu Y, Sachiho N, Mitsulliro N, Placental site trophoblastic tumor (PSTT) with multiple metastases and extremely poor prognosis International Journal of Clinical Oncology, International Journal of Clinical Oncology,; 2009;14: 452-56.
- **15.** Tze-Kiong, E et al.,. False-negative pregnancy test in hydatidiform mole. American Association for Clinical Chemistry; 2006;52:1616-18.
- **16.** Mohamed A, Ashraf E, Ibrahim E. Could Preeclampsia Affect The Maternal Serum Chorionic Gonadotrophin and Plasma Adenosine Deaminase Levels? Journal of American Science, 2011;7: 454-58.
- **17.** Shapter A ,Mclellan A,.Gestational Trophoblatic Disease. Obstet Gynecol Cli North Am 2001;28:805-17.
- 18. Hoffner L, Dunn J, Esposito N, Macpherson T, Surti U. Immunostaining and molecular cytogenetics:combined approach aids in diagnosis of morphologically challenging cases with molar phenotype and in detecting androgenetic cell lines in mosaic / chimeric conceptions. Human Pathol; 2008;39: 63–72.

- **19.** Berkowitz R, Goldstein D, Current management of gestational trophoblastic diseases. Gynecol Oncol. 2009;112:654-62.
- **20.** Savage P, Williams J, Wong SThe demographics of molar pregnancies in England and Wales from 2000-2009. J Reprod Med,2010;55: 341–45.
- **21.** Soares P, Maestá I, Costa O, Charry R, Dias A, Rudge M. Geographical distribution and demographic characteristics of gestational trophoblastic disease. J Reprod Med ,2010; 55:305–10.
- 22. Chauhan A, Dave K, Desai A, Mankad M, Patel S, Dave P. High-risk gestational trophoblastic neoplasia at Gujarat Cancer and Research Institute: thirteen years of experience. J Reprod Med 2010;55: 333–40.
- 23. Famouri S, Yarendi F and Fallahian M. Survey on epidemiology characteristics among gestational trophoblastic disease in the selected Tehran hospitals during 1992-2002, Scientific and Research Journal of Medical Sciences university of the I.R. of Iran Army; 2006;4:1023-26.
- **24.** Eniola O. , Paulina M and. Ogunniyi S. Hydatidiform mole in Ile-Ife, Nigeria: a 10-year review *Journal of Obstetrics and Gynaecology*; 2001; 21: 405–7.
- **25.** Ozalp S, ,Regional perspectives on gestational trophoblastic disease in Turkey. J Reprod Med; 2008;53:639-42.
- **26.** Nizam K, Haider G, Memon N, Haider A, Gestational Trophoblastic Disease: Experience at Nawabshah Hospital. J Ayub Med Coll: 2009;21.
- **27.** Altieri A, Franceschi S and Ferly J,. Epidemiology and an etiology of gestational trophoblasitc trophoblasitc disease. Lancet Oncol.. Hancock and J. Tidy 2003;4:670.7B.
- **28.** Moodly M, Tunkyi K. and. Moodley J. Gestational trophoblastic syndrome: an audit of 112 patients. A South African experience. Int J Gyneol Cancer 2003;13:234.
- **29.** Khabouze S, Erchidi J, Bouchikhi C and chahtane A,. Gestational trophoblastic disease. Gynecol Obstet Fertile; 2002;30:42-49.
- **30.** Nowak E, Drews K. and Spacznski M,. Gestational trophoblastic disease. 2000;71:767-72.
- **31.** Pang Y , Rajesh H, Tan L (2010) Molar pregnancy with false negative urine HCG: the hook effect Singapore Med C a s e Report J 2010;51:e58.

- **32.** Harma M, yurtseven S and Gungen N. Gestational trophoblastic disease in sanliurfa turkey, Eur Jgynaecol Oncol,2005;26:306-8.
- 33. Hayash KL,Bracken MB,freedman HD,Hellenbrand K. hydatiform mole in the united states (1993-2000),a statistical and theoretical analysis,AM J Epidemiol.2005;115:67-77.
- **34.** Tham B, Everard J, Tidy J, Drew D, Hancock B. Gestational trophoblastic disease in the Asian population of Northern England and Wales. BJOG; ,2003;110:555–59.
- **35.** Felemban A, Bakri Y, Alkhauf HComplete Molar Pregnancy. Clinical Trends At King Fahad Hospital, Riyadh,Kingdom Of Saudi Arabia.J Repod Med,2003;43;11-13.
- **36.** AyeS, karali H. retrospective study of hydatiform moles. Available from httpb/:blog.re Bena-thu.com/files/report.doc. 2009.
- 37. Liliana N, Mihaela N, Maria M, Claudia V, Andreea E. The Vasculogenesis A Possible Histological Identification Criterion For The Molar Pregnancy Romanian Journal Of Morphology And Embryology; 2011;52:61–67.
- **38.** Hoffner L, Dunn J, Esposito N, Macpherson T, Surti U, P57kip2 Immunostaining and molecular cytogenetics: combined approach aids in diagnosis of morphologically challenging cases with molar phenotype and in detecting androgenetic cell lines in mosaic / chimeric conceptions. Human Pathol; 2008;39: 63–72.
- **39.** Sebire J, Peston D, Seckl J, Newlands S, Fisher A. P57kip2 Immunochemical staining of gestational Trophoblastic tumors does not identify the type of the causative pregnancy. Histopathology,2004; 45: 135–41.
- **40.** Chhabra S and Qureshi AGestational trophoblastic neoplasms with special reference to invasive mole. Obstet Gynecol India; 2007; 57:124-27.
- **41.** Chawla S. Partial Hydatidiform Mole An Unusual Presentation. MJAFI ,2006;62:295-96.

- **42.** Al Alaf S and Omer D, Prevalence and clinical observations of Gestational Trophoblastic Diseases in Maternity Teaching Hospital in Erbil City. Wseas Transactions On Biology And Biomedicine, 2010;7:190-99.
- **43.** Muller C and Cole L, The quagmire of hCG and hCG testing in genecologic oncology. Gynecologic Oncology 2008;9:1-12.
- **44.** Robert M, Krista J and Debra HCharacteristics of patients who present to the emergency department with molar pregnancy. Southern Medical Journal, 2008;101:797-99.