### MORPHOLOGICAL STUDY OF ADRENAL GLAND IN PRENATAL AND POSTNATAL PERIODS OF DOMESTIC RABBIT (ORYCTOLAGUSCUNICULUS)

#### Farhan Owda Rabie

College of Veterinary medicine, Baghdad University, Baghdad,Iraq. (Received 19 March 2013,Accepted 24 March 2013) Keywords; Adrenal gland, fetuses, pregnancy.

#### **ABSETRACT**

The developmental study of adrenal gland has been done on the local rabbit fetuses and neonate, which including a morphological and histological description of the adrenal gland. The study revealed that the differentiation of the adrenal gland began in the rabbit between twenty two and twenty four days from pregnancy as adrenal cortex and medulla and relatively completed it is histologically pictures at twelve days old. Also the study showedthat the adrenal cortex composed of three zones: zonaglomerulosa or the zonaarcuata , the zona fasciculate and the zonareticularisglomerulus, while the medulla have dark and light cells. The purpose of our study was to provide a more complete quantitive description of the histomorphology of the adrenal gland in rabbits during prenatal and postnatalperiods.

#### **INTRODUCTION**

Domestic rabbits in Iraq are descended from the European rabbits (Oryctolaguscuniculus). The length of gestation in rabbits is 30-32 days, ovulation occurs about 10-12 hours postcoitus. Implantation in rabbits begins on days 7<sup>th</sup> or 8<sup>th</sup>, duration of estrous prolongs about 28 days (1,2,3).

The mammalian adrenal gland composed of two morphologically and functionally distinct components,me`sodermal portion which form the cortex and ectodermal portion which form the medulla. These two portions combined within a common connective tissue capsule during the embryonic development (4,5,6).

During the fifth week of development in human the mesothelial cells between the root of mesentery and the developing gonads begin to proliferate and penetrate Bas.J.Vet.Res.Vol.12,No.1,2013.

the underlying mesenchyme, here they differentiate into large acidophilic organs which form the primitive cortex of the adrenal gland, then these cells to develop the definitive cortex after birth the fetal cortex regress rapidly except for its outermost layer which differentiate into the reticular zone. The adult structure of the cortex is not achieved until puberty ,while the fetal cortex is being formed cells originating in the sympathetic system invade its medil aspect when they are arranged in cords and clusters.These cells give rise to medulla (7).

The adrenal cortex is divided into three zones: either zonaglomerulosa or zonaarcuata, the zona fasciculate and zonareticularis. The zonaglomerulosa is found in humans and bovines where as the zonaarcuata is described in horses, carnivores and pigs (6,8). In birds, reptiles and amphibians, the internal cells of adrenal gland are not arranged in zones of distinct cell types (9). The adrenal gland in duck is encapsulated by a layer of connective tissue and consists of two major secretory cell types ,the internal cells and medullary cells (10). The adrenal gland of bottlenose dolphin presented zonaarcuata which contains columnar cells arranged in the form of arches but in the striped dolphin this zone is replaced by zonaglomerulosa containing rounded clusters of polygonal cells .In both species the zona fasciculate consists of radially oriented cords of polygonal cells whereas in zonareticulariscells are arranged in branching and anastamosing cords. The adrenal medulla contains dark and light cells, the gland is surrounded by a thick connective tissue capsule(11). In late stage of gestation, sheep fetuses, the adrenal cortex showed cortical zonation but three zones were not easily demarcated at their junctions (12). The adrenal gland of postnatal rats showed three zones, zonaglomerulosa was well developed and the radial columns in zonafasciculata and zonareticularisbecsme more distinct in day 13 postnatal rats, and the medulla appeared distinctly on day 9 of postnatal life(13).

#### **MATERIALS AND METHODS**

The studywas performed on forty rabbits fetuses and neonates, twenty fetuses from uteri of the pregnant local breed does where collected and twenty neonates rabbits where used in estimated ages, five fetuses prepared for every stage beginning from (24, 26, 28, 30) days of gestation and neonates in (4, 8, 12,16) days after birth. Allfetuses' ages were estimated according to the days assumed to have elapsed from copulation (14). The crown-rump length (CRL) was measured for corrections (table

1), while the neonates ages were estimated according to the birth time (15). The body weight was recorded for each prenatal fetus by using sensitive balance before sacrifice of the fetuses. The mean weight at each stage is summarized in the table (2).

Routine procedure according to (16) has been done to prepare the samples for staining with (H&E).

#### RESULTS

Fetuses in 24 and 26 days of gestation: The adrenal gland appeared aclear demarcation line between adrenal cortex and medulla and the adrenal gland was enclosed by a thin capsule of connective tissue and there was epitheloid cells thecapusle(Fig.1). The located beneath cortex presented uncompleted differentiatingzonaglomerulosa which occupy a thin layer locateddirectly under the capsule of the gland. The cells of this layer appeared undifferentiated and in small ovoid groups of cells with large nuclei. The zonafasciculate appear located direct under zonaglomerulosa as undifferentiating layer and is still mixed with zonareticularis(Fig.2). The adrenal medulla appeared smaller than the cortex containing undifferentiating mesenchymal cells and visible central veinandalso medullary cells in this stage become consolidated in the gland's centre(Fig.1).

*Fetuses in 28 and 30 days of gestation:* The adrenal gland appeared more differentiated cortex and its capsule was thicker than in the previous stage, it was containing blood capillaries with visible demarcation line between adrenal cortex and medulla (Fig.3). The adrenal cortex could be distinguish into two zones, the first a narrow zone located in periphery of adrenal gland known as zonaglomerulosa as cellular groups more clear and arched in shape(Fig.4) and the second wide zone called zonafasciculate and other zones of about the same thickness as the fasciculate and of similar cells in different directions but in this period there was no demarcation between zonafasciculata and zonareticularis.

*Neonatal rabbits in 1 day and 4 days after birth :* The adrenal gland appeared solid, flattened body or reniform in shape located craniomedial to kidney usually in large quantity of fat about on a level with the anterior end of the kidney of its respective side. The adrenal gland is white in color surrounded by a tough fibrous capsule and the right one being anterior in their location to the left adrenal gland and also theright adrenal gland is often more elongated than the left which is generally

255

oval or reniform(Fig.5).Histologically, the adrenal capsule was defining in shape and composes of elongated spindle cells in shape of connective tissue with elongated and dark nuclei . The adrenal cortex composed of zonaglomerulosa, zona fasciculate and finally zonareticularis. The zonareticularis begin differentiration from zona fasciculate at four day old neonate rabbits. The zonaglomerulosa presented small cells with few vacuoles and gradually the cells organized and differentiated into small balls and arcs supported by connective tissue trabeculae, while zonafasciculata start to separate from zonareticularis in this stage and it composed of dark and light cells, and lipid globules were extremely fewer than zonaglomerulosa. The adrenal medulla appeared definitive containing light and dark cells (Fig.6).

Neonatal rabbits in 8 and 11 days after birth : Adrenal cortex divided into three clear zones on the basis of difference in arrangement of the parenchymal cells which are: zonaglomerulosa: composed of cell groups which were small and arranged in radiating columnar rows which located under the capsule forming small arches and supported by connective tissue trabeculae extend from capsule toward the medulla. Between the cellular groups there were capillary blood-vessels and few lipid globules in different sizes (Fig.7).zonafascicuclateis the intermediate and broadest of three zones of adrenal cortex and presented irregular cell groups of long cuboidal or colummar cells arranged in narrow cords separated by connective tissue strands containing capillary sinusoids and this layer characterized by foamy appearance (Fig.7).zonareticularis is the innermost zone of adrenal cortexlocated between zonafascicuclate and adrenal medulla which appeared more clearly differentiated than the previous stage. It composed of an irregular network of cords and clumps of cells with numerous wide capillary sinusoids and the cells had spherical darkly staining pyknotic nuclei and acidophilic cytoplasm had few lipid vacuoles(Fig.7, 8). Adrenal medulla is the central portion of adrenal gland composed of ovoid groups of light cells. The medulla also contain sympathetic ganglion cells seen scattered single or in groups(Fig.7, 8).

parameter	crown-rump length
Period	/mm
24	49.082±0.735
	А
26	66.757±1.243
	В
28	80.708±2.197
	С
30	90.628±2.346
	D

## Table (1): Shows Crown rump length of embryoin different ages before birth.

# Table (2): Shows body weight of fetus in<br/>different ages before birth.

parameter period	Weight of fetuses / gm
24	13.17±0.316 A
26	17.087±0.721 B
28	25.225±1.205 C
30	35.500±1.426 D

Values represent mean  $\pm$ S.E

Different capital letters mean significant  $(P \le 0.05)$  results between different age pups.

lues represent mean  $\pm$ S.E ferent capital letters mean significant (P $\leq$ 0.05) results between different age pups.

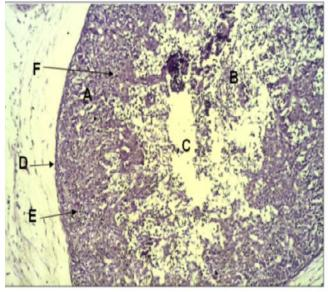

**Fig.(1)** show adrenal gland in 24 day rabbit fetus (cross-section) A-cortex, B-medulla, C-central vein, D-capsule, E-zonaglomerulosa, F-zona fasciculate. (**H&E. 4 X**)

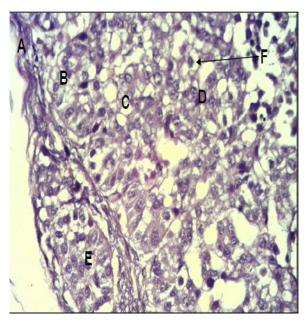

**Fig.(2):** Showsadrenal gland in 26 day rabbit fetus (cross-section) A-capsule, Bzonaglomerulosa, C- zona fasciculate, Dcapsule E-epitheloid cells, F-droplet vacuoles (**H&E. 40 X**)

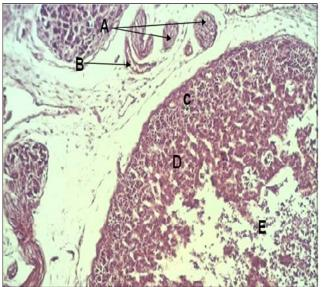

Fig.(3) show adrenal cortex and medulla in 28 day Fig.(4) show adrenal cortex in 30day rabbit fetus rabbit fetus B-capillaries C-zonaglomerulosa D-zona zona fasciculate (H&E. 40 X) fibers fasciculate and reticularisE-medulla (H&E. 10 X)

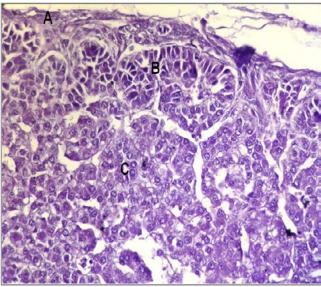

(cross-section)A-unmylinate nerve (cross-section) A-capsule B-zonaglomerulosaC-

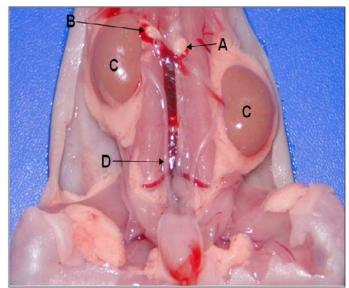

Fig.(5): Showsanatomical location of adrenal gland in one day old rabbit neonate A-left adrenal gland B-right adrenal gland C-kidney D-ureter.

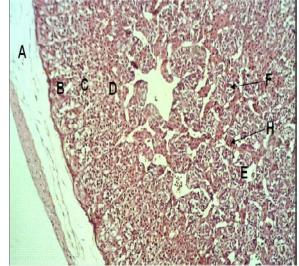

Fig.(6): Showsadrenal gland at 4 day old rabbit neonate (cross-section)A-capsule BzonaglomerulosaC- zona fasciculate Dzonareticularis E-adernal medulla F-light cells H-dark cells (H&E. 10 X)

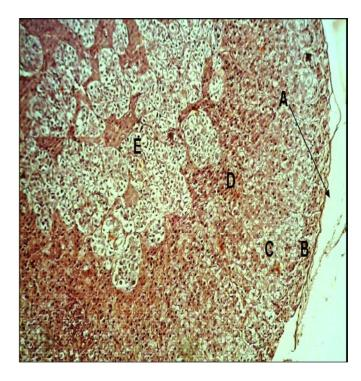

**Fig.(7):** Showsadrenal gland in 12 day old rabbit neonate (cross-section)A-capsule B-zonaglomerulosaC- zona fasciculate D-zonareticularis E-adernal medulla (**H&E. 10 X**)

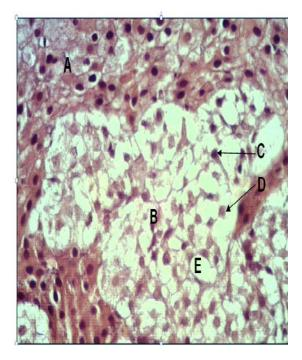

**Fig.(8):** Showszonareticularis and adrenal medulla in 12 day old rabbit neonate (cross-section) A-zonareticularisB-adrenal medulla C- dark cell D-light cell E-central vein (**H&E. 40X**)

### DISCUSSION

The adrenal gland of rabbit fetuses from24 to 26 days of gestation appeared clear demarcation between cortex and medulla but uncompleted differentiation of zonaglomerulosa, and zona fasciculate was still mixed with zonareticularis, this result agreed with(12) who mentioned that in the late stage of gestation, the adrenal gland of sheep fetuses showed no clear demarcation between the zones junctions. In this study, the adrenal cortex of 30 days of gestation rabbit fetuses appeared more differentiation and its zones who showed the three zones of adrenal gland in rats were clear in postnatal period. Adrenal cortex appearsthree zones at four days old neonate rabbits and become clear at twelve days old rabbits. This results unlike to that in mice (14) who mentioned that the zonation of the cortex occurs soon after birth. Birds are unique among homeothermic vertebrates, in which cortical and medullary tissues of the adrenal gland are found always intermingled and the zonation of the internal

tissue into sub-capsular zone and inner zone was not evident in the adrenal of three days-old Japanese quail (15).

The adrenal cortex during postnatal stage in present study compose of three zones: zonaglomerulosa, zonafasculate and zonareticularis. This results disagreed with (16) who mentioned that the in mice a functional zonareticularis is absent, instead, the so called X-Zone can be found during certain postnatal developmental stages in mice and (14) who mentioned that the mice and rats do not have a functionally distinct zonareticularis due to the lack of  $17\alpha$ -hydroxylase expression in the adrenal gland. Therefore, adrenals from mice as well as other rodents are devoid of the secretion of adrenal androgens.

Our results showed that the zonaglomerulosa compose of cell groups which are small and arrangement in radiating columnar rows which located under the capsule from small arches. This results agreement with (17) who mentioned that thetheparenchymal cells of zonaglomerulosa (zone multiformis) in the carnivore, horse, and pig are columnar and arrangedinto arcs and(18) in mice who mentioned that thezonaglomerulosa is the thinnest layer consisted of packed groups of columnar or pyramidal cells forming arcades of cell columns. In contrast to (17) in horse who seen the columnar cells are especially tall, while in ruminants the zonaglomerulosa contains polyhedralcells that form irregular clusters or cords and finally in chicken who state that the adrenal glands are enclosed within a capsule ofdense connective tissue. Unlike mammals, the parenchymais not organized into a distinct cortex and medulla. Instead,

it is composed of intermingled cortical (interrenal)tissue and medullary (chromaffin ) tissue.

The zonaintermediais not well developed in rabbit and most species except in horses, dogs and catswhere it is conspicuously present between the z. glomerulosa and the z. fasciculata. Thecells in this zone may be reserve cells that can develop into cells of the zonafasciculata.(19).

Our results of adrenal gland in rabbit fetuses and neonate in contrast with the histological and anatomical description of adrenal gland in fish, amphibians and many reptiles where the adrenal tissues of fish, amphibians and many reptiles are significantly different. The adrenal glands (some times referred to as inter-renal or intrarcnal tissue) of most fish are embedded in the cranial kidneys, where they surround the larger blood vessels and may be intermixed with hematopoietic tissue.

There are two kinds of adrenal cells:medullary or chromaffin cells and sympathetic nerve- like paraganglion cells. Amphibians possess discrete paired adrenal composed of three major cell types: chromaffin (medullary) cells that are of neurectodermal origin; (cortical) cells; and stilling cells that are of mesodermal origin. In reptiles the paired adrenals usually lie immediately adjacent to the kidneys or in some instances where the kidneys are located within the pelvic canal, they lie medial to the gonads. Chromaffin or medullary cells that secrete catacholamines; and pale staining cortical steroidogenic cells (19).

There is clear line between adrenal cortex zones in rabbits. This is in accordance with the findings in buffalo (20) and contrast with(21) who presented that the demarcation between the zonafasciculata and zonareticularis in goat was lacking the spongy appearance of zone Fasciculata because of dissolution of the lipid droplets during routine histological preparation .This is in accordance with (17) in domestic animals.

The pyknotic appearance of nuclei due to the apoptosis phase .This is resemble to the theory of migration that recorded the zonareticularis as the graveyard of the cortical cells .This in agreement with (22) who stated that the cortical cells originate in the outermost layers of the cortex and directed downward to die there.

> دراسة شكلية للغدة الكظرية في الفترة المحيطة بالولادةللارانب المحلية فرحان عودة ربيع فرع التشريح ،كلية الطب البيطري، جامعة بغداد، بغداد ، العراق.

> > الخلاصة

أجريت الدراسة على مراحل تطور الغدة الكظرية في أجنة ومواليد الأرانب المحلية، والتي تضمنت وصف شكلي ونسيجي للغدة الكظرية . اظهرتا لدراسة ان تمايز الغدة الكظرية يبدا في الفترة مابين اليوم الثاني والعشرين والرابع والعشرين من الحمل كقشرة ولب وتكمل صورتها النسيجية في اليوم الثاني عشر بعد الولادة كذلك اظهرت الدراسة ان القشرة تتكون من ثلاثةانطقة: النطاق الكبيبي،و النطاق الحزيمي والنطاق الشبكي بينما اللب يتكون من خلايا فاتحة و غامقة .الغرض من الدراسة هو لتوفير وصف تشريحي تسيجي كمي شامل للغدة الكظرية عند الارانب خلال الفترة قبل الولادة وبعد الولادة.

#### REFERENCES

- Fox, R. R. and Laird, C. W. (1970). Sexual cycles in reproduction and Breeding Techniques for Laboratory Animals. E.S.E. Hafez, ed. Lea and Febiger, Philadelphia. P: 107-122.
- Richardson, V. (2003). Rabbit: health, husbandry and diseases. Blackwell publishing company. Oxford. P:44-59.
- Tscheudschilsuren, G.; Hombach-Klonisch, S. ; Kuchenhoff, A. ; Fischer, B. and Klonisch, T. (1999). Expression of the arylhydrocarbon receptor and the arylhydrocarbon receptor nuclear translocator during early gestation in the rabbit uterus. Toxicol. Appl. Pharmacol. 160:231-237.
- Dellmann, H.-D., (1993). Endocrine system. In: Textbook of Veterina Histology,4th edn (H.-D. Dellmanned).Philadelphia: Lea and Fabiger pp. 270–284.
- Raviola, E., (1994). Adrenal gland. In: Bloom and Fawcett, a Textbook of Histology (D. W. Fawcett ed). New York, London:Chapman& Hall, pp. 503–515.
- Junqueira, L. C., and J. Carneiro, (2005). In: Basic Histology: Textbook, and Atlas, 10th edn (in Croatian, Z<sup>\*</sup>. Bradamante and Lj. Kostovic'-Knez<sup>\*</sup>evic'eds). Zagreb: S<sup>\*</sup> kolskaknjiga.
- Sadler, T.W., (2000). Medical embryology . Lippincott Williams&Wilkins, Awolterskluwer company ,Philadelphia.Baltimore.New York:pp. 454
- Banks, J. W., (1993). Applied Veterinary Histology, 3rd edn. St.Louis, Baltimore, Boston, Chicago, London, Philadelphia, Sydney, Toronto: MosbyYear Book.
- Idler, D.R.,(1972). Steroids in nonmammlian vertebrates .Academic press ,New York.
- 10. James Croushaw, Holmes, W.N. and Loeb, S.L. (1974). fine structure of the adrenal gland in duck (AnasPletyrhynchos)

- Vukovic,S.Lucic H. Zivkovic,M.DurasGomereic, Gomereic ,T. and Galov,A. (2009). Histological structure of adrenal gland of the Bottlenose Dolphin (TursiopsStrunctus )and the Striped Dolphin (StenellaCoeruleoalba )from the Adriatic sea .Journal of veterinary medicine. AnatomiaHistologiaEmbryologia 39, 69\_66
- Boshier, D.P., Holloway and Liggins ,G.C. (1979). Growth and Cytodifferentiation of fetal lamb adrenal gland cortex prior to parturition, J.Anat., 130, 1, pp 97-111
- Irfan, A. M., Qureshi, A. S. and Tahir, M. S. (2004). Some histological observations on postnatal growth of rat adrenal gland with advancing age(A HRLM Study). International Journal of agriculture and biology 06- 2- 413-417
- Whitworth EJ, Kosti O, Renshaw D & Hinson JP (2003). Adrenal neuropeptides: regulation and interaction with ACTH and other adrenal regulators. *Microsc Res Tech* 61 259-67.
- Basha1,S.H. ; Kannan, T.A. 2 and GeethaR.c.(2009). Age related of the adrenal gland in japans quail (Coturnixcoturnix japonica). Tamilnadu J. Veterinary & Animal Sciences 5 (5) 198-202,
- Luna, L.G. (1968). "Manual of Histological Staining Methods of the Armed Forces Institute of Pathology". 3<sup>rd</sup> ed. McGraw-Hill Book Company. P:3-34.
- Aughey, E. and Frye, F.(2001). Comparative veterinary histology with clinical correlates. Mason publishing Ltd.page:149-165.
- Nagata, T.(2008). Electron microscopic radioautographic study on mitochondrial DNA synthesis in adrenocortical cells of developing and aging mice.J.chinese clinical medicine.3(11):609-620.
- Bacha, W.J. and Bacha, L.M. (2000). "Color Atlas of Veterinary Histology". 2nd ed. D. Balado. Lippincott Williams and Wilkins, Maryland, p: 163-174.

- 20. Mohammed,N.I.(2007). Anatomical and Histological study of Adrenal gland in Iraqi buffalo "Bubalusbubalis" with referring to the seasonal changes. MSc.thesis,veterinary medicine collage, Baghdad university.
- Eurell, J.A.(2004). Veterinary histology. Tenton new Media. Library of congress. P:34-36.
- Roy, M. K.; Sinha, R. D. and Prasad, J.(1987). Certain micrometric observation on the adrenal cortex of normal and vasectomized goats .Ind.J.Anim.Sci.57 (11) P: 1163-1165.