## **CASE REPORT**

# **Primary Orbital Yolk Sac Tumor**

# Adel Rabea Alsaadawi

#### **ABSRACT:**

PURPOSE:

To report unusual case of a girl with primary orbital yolk sac tumor.

# **METHODS:**

A 2.3 –year-old girl presented with left eye proptosis and supraorbital swelling. CT revealed evidence of left sided proptosis with soft tissue mass about 2.7x2.2cm in the posterior part of optic nerve complex and causing destruction of the medial wall of Lt. orbit and extended into Lt. nasal cavity and also extended few mm intra-cranially with enhancement in post contrast study, signs of new growth? optic nerve glioma? Neurofibroma?

#### **RESULTS:**

The microscopical examination showed proliferation of cuboidal cells with slight pleomorphism in a reticulated fashion, frequent Schiller-Duval bodies, and intracytoplasmic and extracellular hyaline droplets, the neoplastic cells express cytoplasmic alpha fetoprotein (AFP). Features consistent with yolk sac tumor.

### **CONCLUSION:**

Among common orbital masses in a childhood, yolk sac tumor must also be considered in the differential diagnosis of orbital mass with rapidly increasing size and adjacent bony destruction.

**KEYWORDS:** yolk sac tumor, AFP.

# **INTRODUCTION:**

Yolk sac tumor is a rare malignant germ cell neoplasm. Primordial germ cell migrate from yolk sac to genital ridge. Most tumors are therefore gonadal, usually occurs in infants testes and ovaries. While aberrant migration may occur. The orbit is an unusual location of the primary development of this neoplasm. (1,2,3) In the orbit they manifest by unilateral proptosis with or without restricted ocular motility, loss of vision, papilloedema, and congested retinal blood vessels.  $^{(3)}$   $\alpha$  fetoprotein had been used as a diagnostic and therapeutic follow up marker for gonadal yolk sac tumors. (4,5) We report a case of primary pure yolk sac tumor of the orbit in a girl, discussing the histopathological immunohistochemical finding.

Department of Pathology, Teaching Labs, Baghdad Medical City Comple

#### **CASE REPORT:**

A 2.3 –year-old girl presented with left eye proptosis and supraorbital swelling. there was no significant previous problems, her developmental history was uneventful.

Left orbital CT revealed evidence of left sided proptosis with soft tissue mass about 2.7x2.2cm in the posterior part of optic nerve complex and causing destruction of the medial wall of Lt. orbit and extended into Lt. nasal cavity and also extended few mm intra-cranially with enhancement in post contrast study, signs of new growth? optic nerve glioma? Neurofibroma?

Two weeks later, the eye was significantly exposed, debulking orbital mass biopsy done.

Histopathological examination showed irregular contoured glands and papillae covered by highly pleomorphic atypical cells surrounded by desmoplastic and inflammatory tissue reaction. the cells were stained immunohistochemically positive for CK and S-100 protein .weakly positive for NSE, while negative for desmine, actin, GFAP, and EMA, the overall picture in favour of metastatic poorly differentiated malignant tumour of the orbit.

Abdominal ultrasound and skeletal survey showed no significant finding, renal function tests, liver function tests, and bone marrow aspirate all were normal, S.LDH 306 u/l, Hb 11/5g/dl, WBCc 11.500/cmm, L 37%, N 56%, plt. 407.000/cmm.

Two weeks later, pathology slides and paraffin blocks referred to us at teaching Labs. Baghdad medical city complex for slide review consultation. The microscopical examination showed proliferation of cuboidal cells with slight pleomorphism in a reticulated fashion, frequent pseudo-papillary structures with central vessels (Schiller-Duval bodies), scattered mitotic figures, and intracytoplasmic and extracellular hyaline droplets, the neoplastic cells express cytoplasmic alpha fetoprotein (AFP). The histologic and immunohistochemical features consistent with yolk sac tumor. The patient started combined chemotherapy.

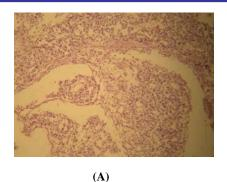

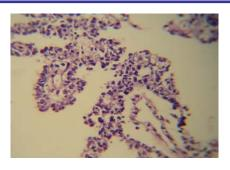

Fig. 1: (A) Loose reticular pattern and rounded papillary structures with central capillary are characteristic(original magnification x 200).

Fig. (B) :Also characteristic, Schiller-Duval bodies composed of cuboidal cell layer surrounding a fibrovascular core (original magnification x 400).



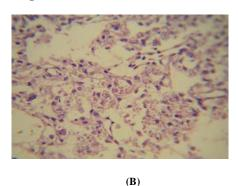

Fig. 2: (A) Demonstrating a microcystic area(original magnification x 200).. (B) Intracytoplasmic and extracellular PAS-positive hyaline droplets are nearly always present(original magnification x 400).

## **DISCUSSION:**

Few patients with extragonadal location of yolk sac tumor described. Extragonadal germ cell tumor of the head and neck comprise only 5% of benign and malignant germ cell tumors, with yolk sac tumor is the most common histopathological subtype (6) The presence of yolk sac tumor in extragonadal sites is difficult to explain. The theories include that, ectopic germ cells resulting from migration abnormalities and misplacement during embryogenesis. (7,8)

Since the first published report of yolk sac tumor of the orbit by Katz et al<sup>(9)</sup> in 1982, 13 orbital cases have been reported<sup>(6)</sup>. The patients presented between 3 months and 4 years of age, with eight of these patients had concomitant intracranial, nasopharyngeal, maxillary sinus, or pterygopalatine fossa extension.<sup>(6)</sup>

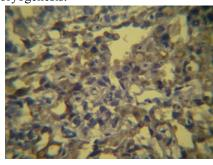

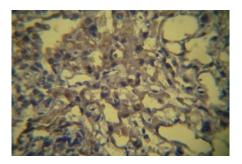

Fig. 3: (A & B)The tumor cells showed positive cytoplasmic immunostaining for AFP (original magnification x 400).

Microscopically, yolk sac tumor is rather typical, featured embryonic structures, intracytoplasmic and extracellular PAS-positive hyaline globules and pathognomonic Schiller-Duval bodies, (7) and AFP immunoreactivity(8).

Yolk sac tumor may present as single isolated histological entity or as a mixed germ cell tumor. The mixed form seems to be the most frequent in YST in the nasal cavity and in adults. The mixed form seems to be the most frequent in YST in the nasal cavity and in adults.

Yolk sac tumor is extremely malignant, tend to recur locally<sup>(12)</sup> and may present with early metastases in 50% of the cases. (13) Kusumakumari et al<sup>(10)</sup> suggested that extragonadal germ cell tumors have a worse prognosis than gonadal tumors. Although long-term follow up data are available in only a few cases, those tumors originating in the orbit may have a better prognosis compared with those originating at other extragonadal sites<sup>(8,14)</sup> as the result of early recognition. (2,7)

Radiotherapy was not effective for yolk sac tumors; adjunctive combined chemotherapy after aggressive surgical excision provided a relatively long disease-free survival. (6,8) Among common orbital masses in a childhood including rhabdomyosarcoma, optic glioma, metastatic neuroblastoma, lymphoma, teratoma, ruptured dermoid, and hemangimas, (1,6,7,14) yolk sac tumor must also be considered in the differential diagnosis of orbital mass with rapidly increasing size and adjacent bony destruction.

#### **REFERENCES:**

- **1.** Garrity JA, Henderson JW. Henderson's orbital tumors. 4th ed. Philadelphia (PA): Lippincott Williams & Wilkins; 2007: 366.
- 2. Devaney KO, Ferlito A. Yolk sac tumors (endodermal sinus tumors) of the extracranial head and neck regions. Ann Otol Rhinol Laryngol 1997;106:254-60.
- **3.** Kivela T, Tarkkanen A. Orbital germ cell tumors revisited: a clinicopathological approach to classification. Surv Ophthalmol 1994: 38:541-54.
- **4.** Tsuchida Y, Kaneko M, Yokomori K, Saito A, Yoshinori U, Endo Y,et al.Alphafetoprotein, prealbumin, albumin, alphalantitrypsin and transferrin as diagnostic and therapeutic markers for endodermal sinus tumors. J Pediatr Surg1976; 13: 25-9.
- Bonazzi C, Colombo N, Lissoni A, Pittelli MR, Bini S, Mangioni C. Alpha- fetoprotein in the management of germ cell tumors of ovary. J Nucl Med Allied Sci 1989;33:53-58.

- Hayyam K, Kadriye E B, and Gülnur G. Primary orbital endodermal sinus tumor(yolk sac tumor). Journal of AAPOS 2008;12:623-25.
- **7.** Margo CE, Folberg R, Zimmerman LE, Sesterhenn IA. Endodermal sinus tumor ( yolk sac tumor) of the orbit. Ophthalmology 1983;90: 1426-32.
- **8.** Mogaddam AS, Memar B, Aledavood A, Eslampoor A. Isolated orbital endodermal sinus tumor. Ophthal Plast Reconstr Surg 2007; 23:477-9.
- Katz NNK, Ruymann FB, Margo CE, Popejoy LA, LaPiana FG. Endodermal sinus tumor (yolk sac carcinoma) of the orbit. J Pediatr Ophthalmol Strabismus 1982;19:270-4
- **10.** Kusumakumari P,GeethaN, ChellamVG, et al. Endodermal sinus tumors in the head and neck region. Med Pediatr Oncol 1997;29:303-7.
- **11.** Bernardo F, Jonathan B M, Ricardo L. C, et al. Yolk sac tumor in the nasal cavity. American Journal of Otolaryngology–Head and Neck Medicine and Surgery 2008;29: 250–54
- **12.** Gangopadhyay K, McArthur PD, Martin JM, et al. Endodermal sinus tumor of the maxillary sinus: a case report. Ear Nose Throat J 1999;78:376-7, 381-2.
- **13.** Khunamornpong S, Siriaunkgul S, Suprasert P, et al. Yolk sac tumor of the vulva: a case report with long-term disease-free survival. Gynecol Oncol 2005:971:238-42.
- **14.** Appignani BA, Jones KM, Barnes PD. Primary endodermal sinus tumor of the orbit: MR findings. AJR Am J Roentgenol 1992;159: 399-401.