#### **CASE REPORT**

# Solid-Pseudopapillary Tumors of the Pancreas

## Raafat Raoof Ahmed, Ali Zamil Mushettet, Ahmed Hussein, Moayad Kadhum Al-Nakeeb

#### **BACKGROUND:**

Solid-pseudopapillary or solid-cystic papillary tumors are rare tumors of the pancreas which has special characters that they rarely metastasize and the patient usually enjoys long term survival. This is a case report of a fifty years female who had cystic tumor involved the pancreatic tail and she underwent distal pancreatectomy with splenic preservation, the histology study revealed solid pseudopapillary tumor of pancreas.

**KEYWORDS**: solid pseudopapillary tumor, pancreatic cystic tumor, distal pancreatectomy.

#### **INTRODUCTION:**

Solid-pseudopapillary tumors (SPTs) of the pancreas were first described by Frantz in 1959<sup>(1)</sup>. Since being reclassified by World Health Organization WHO in 1996, SPTs of the pancreas are an internationally accepted entity <sup>(2)</sup>. However, these tumors are rare and account for 1-2% of all primary tumors of the pancreas <sup>(3)</sup>. They are also called papillary cystic neoplasm, solid-cystic papillary tumor or Gruber-Frantz tumor, and they confined to the pancreas in 85% of patients <sup>(4)</sup>. Most of these tumors are found in young women in the second or third decade. Rarely these tumors were seen in children <sup>(5)</sup>.

SPTs are histologically, clinically and prognostically quite distinct from the more common pancreatic ductal adenocarcinoma. These neoplasms are of low malignant potential and their prognosis is extremely good unlike other tumors of the pancreas, and even the 10-15% of patients with liver or peritoneal metastasis from SPTs commonly enjoy long term survival <sup>(6)</sup>. This paper was designed to report a case of SPT of the pancreas to increase our knowledge about this rare tumor.

Gastro-Enterology and Hepatology Teaching Hospital Baghdad.

#### **CASE REPORT:**

A fifty years old female, admitted to the surgical department of the Gastroenterology and Hepatology Teaching Hospital Baghdad-Iraq, presented with vague upper abdominal pain of one year duration, otherwise she had good appetite, no fever or weight loss with normal bowel habit. The physical examination revealed tender vague left hypochonderial mass. Biochemical and hematological investigations were unremarkable.

Abdominal US revealed a well defined complex mass mainly cystic component with septations  $70 \times 75$  mm. in diameter at pancreatic tail, raising the suspicion of mucinous tumor of the pancreas. Abdominal CT scan showed a multiloculated cystic mass involve the body and tail of the pancreas which has peripheral enhancement after IV contrast (Figure 1).

On exploration there was a well defined cystic mass involving the body and tail of the pancreas intimately contact to splenic hilum (Figure 2). After careful separation of the mass from the splenic capsule and vessels with ligation and division of some short gastric vessel, distal pancreatectomy with splenic preservation was then possible.

Macroscopically the mass has well defined capsule containing brownish hemorrhagic fluid. On cut section there was a grayish white papillary projection. Microscopic examination revealed the tumor was very cellular and well-circumscribed without involvement of adjacent pancreas. Tumor cells were arranged in solid sheets and pseudopapillae, they were uniform, small to medium sized, polygonal with acidophilic cytoplasm and bland vesicular ovoid nuclei. The tumor separated from the normal pancreas with a well defined fibrous capsule without transgression of the capsule was seen (figure 3).

The patient regained oral intake after 24hours, the drain removed after 72hours, and discharged well on the  $5^{th}$  postoperative day.

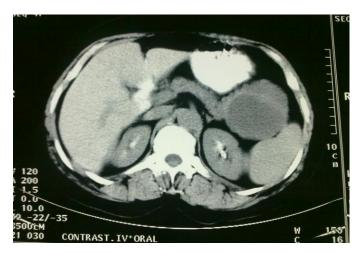

Figure 1: Abdominal CT scan revealed cystic tumor at the tail of pancreas.

#### **DISCUSSION:**

A solid pseudopapillary tumor of the pancreas is a rare neoplasm of low malignant potential  $^{(7,8)}$ . It accounts of 1.8% of patients underwent pancreatic resection  $^{(9)}$ , from 0.2% to 2.7% of all primary pancreatic neoplasms  $^{(8)}$ , and 9 % of patients with peripancreatic malignancy  $^{(7)}$ .

It occurs predominantly in females, that is about 90% of patients found in case series were females  $^{(9,10,11,12)}$ . The age of presentation ranging from 21-39 years old  $^{(9,10)}$ 

The clinical presentation of SPT can be clustered in three categories: nonspecific abdominal complaints, abdominal mass or fullness, and incidental radiological findings  $^{(7,10)}.$  Abdominal pain was the predominant presenting symptoms  $^{(7,9,10)}.$  Solid pseudopapillary tumor can develop in the entire gland, but it is slightly predominant in the pancreatic corpus and tail  $^{(9,13,14)}.$  Robert et al  $^{(7)}$  reported 33.3% in the head, 25% in the body and 42% in the tail, while de Castro et al  $^{(9)}$  reported 42% in the head, 50% in the corpus/tail and central in 8.3%. In children, however, it can be more frequently found in the head of the pancreas  $^{(15,16)}.$ 

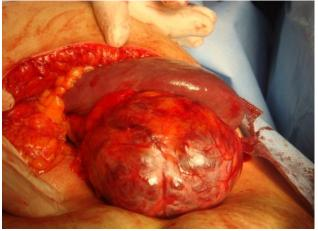

Figure 2: Operative photo showed the mass at tail of pancreas intimately in contact to the hilum of spleen after its mobilization

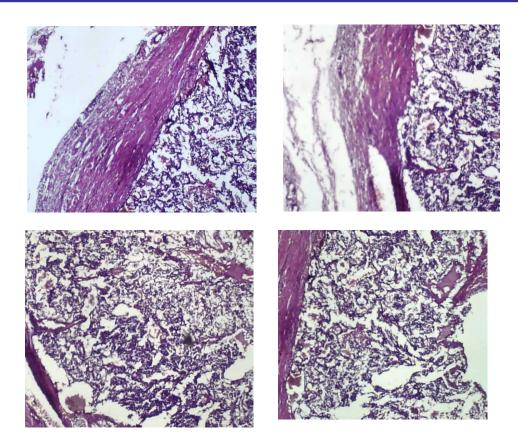

Figure 3: The tumor comprised branching pseudopapillary structures, solid sheets of fairly uniform cells with well defined capsule

The mean size of the tumor is variable, between 5.9 cm and 12.5 cm <sup>(7,9,10,17)</sup>. The typical ultrasonographic features of SPT includes a heterogeneous, encapsulated mass with solid echogenic and cystic hypoechoic components as well as peripheral calcifications, and displacement of surrounding structures <sup>(18,19,20)</sup>. The characteristic features of SPT on CT are a well-defined, low-attenuation mass with peripheral enhancement and complex cystic components with areas of necrosis and internal hemorrhage <sup>(9,21)</sup>. Differential diagnosis of SPT in young women with a solid and/or cystic pancreatic mass—based on the imaging modalities discussed above—would include serous cystic neoplasm, pancreatic endocrine tumors, cystadenoma, traumatic pseudocyst, acinar cell carcinoma, pancreatic lymphoma, papillary mucinous carcinoma, pancreatic

pseudocyst, hydatid cyst, hepatoma, and hemangioma  $^{(9,21,22)}$ .

Metastatic disease does occur with SPTs with only 20 previously reported cases<sup>(9,19,23)</sup>, the most common site of distant disease is the liver, very rare cases of peritoneal spread (n=4) and lymph nodes metastases (n=5) had reported <sup>(7)</sup>, also there were patients found to have unresectable disease at initial presentation because of vascular invasion <sup>(7)</sup>

The mainstay of therapy is surgical resection, since this will achieve microscopic clear margins in most of the patients with more than 95% cure rate <sup>(12)</sup>. It is, however, recommended to make sure that the resection margins are tumor free, different types of operations done; distal pancreatectomy with or without splenectomy<sup>(9,11,17)</sup>, central pancreatectomy, central enucleation<sup>(20)</sup>, and duodenopancreatectomy<sup>(24)</sup>.

#### **CONCLUSION:**

SPTs should be put in differential diagnosis of cystic tumors of pancreas, and curative resection will be the best management.

#### **REFERENCES:**

- **1.** Frantz VK. Tumors of the pancreas. In: Atlas of Tumor Pathology. Washington, DC: Armed forces institute of pathology 1959: 32-3.
- Compagno J. Oertel JE, Kemzar M. Solid and papillary epithelial neoplasm of the pancreas, probably of small-duct origin; a clinicopathological study of 52 cases. Lab Invest 1979; 40: 248-49.
- 3. Kaufman SL, Reddick RL Stiegel M, Wild RE Thomas CG Jr. Papillary cystic neoplasm of the pancreas: a curable pancreatic tumor. World J Surg 1986;10: 851-9.
- **4.** Zinner MJ, Shurbaji MS, Cameron JL. Solid and papillary epithelial neoplasms of the pancreas. Surgery 1990; 108: 475-80.
- 5. Oertel JE, Mendelsohn G, Compagno J. Solid and papillary epithelial neoplasms of the pancreas. In: Pancreatic tumors in children. Dordrecht, the Netherlands: Martinus Nijhoff, 1982: 167-71.
- Cappellari JO, Geisinger KR, Albertson DA, Wolfman NT, Kute TE. Malignant papillary cystic tumor of the pancreas. Cancer 1990; 66: 193-8.
- Robert C.G.Martin, David S.Klimstra, Murray F.Brennan et al. Solid Pseudopapillary Tumor of the Pancreas: A Surgical Engima? Annals of surgical oncology 2002; 9:35-40
- **8.** Kosuke Mima, Masahiko Hirota, Shinya Abe et al. Small Solid Pseudopapillary Tumor of the Pancreas in a 32-Year-Old Man: Report of a Case. Surg Today 2010; 40:772–7763.
- 9. De Castro SMM, Singhal D, Aronson DC, Busch OR, van Gulik TM, Obertop H, Gouma DJ. Management of solid pseudopapillary neoplasms of the pancreas: a comparison with standard pancreatic neoplasms. World J Surg 2007; 31:1129–34.
- László Romics Jr., Attila Oláh, Tibor Belágyi et al. Solid pseudopapillary neoplasm of the pancreas—proposed algorithms for diagnosis and surgical treatment. Langenbecks Arch Surg 2010; 395:747–55.

- **11.** T. Hagerl, A. Königsrainer, I. Gassner et al. Solid-pseudopapillary tumor of the pancreas in a 12-year-old girl 7 years follow-up and histopathological reevaluation: Case report and subject review. Eur Surg 2010; 42: 96–102.
- **12.** Miglani Ripan K, Nagesh N. S, Murthy Divakar S. Et al. Solid pseudopapillary tumor of pancreas: A rare Neoplasm. Indian J Surg. 2010; 72:158–60.
- **13.** Klimstra DS, Wenig BM, Heffess CS. Solid-pseudopapillary tumor of the pancreas: a typically cystic carcinoma of low malignant potential. Semin Diagn Pathol 2000;17:66–80.
- **14.** Panieri E, Krige JE, Bornman PC, Graham SM, Terblanche J, Cruse JP Operative management of papillary cystic neoplasm of the pancreas. J Am Coll Surg 1998; 186:319–24.
- **15.** Lee SE, Jang JY, Hwang DW, Park KW, Kim SW. Clinical features and outcome of solid pseudopapillary neoplasm: differences between adults and children. Arch Surg 2008;143:1218–21.
- 16. Rebhandl W, Feiberbauer FX, Puig S, Paya K, Hochschorner S, Barlan M, Horcher E. Solidpseudopapillary tumor of the pancreas (Frantz tumor) in children: report of four cases and review of literature. J Surg Oncol 2001;76:289– 96.
- **17.** Antonio Crucitti, Ugo Grossi, Piero Giustacchini Et al. Solid pseudopapillary tumor of the pancreas in children: report of a case and review of the literature. Updates Surg 2010; 62:69–72.
- **18.** Papavramidis T, Papavramidis S. Solid pseudopapillary tumors of pancreas: review of 718 patients reported in English literature. J Am Coll Surg 2005;200:965–72.
- **19.** Madan AK, Weldon CB, Long WP, Johnson D, Raafat A. Solid and papillary epithelial neoplasm of the pancreas. J Surg Oncol 2004; 85:193–98.
- **20.** H. Bektas, U. Werner, S. Kaaden et al. Solid-pseudopapillary tumor of the pancreas a rare and frequently misdiagnosed neoplasm. Langenbeck's Arch Surg 1999; 384: 39–43
- **21.** Mortenson MM, Katz MH, Tamm EP, Bhutani MS, Wang H, Evans DB, Fleming JB Current diagnosis and management of unusual pancreatic tumors. Am J Surg 2008; 196:100–13.
- **22.** Tipton SG, Smyrk TC, Sarr MG, Thompson GB. Malignant potential of solid pseudopapillary

### TUMORS OF THE PANCREAS

- neoplasm of the pancreas. Br J Surg 2006; 93:733–37.
- 23. Salla C, Chatzipantelis P, Konstantinou P, Karoumpalis I, Pantazopoulou A, Dappola V. Endoscopic ultrasoundguided fine-needle aspiration cytology diagnosis of solid pseudopapillary tumor of the pancreas: a case report and literature overview. World J Gastroenterol 2007; 13:5158–63.
- **24.** Ali Aminian, Rasoul Mirsharifi, Sima Moulavi, Habibollah Dashti, Fouzeyah A. H. Ali, Abbas Alibakhshi. Solid pseudopapillary tumor of pancreas. Indian J Surg 2010; 72: 161.