Histopathological and Immunohistochemical Study of Giant Cell Granuloma of the Jaw and Giant Cell Tumor of Long Bones (Comparative Study)

Omar A. Kader* ,Bashar H. Abdullah*, Luay Edward. M**

ABSTRACT:

BACKGROUND:

Central giant cell granuloma (CGCG) and peripheral giant cell granuloma (PGCG) are tumor like lesions that affect jaw bones, while giant cell tumor (osteoclastoma) is a tumor that affects the long bones (e.g. tubular bones). Its affection of the jaw bones is a matter of debate. Both are very similar in their histopathological features while they vary in their clinical behavior. GCT shows a more aggressive behavior than GCG.

OBJECTIVE:

To evaluate the expression of (Proliferating cell nuclear antigen) and (P53) in peripheral and central giant cell lesion of the jaw and giant cell tumor of long bones with correlation to histopathological parameters.

METHODS:

A total of 17 (GCT), 15 (CGCG) and 16 (PGCG) cases where enrolled in this study. Immunohistochemical staining with PCNA and P53 monoclonal antibody was performed. **RESULTS:**

A non-significant difference in proliferative activities was recorded among different histological giant cell lesion subtypes. Giant cell granuloma expressed the same proliferative potential to that of giant cell tumor, moreover PCNA expression was not statistically correlated to different histopathological paramters of lesion subtype.

On the other hand. The anti-apoptotic potential of giant cell granuloma which expressed by anti P53 monoclonal antibody was the same of that of giant cell tumor.

CONCLUSION:

Results of this study proved that the biological behavior namely P53 and PCNA activities was comparable between giant cell lesions and giant cell tumor. This suggest that these two conditions may act as one disease entity with a spectrum of clinical behavior, possibly due to certain differences in anatomical location which by itself affect its biological behavior. This hypothesis needs further verification concerning the clonality of the lesion to be accepted or refused.

KEY WORD: central giant cell granuloma, Peripheral giant cell granuloma, Giant cell tumor

INTRODUCTON:

Many lesions of the jaws contain giant cells, they include Peripheral giant cell granuloma, Central giant cell granuloma, aneurismal bone cyst, brown tumor of hyperparathyroidism and early stage of cherubism. Giant cell granuloma which is a benign bone lesion that occurs mainly in the jaws are not tumor but tumor like conditions, the cause of tumor like

condition is chronic truma with superimposed infection. Giant cell granuloma presents either as central or peripheral giant cell granuloma (osteoclastic type). They are of unknown origin located more frequently in the mandible than maxilla, occurring in the 2^{nd} and 3^{rd} decades of life. Females are more frequently affected than males ^(7, 14).

PGCG is the most common giant cell lesion of the jaws. It arises from periosteum or periodontal membrane as a slowly growing mass that may increase in size and interfere with eating ^(2, 3). On the other hand giant cell tumor is a low grade locally

aggressive malignant neoplasm that develops within the long bone and apparently arises from the mesenchymal cells of the connective tissue frame work. These cells differentiate into fibroblast-like stromal components and multinucleated cells of osteoclastic type $^{(4,5,\ 16)}$.

^{*}College of Dentisry-University of Baghdad. **College of Medicine-University of Baghdad.

The histological features of each of these lesions are markedly similar although they vary substantially in their clinical behavior. However, sometimes they switch from relatively indolent growth pattern to become rapidly enlarging and destructive one with recurrence tendency. Controversy still exists whether the CGCG that occurs in the jaws is a true neoplasm and identical to those occurs in the long bones ^(6,7,15). Central giant cell granuloma has two variants one granuloma and the second as tumor.

The majority of investigators now acknowledge that although most are not aggressive, lesions do occasionally occur in the jaws that are identical to the aggressive, high grade lesions that are some times found in the extremities, when this type occurs, the lesion should be referred to as CGCT. $^{(8, 3)}$.

Therefore this study was conducted on GCL (CGCG, PGCG of the jaws and GCT of long bones) for the evaluation of the molecular mechanisms responsible for the biological behavior, to compare what is considered as a tumor i.e. GCT, with what is considered as a reactive granulomatous lesion (CGCG and PGCG). This was the main objective which was performed by characterizing biological markers associated with proliferation (PCNA) and apoptotic potential (p53) by means of immunohistochemistry.

MATERIAL AND METHODS:

Fourty eight giant cell lesion cases diagnosed in department of pathology in both college of dentistry (Baghdad University) and medicine during the period 2000 to December 2006.

The (H&E) stained slides for all cases were reviewed by two histopathologists. The positive control slides were prepared from 12 blocks of patients having tissue known to contain the target antigen against which the primary antibodies used in this study was reactive.

Nine of these blocks of patient having sequamous cell carcinoma, one block having breast carcinoma, while the other one was for a patient having Burkitts lymphoma.

Immunohistochemical expression recorded in percentage of stained stromal cells more than 5% as

positive low expression, while moderate expression of 25%-50%, and percent more than 50% considered as high expression. Positive expression of P53 and PCNA proteins in stromal cells gives clear cut nuclear staining. Histopathological examination includes counting of mitoses, number of giant cell, number of nuclei per giant cells and necrosis.

RESULTS:

PCNA positive expression was detected in 29 of the studied group of patients (60.41%), while 19 (39.58%) patients were considered negative for

PCNA either because of complete absence of any nuclear staining or the present of positive stromal cells less than 5% between them as illustrated in table (2).

P53 positive staining was detected in 4 out of 31 cases of giant cell lesion (12.90%), three cases that showed a low expression were central giant cell granuloma. and the remaining

one case that showed high expression was peripheral giant cell granuloma. While 4 out of 17 cases of giant cell tumor (23.52%) were positive for p53 proteins (2 cases showed low expression and other 2 cases showed high expression).No significant difference was shown between them as shown in table (3).

Evaluating the results of P53 and PCNA expression for all giant cell lesion subtypes in relation to various histopathological parameters showed no correlation between them with the exception of one moderate direct correlation between p53 expression and the mitotic index of giant cell tumor of long bones (Rvalue=0.532) as demonstrated in table (1). Moreover a non-significant difference was found between giant cell lesion subtypes in relation to various histopathological parameters (number of giant cell, nuclei per giant cell and mitotic index) as shown in table (4).

DISCUSSION:

Many researchers considered that GCG (CGCG and PGCG) and GCT share a number of similarities and dissimilarities with respect to their histological features. They found that there was no significant histological difference between them with the exception of necrosis which was higher in giant cell tumor. The results of this study confirmed this finding with others ^(12,13) where by necrosis which was demonstrated in 6 cases 12.5% of giant cell tumor, while it was in 4.16% (2 cases) of GCG

Thus, it appears that understanding the molecular mechanism of CGCG is important for the explanation of its clinical behavior. Accordingly based on the clinical and radiographical features, a group of investigators have divided the CGCG into two categories Aggressive lesions which are characterized by pain, rapid growth, cortical perforation, root resorption and marked tendency to recur, and a non-aggressive lesions which exhibit few or no symptoms are of slow growth and do not show cortical perforation or root resorption of teeth involved in the lesion ⁽⁷⁾.

Similar to the present study, Pogrel with Kaban and Dodson in 2003 ^(4, 5) presented a comparison on CGCG of the jaws with GCT of long bones and giant cell reparative granuloma of small bones indicated that these lesions are histologically and a pathogenetically similar.

The histopathogenesis of these lesions appear to be nearly identical and the biological behavior of CGCG of the jaws is more closely aligned with GCG of small bones than with the more aggressive GCT of long bones $^{(12, 13, 18)}$.

It's worthy here to mention that according to the similarity of the biological behavior of CGCG of the jaw with that of GCT of long bones, CGCG of the jaw may be considered

as a low grade tumor and the differences between both may be due to the variations in the anatomical sites, since the presence of the teeth in addition to the histological structure of the jaw bone and bone marrow activity, could influence the biological behavior of CGCG comparatively.

Noteworthy, that one of the cases that has been diagnosed initially as CGCG kept recurring despite treatment and produced nodal metastasis after 4 years of presentation yielded very high p53 expression and positive PCNA expression. Therefore these findings suggested that, high p53 expression may alert us to a more aggressive clinical behavior.

Finally, it should be pointed that the recurrence rate of CGCG and GCT was 40%-45.5% ⁽¹⁷⁾ and that of PGCG was 10% or more ^(1,19). Similar recurrence rates (11%-49%) were reported for CGCG by ^(20,21) and that of GCT was 40%-60% ⁽²²⁾. This support the hypothesis that what is considered giant cell granuloma is actually a tumor process with a spectrum of biological behavior.

CONCLUSION:

1- A non-significant correlation was observed in this study between the proliferative activity using (PCNA and P53 as antiapoptotic) of different lesion subtypes with various histopathological parameters (number of giant cells, number of nuclei per giant cells and mitotic index).with the exception of one moderate direct correlation between p53 expression and the mitotic index of G.C.T. of long bones.

Suggestions:

1.Long-term follow up studies of the recurrent giant cell lesions of the jaws cases to elucidate the prognostic value of PCNA and p53 as proliferative and apoptotic markers in these lesions including large number of cases.

2.Giant cell lesions of the jaw require careful surgical treatment and contenuous follow-up to determine its prognosis.

3.Further detailed studies on different immunohisochemical markers that

deal with cell cycle, pro and anti-apoptotic, angiogenic and other invasive properties, must be performed to provide precise molecular information for these lesions.

4.Molecular studies on osteoprotegrin proteins (inhibition of resorption) with ligands (initiation of resorption) and its receptor protein (RANK) which is responsible for the osteoclastogenesis of G.C.L. are highly recommended for these clinical entities to highlights some information about their biological behavior.

Table 1: Correlation coefficient between p53 and PCNA expression with different histopathological parameters
for all lesion subtypes

		PCNA		P53		
Lesion types	Variables	R	P-value	R	P-value	
	No. of Giant	-0.047	0.868	0.246	0.377	
C.G.C.G	No.of nuclei	-0.343	0.210	-0.283	0.306	
	Mitotic Index	0.326	0.236	0.307	0.266	
P.G.C.G	No.of Giant	0.378	0.149	-0.305	0.250	
	No.of nuclei	0.034	0.900	-0.218	0.417	
	Mitotic Index	-0.228	0.395	-0.082	0.764	
	No. of Giant	-0.351	0.167	-0.196	0.451	
G.C.T	No.of nuclei	-0.111	0.672	-0.143	0.583	
	Mitotic Index	0.081	0.759	0.531*	0.028	

***** : Significant difference.

Lesion type	Ν	Mean % ± SD	t-test	P-value	Sig.	
CGCG	15	14.333±20.440	1.228	0.229	N.S	
PGCG	16	7.688±6.954	1.228	0.229	C. M	
CGCG	15	14.333±20.440	0.949	0.350	N.S	
GCT	17	9.059±9.810	0.949	0.550		
PGCG	16	7.688±6.954	0.461	0.648	N.S	
GCT	17	9.059±9.801	01.01	0.0.0	1.1.0	
CGCG+PGCG	31	10.903±15.184	0.451	0.654	N.S	
GCT	17	9.059±9.801	0.431	0.034		

 Table 2: Statistical differences (T-test) in PNCA expression between different histological types

N.S: Non Significant difference

Table 3: Chi-square test between p53 expression and giant cell lesion subtypes

Giant cell lesion	P53 expression		Chi-Square test	P-value	Sig.
type	+ve	- ve	Chi-Square test	I -value	Sig.
Granuloma	4	27	0.893	0.345	N.S
Tumor	4	13	0.895		

N.S: Non Significant difference.

 Table 4: T- test difference between any two of lesion types and histopathological parameters (no. of giant cells, no. of nuclei and mitotic index

	Lesion type	Ν	Mean % ± SD	T-test	p- value	Sig.
Lesion types and	CGCG	15	3.787 ± 1.987	0.04	0.35	N.S
mitotic index	PGCG	16	3.112 ± 1.250	0.94		
	CGCG	15	3.787 ± 1.987	1.02	0.22	NC
	GCT	17	2.862 ± 3.066	1.02	0.32	N.S
	PGCG	16	3.112 ± 1.999	0.28	0.78	N.S
	GCT	17	2.862 ± 3.066	0.28	0.78	IN.5
	CGCG+PGCG	31	3.440 ± 1.990	0.70	0.49	N.S
	GCT	17	2.862 ± 3.066	0.70	0.49	IN.5
Lesion types and	CGCG	15	9.933 ± 1.870	1.328	0.194	N.S
no. of nuclei per	PGCG	16	10.688 ± 1.250	1.526	0.194	11.5
giant cells	CGCG	15	9.933 ± 1.870	1.298	0.204	N.S
	GCT	17	13.765 ± 11.278			
	PGCG	16	10.688 ± 1.250	1.084	0.287	N.S
	GCT	17	13.765 ± 11.278	1.064		
	CGCG+PGCG	31	10.323 ± 1.600	1.683	0.099	N.S
	GCT	17	13.765 ± 11.278	1.065	0.099	11.5
	CGCG	15	5.800 ± 12.65	0.255	0.801	N.S
	PGCG	16	5.938 ± 1.692			
Lesion types and	CGCG	15	5.800 ± 1.265	0.559	0.581	N.S
no. of giant cells	GCT	17	6.159 ± 1.345			
	PGCG	16	5.938 ± 1.692	0.229	0.821	N.S
	GCT	17	6.059 ± 1.345			
	CGCG+PGCG	31	5.871 ± 1.477	0.434	0.666	N.S
	GCT	17	6.059 ± 1.345			

N.S: Non Significant difference.

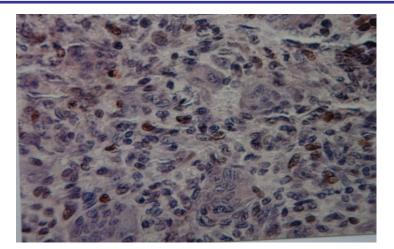

Figure 1: Positive IHC staining of anti(PCNA) antibody in stromal cells of CGCG showing nuclear staining.

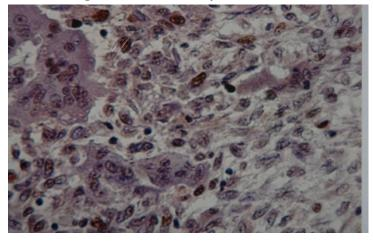

Figure 2: Positive IHC staining of anti (PCNA) antibody in stromal cells in GCT (40X) showing nuclear staining.

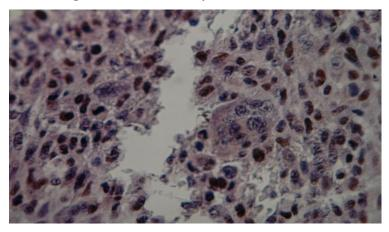

Figure 3: Positive IHC staining of anti (PCNA) antibody in stromal cells in PGCG (40X) showing nuclear staining.

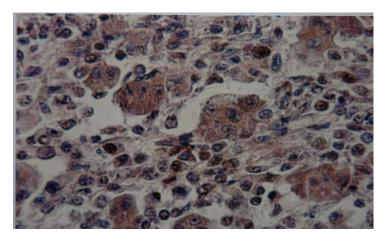

Figure 4 :IHC staining wiht anti(P53)antibody in stromal cells in CGCG of the jaws(40x) showing nuclear staining.

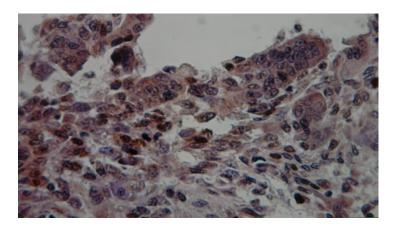

Figure 5: Positive IHC staining with anti (P53) antibody in stromal cells in PGCG of the jaws (X40) showing nuclear staining.

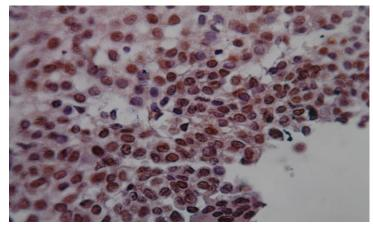

Figure 6: Positive IHC staining with anti (P53) antibody in stromal cells in GCT of the maxillary jaw (X40) showing nuclear staining.

REFRENCES:

- Neville, B.W ; Damm, D.D : Bouqout, J.E. Oral maxillo facial pathology. WB. Saunders Company. 2005.
- **2.** Mighell, A.J.: Robiuson, P.A.; Hume, W.J. Peripheral giant cell granuloma, a clincal study of 77 cases from 62 patients and literature review. Oral Dis.1995:12-9.
- **3.** Sapp, J.P. ; Eversol, L.R ; Wysocki, G.P. : Bone lesions/ Central giant cell granuloma. In : Contemporary Oral and Maxillofacial pathology Mosby year Book, Inc. 1997:112-13.
- **4.** Pogrel, M.A. Calcitonin therapy for central giant cell granuloma. J oral Maxillofacial Surg. 2003 ;61:649.
- Kaban, LB; Dodson.; Troulis, MJ; Ebb, D. Antiangiogenic therapy with interferon alpha for giant cell lesions of the jaws. J. Oral Maxillofac. Surg 2003;61:653-54.
- **6.** Boulaich, M.; Benbouzid, M.A. Lazrak, A.; Benchaqroun, L.; Jazouli, N; Mahassini, N; Saidi, A; Kzadri, M. Central giant cell reparative granuloma of the jaw. Rev. Stomatol. Chir. Maxillofac.1995;96:8-12.
- Neville, B.W ; Damm, D.D : Bouqout, J.E. Oral maxillo facial pathology. WB. Saunders Company. 2009.
- Bertoni,F. ;Present, D. ; Sudanese, A. ; Baldini,N. ; Bacchini,P. ; Campanacci M. Giant cell tumor of bone with pulmonury metastases. Six case reports and review of the literature. ClinOthop 1988;237:275-85.
- **9.** Kimball, J.B. Kimball text book of biology,sixth edition, WMC. Brown, 1994:254-83.
- **10.** Leo, S.N.; Park, C.K.; Sung, C.O. et al. Correlation of mutation and immunohistochemisrty of p53 in hepatocellular carcinoma in Korean people.J. Korean Med Sci, 2002;17:801-5.
- Alves, C. Pires, F.R. de Almedia, O.P.; Lopes, M.A.; Kawalski, L.P. PCNA, Ki67 and p53 expression in submandibular salivary gland tumors. Int, J. Oral Maxillofac. Surg. 2004;33:593-97.
- **12.** Itonaga, I.; Schuzle, E.; Burge, P.D. et al. Phenotype cgaracterization of mononuclear and multinucleated cells of giant cell reparative granuloma of small bones. J. Pathol 2002;30:198.
- **13.** Liu, B.; Yu, S.F.; Li,J.J. Multinucleated giant cells in variuos forms of giant cells containing lesions of the jaws express features of osteoclasts J Oral Pathol Med 2003;32:367.

- **14.** Corso, E.DE.; Politi, M.; Marchese, M.R.; Pirronti, T.; Ricci, R.; Paludetti, G.Advanced giant cell reparative granuloma of the mandible : radiological features and surgical treatment. Case report. Acta Otorhinolaryngol Ital. 2006;26:168-72.
- **15.** Bilodeau, E.; Chowdhury, K.; Collins, B. A case of recurrent multifocal central giant cell granulomas. Case report. Head and Neck Pathol. 2009;3:174-78.
- Lanza, A.; Laino, L.; Rossiello, L.; Perillo, L.; Ermo, A.D. and Cirillo, N. Giant Cell Tumor of the Jaw Mimicking Bone Malignancy on 3 Dimensional (3D) Computed Tomography Reconstruction. J. Open Dentistry. 2008;2:73-77.
- 17. Al Sheddi, M.; Mosadomi, H.; Al Dayel,F.Central giant cell granuloma of the jaws and giant cell tumor of long bones . A clinicopathologic, cytometric, and immunohistochemical comparative study .J. Oral Surg Oral Med Oral Pathol Oral Radiol and Endodontology. 2004;98:195-96.
- **18.** Zheng, M.H.; Robbins, P.; Xu, J. et al. The histogenesis of giant cell tumor of bone: A model of interaction between neoplastic cells and osteoclasts. Histol Histopathol. 2001;16:297.
- **19.** Smith, B.R.; Fowler, C.B.; Svane, T.J.: Primary hyperparathyroidism presenting as a peripheral giant cell granuloma. J Oral Maxillfac Surg 1988;46:65-69.
- **20.** Whitaker, S.B.; Waldron, C.A. Central giant cell lesions of the jaws. Oral Surg Oral Med Oral Pathol. 1993;75:199-208.
- **21.** Stavropoulos, F.; Katz, J. Central giant cell granulomas: a systematic review of the radio graphic characteristic with the addition of 20 new cases. Dento maxillofac Radiol 2003;31:213-7.
- Dorfman, H.D.; Czerniak, B. Giant cell lesions. In: Dorfman H.D.; Czerniak, B. eds. Bone Tumors. St Louis, Mo: Mosby, 1998; 559-606.