

Avian infectious bronchitis detection in broiler-chickens in Babylon Province

Kifah Rasmi Jasim

Israa Najm Abdullah Al-Ibadi

Department of pathology and poultry diseases, College of Veterinary Medicine, University of Al-Qadisiyah, Iraq.

Corresponding author: Israa Najm Abdullah Al-Ibadi

Email: Esraa.najm@qu.edu.iq

Abstract

Avian infectious bronchitis (AIB) causes economic losses in many flocks of poultry; the causative agent is the avian coronavirus which belongs to coronaviridae that causes multiple diseases in the human and animals. AIB is one of the main causes of economic harm; it causes respiratory disease, lesions, as well as decline in egg production with deformity. Infectious bronchitis virus IBV has many serotypes without creating cross-protection against each other. This study aimed to detect IBV infection in broiler flocks in Babylon province depending on the clinical symptoms, postmortem lesions, IBV Rapid kit, and real-time polymerase chain reaction rt-PCR. Fifty broiler flocks were shown respiratory signs, a rapid examination was performed using the IBV Rapid kit, 13 flocks revealed positive results, Samples were collected from the trachea and the kidney for RNA extract then complementary DNA cDNA synthesis, the result-product entered a real-time PCR with XCE2+ and XCE2- Primers, only 7 samples showed positive results.

Keywords: Broiler, Coronavirus, Infectious bronchitis.

Introduction

Coronaviruses are widely spread in the world, highly contagious, and incredibly infectious. These can cause respiratory, enteric, and hepatic disease in some cases and neurological disorders in a wide variety of animals and humans (1). Infectious bronchitis virus, the prototypic coronavirus, has a Al-Qadisiyah Journal of Veterinary Medicine Sciences (P-ISSN 1818-5746/ E-ISSN 2313-4429) www.qu.edu.ig/journalym



significant economic effect on the poultry industry, resulting in a loss of millions of dollars per year worldwide due to the rejection of chickens contaminated with the virus (2). It is difficult to control on disease because they have a broad genetic diversity, weak crossprotection between the different strains, and a high mutation rate (3). Vaccination programs are widely used by the poultry industry to monitor outbreaks and prevent infections (4). Vaccine have, however, been implicated in causing outbreaks because viruses isolated from flocks experiencing respiratory outbreaks are often the same serotypes as vaccines (5). Antigenic variation between strains allows the virus to escape extensive vaccination programs (6). There are several diagnostic methods to distinguish IBV some of them give a suspected result, such as clinical signs and post-mortem, to confirm this, laboratory methods such as detection by PCR or genetic sequencing are relied on.

Materials and methods

Investigated flocks

Fifty flocks were visited in Babylon Governorate during the period from October 2020 to February 2021, chickens of flocks suffered from respiratory signs with high mortality. All birds were vaccinated with IBV vaccine H120, 491 vaccine strains.

Primary diagnosis

Both clinical signs and post mortem finding were relied upon the first expected diagnosis of infectious bronchitis (IB) in the visited flocks.

Detection of IBV by rapid kit

A deleted rapid kit was used to confirm the primary diagnosis of the infected flocks; swabs were taken from the trachea and placed in a buffer solution. It was mixed well then the mixture was placed in the special hole in the cleft, the result was reported after 15 mins. Samples were taken from the kidney and the trachea was placed in a tube containing 1 ml of triazole and kept at 4 ° C refrigerated until use.

RNA extract and conversion to cDNA

Using a special kit from a company Bioneer/South Korea AccuPrep, the RNA was extracted from the samples and then converted to cDNA using the "OneScript Plus cDNA Synthesis Kit Abm/Canada. The product was then preserved in the freeze at 20°C. Al-Qadisiyah Journal of Veterinary Medicine Sciences (P-ISSN 1818-5746/ E-ISSN 2313-4429) www.gu.edu.jg/journalym

Detection of IBV by real-time PCR

The real-time test was performed on the samples using the SYBER dye technology (7), SYBER green dye (abm/Canada), and specific IBV primers (integrated DNA technology IDT/Canada), the mixture was Bright Green qPCR Master Mix 10 µl, forward primer 5'-GCTTTTGAGCCTAGCGTT-3' 1µl, reverse primer 5'-GCCATGTTGTCACTGTCTATTG-3 1µl,

GCCATGTTGTCACTGTCTATTG-3 1µl, cDNA 3µl, and Nuclease-free water up to 20 µl 5µl So that it became the sum of the mix 20 µL. The test was performed with the following temperature setting profile 95°C for 10 min. and (94°C 15 sec., 50°C 30 sec., and 72°C 30 sec.) for 40 cycles, Agilent Technologies/USA device was used to conduct the work

Results

Respiratory symptoms such as sneezing, coughing, dyspnea, and ralse, as well as lachrymation and nasal secretions, in addition to Emaciation, lack of activity and congregation of birds around the source of heat, poor feed intake and water drinking, and a clear decrease in weight were observed in the examined flocks.

The trachea is the most affected part represented by inflammatory secretions with obvious congestion that may reach the stage of hemorrhage, figure 2. At this point of infection, the name or tropism of the virus is a respiratory infection, but it may infect other organs, the most important of which is the urinary and reproductive system. The plug appeared in the bifurcation of the trachea figure 3, as a result of secretions collecting in it with fibrin accumulation around both the heart (pericarditis) and the liver (perihepatitis) as the result of secondary infections. The kidneys were enlarged and congested with the accumulation of urea salts in the renal tubules figure 4

QJVMS (2021) Vol. 20 No. (1)

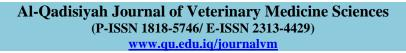





Figure (1): congested and hemorrhagic trachea

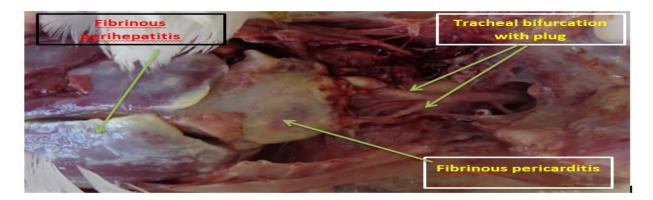

Figure (2): tracheal plug plus, fibrinous perihepatitis, and pericarditis due to complicated bacterial infection as *E. Coli* and/or mycoplasma infection

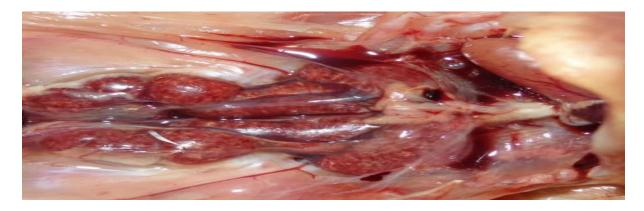

Figure (3): urate deposition in renal tubules with enlarged and congested kidney

Al-Qadisiyah Journal of Veterinary Medicine Sciences (P-ISSN 1818-5746/ E-ISSN 2313-4429) www.qu.edu.iq/journalym



The results showed 13 positive samples for the rapid kit test figure 5, which were then, used into the molecular test by extracting RNA and making cDNA. In the rt-PCR, seven samples showed a positive result as shown in figure 6.

a-



b-



Figure 4 rapid kit result of IBV in the positive result (a) the indicative line appeared at C and T portions, while in the negative result (b) the indicative line appeared at C portion only

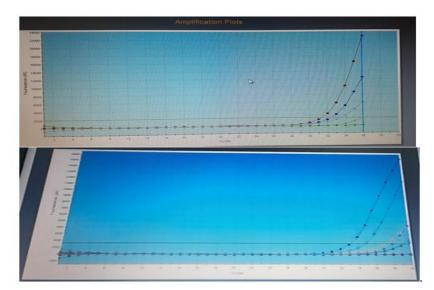

Figure 5 results were seven samples showed a positive result between all samples



Discussion

AIB disease is significant in economics as well as in science; many investigators are concerned with acquiring knowledge of IBV's actions and its effect on the surrounding environments contributing to relationships with other diseases . IBV vaccinations can recur because of their recombination with flock strains (8,9). This introduces new strains Table 1 IBV strains in iraq not under the vaccine system used; As a consequence of the confusing characteristic that cross-immunity is low. The changes between vaccinated and flock isolates that might have happened must be monitored (10). A number of researchers have discussed the disease in Iraq, where it has been proven that there are a number of strains; this is summarized in Table 1 below.

Strain	Years	Referance
IS/1494	2014–2015	1- (11)
(EU350551.1)	2020	2- (12)
793/B	2014–2015	
(DQ294723.1)		
QX (MN548289.1)	2014–2015	
DY12-2 (KU143901.1)	2014–2015	
MK562377	2018	(13)
MK562376	2018	
MK562375	2019	
MK562374	2019	
CK/CH/LDL/97I (JX195178.1)	2012	(14)
Poland KY047602.1	2017	(15)
Western Africa		
FN430414.1		
Mass	2015	(16)
GQ169242 (IBV/Brazil/PR05)	2017	(17)

The starting point of the disease is the respiratory signs (5). As shown by the clinical signs and post mortem, the most important and clear sign of the disease is congestion of the trachea, which developed and extended to be an inflammatory exudation, which was the cause of tracheal obstruction, especially in the tracheal bifurcation (18) which lead to the death of the bird due to the asphyxiation. Another cause and lesion that may threaten the Al-Qadisiyah Journal of Veterinary Medicine Sciences (P-ISSN 1818-5746/ E-ISSN 2313-4429) www.gu.edu.ig/journalym



flocks with death is the kidney infection that causes kidney failure and the deposition of urate salts (19). The use of IBV rapid Kit showed results when compared with the results of rt-PCR, the ratio was 53.8% that may be low and unlikely for accurate flock diagnosis. Using of rt-PCR is characterized by a quick reading of the results and knowing the progress of the reaction by monitoring the test path on the computer screen, adding to it can nucleic acid with sense the lowest concentration when compared to the traditional method, it is faster and does not require electrophoresis (20), this is if the financial aspect is not considered, as rt-PCR is more expensive. The disease is present and diagnosed in many countries, including Iraq and neighboring countries, with different strains and always developed (21) it needs periodic monitoring, relying on all available flock and laboratory methods. Reliance on disease control is heavily dependent on preventive immunization (4) taking into account the genetic diversity obtained. Here is a point that should not be overlooked, which is the management side with all its details.

It was noticed when visiting the flocks many gaps and lapses that need to be corrected, the most important point in which is ventilation, heat, and their problems, in addition to mycotoxins and their relationship to immunosuppression, which effectively leads to the failure of the vaccine and thus the loss of vaccine expenses with the infection of the flock. The results of the study to this extent are diagnostic for the presence of the virus, and here as a future work that needs to be supplemented with the investigation by detecting virus strains using the genetic sequence to determine the pathological strains and their linkage with the vaccine strains by developing vaccination programs including those strains to simulate the pathogenic strains.

References

- Holmes K V. CORONAVIRUSES (CORONAVIRIDAE). Granoff A, Webster RG, editors. Encycl Virol [Internet]. 2004/06/17. 1999;291–8. Available from: https://www.ncbi.nlm.nih.gov/pmc/articles/PM C7150129/
- 2. Kshash B, Oda H. Constraints facing poultry producers in Iraq. J Agric Ext. 2019;23(2).
- Lian J, Wang Z, Xu Z, Chen T, Shao G, Zhang X, et al. Distribution and Molecular Characterization of Avian Infectious Bronchitis Virus in Southern China. Poult Sci [Internet]. 2021;101169. Available from:

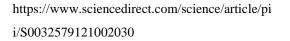

- Ramakrishnan S, Kappala D. Avian Infectious Bronchitis Virus BT - Recent Advances in Animal Virology. In: Malik YS, Singh RK, Yadav MP, editors. Singapore: Springer Singapore; 2019. p. 301–19. Available from: https://doi.org/10.1007/978-981-13-9073-9_16
- Jackwood MW, De Wit S. Infectious Bronchitis. In: David E. Swayne, editor. Diseases of Poultry [Internet]. John Wiley & Sons, Inc; 2020. p. 167–88. Available from: https://onlinelibrary.wiley.com/doi/abs/10.1002/ 9781119371199.ch4
- Gallardo RA. Infectious bronchitis virus variants in chickens: evolution, surveillance, control and prevention. Austral J Vet Sci [Internet]. 2021;53:55–62. Available from: http://www.scielo.cl/scielo.php?script=sci_artte xt&pid=S0719-81322021000100055&nrm=iso
- Callison SA, Hilt DA, Boynton TO, Sample BF, Robison R, Swayne DE, et al. Development and evaluation of a real-time Taqman RT-PCR assay for the detection of infectious bronchitis virus from infected chickens. J Virol Methods [Internet]. 2006/08/28. 2006 Dec;138(1–2):60– 5. Available from: https://pubmed.ncbi.nlm.nih.gov/16934878
- Farsang A, Ros C, Renström LHM, Baule C, Soós T, Belák S. Molecular epizootiology of infectious bronchitis virus in Sweden indicating the involvement of a vaccine strain. Avian

Pathol. 2002 Jun;31(3):229–36.

- Hopkins SR, Yoder HW. Reversion to Virulence of Chicken-Passaged Infectious Bronchitis Vaccine Virus. Avian Dis [Internet].
 1986 Apr 20;30(1):221–3. Available from: http://www.jstor.org/stable/1590639
- Bochkov YA, Tosi G, Massi P, Drygin V V. Phylogenetic analysis of partial S1 and N gene sequences of infectious bronchitis virus isolates from Italy revealed genetic diversity and recombination. Virus Genes. 2007 Aug;35(1):65–71.
- Seger W, GhalyanchiLangeroudi A, Karimi V, Madadgar O, Marandi MV, Hashemzadeh M. Genotyping of infectious bronchitis viruses from broiler farms in Iraq during 2014-2015. Arch Virol [Internet]. 2016/02/18. 2016 May;161(5):1229–37. Available from: https://pubmed.ncbi.nlm.nih.gov/26887967
- Alhatami AO, Alaraji F, Abdulwahab HM, Khudhair YI. Sequencing and phylogenetic analysis of infectious bronchitis virus variant strain from an outbreak in egg-layer flocks in Baghdad, Iraq. Vet world [Internet]. 2020/07/16. 2020 Jul;13(7):1358–62. Available from: https://pubmed.ncbi.nlm.nih.gov/32848311
- Abady NR, Al-bawi F. Comparative Study of Phylogenetic Analysis of S1 Gene of Infectious Bronchitis Virus Isolates from Iraq with the Selected Strains (genebank). J Antivir Antiretrovir [Internet]. 2019;11(2):183. Available from: https://www.longdom.org/open-

Al-Qadisiyah Journal of Veterinary Medicine Sciences (P-ISSN 1818-5746/ E-ISSN 2313-4429) www.qu.edu.ig/journalym



access/comparative-study-of-phylogeneticanalysis-of-ems1em-gene-of-infectiousbronchitis-virus-isolates-from-iraq-with-theselected-stra-44212.html#ai

- Ababneh M, Dalab AE, Alsaad S, Al-Zghoul M. Presence of Infectious Bronchitis Virus Strain CK/CH/LDL/97I in the Middle East. ISRN Vet Sci [Internet]. 2012 Apr 11;2012:201721. Available from: https://pubmed.ncbi.nlm.nih.gov/23738118
- Atta RNM, Allawe AB. Isolation and sequencing of field isolates of Avian infectious bronchitis virus in Iraq. J Entomol Zool Stud. 2018;6(1):529–40.
- Thwiny HT, Mansour FT, Al-Taher HA. Genotypic characterization of infectious bronchitis virus from clinically suspected broilers in Basrah, South of Iraq. Int J Sci Technol [Internet]. 2015;10(4):54–9. Available from:

http://un.uobasrah.edu.iq/papers/10243.pdf

 AL-Zuhariy MTB. Improved vaccine strategies of infectious bronchitis disease to reduce shedding of virulent virus from infected birds. Kufa J Vet Med Sci. 2017;8(1):50–7.

18. Alsultan M, Alhammadi M. Infectious

bronchitis virus from chickens in Al-Hasa, Saudi Arabia 2015-2016. Vet World. 2019 Mar 1;12(3):424–33.

- Liu S, Han Z, Chen J, Liu X, Shao Y, Kong X, et al. S1 gene sequence heterogeneity of a pathogenic infectious bronchitis virus strain and its embryo-passaged, attenuated derivatives. Avian Pathol [Internet]. 2007 Jun 1;36(3):231– 4. Available from: https://doi.org/10.1080/03079450701338730
- 20. Fellahi S, El Harrak M, Kuhn JH, Sebbar G, Bouaiti EA, Khataby K, et al. Comparison of SYBR green I real-time RT-PCR with conventional agarose gel-based RT-PCR for the diagnosis of infectious bronchitis virus infection in chickens in Morocco. BMC Res Notes. 2016 Apr;9:231.
- Bande F, Arshad SS, Omar AR, Hair-Bejo M, Mahmuda A, Nair V. Global distributions and strain diversity of avian infectious bronchitis virus: a review. Anim Heal Res Rev [Internet]. 2017/08/04. 2017;18(1):70–83. Available from: https://www.cambridge.org/core/article/globaldistributions-and-strain-diversity-of-avianinfectious-bronchitis-virus-areview/36171EA3086BE20D070D014B136CB 2F9