Al-Qadisiyah Journal of Veterinary Medicine Sciences (P-ISSN 1818-5746/ E-ISSN 2313-4429) www.qu.edu.ig/journalym

Pathological lesions of Trichomonas gallinae in Domastic pigeons (Columba *livia*) of Al-muthanna province, Iraq

Fadhil Abaas Muzeal Mahasen A A Khudeir Department of Pathology and poultry disease, College of Veterinary Medicine, University of Al-Qadisiyah, Iraq.

Corresponding Author Email: fadhilabaas1991@gmail.com

Abstract

This study was conducted to determine the incidence of Trichomoniasis in Columba livia, One hundred out of two hundred and fifty suspected pigeons were revealed clinical signs and lesion has been checked, the lesions included inflamed ulcerated white to yellow masses ulceration in the ulcerated oral cavities and/or gastrointestinal tracts of the affected pigeons. As well as showing a characteristic oscillatory movement of the parasite due to the movement of the front flagellum and the undulating membrane. Histological examination showed the presence of ulcers in the oral cavity, while in the tongue, histological examinations showed the presence of acanthus degeneration and severe infiltration of inflammatory cells, while in the gizzards, there was a separation between the skin of the stomach and the mucous membrane and atrophy of the simple tubular glands. In the liver, it showed hepatocyte dysfunction and hepatocyte necrosis in the focal region.

Keywords:pathological lesions, Domastic pigeons, Trichomonas gallinae

Introduction

Trichomonas gallinae, the etiology of avian trichomoniasis, is a flagellated, mitochondrial anaerobic protozoan belonging to the order Trichomonadida and the class Zoomastigophorea. This protozoa can be found in the upper digestive system of infected birds, a parasite that causes a disease that is parasitic across the world. Pathologic changes in clinically infected birds include mucosal inflammation and caseous lesions, which can clog the esophagus and ultimately result in starving death of the host (1) Birds infected with trichomonosis appears depressed, salivate excessively, emaciated, listless, ruffled and dull, have difficulty closing their mouth, display repeated swallowing movements with caseous, proliferative fibronecrotic lesions in the oropharynx and upper digestive tract which frequently lead to the death of the infected bird prevalence of T. bystarvation. The high gallinae infection and the low rate of

respiratory tract and esophagus, were created as a result of binary fission caused Trichomonas gallinae. It can horizontally at common water and food sources and vertically in columbiformes through pigeon crop milk, which is supplied to young nestlings, despite the fact that the trichomonad has no intermediary host (3). Pigeon canker, which primarily the crop and the esophagus can affects, adding to the liver, and the lung can involved, is caused by T. gallinae. Cankers are made up of blood cells (mainly leucocytes),

Lesions,

mortality.

pathological changes in pigeons were the main

results of host-parasite relationship (2). Pigeons

however are more susceptible to secondary

organ invasion liver air sacs, lungs, and brain by

virulent strains of the parasite which causes

ulcers in the upper digestive tract which allow

to enter the circulatory system, then access the

liver where they causes lesions leading to high

particularly

in

the

by

spread

Al-Qadisiyah Journal of Veterinary Medicine Sciences (P-ISSN 1818-5746/ E-ISSN 2313-4429) www.qu.edu.iq/journalym

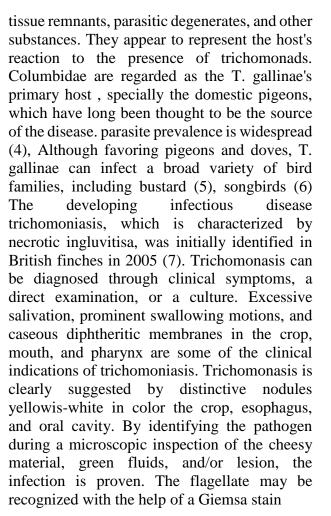

Materials and Methods

Samples collection and preparation :The most crucial stage in the diagnosis of Trichomonas gallinae infection is sample collection. Columba livia domestica pigeons One hundred out of two hundred and fifty suspected pigeons were revealed clinical Signs and lesion has been checked were acquired from a number of sources, including the local markets and Pigeons towers in Al-Muthanna Governorate. Birds' oral cavities were sampled.the preparation of all sample were done the College of Veterinary in

Medicine/Poultry Diseases Laboratory at the University of Qadisiyah.the swabs were mixed with Phosphate Buffered Saline (PBS) using sterile cotton-tipped applicators for *T gallinae* examined under a light microscope at 40xby wet mount as reported by (8). **Preparation of swabs**

A thin rubber tube attached to a syringe was used to pull wet cotton swabs from inside the crop and from the pit after a modest amount of the physiological saline solution (normal saline solution) had been placed there. Then the slide is stabilized by flame and then stained with (Geimsa stain).then a clean glass slide should be examined undera light microscope and covered with another slide for a direct examination to further study the parasite. **Cultivation method**

The positive sample of *T. gallinae* was cultivated in four media namely modified Diamond media (TYM) (Trypticase Yeast Extract media), with 10% inactivated foetal bovine serum, antibiotics (100 μ g/mL ceftriaxone and 50 μ g/mL ciprofloxacin) and fungicides (2.5 μ g/mL amphotericin B) for three days at 37°c. After 72 hours of growth and reproduction, the culture media were examined under a microscope.

Histopathology

To find any gross alteration in the internal organs, the pigeons were slaughtered, and the macroscopic appearances were noted. Internal organ samples, including those from the tongue, gizzard, and liver, were collected, then fixed with 10% formaldehyde solution, these tissues were processed by ethyl alchohol and cleard by xylene then embedded with paraffin wax using the histokinette (SLEE medical; Germany). Making aparafin blocke which cut into rotary microtome sections. and stained with hematoxylin and eosin stain (9).

Al-Qadisiyah Journal of Veterinary Medicine Sciences (P-ISSN 1818-5746/ E-ISSN 2313-4429) www.qu.edu.ig/journalym

Results

are noticed which by characterized presence of showed detachment between gastric cuticle and white to yellow caseous masses ,ulcerated oral mucosa and atrophy of simple tubular glands as cavities and/or digestive tracts in infected in Fig. (5). Also there is loss of gastric cuticle, pigeons, Detection of *T.gallinae* in the domestic atrophy and necrosis of simple tubular glands, pigeons swabs. The direct swab showed atrophy of beneath lamina propria of mucosa movement of parasite characteristic vibratory due layer, and edema and necrosis of muscularis to movement of anterior flagellae and the layer as in Fig. (6). The liver shows undulating membrane and showed a pear shape if disarrangement of the hepatocytes, hydropic it was the anterior part is wider than the posterior degeneration, and focal area hepatocytes as in figure (1).

Histopathology

Examination of internal organs in the sacrificed pigeons (oral cavity, tongue, gizzard and liver) showed severe microscopic changes for example in the oral cavity there are suprabasal blister formation as in Fig. (2) and inflammatory cellular infiltration in the dermis as in Fig. (2), (3). Also there is marked microscopic changes in the tongue, it characterized by formation of acantholysis (blue arrow) and severe infiltration of

At post mortem, the macroscopic lesions inflammatory cells as in Fig. (4). The gizzard necrosis are evident as in Fig. (7). Other sections of liver showed severe hydropic degeneration in which the hepatocytes swellen with prominent central nuclei and there are vacuoles in their cytoplasm as in fig. (8) and (9), also there is marked areas of necrosis in the hepatic tissue characterized by presence of nuclear changes in the hepatocytes like pyknosis, karyorrhexis and karyolysis of the in fig. (9), infiltration of nucleus as inflammatory cells mainly eosinophil also seen in the hepatic tissues as in fig. (10) and (11).

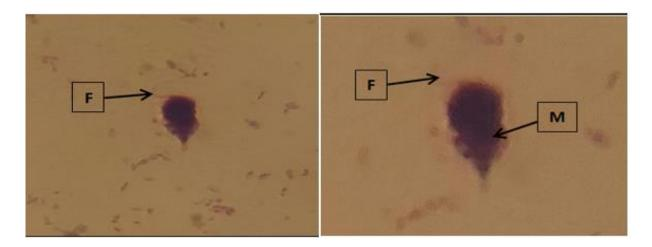

Figure (1): Trichomonas gallinae isolated from domestic pigeons with its anterior flagellae (F) and undulating membrane (M).

Al-Qadisiyah Journal of Veterinary Medicine Sciences (P-ISSN 1818-5746/ E-ISSN 2313-4429) www.qu.edu.iq/journalym

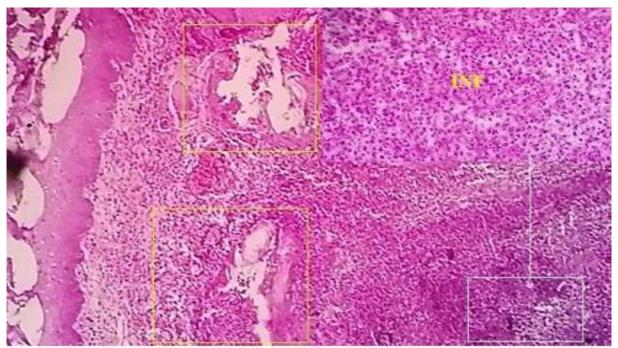

Figure (2): Micrograph of oral cavity of pigeon shows mucosal tissues suprabasal blister formation (yellow box) and inflammatory cellular infiltration in the dermis (white box). H&E, 100X. The focused area shows the severe infiltration of inflammatory cells(INF). H&E, 400X.

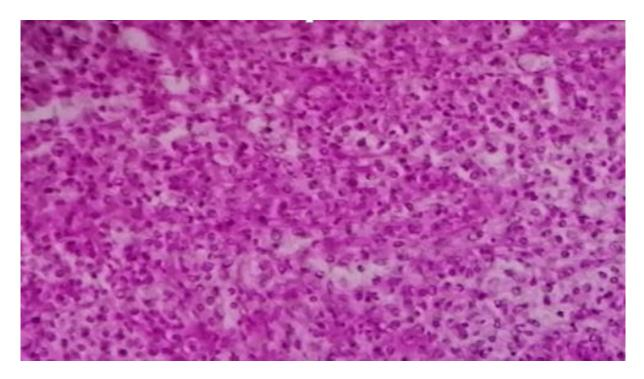

Figure (3): Micrograph of oral cavity of pigeon shows mucosal tissues shows severe infiltration of inflammatory cells in the dermis layer mainly macrophages. H&E, 400X.

Al-Qadisiyah Journal of Veterinary Medicine Sciences (P-ISSN 1818-5746/ E-ISSN 2313-4429) www.qu.edu.iq/journalym



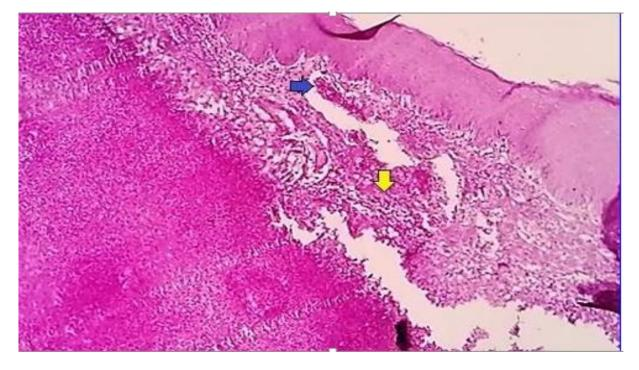

Figure (4): Micrograph of tongue of pigeon shows acantholysis (blue arrow) and severe infiltration of inflammatory cells (yellow arrow). H&E, 100X.

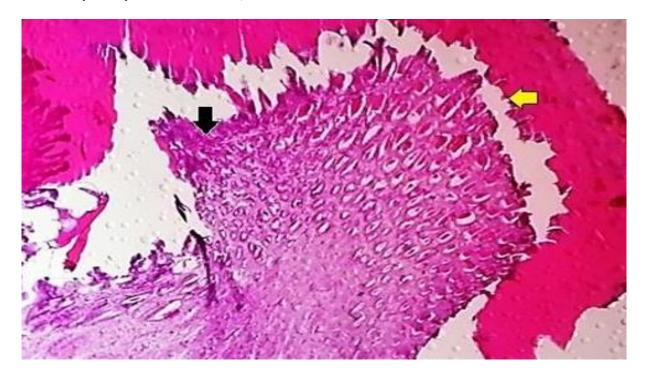

Figure (5): Micrograph of gizzard of pigeon shows detachment between gastric cuticle and mucosa (yellow arrow), and atrophy of simple tubular glands (black arrow). H&E, 100X.

Al-Qadisiyah Journal of Veterinary Medicine Sciences (P-ISSN 1818-5746/ E-ISSN 2313-4429) www.qu.edu.iq/journalym

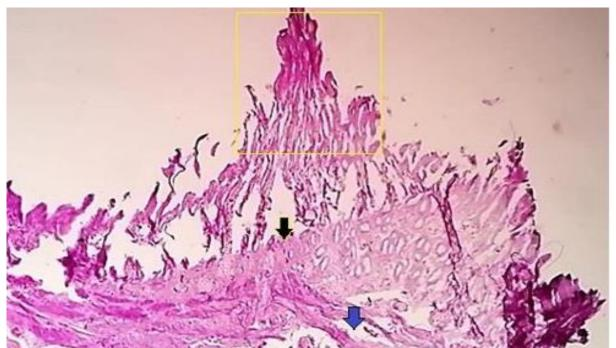

Figure (6): Micrograph of gizzard of pigeon shows loss of gastric cuticle, atrophy and necrosis of simple tubular glands (yellow box), atrophy of beneath lamina propria of mucosa layer, and edema and necrosis of muscularis layer. H&E, 100X.

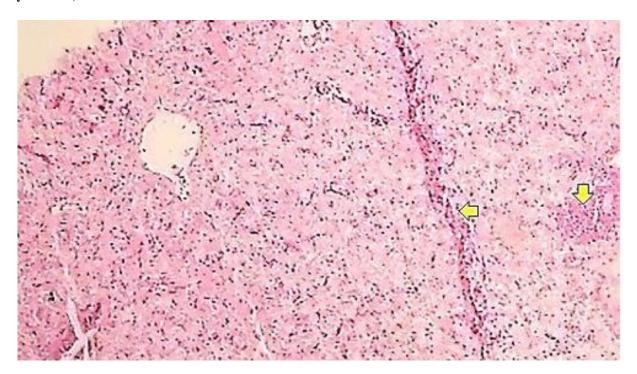

Figure (7): Micrograph of liver of pigeon shows disarrangement of the hepatocytes, hydropic degeneration, and focal area of necrosis (yellow arrows) of hepatocytes are evident. H&E, 100X.

Al-Qadisiyah Journal of Veterinary Medicine Sciences (P-ISSN 1818-5746/ E-ISSN 2313-4429) www.qu.edu.iq/journalym



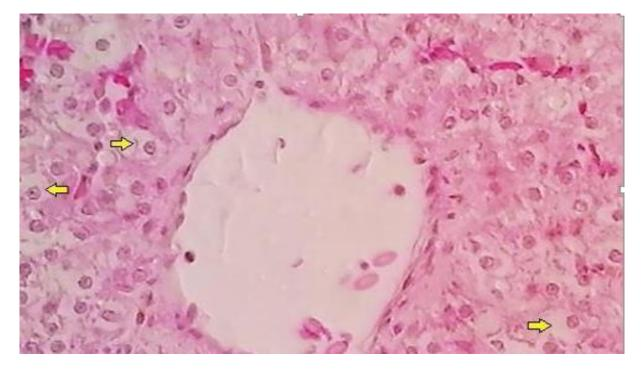

Figure (8): Micrograph of liver of pigeon shows hydropic degeneration of hepatocytes (yellow arrows). H&E, 400X.

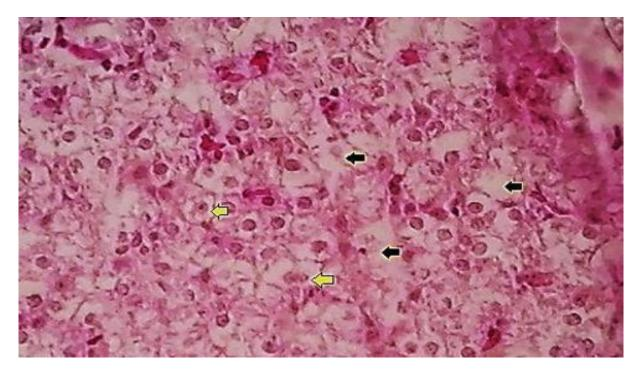

Figure (9): Micrograph of liver of pigeon shows hydropic degeneration (yellow arrows), and necrosis (black arrows) of hepatocytes. The pyknosis, karyorrhexis and karyolysis of the nucleus are evident. H&E, 400X.



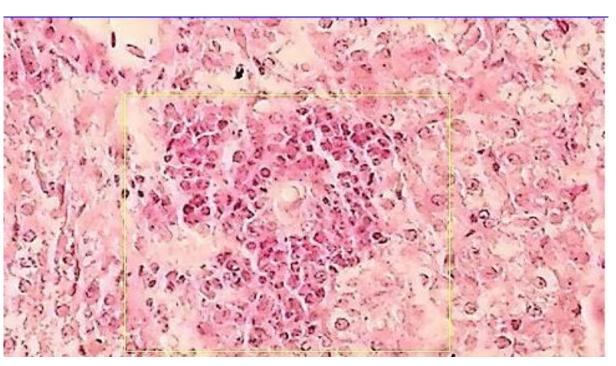

Figure (10): Micrograph of liver of pigeon shows hydropic degeneration and necrosis of hepatocytes, and infiltration of inflammatory cells mainly eosinophils (yellow box) which interact locally with hepatocytes. H&E, 400X.

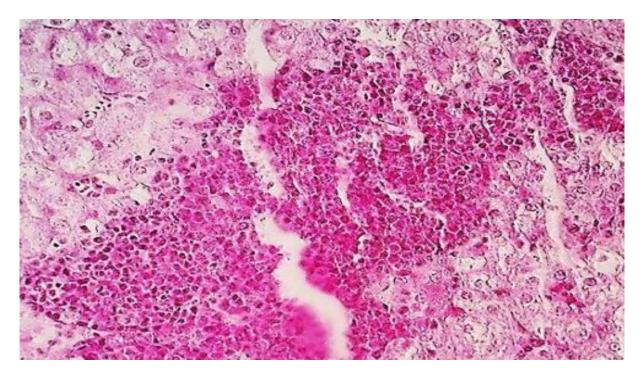

Figure (11): Micrograph of liver of pigeon shows hydropic degeneration and necrosis of hepatocytes, nd severe infiltration of inflammatory cells which interact locally with hepatocytes. H&E, 400X.

Al-Qadisiyah Journal of Veterinary Medicine Sciences (P-ISSN 1818-5746/ E-ISSN 2313-4429) www.qu.edu.iq/journalym



Discutions

The results of postmortem including white to yellow caseous masses inflamed ulcerated oral cavities and/or digestive tracts in infected pigeons. These results agreement with (10) and (11) who findings pathognomonic white-yellow caseous masses in mouth and trachea. The results of histological examination showed severe microscopic changes for example in the oral cavity there are suprabasal blister formation and inflammatory cellular infiltration in the dermis. Also there is marked microscopic changes in the tongue, it characterized by formation of acantholysis (blue arrow) and severe infiltration of inflammatory cells. While the study of (12) revealed the histological appearance in oral, esophagus and crop included irreversible tissue necrosis, congestion or decrease in blood flow, cells with a defensive reaction as a response to injury in the form of a vascular reaction to infection (inflammatory cells) and partial loss and infiltration mucosa (erosion) of inflammatory cells in the sub-mucosal laver. The result of the gizzard showed detachment between gastric cuticle and mucosa and atrophy of simple tubular glands. Also there is loss of gastric cuticle, atrophy and necrosis of simple tubular glands, atrophy of beneath lamina

References

- 1-Amin, Aziza, Bilic, I., Liebhart, D., & Hess, M. (2014). Trichomonads in birds--a review. Parasitology, 141(6), 733–747. https://doi.org/10.1017/S0031182013002096
- 2- Krone,O.; Altenkamp, R. and Kenntner, N. (2005): Prevalence of Trichomonas gallinae in northern goshawks from the berlin area of northeastern Germany. J. Wildlife Diseases, 41(2):304–309.
- 3- Bunbury, N, Jones, C. G., Greenwood, A. G., & Bell, D. J. (2007). Trichomonas gallinae in Mauritian columbids: implications for an endangered endemic. Journal of Wildlife Diseases, 43(3), 399–407. https://doi.org/10.7589/0090-3558-43.3.399
- 4- Harmon, W. M., Clark, W. A., Hawbecker, A. C., & Stafford, M. (1987). Trichomonas gallinae in columbiform birds from the Galapagos Islands.

propria of mucosa layer, and edema and necrosis of muscularis layer. The study of (13) Revealed the histological appearance in gizzard showed separation of mucosal layer from muscular layer and separation of muscle. In the liver there is Sinusoidal congestion and kupffer cell hyperplasia also observed in the liver. Also there is disarrangement of the hepatocytes, degeneration, and focal hydropic area hepatocytes necrosis are evident as in Fig. (7). Other sections of liver showed severe hydropic degeneration in which the hepatocytes swellen with prominent central nuclei and there are vacuoles in their cytoplasm as in fig. (8) and (9), also there is marked areas of necrosis in the hepatic tissue characterized by presence of nuclear changes in the hepatocytes like pyknosis, karyorrhexis and karyolysis of the nucleus, infiltration of inflammatory cells mainly eosinophil also seen in the hepatic tissues (10) and (11). The above results agreed with studies of (14) showed multiple MNCs and heterophils aggregation necrosis in parenchyma, congestion and dilation in hepatic sinusoids, granuloma composed of MNCs and heterophils in liver tissue. Also, agreement with (11) who revealed the eosinophilic bodies with severe inflammatory cell infiltration.

Journal of Wildlife Diseases, 23(3), 492–494. https://doi.org/10.7589/0090-3558-23.3.492

5- Silvanose, C. D., Samour, J. H., Naldo, J. L., & Bailey, T. A. (1998). Oro-pharyngeal protozoa in captive bustards: Clinical and pathological considerations. Avian Pathology : Journal of the W.V.P.A, 27(5), 526–530.

https://doi.org/10.1080/03079459808419378

6- Brunthaler, R., Teufelbauer, N., Seaman, B., Nedorost, N., Bittermann, K., Matt, J., Weissenbacher-Lang, C., & Weissenböck, H. (2022). Trichomonosis in Austrian Songbirds—Geographic Distribution, Pathological Lesions and Genetic Characterization over Nine Years. In Animals (Vol. 12, Issue 10). https://doi.org/10.3390/ani12101306

Al-Qadisiyah Journal of Veterinary Medicine Sciences (P-ISSN 1818-5746/ E-ISSN 2313-4429) www.qu.edu.iq/journalym



- 7- Pennycott, T., Lawson, B., Cunningham, A., Simpson, V., & Chantrey, J. (2005). Necrotic ingluvitis in wild finches. In The Veterinary record (Vol. 157, Issue 12, p. 360). <u>https://doi.org/10.1136/vr.157.12.360</u>
- 8- Qiu, S. Ben, Lv, M.N., He, X., Weng, Y.B., Zou, S.S., Wang, X.Q., et al. (2017). PCR identification andphylogenetic analysis of trichomonas gallinae from domestic pigeons in Guangzhou, China. Korean J. Parasitol. 55: 333–336
- 9-Luna, L.G. (1968). Manual of Histologic staining methods of the armed forces. Institute of pathology. 3rd Ed., McGraw-Hill Book Company, N. Y., Toronto. London, Sydney; 12-31.
- 10- Mehlhorn, H., Al-Quraishy, S., Aziza, A., & Hess, M. (2009). Fine structure of the bird parasites Trichomonas gallinae and Tetratrichomonas gallinarum from cultures. Parasitology Research, 105(3), 751–756. https://doi.org/10.1007/s00436-009-1451-8
- 11- El-Khatam, A. O., AbouLaila, M. R., Ibrahim, M., & AbdEl-Gaber, M. M. (2016). Trichomonas gallinae:

prevalence and molecular characterization from pigeons in Minoufiya governorate, Egypt. Experimental Parasitology, 170, 161-167.

- 12- Widiawati, A. E., Yunus, M., & Widijatno, T. V. (2019). Histopathology of Esophagus and crop of Pigeon (Columbia livia) Infected by Trichomonas gallinae. SCOPUS IJPHRD CITATION SCORE, 10(9), 420.
- 13- Saikia, M., Bhattacharjee, K., Sarmah, P. C., Deka, D. K., Upadhyaya, T. N., & Konch, P. (2021). Prevalence and pathology of Trichomonas gallinae in domestic pigeon (Columba livia domestica) of Assam, India. Indian Journal of Animal Research, 55(1), 84-89& ...
- 14- Fadhil, L. T., Faraj, A. A., & AL-Amery, A. M. (2020). Trichomonas gallinae Identification and Histopathological Study in Pigeon (Columba livia domestica) in Baghdad City, Iraq. The Iraqi Journal of Veterinary Medicine, 44((E0)), 57–63. https://doi.org/10.30539/ijvm.v44i(E0).1022