PROPOLIS CARDIO PROTECTIVE ROLE FROM THE IMPACT OF ALUMINUM CHLORIDE IN FEMALE RABBITS

Majeda A.J.Alqayim

Department of Physiology and Pharmacology ,College of Veterinary Medicine. University of Baghdad, Baghdad, Iraq.

(Received 19 January 2015 ,Accepted 4 March 2015)

Keywords: Propolis, AlCl3, Myocardium.

ABSTRACT

The protective role of propolis against the side effects of Aluminum Chloride exposure on myocardium in adult female rabbits was studied. A total of 24 local breed rabbits at age 8 – 9 weeks, were divided in to three equal groups.1st group considered as control group, 2^{nd} group received AlCl3 solution (50mg/kg B.W), 3^{rd} group received AlCl3 (50 mg /kg body weight) + propolis (50 mg /kg body weight. The experiment lasted for 60 days and at the end of experiment blood samples were collected for biochemical analysis and cardiac samples were collected histological examination. The results revealed that AlCl3 caused a significant(p<0.05) increase in total-cholesterol; LDL and VLDL –cholesterol; total triacylglycerol ; CK-MB; and CRI , and decrease in HDL-cholesterol and AAI. Otherwise propolis was efficient in restoration these variables to semi normal values. Histopathological analysis of heart sections showed deleterious changes in the myocardium which were improved in hearts of propolis received group

INTRODUCTION

Aluminum (Al), the third most common element as described by (1) found in the nature in different forms mostly bound to silicon, fluorine, oxygen, and other elements in the soil, rocks, clays and gems. Al compounds widely distributed in the environment and highly used in daily life, which causes its easy exposure to human beings and animals. The main ways of the human and animals body exposure via the gastrointestinal and the respiratory tracts(2). Al can accumulates in all tissues of the mammals, and has a significant toxic potential for humans and animal's tissues mainly due to it's deleterious effects on lipid peroxidation and induction of oxidative stress (3). Aluminum provoked neurotoxicity (4, 5),hematotoxicity (6, 7), nephrotoxicity(8, 9), male reproductive toxicity(10) and cardiotoxicity (11,12). Al caused bone marrow chromosom abnormalities in rat bone marrow cells(13).

ISI Impact Factor:3.461

Although the mechanism of action is not known, Al has been shown to alter calcium (Ca2+) flux and homeostasis, and facilitate the peroxidation of membrane lipids (3). Due to its toxicity, Aluminum, is involved in the pathogenesis of certain diseases, including Alzheimer's disease, encephalopathy, aplastic bone disease osteomalacia, microcytic anemia, myopathy, pulmonary fibrosis (5).

Propolis, a resinous wax-like, beehive product is collected by honey

bees from plant exudates and also known as bee glue. Chemically propolis may contain verities of compounds like resin, essential oils and waxes, and also contains amino acids, minerals, ethanol, vitamin A, B complex, E, and flavonoids (14). These chemical properties of propolis make it beneficial to bees and have general pharmacological value as a natural mixture (15). Several experimental and clinical findings point to the fact that propolis may be more effective against pathogenic microorganisms and counteract the damaging effects of toxic material including aluminum (16and 7). The propolis as found by (17, 18, and 19) contains a variety of chemical compounds as poly phenols(flavonoids, phenolic acids, phenolic aldehyde and alcohols), coumarins and steroids, the many constituents of propolis are differ according to the geographical and botanical origins. For these constituents Propolis has the potential to be used in both treatment and prevention of leukaemia (14). In addition it used safely for it's anti-inflammatory (20) cardioprotective(21) hepatoprotective (22) and neuroprotective (23). Inadequate information regarding mechanism of propolis against Aluminium chloride -induced cardiotoxicity . The aim of the present study was to evaluate the possible ameliorative role of propolis against negative effects of Aluminium chloride exposure could have effects on the structure and functions of myocardium in adult female rabbits .

MATERIALS AND METHODS

Experimental Animals :

The present study was carried out in the department of physiology and pharmacology in college of veterinary medicine /Baghdad university during the period from 1st Jan. to 10th of Feb. at 2013 . A total of 24 local breed , adult female rabbits at age 8 – 9 weeks with body weight ranged between 1500 – 2000 grams, were divided in to three equal groups, 1st group considered as control group , 2nd (A) group received AlCl3 solution (50mg/kg B.W) . according to(24) , 3rd group(AP) received AlCl3 (50 mg /kg body weight) + propolis (50 mg /kg body weight). All experimental animals were given different treatment daily orally administered . At the end of experiment , after 60 days, blood samples were collected for biochemical analysis and immediately after animals were sacrificed , hearts were isolated and preserved in formalin solution of 10% for histopathological examination.

Propolis preparation: Crude propolis was obtained from local markets as Iraqi propolis and the soaking method (maceration) was used to prepare propolis extract, the dosage was designed according to previous studies by, **(25)**.

Serum Lipid profile :

Serum total cholesterol and triacyglycerides levels were measured by a colorimetric methods involved enzymatic hydrolysis methods using commercial kits (Randox Laboratories Ltd., U.K.)

HDL-cholesterol measured by enzymatic colorimetric method with Randox diagnostic kit

The LDL and VLDL- cholesterol was determined by using Freidewald's formula(26): LDL cholesterol = {total cholesterol – (triglycerides/5) – HDL-cholesterol

VLDL- cholesterol= Total triglycerides/ 5.

Cardiac damage markers:

Creatin Kinase : Determined by acolorimetric method using commercial Kit (Randox Laboratories Ltd., U.K.)

Determination of antiatherogenic index (AAI) and coronary risk index (CRI) were calculated using the following formules cited by (27and 28):

 $AAI = \frac{[HDL-C]}{Total cholesterol - HDL-C} x100$

 $CRI = \frac{Total \ cholesterol}{HDL-cholesterol}$

Histopathological examination of the heart.

Sections of the heart were obtained from the experimental groups and were fixed for histopathological evaluation with 10% formaldehyde Solution. Serial sections were prepared as described in (29).

Statistical Analysis

The statistical Analysis System- SAS (30) was used to effect of different factors in study parameters. Least significant difference –LSD test was used to significant compare between means in this study.

RESULTS

Lipid profile

Results of the present study in table -1, represented the variable parameters regarding to lipid profile. Results showed the significant (p < 0.01) increase in the total cholesterol, total triacylglyceride, LDL.- cholesterol. VLDL- cholesterol. and significant (p < 0.01) decrease in HDL- cholesterol, in group received AlCl3 when compare with the other experimental groups that either received propolis with AlCl3 or control groups. Also results revealed a significant role for propolis to returned these variables to semi normal values in AP group.

Parameters	Control	Aluminum chloride (50mg/kg)	Aluminum Chloride +Propolis (50mg+50mg/ Kg)	LSD value
Total Ch	116.67 ± 10.21	202.50 ± 10.93**	129.30 ± 8.89	30.295
TAG	156.50 ± 8.73	192.67 ± 24.25**	112.50 ± 5.35	45.812
HDL-Ch	29.00 ± 0.58	22.33 ± 1.31**	40.67 ± 3.03	5.830
LDL- Ch	56.33 ± 10.28	141.50 ± 14.18**	66.50 ± 8.51	33.899
VLDL-Ch	31.33 ± 1.74	38.67 ± 4.81*	24.17 ± 2.62	10.005

Table -1. Effect of Propolis on lipid profile against aluminum Chloride in femal

Cardiac damage Markers

There was a significant (p < 0.01) increase in mean CK-MB levels in the AlCl3 adiministered group as compared to the control group . The comparison between propolis + ALCl3 group with ALCl3 group revealed a significant (p < 0.01) role of propolis in reduction of CK-MB levels was seen (figure-1).

Anti-atherogenic index significantly (p < 0.01) reduced in groupA and elevated in AP group. At the same time coronary risk index elevated significantly in group A when compared with AP and C groups.

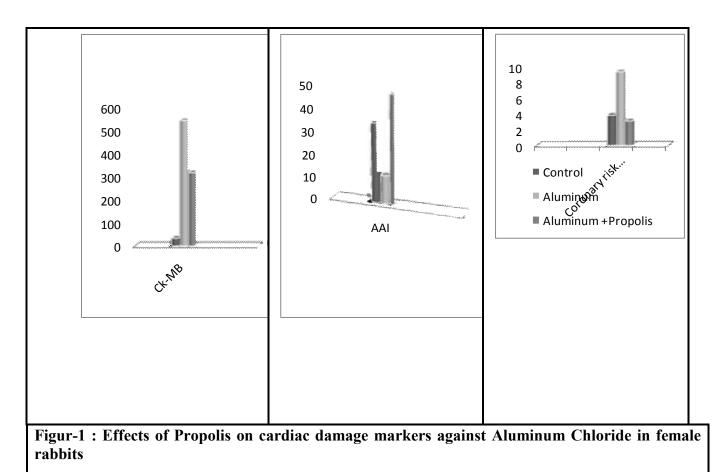

Histopathological examination of the heart

Analysis of the microscopic photograph in figure-2-A and B showed the normal heart of control group in terms of normal thickening of ventricular wall (fogur-2-A) and myocardium with a spindle shape with no significant pathological changes (figure-2-B). The deleterious effects of Aluminum in heart sections are shown in figure- 3- A and B. AlCl3 caused as disorganization of cardiac muscle fibers due to sever vacuolar degenerative changes which appeared enlarged with different sizes and multiple vacuoles in their cytoplasm, congestion of interstitial blood vessels also seen, were dilated and filled with blood and contain inflammatory cells (mononuclear cells .The large and medium sized of cardiac blood vessels were increased in their sizes due to hyperatrophy of medium muscular coat and vacuolar degeneration of tunica antima with recognized flattening of the intimae elastic (figure-3-A). Other sections showed necrosis of cardiac muscle fibers and hyalinization, few inflammatory cells infiltrated between muscle fibers. These pathological changes caused an increase in the ventricles wall thickness and reduced the ventricle lumen (Figur-3-B). The histopathological examination of heart sections of group AP (Figure- 4-A) revealed that these deleterious changes were reduced in the myocardium, also showed the mild to moderate vacuolar degenerative changes with a fat deposit instead of the hyaline deposition found in myocardium of ALcL3 group, which clearly affect on the wall thickness and lumen dialation(figure-4-B)

DISCUSSION

Lipids profile:

In generally known that increased serum lipids including total cholesterol and triacylglycerids ;and LDL and VLDL cholesterol could be resulted from two mechanisms , the 1^{st} related to increase in the lipid food intake and/ or the biosynthesis of lipids by the liver cells, the 2nd mechanism is persist of the lipoproteins molecules that carried cholesterol and triacylglecrols circulating in the blood. Naturally up take of these molecules by different cells via a receptor mediated endocytosis. Decrease of uptake of cholesterol and the lipoproteins may be resulted from abnormal changes of these molecules or the receptors them self. In the present study the denoted elevation of serum cholesterol free or carried by LDL&VLDL and triacyleglycerol could be resulted from either increase the biosynthesis or decreased in the uptake of these lipid molecules . There are some evidences about the cholesterogensis effects of some metals like Pb (31). As mentioned by many AlCl3 induce pro-oxidants and antioxidant imbalance and act as researchers) predisposing factor for oxidative stress(32and 33). This imbalance reflected by decreased of the activities of antioxidants enzymes as well as the non- enzymatic antioxidants in addition increased production of lipid peroxidation (34and 35), lead to formation of free radicals which further activates the lipid oxidative damage. Consequently this oxidative damage of cellular membranes and lipoproteins will persist the serum levels of LDLandVLDL cholesterol and triacylglycerids in high levels . HDL molecules which indicate the cholesterol transport from the peripheral tissues to liver for more metabolism and excretion as bile acids(36), the reduction of the biosynthesis of this molecule by hepatocytes is triggered by low intracellular cholesterol level (24). In the present study the reduced HDL-ch in AlCl3 group could be attributed to defect in the intrahepatic cholesterol metabolism as a result to persisting of serum LDL and VLDL caused by AlCl3 oxidative damage. Other wise, administration of propolis was efficient in keeping these lipids profile in semi normal levels. This restoration of LDLandVALDL cholesterol triacylglycerol to normal values indicated the protective role of propolis on these molecules and on the hepatocytes membrane receptors integrity. Although this protective role is not well clear, but it might be attributed to propolis antioxidant effects. The antioxidants activity of propolis represented by increase of antioxidant enzymes activities and/ or decrease reactive oxygen species as documented by many researchers (37, 38and 39). On the other hand Cholesterol biosynthesis and esterification were concomitantly reduced by flavonoid, as indicated by the decreased HMG-CoA reductase and ACAT activities (40), and as mensioned previously Propolis is a rich flavonoiads material. Thus, the propolis rest orated the lipids profile to normal levels.

Cardiac damage Markers

In the present studt the significant elevation of serum creatine kinase-MB (CK-MB) confirming myocardial infarction in rabbits exposed to Aluminium Chlortide. When

cardiac muscle cells are damaged the membranes permeability will increased with increased muscle contractility, which results in increasing allowing cardiac enzyme to leak out into the bloodstream (41, 42)because CK-MB is the enzyme capable to transfer a phosphate group from the energy storage form of creatine phosphate, to a molecule of ADP, for production of ATP (43). CK-MB considered as a valuable diagnostic tool for myocardium, since damage specific to the myocardium would result in elevation of CK-MB levels because it is localized predominantly in the heart (44, 45).

The results also showed that the administration of AlCl3 induced cardiotoxicity is manifested by a significant decrease of antiatherogenic index and increase of coronary risk index. This deviation in the cardiac damage markers from control denoted in the present study could be attributed to both oxidative stress of myocardium and deleterious lipid metabolism. Abnormal lipid metabolism usually correlated with cardiovascular diseases (46), moreever, lipid peroxidation is one of the consequences of free radical reactions which causes the dysfunction and damage of cell membranes (4).

Because of the high polyphenolic / flavonoid components of propolis that gave it the antioxidants activities are related to their ability to chelate metal ions and scavenge singlet oxygen, superoxide anions, proxy radicals, hydroxyl radicals and peroxynitrite (37).Also, treatment of rabbits with AlCl3 plus ptopolis decrease CK-MB and elevate the AAI correlated with a reduction of CRI. This suggest that administration of propolis to rabbits exposed to AlCl3 can modulate the cardio toxicity induced by aluminum reflecting the antiatherogenic effect of propolis against ALCl3. Similar results found by (47) who concluded that dietary propolis may be an antiatherogenic agent on experimental hypercholesterolemia in rabbits.

Histopathological Examination of heart sections

Histopathological findings of ALC13 administered rats showed a marked incidence of tissue injury with myocardial atrophy, nuclear pyknosis, cytoplasmic vacuoles and cytoplasmic eosinophilia sever vacular degenerative with edema and hyaline accumulation. A similar results cited by (48) they found that administration a high dose of AlC13 by injection for 7-8 days influence on the rhythm of the heart activity to the point of death . As discussed by (49) AlC13 is greater accumulated in the heart than other Aluminium salts and consequently deviate the heart physiology from normal functioning

The analysis of the histopathological findings confirmed the biochemical data of the present study and showed that AlCl3 administration caused cardiac damage ,The possible mechanisms for this damage changes is due to the oxidative stress induced by Aluminium . The cardiac myocyte is highly susceptible to free radical oxidative damage because of their high oxidative metabolism and relatively poor antioxidant defenses (50). The myocardial amelioration was seen in rats received propolis , suggesting a protective effects of propolis in myocardial damage .These effects

resulted due to the increase of antioxidants enzymes, non enzymatic antioxidants, and decrease of reactive oxygen species as suggested by (51), further more the restoration

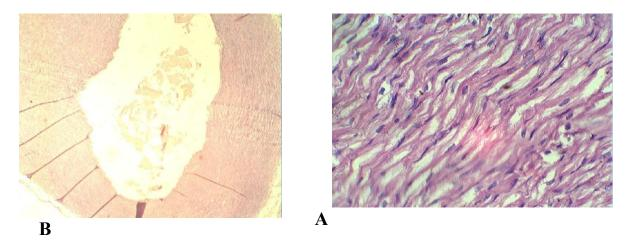

figure-2-A and B showed the normal heart of control group in terms of normal thickening of ventricular wall (A) and myocardium with a spindle shape (B) with no significant pathological changes

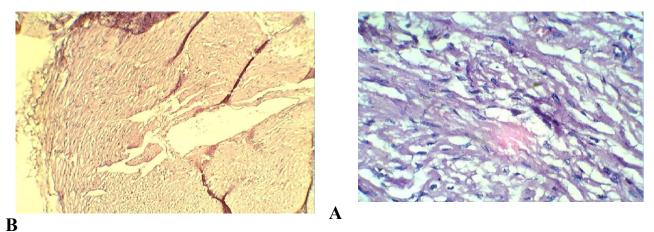

figure- 3. Light microscopic photograph of heart sections of AlCl3 group. A- showing disorganization of cardiac muscle fibers, sever vacuolar degenerative, necrosis and hyalinization of cardiac muscle fibers. B- show increase in the ventricles wall thickness and reduced the ventricle lumen.

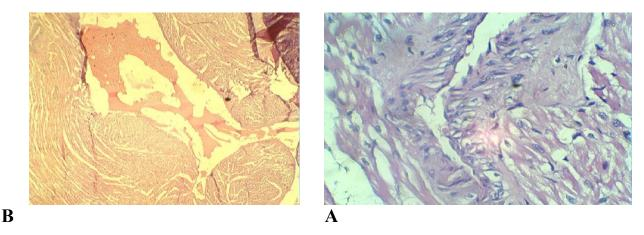

Figure-4:Light microscopic photograph of heart sections of group AP. A- show the mild to moderate vacuolar degenerative changes . B- semi normal ventricular wall thickness and lumen dialation

of lipids to normal values n the present study .

In conclusion, the present study suggests that *propolis* has potent blood lipidlowering capability, in addition, it has significant antiatherogenic effect against hyperlipidemia caused by AlCl3. Further more propolis improved the histopathological deleterious changes of myocardium.

Acknowledgment

The authors would like to express their deep gratitude and appreciations to Dr. Zainab Alrubaie for her help in the analysis and description of the histopathological part of this research.

> دور العكبر في وقاية القلب من تأثير كلوريد الألمنيوم في إناث الأرانب ماجدة عبد الخالق جعفر القيم فرع الفسلجة والأدوية ، كلية الطب البيطري، جامعة بغداد، بغداد ، العراق.

> > الخلاصه

تم دراسة دور العكبر في وقاية القلب من تأثير الالمنيوم كلور ايد في اناث الارانب البالغة . اجريت الدراسة على ٢٤ أرنبة من العرق المحلي بعمر ٨-٩ اسابيع و وزعت بالتساوي الى ثلاثة مجاميع التوالى اعتبرت سيطرة والثانية جرعت ب ٥٠ملغم / كغم وزن جسم من كلوريد الالمنيوم والمجموعة الثالثة جرعت بالعكبر ٥٠ملغم/كغم وزن جسم + ٥٠ملغم / كغم وزن جسم من كلوريد الالمنيوم تم تجريع الحيوانات فمويا ويوميا لمدة ٢٠ يوما و في نهاية التجربة جمعت عينات الدم لغرض اجراء التحليلات الكيموحيوية ونماذج من ويوميا لمدة ٢٠ يوما و في نهاية التجربة جمعت عينات الدم لغرض اجراء التحليلات الكيموحيوية ونماذج من القلب لغرض الفحص النسيجي. أظهرت نتائج الدراسة بأن الألمنيوم كلور ايد سبب في زيادة معنوية في ويوميا لمدة ٢٠ يوما و في نهاية التجربة جمعت عينات الدم لغرض اجراء التحليلات الكيموحيوية ونماذج من القلب لغرض الفحص النسيجي. أظهرت نتائج الدراسة بأن الألمنيوم كلور ايد سبب في زيادة معنوية في كولستيرول الدم الكلي والمرتبط مع LDL &VLDL و , MB-9 و RM-9 والخفاض في الكولستيرول مع HDL و ADH و ADH و المنا الحين الحيوانات فيرا معر المور المي الحيوانات في القلب المنيوم تاتائيز والمعنور مع كلور الده الكلي والمرتبط مع المحافظة على هذه المتغيرات ضمن الحدود الطبيعية كما أظهر مع المواني المعنيوم المور ايد سبب في زيادة معنوية في التولستيرول الدم الكلي والمرتبط مع LDL لي الم الله على والمرتبط مع المحافظة على والم المانيوم المان المعبر في المحافظة على هذه المتغيرات ضمن الحدود الطبيعية كما أظهر المور النوب النات التي تناولت الكعبر فعال في المحافظة على هذه المتغيرات ضمن الحدود الطبيعية كما أظهر الوري النوب النات التي تناولت الكعبر فعال في المحافظة على هذه المتغيرات ضمن الحدود الطبيعية كما أظهر الوري النوب المواني المولي النوب المور المورين المورين المورية الماني والم والتي تم تحسن الم عربي المورين الماني والتي تم تحسينها في قلوب المورات التي تناولت الكعبر

REFERENCES

- 1.Greenwood, N. N.And Earnshaw, A. (1997). Chemistry Of The Elements (2nd Ed.). *Butterworth-Heinemann. Isbn* 0080379419. P 910
- 2.Domingo J.; Gomez M.; Sanchez D.(1993). Effect Of Various Dietary Constituents On Gastrointestinal Absorption Of Aluminium From Drinking Water And Diet. Res Commun Chem Pathol Pharmacol 79(3):377-380.
- 3.Mohammadirad, A. And. Abdollahi A. (2011). A Systematic Review On Oxidant/Antioxidant Imbalance In Aluminum Toxicity. *Int. J. Pharmacol.*, 7: 12-21
- 4.Stevanovic, M. D. ;Jovanovic, M.; Čolic, A.; Jelenkovic, A. ;Mihajlovic, I.; Stojanovic, I And . Ninkovic, M. (2010). The Effect Of Aminoguanidine, An Inducible Nitric Oxide Synthase Inhibitor, On Alcl3 Toxicity In The Rat Hippocampus. Arch. Biol. Sci., Belgrade, 62 (4), 981-991.
- 5.Taus, N.; Farraj,M.; Tănase,S.; Mironescu, A.; Boicu, M.; Necul,V.; Taus, I. (2013). Aluminium Chemical Neurotoxic Agent. *Medical Sciences*, Vol. 6 (55).
- 6. Turgut, S.; Bor-Kucukatay, M.; Emmungil, G.; Atsak, P. Ve Turgut, G. (2007). The Effects Of Low Dose Aluminum On Hemorheological And Hematological Parameters In Rats, Arch. *Toxicol.*, 81, 11-17.
- 7. Al-Qayim A.J.M, Laith Sadiq Ghali1 & Tahani S. Al-Azwai(2014).Comparative Effects Of Propolis And Malic Acid On Hematological Parameters Of Aluminum Exposed Male Rats. *G.J.B.B.*, Vol.3 (1): 6-11
- Shelley, R.; Kim N.S.; Parsons , P.; Lee B.; Jaar, B.; Fadrowski , J.; And Et Al. (2012). Associations Of Multiple Metals With Kidney Outcomes In Lead Workers. Occup Environ Med. *Life Science Journal*, 9(4),780-788.
- Al-Qayim.A.J.M. And Sawsan Mashi. (2014). Renal Effects Of Propolis And Malic Acid In Aluminium Exposed Male Rats. *App. Sci. Report* 1 (1): 26-30 Psci Publications.
- Geeta Pandey (2013). "A Review On Toxic Effects Of Aluminium Exposure On Male Reproductive System And Probable Mechanisms Of Toxicity". *International Journal Of Toxicology And Applied Pharmacology*; 3(3): 48-57.
- 11. Velladurai, P.; Anjanapriya S.; Judithcaroline And Sasireka , N. (2014). Studies On Residual Analysis In Rabbit (Oryctolacuscuniculus) Treated With Aluminium Compounds. *Int.J.Curr.Microbiol.App.Sci*. 3(1): 120-126
- 12. Sadie Costello ; Daniel M Brown; Elizabeth M Noth ; Linda Cantley ; Martin D Slade ; Baylah Tessier-Sherman ; And Et Al. (2013). Incident Ischemic

Heart Disease And Recent Occupational Exposure To Particulate Matter In An Aluminum Cohort. *Journal Of Exposure Science And Environmental Epidemiology* (24), 82–88.

- Balasubramanyam, A.; Sailaja, N.;Mmahboob, M.; Rahman, M.F., Hussai, S.M. Ve Grover, P.,(2009). In Vivo Genotoxicity Assessment Of Aluminium Oxide Nanomaterials In Rat Peripheral Blood Cells Using The Comet Assay And Micronucleus Test, *Mutagenesis*, 24, 245-251.
- 14. Abubakar, M.B.; Wan Zaidah Abdullah,3 Siti Amrah Sulaiman,4 And Boon Suen Ang5 (2014) Polyphenols As Key Players For The Antileukaemic Effects Of Propolis. *Evidence-Based Complementary And Alternative Medicine*; Article Id 371730, 11 Pages
- 15.Orsolic, N.,Benkovic, V., Lisicic, D.,Ddikic, D.Erhardt, J.And A.H.Knezevic, (2010). Protective Effects Of Propolis And Related Polyphenolic/Flavonoid Compounds Against Toxicity Induced By Irinotecan. *Medical Oncology*, Vol. 27, No. 4, Pp. 1346–1358.
- 16.Magda E. Mahmoud, And Samaa S. Elsoadaa2. (2013).Protective Effect Of Ascorbic Acid, Biopropolis And Royal Journal Of Natural Sciences Research Issn 2224-3186 (Paper) Issn 2225-0921 Vol.3, No.1, 102-112
- 17.Banskota, A. H.; Tezuka, Y.; Adnyana, K.; Midorikawa, K.; Matsushige, K.(2000). Cytotoxic, Hepatoprotective And Free Radical Scavenging Effects Of Propolis From Brazil, Peru, The Netherlands And China. *Journal Of Ethnopharmacology*, Vol.. 72,N. 1-2, P. 239-246.
- 18.Cardile, V.; Panico, A.; Gentile, B.; Borrelli, F.; Russo, A. Effect Of Propolis On Human Cartilage And Chondrocytes. *Life Sciences*, Vol. 73, N. 8, P. 1027-1035, 2003.
- 19.Martos, I.; Ferreres, F.; Tomas-Barberan, F. A.(2000). Identification Of Flavonoid Markers For Thebotanical Origin Of Eucalyptus Honey. *Journal Of Agricutural & Food Chemistry*, VOL. 48, N. 5, P. 1498-1502.

20.Viuda-Martos, M., Ruiz-Navajas, Y., Fernandez-Lopez, J., And Perez-Alvarez, J. A. (2008) Functional Properties Of Honey, Propolis, And Royal Jelly. *J. Food Sci.* 73, R117–R124.

- 21.Khalil, M. I. And Sulaiman, S. A. (2010) The Potential Role Of Honey And Its Polyphenols In Preventing Heart Diseases: A Review. Afr. J. Tradit. Complement Altern. Med. 7, 315–321.
- 22. Bennett RW, Persaud TVN, Moore KL. Teratological studies with aluminum in the rat. Teratology. (1974) ; 9 : 8-14.

- 23. Mokhtar I. Yousef and Afrah F. Salama (2009). Propolis protection from Reproductive toxicity caused by Aluminum Chloride in male Rats. Food and Chemical Toxicology. Vol. 47, Issue 6, Pages 1168-1175.
- 24. Tietz N.W. (1999). Text Book Of Clinical Chemistry. 3rd Ed. C.A. Burtis, E.R. Ashwood, *W.B. Saunders* P. 1698 1704.
- 25. Nakamura, T., Ohta, Y., Ohashi, K., Ikeno, K., Watanabe, R., Et Al. (2012) Protective Effect Of Brazilian Propolis Against Hepatic Oxidative Damage In Rats With Water-Immersion Restraint Stress. *Phytother. Res.* 26, 1482– 1489.
- 26..Barros Silva R., Santos N. A., Martins N. M., Ferreira D. A., J. Barbosa F., Et Al., (2013) Caffeic Acid Phenethyl Ester Protects Against The Dopaminergic Neuronal Loss Induced By 6-Hydroxydopamine In Rats. *Neuroscience* 233c, 86–94.
- 27. Adeneyea.A. And J. A. Olagunju, "Preliminary Hypoglycaemic And Hypolipidemic Activities Of The Aqueous Seed Extract Of Carica Papaya Linn. In Wistar Rats," *Biology And Medicine*, Vol. 1, No. 1, Pp. 1–10, 2009.

28.Waqar M.A.And Y. Mahmmod, Y. (2010). "Anti-Platelet, Antihypercholesterolemia And Anti-Oxidant Effects Of Ethanolic Extract Of Brassica Oleracea In High Fat Diet Provided Rats," World Applied Sciences Journal, Vol. 8, No. 1, Pp. 107– 112.

- 29. Luna,L.G.(1968).Processing &Tissue histologic Staining Methods The Amid Forces Institute Of Pathology. 3rd Ed. *Mcgraw Hill Books Comp.* New York, Toronto, Sydney. Pp; 12-13.
- 30 . Sas. 2012. Statistical Analysis System, User's Guide. Statistical. Version 9.1th Ed. Sas. *Inst. Inc. Cary.* N.C. Usa.
- 31.Ademuyiwa O, Agarwal R, Chandra R, Behari Jr (2008). Lead-Induced Phospholipidosis Ans Cholesterogenesis In Rat Tissues. *Chem. Biol. Interact.* Doi: 10.1016/J.Cbi.2008.10.057 (Pp. 7).
- 32.Anane ,R.; Creppy ,E.. (2001). Lipid Peroxidation Aspathway Of Aluminium Cytotoxicity In Human Skin Fibroblast Cultures: Prevention By Superoxid.Dismutase Catalase And Vitamins E And C. Human & Experimental Toxicology.;20(9):477-81.
- 33.Khattab I, Khattab I. Histological And Ultrastructural Studies On The Testis Of Rat After Treatment With Aluminium Chloride. *Aust J Basic Appl Sci.* 2007;1:63-72.
- 34.Singh Sarabjeet 1*, Ramandeep Singh2, Ajay S. Kushwah1, Gaurav Gupta.(2014). Neuroprotective Role Of Antioxidant And Pyranocarboxylic Acid Derivative

Against Alcl3 Induced Alzheimer's Disease In Rats. *Journal Of Coastal Life Medicine* 2014; 2(7): 547-554.

- 35.Arumugam Kalaiselvi1, Onorine Marcelline Suganthy2, Palaniandy Govindassamy2, Dasal Vasantharaja1, Balaji Gowri1, Venugopal Ramalingam . (2014). Influence Of Aluminium Chloride On Antioxidant System In The Testis And Epididymis Of Rats. *Iranian Journal Of Toxicology* Volume 8, No 24, Spring 2014. Ijt ,8 (24); 991-997
- 36. Kwiterovich Jr., P.O. (2000). The Metabolic Pathways Of High-Density Lipoprotein, Low-Density Lipoprotein, And Triglycerides: A Current Review," *American Journal Of Cardiology*, Vol. 86, No. 12, Pp. 5–10,
- 37..Newairy, A.A., A.F. Salama, H.M. Hussien And M.I. Yousef, (2009). Propolis Alleviates Aluminum Induce Lipid Peroxidation And Biochemical Parameters In Male Rats. *Food. Chem. Toxicol.*, 47: 1093-1098.Pmid : 19425229.
- 38..Koyu, A., Ozguner, F., Yilmaz, H., Uz, E., Cesur, G. Ve Ozcelik, N., (2009). The Protective Effect Of Caffeic Acid Phenethyl Ester (Cape) On
- Oxidative Stress In Rat Liver Exposed To The 900 Mhz Electromagnetic Field, *Toxicol. Ind. Health., 25, 429-434.*
- 39. Yousef, MI.And Salama, AF. (2009). Propolis Protection From Reproductive Toxicity Caused By Aluminium Chloride In Male Rats, *Food Chem. Toxicol.*, 47, 1168-1175.
- Lee MK, Moon SS, Lee SE, Bok SH, Jeong TS, Park YB, Choi MS. (2003).Naringenin 7-O-Cetyl Ether As Inhibitor Of Hmg-Coa Reductase And Modulator Of Plasma And Hepatic Lipids In High Cholesterol-Fed Rats. *Bioorg Med Chem* 11: 393.
- 41. Peer, PA;Trivedi,PC; Nigade, PB; Ghaisas, MM; Deshpande, AD.(2008). Cardioprotective Effect Of Azadirachtaindica A. Juss On Isoprenaline Induced Myocardial Infarction In Rats. *Int. J. Cardiol*, 126, 123–126. –
- Upaganlawar, A; Gandhi, C; Balaraman, R.(2009). Effect Of Green Tea And Vitamin E Combination In Isoproterenol Induced Myocardial Infarction In Rats. Plant Foods Hum. *Nutr*, 64, 75–80
- Rosalki, S.B.; Roberts, R; Katus, HA; Giannitsis, E;Aadenson,JH.(2004). Cardiac Biomarkers For Detection Of Myocardial Infarction: Perspectives From Past To Present. *Clin. Chem*, 50, 2205–2213. –

- 44. Nagaraja Haleagrahara, Julian Varkkey And Srikumar Chakravarthi (2011). Cardioprotective Effects Of Glycyrrhizic Acid Against Isoproterenol-Induced Myocardial Ischemia In Rats. *Int. J. Mol. Sci.* 12(10)
- Loh, K.K.; Sahoo, K.C; Kishore, K; Ray, R; Nag, Tc; Kumari, S; Arya, Ds.(2007). Effects Of Thalidomide On Isoprenaline-Induced Acute Myocardial Injury: A Haemodynamic, Histopathological And Ultrastructural Study. *Basic Clin. Pharmacol. Toxicol*, 100, 233–239.
- 46. Katz A.M; Messineo F.C.(1981). Lipid-Membrane Interactions And The Pathogenesis Of Ischemic Damage In The Myocardium. *Circ Res*
- ; 48: 1-16
- 47. Fernandes, A.A.H.; Novelli, E.I.B.; Fernandes J.A.(2006). Benefical Effects Of Propolis On Experimental Hypercholesterolaemia In Rabbits. *J. Brazilian Soc. Food Nutr., São Paulo, Sp*; VOL.31, (1): P. 65-78.
- Titkov ,E.S.; Oganesian ,G.A. (1995). The Chronic Action Of Large Doses Of Aluminum On Nervous And Cardiac Activities In Rats Administered It Intramuscularly. *Zh Evol Biokhim Fiziol.* ;31(1):52-8.
- 49. Velladurai1,P.; Anjanapriya,S.; Judithcaroline And Sasireka,N. (2014). Studies On Residual Analysis In Rabbit (Oryctolacuscuniculus) Treated With Aluminium Compounds. *Int.J.Curr.Microbiol.App.Sci* 3(1): 120-126
- 50. Peter Greaves. (2011). Histopathologt Of Preclinical Toxixity Studies :Interpretation And Relevance. Ch.7 Fourth Edition, Elsevier.
- 51. Al-Amoudi W (2015) Ameliorative Role And Antioxidant Effect Of Propolis Against Hepatotoxicity Of Fenvalerate In Albino Rats. *J Cytol Histol* 6: 303.