A STUDY OF CALVES SMALL INTESTINE INFECTED WITH SALMONELLA TYPHIMURIUM USING TRANSMISSION ELECTRON MICROSCOPIC

Faisal G. Habasha Abdul Wahab Yass Taha yassin Ghani Department of Internal and Preventive Medicine, College of Veterinary Medicine, University of Baghdad, Baghdad, Iraq (Received 4 March 2015, Accepted 29 september 2015)

Keywords: Calves, Salmonella, Microvilli.

ABSTRACT

The study were designed for *Salmonella typhimurium* infection in calves which carried out on sixteen normal colostrum fed Friesian calves, 3 to 6 weeks old.

Animals were divided into two equal groups. Group 1 inoculated orally with 1.5×10^{11} viablecells of *Salmonella typhimurium* and group 2 served as controls. The early ultrastructural changes observed in microvilli in infected calves due to *S. typhimurium* were characterized by local derangement with swelling on proximal end of microvilli in addition to presence of many bacteria either associated or adherent to

the microvilli.

INTRODUCTION

Salmonellosis has a significant impact on animal health, while cattle may be infected with many different serotypes (1). Bovine salmonellosis is caused mostly by *salmonella enterica*serovarTyphimurium. Salmonella typhimurium is the serotype most frequently isolated from calves (2)(3)(4).

Ultrastructural studies on Salmonellosis were reported in pigs(5), mice(6), rabbits (7) and human(8)..

The present paper is to report the results of our transmission electron microscopic longitudinal study on the small intestine of 3-6 weeks old calves experimentally infected with *Salmonella typhimurium*.

MATERIALS AND METHODS

Sixteen male Friesian calves, born and reared on dairy farm (Arab Iraq Company for livestock development) have been used. The dairy farm was selected because it had never had a history of any Salmonella isolation. The calves age ranged between 3-6 weeks and had 30-40 kg weight at the time of inoculation.

Challenge Organism:

A highly virulent and multiple drug resistant *S. typhimurium* isolated from feces of a calf at Al-Dahab Al-Abyadh village that died of severe enteritis and septicemia was selected to reproduce the disease experimentally.

Experimental design:

Sixteen calves were randomly divided into two equal groups. Group 1 was served as controls and group 2 was orally inoculated with 1.5x 10¹¹ CFU *S. typhimurium* organisms. Control calves were orally inoculated with sterile trypticase soy broth. One calf from each experimental group was killed at each of the following periods: 8, 16, 24, 36, 48, 72, 96 and 120 hours post inoculation (PI).

At the specified time of each experiment, the animal was anesthetized by infiltration of 3% Lidocaine through the flank region. The abdomen was quickly opened and samples were taken which were fixed in 0.75% glutaraldehyde in 0.1 M phosphate buffer, pH 7.3(310milimole) for 2 hours at room temperature.

The blocks were post fixed with 1% osmium tetroxide in 0.1 M phosphate buffer for one hour at 4C0, block stained with 1% uranyl acetate for 2 hours then dehydrated with graded ethanol of 25%, 50%, 65%, 75%, 85%, 95%, 99% and three changes of absolute ethanol. Prophylene oxide was used as an intermediate reagent for embedding with epoxy resin andpolymerized by incubation at 60 c^o in an oven for 48 hrs. Ultrathin sections were made with an ultramicrotome and double-stained with uranyl acetate and lead citrate. The specimens were examined by JEOL, Jem-1200 EX transmission electron microscope (9).

RESULTS AND DISCUSSION

The early ultra-structuralchanges observed in microvilli by TEM in infected calves infected with S. typhimurium were characterized by local derangement with little swelling on the proximal end in addition to the presence of many bacteria, either associated or adherent to the microvilli. One of our interesting findings is the ballooning of the microvilli, particularly at the junctional complex between two epithelial cells. The appearance of this ultra-structuralchange in the microvilli might be due to the attachment of S. typhimurium to their membrane. In addition to that this lesion indicates the early sign of degeneration of microvilli (10)(11). As the infection becomes more pronounced, the microvilli became short with more effacement from epithelial cells. By 96 hours PI complete disappearance of the microvilli was observed. This observation in the microvilli was different from the experimental study of Willie (12) who found the close association of S. typhinurium in experimentally infected pigs with the microvilli was seldomly associated with any morphological alteration(13). While the electron microscopic studies of intestinal tract of infected calves with salmonella found that the only alteration in the microvilli was characterized by irregularly shaped, shortened and thickened microvilli in some sites(14).

The effacement of the brush border of the small intestine by *S.typhimurium* resulted to the loss of brush border enzymes (which hydrolyze small peptides to free amino acids during the process of absorption (15).

The resultant loss of brush border could cause an impaired process of digestion and absorption. Shortening and loss of microvilli is accordance with decreased alkaline phosphatase activity (10). Alkaline phosphatase is located in the plasma membrane of microvilli (16)(17) and is considered as measurement of damage to the digestive absorb surface (18)(19).

The Embage<u>et al</u> (17) suggested that the increase in cytoplasmic Ca^{+2} concentration could cause actin filaments of the microvillous core cytoskeleton to be broken into short filaments (20), this would lead to fragmentation and vesiculation of microvilli. We observed that *S. typhimurium* invaded intestinal epithelium as early as 8 hours after challenge exposure through their brush

border(21). In contrast to the present findings Takeuchi (22) observed that penetration to the intestinal epithelium by S.typhimurium occurred most often at 12 hours after inoculation in guinea pigs and the usual portal of entry was not only through the brush border, but also occurred via the intercellular junctional complex between epithelial cells(23). Willie etal, (12)(24), detected earlier penetration of intestinal epithelium in pigs by S. heidelbergand S.typhimurium at 2 hours after inoculation. Intracellular Salmonella observed in the present study were usually intact and enclosed by a membrane, originating either from the apical or plasma membrane. Those intracellular Salmonella were responsible for the damage to the epithelial cells which started at 16 hours post inoculation and became more sever in epithelial cells of present study were probably due to the presence as the intracellular Salmonella produced cytotoxic effects. In comparison with the present findings Willie etal (12) observed less damage to the epithelial cells due to S.typhimurium which was characterized mainly by slight displacement of cytoplasm immediately surrounding the bacterium. The relatively rapid degeneration of mitochondria may affect the ability of cell to generate energy. One of the important energy requiring cell functions is that of active transport, which plays a role in absorption (25). The loss of microvilli reduces the absorptive surface (26). This together with functional deficiency and destruction of many epithelial cells may result in decreased absorption and cause osmotic diarrhea, as suggested for neonatal calf diarrhea (19) and transmissible gastroenteritis (27).

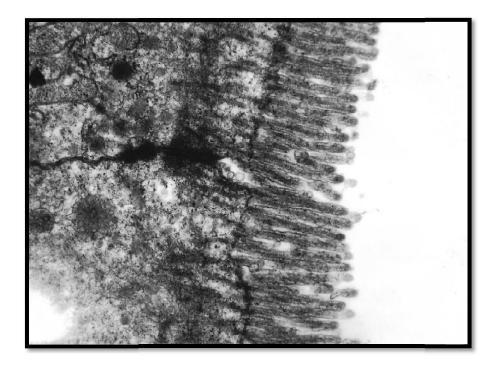

Fig.(1) Showing long, closely packed regular microvillus border in the control calf.Scale Bar=0.1 μm

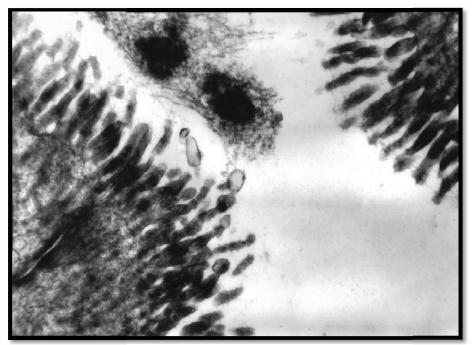

Fig.(2) Tow adjacent epithelial cells showing intact tripartite intercellular Junctions, in the ileum of normal calf (TEM).Scale Bar=0.1µm

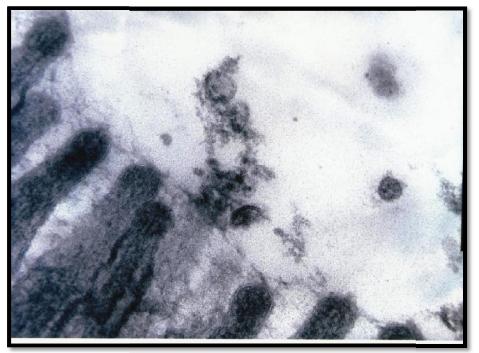

Fig.(3) Association of bacteria (arrow) with the microvilli at 8 hours (PI). Scale Bar= $0.1 \mu m$

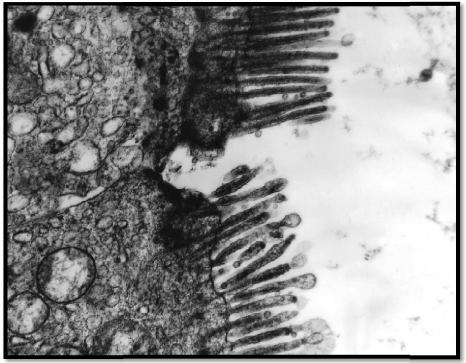

Fig.(4) local derangement with little swelling of the proximal end of the microvilli at 8 hours PI (TEM). Scale Bar=0.1µm

دراسة الأمعاء الدقيقة للعجول المخمجة تجريبيا بجراثيم السالمونيلا تايفيميوريم باستخدام باستخدام باستخدام

فيصل غازي حباشه عبدالوهاب عبد الرزاق ياس طه ياسين غني فرع الطب الباطني والوقائي البيطري، كلية الطب البيطري ، جامعة بغداد، بغداد، العراق.

الخلاصة

صممت هذه الدراسة لغرض معرفة جوانب امراض جراثيم السالمونيلا تايفيميوريم في العجول المخمجة تجريبا. اجريت الدراسة على ستة عشر عجلا من نوع الفريزيان، سبق وان تناولت اللبأ وبعمر 3-٦ أسابيع. قسمت العجول الى مجموعتين متساويتين ، اعطت المجموعة الأولى جرعة جراثيم السالمونيلا تايفيميوريم مقدارها (٢٠٤ ' ١٠) بينما عوملت المجموعة الثانية كمجموعة سيطره.

تُميزت التغيرُات الأولية لنتائج الفحص بالمجهر الالكتروني النافذ بتوهان الزغيبات وتورم طفيف في نهاباتها الدانية مع وجود عدد من البكتريا ملتصقة او مجاورة الى نهايتها القاصية.

REFERENCES

- 1. Huston, C.L.; Wittum, T.E.; Love, B.C. (2002): Persistent fecal shedding in Five dairy herds. J.A.V.M.A. 220, (5) 650-655.
- Huston, C.L. ;Wittum, T.E.; Love, B.C. (2002): Prevalence of fecal shedding of Salmonella Spp. In dairy herds. J.A.V.M.A. 220, (5) 645-649.
- Well,S.; Fedorka-Cray, P.J.; Besser, T.; McDonough, P. (1998) : E.coli O157 and Salmonella status on U.S. Dairy operations Nat.Ani. Heal. Monitoring system. U.S.Dept.ofAgriculure, Washington, D.C.

- 4. Mc Evoy, J.M.; Doherty, A. M.; Sheridan J.J. Blair, I.S.; McDowell, D.A.(2003: The prevalence of Salmonella spp.in bovine fecal, manure and carcass samples at a commercial abattoir. J. of Appl. Micro. 94, 693-700.
- Boltan, A.J.; Osborne, M.P. ;Wallis, T.S.; Stephan,J. (1999): Interaction of Salmonella cholerasuis, Salmonella dublinand Salmonella typhimuriumwith porcine and bovine terminal ilueum in vivo. Micro. 145, 2431-2441.
- 6. 6-Bradley, D. J.; Nafisa, G.; Stanley, F. (1994): Salmonella typhimurium initiates Murine infection by penetrating and destroying the specialized Epithelial M cells of the peyers patches. The J. of Exp. Med. Vol. 180.
- Mohamed, S.; Hindaway, M.; Sakara, Z.; Soliman, M. (2006): Light and electron microscopic study of the rabbit ileum at the region of pyeres patches. Egyptian Scociety of histology and cytology. The 30th conference Egypt.
- 8. Haqne, A.; Bowe, F.; Fitzhenry, R. J.; Frankel, G.; Thomson, M.; Heuschkel, R.; Murch, M.; Stevens, M. P. (2004): Early interactions of *Salmonella enterica*serovartyphimurium with human small intestinal epithelial explants. Gasteroenterology 53, 1424-1430.
- 9. Reynolds, E. (1963): The use of lead citrate and high PH as an electron-opaque stain in electron microscopy. J. Cell. Bio, 17, 208-211.
- 10. Frost, A.J.; Bland, A. P; Wallis, T.S. (1997): The early dynamic response of the calf ileal epithelium to *Salmonella typhimurium*, Vet. Path. 34, 369-386.
- Santos, R. L.; Zhang, S.; Tsolis, R. M.; Baumler, A. J.; Adams, L. G. (2002): Morphologic and Molecular characterization of *Salmonella typhimu*rium infection in neonatal calves. Vet. Path. 39, No. 2, 200-215.
- 12. Willie, C.; Olander, H.; Thacher, H. (1986): Studies on the pathogenesis of *Salmonella typhimurium* and *Salmonella cholerasuis*Varkhnzendrof infection in weanling pigs. Am. J. Vet. Res. 47, 76-83.
- Meyrholz, D.K.; Stebel, T.J.; Ackermann, M.R.;Carlson, S.A.; Johnes, B.D.; Pohlenz, J. (2002) Early epithelial invasion by *Salmonella enterica*serovarTyphimurium DT 104 in the swine ileum. Vet, Pathol. 39, 712-720.
- Yousif, A. A.; Al-Naqeeb, M. M.N. (2011) Electron microscopic study of ileum of mice infected experimentally with *Salmonella hadar*. Iraqi J. of Vet. Sci. 25, 2, 55-60.
- 15. Tobey, N.; William, H.; Roger, Y.; Tai-In, H.; Cindy, H. (1985): Human Intestinal brush border peptidases. Gasteroenterology 88, 913-926.
- 16. Eiohouz, A.; Crane, R. (1965): Studies on the organization of the brush border in intestinal epithelial cells I-Tris disruption of isolated hamster brush and density gradient separation of fractions. J. Cell. Bio. 26, 687-691.
- Overton, J. Eichouz. A.;Crane, R.(1965): Studies on the organization of the brush border in intestinal cells II. Fine structure of fractions of trisdisrupted hamster bush border. J. Cell. Bio. 26 693-706.
- 18. Crane, R. (1966): Enzyme and malabsorption. A concept of brush border membrane disease. Gastroenterology 50, 254-262.
- 19. Miller, D.; Crane, R. (1961): The digestive function of the epithelium of the small intestine I. An intracellular locus of disaccharide and sugar phosphatase hydrolysis. Biochem. Biopsy. Acta 52: 281-293.
- Embage, H.; Saunders, R.J.; Getty, S.; Hart, C. (1989): Interaction of enteropathogenic*E*. *coli* : 0111 with rabbit intestinal mucosa in vitro. Gasteroenterology 96, 1079-1086.

- Santos, R. L.; Raffatellu, M.; Bevins, C. L.;Adams, L. G.; Tukel, C.; Tsolis, R.M.; Baumler, A. J. (2009) Life inflamed intestine. Salmonella style. Trends microbiology 17: 498-506.
- 22. Takeuchi, A. (1967): Electron microscope studies of experimental Salmonella infection I.Penetration into the intestinal epithelium by *Salmonella typhimurium*. Am. J. Pathol. 501, 109-136.
- 23. Darwin, K., H.; Miller, V.L. (1999) Molecular basis of interaction of salmonella with the intestinal mucosa. Cli. Micro. Reviews. 12: 3, 405-425.
- Willie, C.; Harvey, J.; Lean, H. (1985): Studies on the pathogenesis of Salmonella heidelberg infection in weanling pigs. Am. J. Vet. Res. 46, 2300-2310.
- 25. Trier, J. (1967): Structure of mucosa of the small intestine as it relates to intestinal function. Fed. Proc. 26 : 1391-1404.
- Doughri, A.; Storz, J. (1977) Light and ultrastructural pathological changes in toxins corona virus infection of newborn calves. ZentralbVeteriner Med. (B) 24: 367-385.
- Pensaerton, R.; Haelterman, E.: Hinsman, E. (1970) Transmissablegasteroenteritis of swine virus-intestinal epithelium in isolated Jejunal loops. Arch. Ges. Virus Forsh. 31 : 335-351.