

**Iraqi Journal of Veterinary Sciences** 



www.vetmedmosul.com

# Role of alpha lipoic acid in protecting testes of adult rats from lead toxicity

## B.N. Al-Okaily<sup>1</sup> and H.F. Murad<sup>2</sup>

<sup>1</sup> Department of physiology, Biochemistry and Pharmacology, College of Veterinary Medicine, University of Baghdad, <sup>2</sup> Ministry of Agriculture, Directorate of Agriculture Government of Baghdad, Alkarkh, Iraq

Article information	Abstract
Article history: Received April 16, 2020 Accepted March 25, 2020 Available online February 22, 2021	The current study was conducted to investigate the role of alpha lipoic acid (ALA) against testicular toxicity- induced by lead acetate (PbAc) in rats. Four groups of adult Wistar albino rats (8 for each) were intubated daily for 56 days as follows; control (C)received dislled water; lead acetate at dose of 5mg/kg b.w (T1); ALA at dose of 60mg/kg b.w (T2) and and group T3 received both of PbAc + ALA at the same doses of above. Blood samples were collected at 0, 28 and 56 day of the experiment, then the sera were collected for determination of testosterone (T) and follicular stimulating hormone (FSH). At the end of the experiment, body weight, testes weight and epididymal sperm parameters was studied. Furthermore, histo-morphometric and histopathological study changes were examined. The results revealed a significant decrease in testes weight to body weight ratio, serum testosterone, sperm concentration and motility, diameters of seminiferous tubules, height of seminiferous epithelia and number of Leydig cells, moreover the results showed a significant increase in serum FSH, dead sperm and abnormal sperm morphology in group T1 when compared with the other groups. Comparing to lead acetate treated rats, group T3 showed an improvement at the level of the studied parameters, accompanied with mild congestion in the interstitial tissue with a marked developing proliferation of spermatogenic cells, as well as presence of mature spermatozoa in the seminiferous tubules. In conclusion, subchronic exposure of rats to lead acetate showed an amelioration of all reproductive parameters near to normal values due to the antioxidant effects of ALA and the histological changes of the testes confirmed such change in serum parameters and the beneficial role of ALA.
<i>Keywords</i> : Lead acetate Alpha lipoic acid Testes Epididymal sperm Leydigs cells	
Correspondence: B.N. Al-Okaily najimbaraa@gmail.com	

DOI: <u>10.33899/ijvs.2020.126814.1386</u>, ©2021, College of Veterinary Medicine, University of Mosul. This is an open access article under the CC BY 4.0 license (<u>http://creativecommons.org/licenses/by/4.0/</u>).

### Introduction

Globally, it is well established that main hazard to environmental health is by lead toxicity in animals and all ages of humankind particularly children with long-term exposure at very low levels and animals (1). Occupational and environmental exposure to lead was increased several folds resulting in the wide range of applications in industries, cosmetics, folk remedies, drugs and medicine (2). One major manifestation of accumulation of lead in the cells is attributed to induce oxidative stress that causing loss the integrity of the cell membrane, mitochondrial dysfunction, deoxyribinucleaic acid (DNA) damage, apoptosis and antioxidant defense systems of cells (3) via increased production of reactive oxygen species (ROS) which may be contributed to an increase in lipid peroxidation (LPO) level (4), moreover, the disorder of mitochondrial enzymes with a dropped antioxidants level by lead toxicity in spermatozoa resulting in alterations in sperm motility, acrosomal morphology, semen quality and increased tail anomalies (5). It has been observed that lead causes a decline in fertility via decreasing in the level of testosterone, moreover dropping in

testosterone production in rats was reported as well (6) after exposure to lead. Many potential adverse effects on the male reproductive system were being caused by exposure to lead including oligozoospermia, asthenozoospermia, libido reduction, sperm DNA damage, prostate gland abnormal function and serum testosterone alteration (7,8). Alpha lipoic acid (ALA) is a water and lipid soluble universal antioxidant, has a property that allows concentrating in cellular and extracellular environments. ALA is a dithiol compound enzymatically synthesized from octanoic acid in the mitochondria. The functions of ALA are a cofactor in several mitochondrial enzymes that involved in energy production (9). Concerning the male reproduction, many studies suggests that ALA has a key role to protect the testes and its functions against a broad spectrum of toxicant insults, where oxidative stress is a part of the underlying etiology (10,11). However, the role of alpha lipoic acid on testicular toxicityinduced by lead acetate in the rat model, however, has not been addressed previously. Therefore, this study was designed to elucidate the protective effects of ALA in ameliorating testicular dysfunction induced by lead mediated its antioxidant properties.

#### Materials and methods

#### Animals, housing and experimental design

Thirty-two adult male albino Wister rats were used in this study (13-15 weeks old and weighed 190-220 gram) from December 2018 to February 2019. The rats were housed in plastic cages  $70 \times 50 \times 15$  cm<sup>3</sup> at 20-22°C, humidity 50% -56% and 12 hours' light-dark period in an animal house of College of Veterinary Medicine/University of Baghdad. Rats were acclimatized for 15 days, then were randomly divided into 4 equal groups and each intubated daily for 56 days as follows: Group (C) intubated distilled water and served as control; group T1 was intubated 5mg/Kg B.W. of lead acetate trihydrate (Sigma-Aldrich Chemicals Co., St. Louis, USA) dissolved in distilled water; group T2 was intubated 60mg/Kg B.W. of ALA (10) and group T3 was intubated 5mg/Kg B.W of lead acetate and 60 mg/Kg of ALA. Fasting blood samples were collected by cardiac puncture technique by using a non-heparinized gel tube at 0, 28, and 56 days, serum was isolated into Eppendorf tubes and kept at -20°C for estimation of serum testosterone and FSH levels by using testosterone and FSH kits (Monobind Inc. USA) using ELISA technique according to (12,13). At the assigned time, the animals were fasted overnight, anesthetized and weighted. After sacrifice, the right and left testes were separated from the adjacent epididymis and removed from the animal body. Both left and right testes were weighed to measure the testicular weight to body weight ratio. The right testes were sectioned transversally, and specimens from the middle part were taken, then immediately fixed in freshly prepared 10% neutral formaldehyde. Then, sections were prepared in thickness 5-6µ and stained with hematoxylin and

306

eosin (H&E) according to (14) for morphometerical and histopathological studies including, diameter of seminiferous tubules, highest of seminiferous epithelium and Leydig's cell count (15). From left testis, suspended epididymal sperm was prepared to study epididymal sperm picture including, sperm concentration, abnormal morphology, motility and dead and life sperm (16,17).

#### Statistical analysis

Data was performed using SAS. One and Two Ways Analysis of Variance (ANOVA) and Least Significant Differences (LSD) were used to determine significant differences  $P \le 0.05$  (18).

#### Results

Lead acetate- treated group showed a significant (P≤ 0.05) decrease in testicular weight to body weight ratio as compared with the control and T3 groups, whereas, a significant increase in this parameter was observed in T2 and T3 treated groups as compared with the group T1 (figure-1A). Serum testosterone concentration decreased significantly (P $\leq$  0.05) in group T1 and T3 after 28 and 56 days of treatment compared with the control and T2 groups (figure -1B), however, utilization of ALA to lead acetate treated rats caused a moderate significant (P<0.05) increase in the testosterone concentration in group T3 compared with T1 group. Whereas, group T2 revealed a highly significant (P < 0.05) increase in testosterone level as compared with the other groups. Conversely, the current examinations demonstrated a significant (P≤0.05) increase in serum FSH concentration in groups T1and T3 at two treatment periods compared with control and T2 groups (figure -1C). In addition, a significantly increase in serum FSH of rats in groups T1and T3 was observed after 28 and 56 days of the experiment compared with pretreated period. The data in figure-2A-D recorded a significant ( $P \le 0.05$ ) changes in the percentage of dead sperm and abnormal morphology, characterized with hammered head, coiled tail, bent tail, and broken head with a significant decrease in motility and concentration of sperm in T1 and T3 as compared to control and T2 groups. Comparing with the control, a significant (P≤ 0.05) increase in sperm motility and concentration was observed in group T2. Statistical analysis showed there was a significant (P≤0.05) decrease in diameter of seminiferous tubules, highest of seminiferous epithelium and number of Leydig's cells in group T1 as compared with the other experimental groups (figure-2E-G). However, it was to be found a non- significant (P $\geq$  0.05) differences in these parameters between control and group T2 when compared between each other. Following treatment of rats with lead acetate and ALA showed a significant ( $P \le 0.05$ ) increased in these parameters as compared with group T3, which reflecting the antioxidant properties of ALA against PbAc on these parameters.

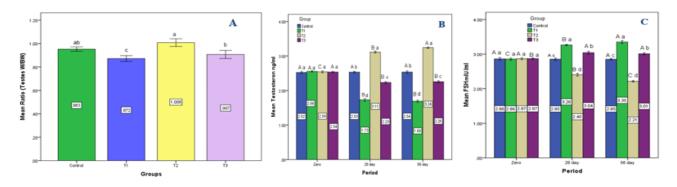

Figure 1: shows the effect of lead acetate and alpha lipoic acid or both on (A) testes weight / body weight ratio (B) serum testosterone and (C) follicular stimulating hormone concentration in adult male rats. Values are expressed as mean  $\pm$  SE. n=5. C: Control received distilled water. T1: Rats received 5mg/kg B.W PbAc. T2: Rats received 60mg/kg B.W of ALA. T3: Rats received 5mg/kg B.W of PbAc and 60mg/kg B.W of ALA. Different small letters mean significantly (P $\leq$ 0.05) different between groups. Different capital letters mean significantly (P $\leq$ 0.05) different within the time.

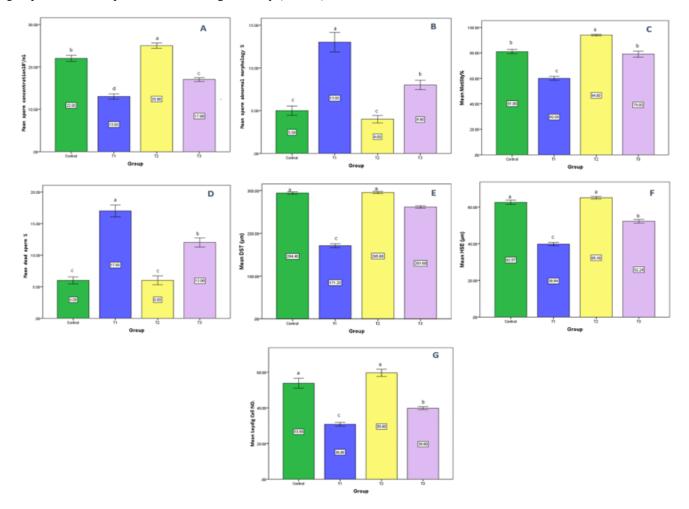

Figure 2: Shows the effect of lead acetate and alpha lipoic acid or both on sperm evaluation (A) concentration, (B) abnormal morphology, (C) motility, (D) dead sperm, (E) diameter of seminiferous tubules, (F) highest of seminiferous epithelium and (G) number of Leydigs cells in adult male rats for 56 day. Values are expressed as mean  $\pm$  SE. n=5.C: Control Group, T1: Rats received 5mg/kg B.W PbAc. T2: Rats received 60mg/kg B.W of ALA.T3: Rats received 5mg/kg B.W of PbAc and 60mg/kg B.W of ALA. Different small letters mean significantly different (P≤0.05) between groups.

Microscopic examination of testicular sections of the control group showed the normal histological architecture with normal seminiferous tubules, regular basement membrane with different stages of spermatogenic cells and spermatozoa filled the center of seminiferous tubules (Figure 3 and 4). Whereas, group T1 (lead acetate-treated group) showed marked changes in testicular histology characterized by reduce in diameter with complete absence of spermatozoa, together with great increase of interstitial space and marked reduction of Leydigs cells (Figure 5). Other sections manifested various degree of degeneration, necrosis of germinal epithelium, disruption of ST epithelial with presence of interstitial edema and atrophied or absence of Leydigs cells, also some of ST filled with eosinophilic edematous associated with hemorrhage and apoptotic cells was observed (Figure 6-10). Group T3 (lead acetate and ALA-treated group) showed a tendency towards a return to normalcy characterized by moderate to marked developing proliferation of spermatogenic cells with a number of Sertoli cells together with moderate interstitial edema containing number of Leydigs cells (Figure 11), furthermore, presence of mature spermatozoa was noticed in the lumen of seminiferous tubules (Figure 12). However, normal spermatogenesis with well intact tubular basement membrane and spermatogenic cells was observed in groupT2, that was identical to the control group (Figure 13 and 14).

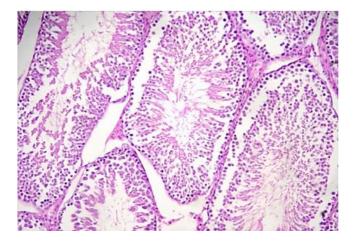

Figure 3: Section in testes of control rats with normal architecture of seminiferous tubules (ST) and Leydig cells (H&E stain 10X).

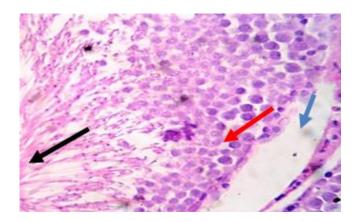

Figure 4: Section in testes of control rats with different stages of spermatogenic cells; spermatogonia blue arrow, spermatocyte red arrow and spermatid black arrow (H&E stain 40X).

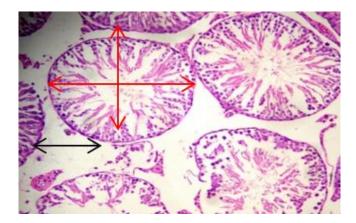

Figure 5: Section in testis of group T1 revealed reduction in diameter of seminiferous tubules four heeded red arrow and increase interstitial space double-headed black arrow (H&E stain 110X).

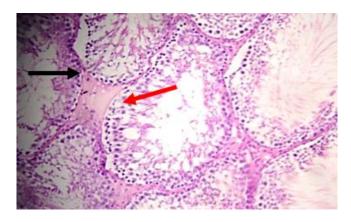

Figure 6: Section in testis of group T1shows interstitial edema black arrow and ST vacuole red arrow (H&E stain 10X).

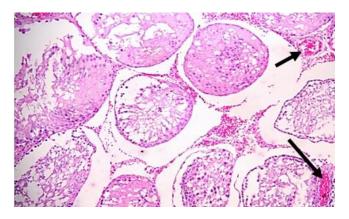

Figure 7: Section in testis of group T1 shows vascular congestion of interstitial space black arrow (H&E stain 10X).

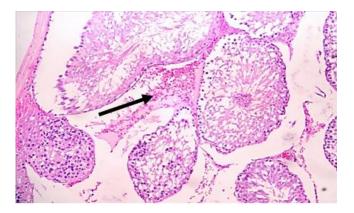

Figure 8: Section in testis of group T1 shows interstitial hemorrhage with edema black arrow (H&E stain 10X).

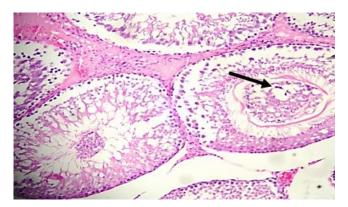

Figure 9: Section in testis of group T1 shows vacuolation with sloughed tubular epithelium and major edema (H&E stain 40X).

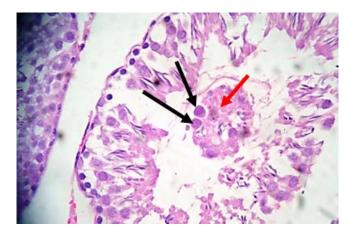

Figure 10: Section in testis of group T1 shows apoptotic cells black arrow with necrotic spermatid in the center of ST red arrow (H&E stain 40X).

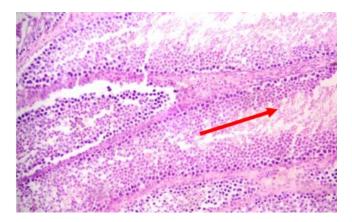

Figure 11: Section in testis of group T2shows normal architecture of ST with narrow lumen red arrow and prominence leydig cells (H&E stain 10X).

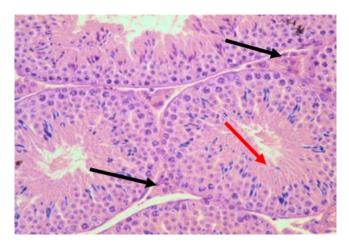

Figure 12: Section in testis of group T2 shows normal architecture of ST and lumen filled with sperm red arrow and prominence leydig cells black arrow (H&E stain 40X).

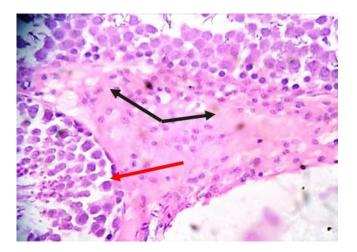

Figure 13: Section in testis of group T3 shows Leydig cell embedded in the edematous fluids in black arrow and normal sertoli cell red arrow (H&E stain 40X).

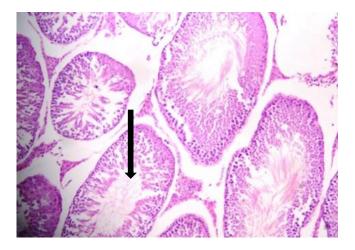

Figure 14: Section in testis of group T3 shows mature spermatozoa in the lumen of ST black arrow (H&E stain 10X).

#### Discussion

Current results showed a significant decrease in testicular weight/ body weight ratio in group T1 compared with other treated groups, this could be explained due to induced of oxidative stress. These results were in agreement with a number of studies (11,19). Some studies reported that an elevation in serum and testicular oxidative damage in rats exposed to lead causing decrease in the number of Leydig cells, germ cells and inhibition/or impairment of spermatogenesis, may be due to induced apoptosis (20,21). Studies have also showed that the decrease in testicular weight is attributed to reduce in testicular size with degeneration, necrosis, thickened of basement membrane and scanty of Leydig's cells (22).

Administration of ALA led to increase this ratio levels in the T2 group, also it could be increased this ratio in the groups T3 that was exposed to lead compared with the control levels, may be attributed to a potential antioxidant properties of ALA in overwhelm the adverse effect of lead (23) via inhibiting the generation of hydroxy radicals that attack sulphur-containing antioxidants to sustain the levels of protein thiols and modulate tissue endogenous antioxidants (24). Lead has been found to cause a significant decrease in testosterone hormone concentration through the experimental periods in T1 group, this result was consistent with that recorded by Wahab et al., (25). A decreased in testosterone could be resulted by the effect of lead acetate on the axial of hypophysis-pituitary-testes and/or by decreasing in the activity of testicular steroidogenic enzymes, such as 3betahydroxysteroid dehydrogenase  $(3\beta$ -HSD), 17betahydroxy dehydrogenase (17β-HSD) resulted to Sertoli and Leydig cells insufficiency causes testicular damage and decrease in testosterone synthesis (6,8). Moreover, we have observed an increase in FSH concentration in lead acetate treated group. This result was agreement with (8). High concentration of serum FSH is consider to be reliable indicator of seminiferous tubule damage and associated with oligispermia (26) with inhibin B overproduction suggesting an impairment of spermatogenesis (7). Earlier study showed change in FSH concentration among the workers whom exposed to low and high level of lead (27), but (28) has found correlation between sex hormones non-significant concentration with blood lead level in workers of battery factory. Accordingly, the results of the current study support the idea that related to the primary effect of lead on testicular tissue in short -term with low doses, revealed that subclinical testicular damage with low testosterone and increase in FSH level. Whereas, the secondary effect of lead appears as a hypothalamic or pituitary disturbance at high doses with different periods of exposure take place (29).

Analysis of semen parameters allows clinicians to make an almost perfect diagnosis of oxidative stress (30). Current results reflect the potential deleterious effects of lead acetate on spermatozoal parameters. These results were going in line with the other studies (31,32). Furthermore, a decrease in serum testosterone and increase in FSH concentrations could be induced some alterations in spermatogenesis and steroids biosynthesis that affected on sperm quality and male fertility (33). The low production of ROS by spermatozoa at physiological levels is essential for spermiogenesis, capacitation, acrosome reaction and sperm-oocyte fusion (34). Whereas, unbalanced in oxidant/antioxidant status with the increase formation of LPO (35) associated with destruction of sperm plasma membrane, losing integrity of mitochondrial membrane and sperm DNA damage leading to infertility (34). Co-treatment of lead with ALA shows a significant improvement in sperm parameters may be due the potential antioxidant properties of ALA through its ability to scavenge FRs in aqueous and non-aqueous phases (36) and its ability to synthesized robust shield surrounding the sperm cell membrane (23). In our study, histopathological alterations in lead treated rats characterized with degenerative changes was observed in lead acetate treated rats due to negatively effects on male reproductive system. These results were similar with other studies (19,37). Such changes due to oxidative stress-induced by lead attributed to protein interaction mechanisms and induced programing cell death associated with decline in testosterone hormone (38) as well as, supposed that cytoskeleton dysfunction might inhibit the synthesis and/or transport LH receptors, these results correlated with (6). Supplementation of both lead and ALA for 56 day caused rrearrangement of histopathological changes of the testes near to normal against lead acetate and restored their activity. These effects are consistent to (39). Also we observed that ALA treated rats manifested an improvement in functions of the testes. ALA giving protection via its action on intracellular, extracellular and at the membrane level, hence it is regulating the metabolism, increased availability of mitochondrial co-enzymes and improvement of protection of free radicals to eventually leading to the reduction in the incidence of mitochondrial dysfunction and then sufficient amount of ATP production (40).

#### Conclusion

The novel findings of this study are that the subchronic administration of ALA attenuates lead acetate toxicity, improvement of hormonal profile, decreases the testicular and body oxidative damage in rats.

#### Acknowledgments

We would to express our thanks to College of Veterinary Medicine, University of Baghdad for support to completing this work.

#### **Conflict of interest**

No conflicts of interests are declared by authors for the contents in the manuscript.

#### References

- Kumar VL, Muralidhara M. Ameliorative effects of ferulic acid against lead acetate-induced oxidative stress, mitochondrial dysfunctions and toxicity in prepubertal rat brain. Neurochem Res. 2014;39(12):2501-2515. Doi: <u>10.1007/s11064-014-1451-7</u>
- Ahmed M, Siddiqui MK. Low level lead exposure and oxidative stress: Current opinions. Clin Chem Acta. 2007;283:57-64. Doi: 10.1016/j.cca.2007.04.024
- Hsu PC, Guo YL. Antioxidant nutrients and lead toxicity. Toxicol. 2002;180(1):33-44. Doi: <u>10.1016/s0300-483x(02)00380-3</u>
- Rehman S. Effect of lead on lipid peroxidation, phospholipids composition, and methylation in erythrocyte of human. Biol Trace Elem Res. 2013;154(3):433-9. Doi: <u>10.1007/s12011-013-9745-1</u>

- Anjum MR, Madhu P, Reddy KP, Reddy PS. The protective effects of zinc in lead-induced testicular and epididymal toxicity in Wistar rats. Toxicol Ind Health. 2017;33:265-276. Doi: 10.1177/0748233716637543
- Tutkun L, Iritas SB, Ilter H, Gunduzoz M, Deniz S. Effects of occupational lead exposure on testosterone secretion. Med Sci. 2018;7(4):886-890. Doi: <u>10.5455/medscience.2018.07.8880</u>
- Gandhi J, Hernandez RJ, Chen A, Smith NL, Sheynkin YR, Joshi G, Khan SA. Impaired hypothalamic-pituitary-testicular axis activity, spermatogenesis, and sperm function promote infertility in males with lead poisoning. Zygote. 2017;25(2): 103-110. Doi: 10.1017/S0967199417000028
- Kumar S. Occupational and environmental exposure to lead and reproductive health impairment: An overview. Indian J Occup Environ Med. 2018;22(3):128-137. Doi: <u>10.4103/ijoem.IJOEM 126 18</u>
- Cronan JE. Assembly of lipoic acid on its cognate enzymes: an extraordinary and essential biosynthetic pathway. Microbiol Mol Biol Rev. 2016;80:429-450. Doi: <u>10.1128/MMBR.00073-15</u>
- Alwan MS, Al-Okialy BN. Role of alpha lipoic acid in oxidant /antioxidant status and gene expression of glutathione reductase in hydrogen peroxide exposed rats: (Part -2). IJVM. 2018;42(2):51-58.
- Shaygannia E, Tavalaee M, Akhavanfarid GR, Rahimi M, Dattilo M, Nasr-Esfahani MH. Alpha-Lipoic Acid improves the testicular dysfunction in rats induced by varicocele. Andrologia. 2018;50(9):e13085. Doi: <u>10.1111/and.13085</u>
- Cumming DC, Wall CR. Non sex hormone binding globulin bound testosterone as a marker for hyperandrogensim. J Clin Endocrinol Metab. 1985;61:873-876. Doi: <u>10.1210/jcem-61-5-873</u>
- Simoni M, Gromoll J, Nieschlag E. The follicular stimulating hormone receptor: Biochemistry, molecular biology, physiology and pathophysiology. Endocr Rev. 1997;18:739-773. Doi: <u>10.1210/edrv.18.6.0320</u>
- Suvarna KS, Layton C, Bancroft JD. Bancroft's theory and practice of histological techniques. New York: Elsevier Health Sciences; 2018. 40-139 p.
- Weisis DB, Rodrigues-Rigan L, Smith KD, Chowdhury A, Steinbrger I. Quantification of leydig cell in testicular biopsies of oligospermic men with varicocelle. Fertil Steril. 1978;30(3):305-312. Doi: 10.1016/s0015-0282(16)43517-x
- Sakamato J, Hashimoto K. Reproductive toxicity of acrylamide and related compounds in mice- effect on fertility and sperm morphology. Arch Toxicol. 1986;95:201-205. Doi: <u>10.1007/BF00290538</u>
- Vasan SS. Semen analysis and sperm function tests: How much to test? Indian J Urol. 2011;27(1):41-48. Doi: <u>10.4103/0970-1591.78424</u>
- Snedecor GW, Cochran WG. Statistical Methods. 6<sup>th</sup> ed. Iowa: Iowa State University Press; 1973. 238-248 p.
- Ali SA, Al-Derawi KA, Al- monsour NAA. Testicular toxic effect of lead acetate on adult male rats and the potential protective role of alcoholic extract of *Panax ginseng* (histological, histomorphometric and physiological). Sci J Med Res. 2018;2(6):87-92.
- Haouas Z, Zidi I, Sallem A, Bhouri R, Ajina T, Zaouali M, Mehdi M. Reproductive toxicity of lead acetate in adult male rats: histopathological and cytotoxic studies. J Cytol Histol. 2015;6:293. Doi: 10.4172/2157-7099.1000293
- Hassan E, El-Neweshy M, Hassan M, Noreldin A. Thymoquinone attenuates testicular and spermotoxicity following subchronic lead exposure in male rats: Possible mechanisms are involved. Life sci. 2019;230:132-140. Doi: 10.1016/j.lfs.2019.05.067
- Ekeh FN, Ikele CB, Obiezue R. The effect of lead acetate on the testes of male albino rats. Adv Life Sci Technol. 2015;38: 70-74.
- Prathima P, Pavani R, Sukeerthi S, Sainath SB. α-Lipoic acid inhibits testicular and epididymal oxidative damage and improves fertility efficacy in arsenic-intoxicated rats. J Biochem Mol Toxicol. 2018;32(2):e22016. Doi: <u>10.1002/jbt.22016</u>
- Hasan AA, Asim RA. Effect of vitamin C and acetylsalicylic acid supplementation on some hematological value, heat shock protein 70 concentration and growth hormone level in broiler exposed to heat stress. Iraqi J Vet Sci. 2020. 34(2):357-363. Doi: 10.33899/ijvs.2019.125950.1195

- Wahab OA, Princely AC, Oluwadamilare AA, Oore-oluwapo DO, Blessing AO, Alfred EF. Clomiphene citrate ameliorated lead acetateinduced reproductive toxicity in male Wistar rats.2019. JBRA Assist Reprod. 2012;23(4):336-343. Doi: <u>10.5935/1518-0557.20190038</u>
- Zeqiraj A, Beadini S, Beadini N, Aliu H, Gashi Z, Elezaj S, Shabani A. Male infertility and sperm DNA fragmentation. Maced J Med Sci. 2018;6(8):1342-1345. Doi: <u>10.3889/oamjms.2018.311</u>
- Assennato G, Paci C, Baser ME, Molinini R, Candela RG, Altamura BM, Giorgino R. Sperm count suppression without endocrine dysfunction in lead-exposed men. Arch Environ Health. 1987;42:124-127.
- Erfurth EM, Gerhardsson L, Nilsson A, Rylander L, Schütz A, Skerfving S, Börjesson J. Effects of lead on the endocrine system in lead smelter workers. Arch Environ Health. 2001;56(5):449-55. Doi: 10.1080/00039890109604481
- Doumouchtsis KK, Doumouchtsis SK, Doumouchtsis EK, Perrea DN. The effect of lead intoxication on endocrine functions. J Endocrinol Invest. 2009;32(2):175-183. Doi: <u>10.1007/BF03345710</u>
- Agarwal A, Majzoub A. Laboratory tests for oxidative stress. Indian J Urol. 2017;33(3):199-206. Doi: <u>10.4103/iju.JJU\_9\_17</u>
- Rao F, Zhai Y, Sun F. Punicalagin mollifies lead acetate-induced oxidative imbalance in male reproductive system. Int J Mol Sci. 2016;17(8):1269. Doi: <u>10.3390/ijms17081269</u>
- Li C, Zhoa K, Zhang H, Liu L, Xiong F, Wang K, Chen B. Lead exposure reduce sperm quality and DNA integrity in mice. Enviro Toxicol. 2018;3(5):594-602. Doi: <u>10.1002/tox.22545</u>
- Sudjarwo SA, Sudjawo GW, Koemiasari. Protective effect of curcumin on lead acetate-induced testicular toxicity in Wistar rats. Res Pharm Sci. 2017;12(5): 381-390. Doi: <u>10.4103/1735-5362.213983</u>
- Dutta S, Majzoub A, Agarwal A. Oxidative stress and sperm function: A systematic review on evaluation and management. Arab J Urol. 2019;17(2):87-97. doi: <u>10.1080/2090598X.2019.1599624</u>
- Al-Ajeli RR, Al-Qadhi AS, Al-Mahmood SS, Alkattan LM. Pathological study of neoplasms surgically excised from animals attended the veterinary teaching hospital. Iraqi J Vet Sci. 2021;35(1):9-14. Doi: <u>10.33899/ijvs.2019.126188.1260</u>
- Taherian SS, Khayamabed R, Tavalaee M, Nasr-Esfahani MH. Alphalipoic acid minimises reactive oxygen species-induced damages during sperm processing. Androl. 2019;e13314. Doi: <u>10.1111/and.13314</u>
- 37. Sarhan NR. The Ameliorating effect of sodium selenite on the histological changes and expression of caspase-3 in the testes of monosodium glutamate-treated rats: Light and electron microscopic study. J Microsc Ultrast. 2018;6(2):105-115. Doi: 10.4103/jmau.jmau\_2\_18
- El Shafai A, Zohdy N, El Mulla K, Hassan M, Morad N. Light and electron microscopic study of the toxic effect of prolonged lead exposure on the seminiferous tubules of albino rats and the possible protective effect of ascorbic acid. Food Chem Toxicol. 2011;49(4):734-743. Doi: <u>10.1016/j.fct.2010.11.033</u>
- Gawish AM. The protective role of alpha lipoic acid against pesticides induced testicular toxicity- histopathological and histochemical studies. J Aqua Res Develop. 2010;1:101. Doi: 10.4172/2155-9546.1000101
- Ibrahim SF, Osman K, Das S, Othman AM, Majid NA, Rahman MPA. A study of the antioxidant effect of alpha lipoic acids on sperm quality. Clin. 2008;63(4):545-550. Doi: <u>10.1590/S1807-59322008000400022</u>

# دور حمض الفا ليبويك في حماية الخصى من سمية خلات الرصاص المستحدثة في الجرذان البالغة

# براء نجم العقيلي ' وحيدر فؤاد مراد '

افرع الفسلجة، الكيمياء الحيوية والأدوية، كلية الطب البيطري، جامعة بغداد، أوزارة الزراعة، مديرية الزراعة في محافظة بغداد، الكرخ، العراق

#### الخلاصة

لقد أجريت الدراسة الحالية للتحقق من دور حمض ألفا ليبويك في الحماية من تسمم الخصبي المستحدثة بخلات الرصاص في الجر ذان البالغة. تم استخدام أربع مجاميع من ذكور الجرذان البالغة (٨ لكل منها) وعوملت لمدة ٦٥ يوماً على النحو التالي؛ السيطرة أعطيت الُماء المقطر ؟ خلات الرصاص بجرعة ٥ ملغم / كغم من وزن الجسم للمجوعة الأولى؛ حمض ألفا ليبويك بجرعة ٦٠ ملغم / كغم من وزن الجسم للمجموعة الثانية، أما المجموعة الثالثة فقد أعطيت كل من خلات الرصاص وحمض ألفا ليبويك بنفس الجرع السابقة. جمعت عينات الدم للفتر ات • و ٢٨ و ٥٦ يوماً من التجربة، ثم تم جمع مصل الدم لتقدير هر مون التستوستيرون والهرمون المحفز الجريبات. في نهاية التجربة، تمت در اسة وزن الجسم، وزن الخصية ومعايير الحيوانات المنوية للبربخ. علاوة على ذلك، تم فحص التغيرات النسيجية المورفومترية والنسيجية المرضية. كشفت النتائج أن هناك انخفاضًا معنويا في هرمون التستوستيرون في مصل الدم، نسبة وزن الخصى إلى وزن الجسم، تركيز وحركة الحيوانات المنوية، وأقطار الأنابيب المنوية، وارتفاع ظهارة المنوية وعدد خلايا لايدج، كما أظهرت النتائج زيادة كبيرة في هرمون محفز الجريبات المصل، والحيوانات المنوية الميتة والتشكُّل غير الطبيعي للحيوانات المنوية في المجموعة الأولى مقارنة مع الفئران المعالجة بخلات الرصَّاص. أظهرت المجموعة الثالثة تحسنا على مستوى المعايير المدروسة مصحوبة باحتقان خفيف في النسيج الخلالي مع تكاثر ملحوظ في نمو الخلايا المنوية، وكذلك وجوَّد الحيوَّانات المُنويَّة الناضجة في النبيبات المنوية. نستنتج من ذلك أن المعاملة بحمض الفا ليبويك خفف من التسمم تحت المزمن بخلات الرصاص في خصبي الجرذان المعاملة بهما وأكدت التغيرات النسيجية للخصيتين هذا التغيير في معايير المصل والدور المفيد لحمض الفا ليبويك