ISSN: 1812–1217 E- ISSN: 1998-0345

Effects of Local Application of Hyaluronic Acid on Postoperative Sequelae after Surgical Removal of Impacted Lower Third Molars

Erbil Health Directorate, MOH, Iraq

Department of Oral and Maxillofacial SurgeryCollege of Dentistry, University of Mosul

Imad Sadiq Marouf BDS, (Master student)

Atalla F. RejabBDS., MSc, FIBMFS.(Asst.Prof.)

الخلاصة

الأهداف: تهدف الدراسة الحالية الى تقيم فعالية النطبيق الموضعي لمادة حامض الهيالورونيك على الالم وتورم الوجه والتشنج العضلي بعد قلع ضرس العقل للفك السفلي. مواد وطرق البحث: تم إجراء البحث على ٤٤ مريضا بعد التأكد من عدم معاناتهم من اية أمراض مزمنة. تراوحت أعمار المرضى بين ١٨-٢٩ عاما. لم يكن لدى المرضى أعراض إلتهاب في ضرس العقل وفي الأنسجة التي حوله عند اجراء القلع الجراحي. تم تقسيم المرضى بصورة عشوائية الى مجموعتين. المجموعة الأولى وشملت ٢٢ مريضا استخدم حامض الهيالورونيك بتركيز ١٨٠ لكل مل وتم وضعه في حفرة ضرس العقل الفك السفلي بعد القلع الجراحي، أما المجموعة الثانية (المجموعة الضابطة) من المرضى فلم تتم إضافة أي الأولى، الثالثة، والسابعة لما بعد الجراحة. تقييم مستوى الألم تم بإستخدام مقياس التصنيف الرقمي (NRS). النتائج: كان مقياس كل من الألم وتورم الوجه والتشنج العضلي عالي في اليوم الأول بعد الجراحة ثم إنخفض تدريجيا في كل من المجموعة الضابطة ومجموعة حامض هيالورونيك في اليوم الثالث والسابع لما بعد الجراحة. كما أثبتت نتائج الدراسة أن هناك فروقات ذات دلالة احصائية في درجات الألم بين المجموعة الضابطة ومجموعة عني في اليوم الأول والثالث فقط لما بعد الجراحة. لم تكن هناك فروقات ذات دلالة احصائية بين المجموعتين في اليوم الأول والثالث فقط لما بعد الجراحة. لم تكن هناك فروقات ذات دلالة احصائية بين المجموعتين في اليوم الأول والثالث فقط لما بعد الجراحة. لم تكن هناك فروقات ذات دلالة احصائية بين المجموعتين في اليوم الأول والثالث فقط لما بعد الجراحة. لم تكن هناك فروقات ذات دلالة احصائية بين المجموعتين فياليوم الأول والثالث فقط لما بعد الجراحة. لم تكن هناك فروقات ذات دلالة احصائية بين المجموعتين في اليوم الأول والثالث فقط لما بعد الجراحة. لم تكن هناك فروقات ذات دلالة احصائية بين المجموعتين في اليوم الأول والثالث فقط لما بعد الجراحة لم تكن هناك من وقات ذات دلالة احصائية المن المجموعتين المجموعة الخراحة.

ABSTRACT

Aims: The aims of the current research is to estimate the effectiveness local application of hyaluronic acid (HA) gel on pain, facial swelling, and trismus after extraction of impacted mandibular third molars. Materials and Methods: The research included a total of 44 healthy patients between the ages of 18-29 years with asymptomatic impacted lower third molars at time of extraction. Patients were randomly divided into two groups; 0.8% HA was applied to the HA group (n=22) while nothing was applied in the control group (n=22). Patients' pain levels were assessed at the first, third and seventh postoperative days and the pain scored on a numerical rating scale (NRS). Results: Pain score, facial swelling and trismus were highest on the first postoperative day and decreased gradually in both Control and HA group on the 3rd and 7th postoperative days. There were statistically significant differences in Pain scores between Control and HA groups on the three postoperative days. However, for swelling the difference between the two groups was significant just on the 1st and 3rd postoperative days. There were no significant differences between the two groups regarding trismus over the days of review. Conclusions: The results of this study showed that after surgical removal of impacted teeth HA can produce an analgesic effect and therefore it may have a clinical benefit in reducing postoperative pain and facial swelling.

Keywords: hyaluronic acid, pain, trismus, swelling, third molar impaction.

Marouf IS., Rejab AF. Effects of Local Application of Hyaluronic Acid on Postoperative Sequelae after Surgical Removal of Impacted Lower Third Molars. *Al–Rafidain Dent J.* 2020; 20(2):154-164.

DOI: <u>10.33899/rden.2020.126803.1026</u> ©2020, College of Dentistry, University of Mosul.

Received: 15/3/2020 **Sent to Referees:** 20/3/2020 **Accepted for Publication:** 29/4/2020 This is an <u>open access</u> article under the CC BY 4.0 license (http://creativecommons.org/licenses/by/4.0/).

INTRODUCTION

Impaction of third molar is a prevalent state associated with different degrees of difficulties of removal operation and danger of complications that affects postoperative wellness of patients in the first few days following surgical removal ¹. The major complications that occur after surgical removal of mandibular third molars are delayed wound healing, inflammation, facial swelling, discomfort, and trismus ². Several studies were focused on reducing the complications after third molar surgery 3, 4. Some of these studies focused on use of medical drugs. For example researches have manifested on a useful influence of the use of nonsteroidal and steroidal anti-inflammatory drugs after operation in minimizing oedema and trismus manifestations 4, 5. Nevertheless, these medicines can cause considerable side effects systematically and are contraindicated in some patients due to their potential side effects such as adrenal gland dysfunction, retarded healing of wound and increased susceptibility to infection ^{6, 7}. Such concerns inspired researchers to investigate or research the use of other biomaterials such as hyaluronic acid (HA). Hyaluronic acid or hyaluronan is a glycosaminoglygan of high molecular weight (50-8000 kilodalton). Its chemical architecture consists of repeated non-sulfated of N- acetylglucosamine and Dglucuronic acid disaccharide units ^{8, 9}. It's one

of components of extracellular matrix of synovial fluid, connective tissue, embryonic mesenchyme, skin, vitreous humor, and mineralized hard tissue like cementum and bone. It has diverse physiological and structural functions, including cellular and extracellular interactions, interactions with growth factors, in addition to tissue lubrication and homeostasis control, 10. It has a key role in the procedure of morphogenesis and cure of wounds 11, 12. It's thought to stimulate cell migration, adhesion, reproduction differentiation leading to tissue reconstruction, reepithelialization of epidermis, and bone formation 13-16. Hyaluronic acid is safe to use in medicine, because it is biocompatible and non-toxic 17, 18.

Hyaluronic acid used widely in the field of orthopedics, dermatology, and pharmacology for the treatment of inflammatory process of osteoarthritis rheumatoid arthritis ²⁰, and radio-epithelitis ²¹. Rabasseda 22 reviewed the use of HA for the treatment of inflammatory conditions of the knee and temporomandibular joint, which has led to study and for the first time in field of dentistry of its topical application in the treatment of periodontal diseases. Hyaluronic acid has shown anti-inflammatory, antiedematous and antibacterial effects ²³.

The available studies provide insufficient information to assess the efficacy of the usage of HA after dental surgeries. Hence, the goal

of this clinical experiment was to investigate whether there is any beneficial value of local application of 0.8% hyaluronic acid gel (Gengigel ® Prof Syringes, Ricerfarma, Italy) on the postoperative swelling, pain, and trismus.

MATERIALS AND METHODS

Patient selection:

The research is a randomized, controlled, prospective study conducted in dental hospital at Erbil, Iraq. Forty-four patients who aged between 18-29 years old were enrolled in the study and provided a signed statement of informed consent. The patients had either (vertical, mesioangular, distoangular, and horizontal) type of impaction according to Winters classification, with class II level B according to Bell and Gregory classification of impaction with partial or total bone cover. Patients with no systemic disease or allergy, or bleeding problems were included in the study.

The following patients were excluded from the study: those with acute infection such as pericoronitis and/or pain on the tooth site before extraction, those who were taking drugs such as corticosteroids and contraceptives that affect the postsurgical amount of swelling on the face and healing process, those who had undergone antibiotic or steroidal /non-steroidal analgesics during the preceding 15 days before surgery, those

who were pregnant or nursing a baby, and operations which take time more than one hour.

Study design:

In order to minimize differences, all patients were operated by the same oral surgeon with standardized surgical technique and equipment. Patients were divided randomly into 2 groups: study group (22 patients) hyaluronic acid gel locally applied into the socket; control group (22 patients) nothing was applied into the socket.

Statistical analysis:

The statistical analysis was carried out using Social Sciences Statistics System version 26 (SPSS). Descriptive statistics including mean values and standard deviations were determined for all variables in the HA and Control groups. Data were initially tested for normally distribution using the Shapiro-Wilk test. The kruskal Wallis test and Friedman test were used for the comparison of mean pain scores. Additionally, Mann-Whitney U test and repeated measures test were used to assess statistical differences between groups for non-normally distributed variables (swelling and trismus). For all tests, a probability of less than 0.05 for the 95% confidence level was selected as the level of significance.

Surgical procedure:

Routine regional anesthesia procedure was applied including inferior alveolar nerve block together with buccal infiltration anesthesia by two cartridges of lidocaine hydrochloride 2% solution with 1:80.000 epinephrine (septodont-France). After incision, mucoperiosteal soft tissue flap was reflected laterally and bone osteotomy with straight handpiece bur coupled with copious saline irrigation was done, Sometimes according to type of tooth angulation sectioning and separation of tooth crown was done. After tooth extraction sharp edges were smoothed with bone file, then socket was irrigated and debrided mechanically. In the study group 1 ml of 0.8% hyaluronic acid gel (Gengigel ® Prof Syringes, Ricerfarma) was applied in the postextraction socket, on contrary nothing was applied in the control group. At last steps the flap was repositioned and sutured with silk 3/0. A compressing pack of gauze was applied to the operation site to aid in hemostasis. All patients were instructed to eat soft and cold diet for the first 24 hour after operation with no ice pack application and instructed not to gargle for the first postoperative day. All patients prescribed Amoclan 1 gm twice daily for 5 days and paracetamol 3 times daily for 2 postoperative days.

Postoperative evaluation:

Postoperative assessment of facial swelling was taken with a measuring tape before surgery as a base line and at 1st, 3rd, and 7th postoperative days. Linear measurements were made between anatomical angle of mandible (AAM) to: 1-Tragus (T), 2-Lateral canthus of eye (CE), 3-Lateral border of ala of nose (AN), 4-Corner of mouth (CM), and 5-Soft tissue pogonion (P). Five different measurements were recorded measurements were taken before surgery and on the 1st, 3rd, and 7th days following operation (Figure 1).

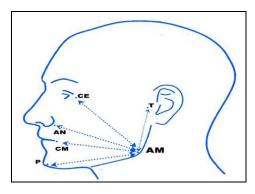

Figure (1): The measurement points AAM: anatomical angle of mandible, T: Tragus, CE: Lateral corner of the eye, AN: Lateral border of ala of nasi, CM: Corner of the mouth, P: Soft tissue pogonion.

Measuring postoperative pain was recorded using numerical rating scale (NRS) which has 10 units' number line marked by degrees. Score of 0 indicated "absence of pain" and score of 10 indicated "excessive pain". The intermediate scores have been indicated "moderate pain". The patients educated about the meaning of scores at beginning then they asked to express their intensity of pain by placing a mark on the scale. Pain measurement was done on 1st, 3rd, postoperative days. Pre and postoperative degree of mouth openings were used to determine the degree of trismus. Maximal interincisal mouth opening was measured using electronic digital caliper. Postoperative measurement was done on 1^{st} , 3^{rd} , and 7^{th} days.

RESULTS

A total of 44 patients (16 males: 28 females) were included in this study. The age range was 18-29 years; median age was 25 years, and mean ± SD age was 24.7±2.9. Patients distributed equally and without bias into two groups: Control and HA. Patients were recalled on the postoperative 1st, 3rd, and 7th days after surgical extraction of impacted lower third molar to evaluate the pain, facial swelling and trismus. Pain scores on NRS are shown in Table (1).

Table (1): Pain scores on NRS for postoperative 1st, 3rd, and 7th days for in Control and HA groups

	Po	stoperative pain sc	ore	
Group	1 st Day	3 rd Day	7 th Day	Friedman test
	Mean \pm SD	Mean \pm SD	Mean \pm SD	
Control	6.95±2.68	3.68±2.42	1.68±2.30	Chi-Square= 24.072
				p = 0.000*
HA	3.14 ± 1.83	1.73 ± 1.67	0.55 ± 1.26	Chi-Square= 37.507
				p = 0.000*
Kruskal-	H=20.852	H=7.552	H = 4.074	
Wallis test (H)	p = 0.000*	p = 0.006*	p = 0.044*	

^{*}Statistically significant at confidence level 95%

On the 1^{st} , 3^{rd} , and 7^{th} postoperative days, NRS scores were significantly decreased in both groups over postoperative days with p value (P = 0.000). However, the HA group showed statistically significantly less pain compared to control group on the first, third and seventh days with p values equal to

(0.000, 0.006 and 0.044) respectively. Assessment of facial swelling for each patient on each postoperative day was determined by finding the mean differences between postoperative and preoperative measurements. The results are presented in Table (2).

Table (2): Facial swelling o	n postoperative	1st, 3rd, and 7	th days in Contro	l and HA groups

~	Facial swelling	g (postoperative-p mm		
Group	1 st Day Mean ± SD	3 rd Day Mean ± SD	7 th Day Mean ± SD	Repeated Measures test
Control	5.85±1.38	3.58±1.25	0.73±0.61	F= 170.514
НА	4.52±1.86	2.33±1.06	0.50±0.71	p= 0.000* F= 117.983 p= 0.000*
Mann Whitney	U= 118.0	U= 108.0	U= 171.5	-
test (U)	p=0.004*	p = 0.002*	p = 0.089	

^{*}Statistically significant at confidence level 95%

The maximum swelling in control and HA groups were found in the 1st postoperative day with mean swelling equal to 5.85 and 4.52 respectively, however, the level of swelling was significantly decreasing over the days of review with (p= 0.00), and on the 7th postoperative day, the swelling was returned approximately to normal levels with values less than 1mm. On the other hand, the HA patients showed a significantly less facial swelling than control group on the 1st and 3rd postoperative days with p values equal to (0.004 and 0.002) respectively. Maximum mouth opening (interincisal distance) was recorded in every recall appointment. For each

patient, the interincisal opening on each postoperative day was found by calculating the difference between preoperative and postoperative measurements of the interincisal opening. Table (3) displays the outcomes in each group, it is clearly shown that the degree of mouth opening in both control and HA groups were significantly decreased over the postoperative days (1st, 3rd and 7th) with (P= 0.000). However, there were no significant differences in changes in interincisal opening values between control and HA groups with p values equal to (0.27, 0.139, and 0.577) for the first, third and seventh postoperative days respectively.

Table (3): Trismus on postoperative 1st, 3rd, and 7th days in Control and HA groups

	Trismus (Pro			
Group	1 st Day	3 rd Day	7 th Day	Repeated Measures test
	Mean \pm SD	Mean \pm SD	Mean \pm SD	
Control	12.55±7.05	9.00±6.46	3.20±5.22	F= 24.666
				p = 0.000*
HA	10.19 ± 5.95	6.5 ± 5.69	1.89 ± 2.23	F = 41.501
				p= 0.000*
Mann	U= 195	U= 179	U = 218.5	
Whitney test	p = 0.27	p = 0.139	p = 0.577	
(U)				

^{*}Statistically significant at confidence level 95%

DISCUSSION

inflammatory reactions after Acute surgical extraction of mandibular third molar that lead to common complications including pain, swelling, and trismus remain until today the most prevalent event in oral and maxillofacial surgery. It's clearly known that postoperative inflammation reaches maximum at 1-2 days after surgical procedure; it begins to subside on the 3rd or 4th day and completely resolved by the end of first week²⁵, therefore many efforts try to minimize these complications which affects fineness of patients for the first few days after extraction², ^{3, 26, 27}. It is vital to eliminate related factors affecting the preliminary phases of wound recovery 28.

Many studies in the literature reported that HA reduces symptoms of pain for the patients with osteoarthritis. Das et al.²⁹ Suggested that HA has a benefit for patients with osteoarthritis knee pain in reducing symptoms as much as oral nonsteroidal anti-inflammatory drugs or topical injection of steroid. Gotoh et al.³⁰ reported that high molecular weight HA has an analgesic effect by covering bradykinin receptors in synovial tissue. Lee et al³¹ claimed that HA gel applied topically on oral ulcers improved in subjective and objective ways the ulcers numerically, time of healing, and pain VAS score.

On the contrary, Yilmaz et al.³²showed that local administration of HA into the extraction

socket may provide a decrease in pain which is not significant. This result may be attributed into several limitations including individual variation in pain threshold and small sample size pilot study conducted among 25 patients. In supporting to this study, Koray et al. 33 confirmed that HA spray decreased facial swelling on the 2nd postoperative day after third molar removal without affecting scores of VAS for pain. However, the operator and patients were blinded to the distribution of the HA spray in their report, but the follow up reviewer was not. Besides that, the treatment procedure was different because percentage of HA was lower and investigators utilized the HA spray on the wound superficially.

There are studies reporting that postoperative swelling levels differ depending on the age and gender of the patients, and on the operating time and surgical difficulty of the impacted teeth^{34, 35}. In this study HA significantly reduced facial swelling.

Longinitti et al. 36 observed that the antiedematous effects of HA could be related to its osmotic buffering ability. Deleme and Hammed 37 reported that HA (kin care) gel was efficient as diclofenac sodium tablet 50 mg (voltaren) in reducing pain and swelling. However, HA gel can be used as an adjuvant therapy in medically compromised patients for reducing post-surgical discomforts. Nelson et al. 38 suggested that HA reduces not only pain

but also inflammation, he examined the effectiveness of oral HA administration through spectral serum and joint fluid examination with patients knee osteoarthritis, noticed and significant decreases in proinflammatory cytokines including tumor necrosis factor alpha, IL-1β, IL-1α, IL-6, interferon, macrophage colony stimulating factor, leptin and bradykinin. Gocmen et al. 39 stated that 0.8% HA showed anti-inflammatory effect following surgery.

In comparison, Gokhan et al.⁴⁰mentioned that gel of HA extended time of bleeding and increased early postoperative odema between periods of (2-3 days) after removal of vertical half impacted lower third molars. This is may be due to HA at high concentration inhibits platelet aggregation and adhesion.

In this study, trismus decreased postoperatively but it was not statistically significant between the HA group and the control group. Bayoumi et al. 41 demonstrated that occurring of trismus did not influenced by cross linked HA gel on the second and fourth days after operation. However, it resulted in a return to baseline on the seventh day after operation in the study group but not the control group.

CONCLUSIONS

HA can be a good choice for decreasing pain and swelling caused by acute inflammation after surgical extraction of mandibular third molar and can be recommended for the patients postoperative comfort.

REFERENCES

- 1. Gintaras J, Povilas D. Mandibular third molar impaction: Review of literature and a proposal of a classification. J Oral Maxillofac Res. 2013;4(2):e1.
- 2. Blondeau F, Daniel NG. Extraction of impacted mandibular third molars: postoperative complications and their risk factors. J Can Dent Assoc. 2007;73(4):325.
- 3. Xue P, Hou R, Shang L, Ma Y, Wu F, Zhang S. Effect of antibiotics on postoperative inflammatory complications after surgical extraction of the impacted mandibular third molar. Zhonghua Kou Qiang Yi Xue Za Zhi. 2014;49(10):603-6.
- 4. Van der Goes MC, Jacobs JW, Bijlsma JW. The value of glucocorticoid co-therapy in different rheumatic diseases-positive and adverse effects. Arthritis Res Ther. 2014;16(2):S2.
- 5. Piecuch JF. What strategies are helpful in the operative management of third molars? J Oral Maxillofac Surg. 2012;70(9):S25-S32.
- 6. Üstün Y, Erdoğan Ö, Esen E, Karsli ED. Comparison of the effects of 2 doses of methylprednisolone on pain, swelling, and trismus after third molar surgery. Oral Surg Oral Med Oral Pathol Oral Radiol Endod. 2003;96(5):535-9.

- 7. Kim K, Brar P, Jakubowski J, Kaltman S, Lopez E. The use of corticosteroids and nonsteroidal antiinflammatory medication for the management of pain and inflammation after third molar surgery: a review of the literature. Oral Surg Oral Med Oral Pathol Oral Radiol Endod. 2009;107(5):630-40.
- 8. Moseley R, Leaver M, Walker M, Waddington R, Parsons D, Chen W, et al. Comparison of the antioxidant properties of HYAFF®-11p75, AQUACEL® and hyaluronan towards reactive oxygen species in vitro. Biomaterials. 2002;23(10):2255-64.
- 9. Prince CW. Roles of hyaluronan in bone resorption. BMC Musculoskelet Disord. 2004;5(1):12.
- 10. Dahiya P, Kamal R. Hyaluronic acid: a boon in periodontal therapy. N Am J Med Sci. 2013;5(5):309-15.
- 11. Aslan M, Şimşek G, Dayi E. The effect of hyaluronic acid-supplemented bone graft in bone healing: experimental study in rabbits. Journal of Biomaterials Applications. 2006;20(3):209-20.
- 12. Dechert TA, Ducale AE, Ward SI, Yager DR. Hyaluronan in human acute and chronic dermal wounds. Wound Repair Regen. 2006;14(3):252-8.
- 13. Arosarena OA, Collins WL. Bone regeneration in the rat mandible with bone morphogenetic protein-2: a comparison of two

- carriers. Otolaryngol Head Neck Surg. 2005;132(4):592-7.
- 14. Grigolo B, Roseti L, Fiorini M, Fini M, Giavaresi G, Aldini NN, et al. Transplantation of chondrocytes seeded on a hyaluronan derivative (Hyaff®-11) into cartilage defects in rabbits. Biomaterials. 2001;22(17):2417-24.
- 15. Lisignoli G, Fini M, Giavaresi G, Aldini NN, Toneguzzi S, Facchini A. Osteogenesis of large segmental radius defects enhanced by basic fibroblast growth factor activated bone marrow stromal cells grown on non-woven hyaluronic acid-based polymer scaffold. Biomaterials. 2002;23(4):1043-51.
- 16. Toole BP, Wight TN, Tammi MI. Hyaluronan-cell interactions in cancer and vascular disease. J Biol Chem. 2002;277(7):4593-6.
- 17. Radice M, Brun P, Cortivo R, Scapinelli R, Battaliard C, Abatangelo G. Hyaluronan-based biopolymers as delivery vehicles for bone-marrow-derived mesenchymal progenitors. J Biomed Mater Res 2000;50(2):101-9.
- 18. Sahayata V, Bhavsar N, Brahmbhatt N. An evaluation of 0.2% hyaluronic acid gel (Gengigel®) in the treatment of gingivitis: a clinical & microbiological study. Oral Health Dent Manag. 2014;13(3):779-85.
- 19. Adams ME, Atkinson MH, Lussier AJ, Schulz JI, Siminovitch KA, Wade JP, et al. The role of viscosupplementation with hylan GF 20

- (Synvisc®) in the treatment of osteoarthritis of the knee: a Canadian multicenter trial comparing hylan GF 20 alone, hylan GF 20 with non-steroidal anti-inflammatory drugs (NSAIDs) and NSAIDs alone. Osteoarthritis Cartilage. 1995;3(4):213-25.
- 20. Matsuno H, Yudoh K, Kondo M, Goto M, Kimura T. Biochemical effect of intra-articular injections of high molecular weight hyaluronate in rheumatoid arthritis patients. Inflamm Res. 1999;48(3):154-9.
- 21. Liguori V, Guillemin C, Pesce GF, Mirimanoff RO, Bernier J. Double-blind, randomized clinical study comparing hyaluronic acid cream to placebo in patients treated with radiotherapy. Radiother Oncol. 1997;42(2):155-61.
- 22. Rabasseda X. The role of hyaluronic acid in the management of periodontal disease. Scholary research journal. 2000;36(1):1-20.
- 23. Pagnacco A, Vangelisti R, Erra C, Poma A. Double-blind clinical trial vs. placebo of a new sodium-hyaluronate-based gingival gel. Clinical Research Associate. 1997;15(4):1-7.
- 24. Neupert III EA, Lee JW, Philput CB, Gordon JR. Evaluation of dexamethasone for reduction of postsurgical sequelae of third molar removal. J Oral Maxillofac Surg. 1992;50(11):1177-82.
- 25. Peterson LJ. Postoperative patient management In: Peterson LJ, Ellis E, Hupp JR, Tucker MR, editors. contemporary oral and

- maxillofacial surgery. 4th ed: St. Louis: CV Mosby 2003. p. 214-20.
- 26. Yolcu Ü, Acar A. Comparison of a new flap design with the routinely used triangular flap design in third molar surgery. Int J Oral Maxillofac Surg. 2015;44(11):1390-7.
- 27. Refo'a Y, Ouatik N, Golchin F, Mahboobi N. Comparing primary and secondary wound healing discomfort after mandibular third molar surgery: a randomized, double-blind clinical trial. Gen Dent. 2011;59(4):310-3.
- 28. van Wijk A, Kieffer JM, Lindeboom JH. Effect of third molar surgery on oral health-related quality of life in the first postoperative week using Dutch version of Oral Health Impact Profile-14. J Oral Maxillofac Surg. 2009;67(5):1026-31.
- 29. Das A, Neher JO, Safranek S. Do hyaluronic acid injections relieve OA knee pain? Family medicine. 2009;58(5):281c-e.
- 30. Gotoh S, Onaya J, Abe M, Miyazaki K, Hamai A, Horie K, et al. Effects of the molecular weight of hyaluronic acid and its action mechanisms on experimental joint pain in rats. Ann Rheum Dis. 1993;52(11):817-22.
- 31. Lee J, Jung J, Bang D. The efficacy of topical 0.2% hyaluronic acid gel on recurrent oral ulcers: comparison between recurrent aphthous ulcers and the oral ulcers of Behçet's disease. J Eur Acad Dermatol Venereol 2008;22(5):590-5.

- 32. Yilmaz N, Demirtas N, Kazancioglu H, Bayer S, Acar A, Mihmanli A. The efficacy of hyaluronic acid in postextraction sockets of impacted third molars: A pilot study. Niger J Clin Pract 2017;20(12):1626-31.
- 33. Koray M, Ofluoglu D, Onal E, Ozgul M, Ersev H, Yaltirik M, et al. Efficacy of hyaluronic acid spray on swelling, pain, and trismus after surgical extraction of impacted mandibular third molars. Int J Oral Maxillofac Surg 2014;43(11):1399-403.
- 34. de Santana-Santos T, de Souza-Santos JA, Martins-Filho PR, da Silva LC, e Silva EDdO, Gomes AC. Prediction of postoperative facial swelling, pain and trismus following third molar surgery based on preoperative variables. Med Oral Patol Oral Cir Bucal. 2013;18(1):e65.
- 35. Lago-Méndez L, Diniz-Freitas M, Senra-Rivera C, Gude-Sampedro F, Rey JMG, García-García A. Relationships between surgical difficulty and postoperative pain in lower third molar extractions. J Oral Maxillofac Surg. 2007;65(5):979-83.
- 36. Longinotti C. The use of hyaluronic acid based dressings to treat burns: A review. Burns Trauma. 2014;2(4):162-8.

- 37. Deleme ZH, Hammed AN. The effects of bioadhesive hyaluronic acid gel versus diclofenac after surgical removal of impacted wisdom teeth. J Oral Res Special Issue2019. p. 28-31.
- 38. Nelson F, Zvirbulis R, Zonca B, Li K, Turner S, Pasierb M, et al. The effects of an oral preparation containing hyaluronic acid (Oralvisc®) on obese knee osteoarthritis patients determined by pain, function, bradykinin, leptin, inflammatory cytokines, and heavy water analyses. Rheumatol Int. 2015;35(1):43-52.
- 39. Gocmen G, Gonul O, Oktay NS, Yarat A, Goker K. The antioxidant and anti-inflammatory efficiency of hyaluronic acid after third molar extraction. J Craniomaxillofac Surg. 2015;43(7):1033-7.
- 40. Gocmen G, Aktop S, TÜZÜNER B, Goker B, Yarat A. Effects of hyaluronic acid on bleeding following third molar extraction. J Appl Oral Sci. 2017;25(2):211-6.
- 41. Bayoum A, Nadershah M, Albandar A, Alsulaimani B, Sankour I, Gadi L. The Effect of Cross-Linked Hyaluronic Acid in Surgical Extraction of Impacted Mandibular Third Molars. International Journal of Dentistry and Oral Health. 2018;4(2):1-5.