Effect of Pomegranate Seed Oil against Hepatotoxicity- Induced by Sodium Fluoride in Adult Female Rats (Part II).

Baraa Najim Al-Okaily and Ellaf Hussian Ali

Department of Physiology and Pharmacology, College of Veterinary Medicine ,University of Baghdad, Iraq.

E-mail: najimbaraa@gmail.com

.Received: 04/03/2019 Accepted: 02/07/2019 Publishing: 04/08/2019

Summary

This experiment was designed to evaluate the hepatoprotective effects of pomegranate seed oil against toxicity- induced by sodium fluoride and in normal rats. Twenty adult female Wistar rats were divided into four equal group and treated daily for 40 days as follows: Group C administered tap water and served as control, group T1: received sodium fluoride 120ppm in drinking tap water, group T2: received both sodium fluoride 120ppm in drinking water and administered orally pometone (pomegranate seed oil) 30mg/kg B.W. and group T3 : administered pomegranate seed oil as in group T2 orally. Fasting blood samples were collected at 0, 20 and 40 days to estimation of some biochemical parameters and oxidative stress biomarkers . In addition, sections from liver were taken at the end of the experiment for histopathological study. The results revealed that SF (group T1) caused a significant increase in serum aminotransferases (serum alanine aminotransferase and aspartate aminotransferase) activities, total cholesterol ,total bilirubin and peroxynitrite radical concentrations, while GSH concentration was a significantly decrease. PSO caused an alleviation to the hepatic dysfunction induced by sodium fluoride (group T2) manifested through significant elevation of GSH concentration, in addition, a significant reduction in serum transaminases activity, total cholesterol, peroxynitrite radical and total bilirubin concentrations. In contrast, administration of pomegranate seed oil (group T3) showed no alterations in most of these parameters. Furthermore group T1 manifested aggregation of histopathological examination of liver tissues of mononucleated cells, proliferation of hepatocyte, cytoplasmic fat droplet and granulomatous lesion consists of aggregation of macrophage and lymphocyte. All these alteration in liver histology were modified by treatment of rats with pomegranate seed oil (group T2) and no pathological lesion was reported in group T3. On conclusion, this study documented the beneficial effect of pomegranate seed oil against the deleterious effects of SF on liver functions of adult female rats.

Keywords: Pomegranate seed oil, Sodium fluoride, liver functions tests, GSH, peroxynitrite.

Introduction

Sodium fluoride was originally used in the 1930s as a wood preservative (1), in pesticides, various types of adhesives and glues (2). The adverse effects of sodium fluoride are possible at fluoride levels far above the recommended dosage (3). In contaminated areas, fluoridated water is the major source of fluoride, after absorption the fluoride cleared by the kidneys (4). The compounds of sodium fluoride in the various formulations have several caries-protective mechanisms (5) also fluoride reduces the decay of teeth enamel by remineralization of enamel and teeth (6).

Many evidence suggested that excessive fluoride intake may be contributing to a wide range of adverse health effects (7). As the fluoride cross the cell membranes causing structural and functional changes leading to fluorosis of bones associated with bone cancer (8) and dental and skeletal fluorosis (9). At the same time, (10) explained that cattle suffering from signs of dental discoloration and bony lesions when browse in area contaminated with fertilizer. Evidently, fluoride inhibits some enzymes involved in metabolic pathways and fatty acid oxidation (11), as well as, fluoride cause change of lipid peroxidation (LPO) (12), lipids profile (13) and inhibits certain total antioxidants capacity with increase generation of oxygen free radicals (14). Moreover, some studies reported a decreased protein content in liver and serum of mice and rats exposed to sodium fluoride (15 and 16).

2019

Pomegranate (Punica granatum L.) is used in folkloric medicine for treatment of different has gained an attention in diseases and complementary and alternative medicine due to pomegranate have a wide range of phytochemicals (17) including: flavonoids, proanthocyanidins and hydrolysable tannins, alkaloids sterols, triterpenoids, and (18).Besides it was reported that pomegranate seed oil is a major source of polyunsaturated fatty acids (PUFAs) with a low saturated fatty acid which is an important for therapeutic uses pomegranate (19). However, juice supplementation has been shown to alleviating the coronary heart disease (20), Alzheimer's disease (21), against diarrhea and intestinal parasites (22), anti-cancer (23) and used as anti-inflammatory, hepatoprotective activities .improved lipid profile and glucose metabolism (24,25 and 26), as well as а cardioprotective effects of PSO in methionine overload rabbits was reported (27). Therefore, this study was aimed to investigate the hepatoprotective effect of pomegranate seed oil in normal and sodium fluoride administered female rats

Materials and Methods

Twenty female adult Wistar rats, weighed (219.5 g. - 250.1 g.) were used in this investigation. Animals were housed in plastic cages in a conditioned room (22-25 °C) in the animal house of the College of Veterinary Medicine - University of Baghdad. They were left for two weeks for acclimation with the experimental conditions. Animals had free access to water and standard pellets diet along and were divided randomly into four equal groups (5/group), rats were treated daily as follows for 40 days: Group C: rats were administered distilled water, serving as control group, group T1: rats were received sodium fluoride 120 ppm in tap water, group T2: rats were subjected to sodium fluoride 120 ppm in tap water plus administered PSO (Pometone-Vita) 30mg/kg BW. Orally and rats in group T3 rats received pometone 30mg/kg BW. orally. Fasting blood samples was drawn by cardiac puncture from anesthetized rats (by using ketamine 90 mg/kg B.W and xylazin 40 mg/kg B.W.) at 0, 20 and 40 days of the experimental in gel tubes, then serum samples was isolated and frozen at -18 °C until determination of: serum alanine aminotransferase (ALT) and aspartate (AST) aminotransferase activities calorimetrically (28) using enzymatic kit (Bio system, Spain) , total cholesterol was measured using enzymatic assay kit (29), total bilirubin (TB) was measured using bilirubin kit (Bio System, Spain) (30), peroxynitrite radical was evaluated as described by (31) and reduced glutathion (GSH) was determined by (32) using standard GSH curve (Fig.1). At the end of experiment rats were anesthetized, sacrificed, then livers were preserved in 10% neutral formalin buffer solution. Several liver sections were prepared stained with Hematoxylin – Eosin stain (33). Collected data were subjected to Two-Way (ANOVA) followed by least significant differences test (LSD) using of SAS® software (SAS, 13). All values are expressed as mean ±SE and a significant were tested at P < 0.05(34).

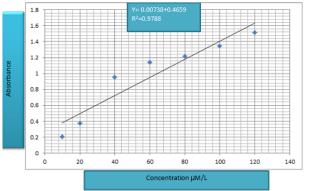

Figure, 1: Standard curve of different GSH concentrations.

Results and Discussion

marked increase (p<0.05) in serum А aminotransferases (ALT and AST) activity were showed after 20 and 40 days post sodium fluoride administration in T1 group as compared with control, T2 and T3 groups (Fig. 2,A and B). Comparing to group T1, exposure of female rats to sodium flourides in drinking water concurrently with oral intubation of PSO for 40 day caused a significant (p<0.05)decrease in serum ALT and AST activity along the experiment. The result also revealed that rats received PSO alone afforded a significant (p<0.05) increase in these enzymes activities during two experimental periods as compared to the control group. Treatment of normal rats to sodium fluoride for 20 and 40 successive days elicited a significant increase (p < 0.05)in serum total cholesterol concentration group T1 as compared to group T2 (SF plus PSO), groupT3 and control group. Meanwhile, at the end of the experiment rats treated with sodium fluoride and PSO (T2) exhibited a significant (p<0.05) decrease in total cholesterol concentration as compared to group T1 (Fig. 2C). Administration of PSO (group3) to female rats caused a significant (p<0.05) decrease in total cholesterol concentration at 20 and 40 days of the experiment as compared with other treated groups.

A significant (p<0.05) increase in the mean values of serum total bilirubin concentration at 20 and 40 day in T1 group as compared with control ,T2 and T3 groups. Meanwhile, oral intubation of rats with pomegranate seed oil concurrently with sodium fluoride along the experimental period caused a significant (p<0.05) decrease in this parameter in group T2 comparing to T1 and control groups (Fig.2D). With exception of T2, PSO caused a significant (p<0.05) differences in serum TB in T3 group after 40 day of the experiment as compared to control and T1 groups. As shown in (Fig. 2E), serum peroxynitrite radical concentration recorded a significant (p<0.05) elevation in group T1 versus baseline in control, T2 and T3 groups. While serum concentration peroxynitrite reduced significantly (p<0.05) in group treated with SF+ PSO (T2) at 20 and 40 day of the experimental periods compared to T1 group. While a low significant reduction (p<0.05) in this parameter was observed in group T3 at the end of the experiment. (Fig. 2F) clarified the a significant (p< 0.05)decrease GSH concentration in group treated with SF (T1) at days 20 and 40 of the experiment as compared with control and other treated groups. In the same figure, the results showed a nonsignificant differences between T2 and T3, which indicate the beneficial effect of PSO against sodium flouride.

Liver sections of rats received SF(group T1) showing aggregation of mononuclear cells (MNCs) around the bile duct associated with necrosis of surrounding hepatocyte (Fig.3) with polymorphonuclear cells (PMNCs) in congested blood vessels (Fig. 4) and mild cytoplasmic fat droplets in hepatocyte with vacuolation around dark nuclei granulomatous lesion was also seen (Fig. 5) as compared to control (Fig. 6). Whereas liver sections from rats treated with SF plus PSO (groupT2) showing moderate infiltration of MNCs in liver parenchyma with granulomatous lesion consists mainly of macrophage were reported (Fig. 7 and 8), as well as, aggregation of macrophages with slight Kupffer proliferation was reported. However, in this area treated of rats with PSO showed appearance of megakaryocytes accompanied with moderate proliferation of Kupffer cells (Fig. 9), besides, no pathological lesions were noted in other sections (Fig. 10).

Elevation aminotransferases in serum coupled with a decrease in GSH level and changes in hepatic functions was observed in group T1 as compared with other groups. The catalysis of aminotransferase reactions is considered to be a marker of hepatocellular dysfunction. The result of the current study is in agreement with other studies (35 and 36). Moreover, the fluoride toxicity was found to cause а significant increase in aminotransferase activity, as reported in cattle (37) and in goat (38), so these elevations could be due to a secondary event following SF induced LPO of hepatocyte membranes with the subsequent increase in the leakage of these from liver biomarkers the tissue (39). However. an increase of apoptosis is consequent to the exposure of fluoride, had been reported in various mammalian cells (40 and 41) as well as, the increase in the cytochrome C release from mitochondria and the activation of both the intrinsic and extrinsic pathway of cell death have been reported in SF exposure (42), which was accompanied with decrease a in the antioxidant status of liver leading to of its function impairment (43). The hepatoprotective activity of PSO was reflected via a decrease in the ALT and AST levels in group T2 as compared with SF treated rats and returned to normal range. This result in agreement with others (44 and 45). Thus, it could be concluded that PSO protects hepatocyte from the dangerous effects of SF and decrease leakage of theses enzymes may be due to a specific modulation of hepatocytes and/or enzymes by its phytochemical compounds (46).

A significant elevation in serum TC in SF treated group T1 might indicate hepatotoxicity with degenerative and hepatic cells necrosis, This was agreement with other researchers (14 and 47). It had been found that fluoride inhibit the activity of lipases enzymes such as triglyceride lipase, unspecific esterase and pyrophosphates leading to changes in lipid metabolic profile (48), moreover, fluoride intoxication in rats caused an increased in the activity of HMG-CoA reductase due to deficiency of insulin (49) leading to excessive production and accumulation of cholesterol resulting in the formation of foam cells (50). . Furthermore, administration of SF caused an increase in LPO (12) which might be an determinants of altered important lipid metabolism and associated with the hyperlipidemia. Hence, abnormal enzyme activities seem to be one of the major factors responsible for the rise in serum cholesterol and triglycerides (51). In agreement with (27 and 52), serum TC was decreased in PSO treated group indicating its hypolipidemic decreased total and LDLeffects through cholesterol versus baseline (53).

An increase in serum bilirubin concentration in SF treated rats might be due to the destruction of R.B.Cs and /or damage of liver tissues (54). Because cell membranes of the erythrocytes are sensitive to the presence of free radicals thus, used as an oxidative stress biomarker (55). Excessive evidence demonstrated that SF initiates and produce LPO (as mentioned above) of plasma membrane leading to hepatocytes injury accompanied with alteration in antioxidant enzymes (56) and an increase in MDA level of these tissues (57). Therefore, liver injury and hemolysis of RBCs (58) in group Tl may lead to hyperbilirubinemia.

Overall, this study findings showed that PSO supplementation caused a significant decrease in serum bilirubin in in T2 and T3 treated groups versus control. Many studies reported that pomegranate is an important source of anthocyanin, ellagic acid, gallic acid, vitamin C and flavonoids (59) exhibited a protective effects against oxidative damage and considered to be as hepatoprotective (61 and 61), improve the intestinal barrier functions in obstructive jaundice (62) and protects liver from fibrosis due to biliary obstruction (63) through augmented the antioxidant defense mechanism and increases the erythrocyte activity (64). Herein, the ameliorative effect of PSO against SF toxicity may be maintained the structural integrity of liver cells membrane, documented bv absence the of histopathological changes in treated groups (65).

The results also showed changes in biomarkers of oxidative stress as evidenced by a decrease of reduced glutathione and an peroxynitrite increase in concentrations. Fluoride is known to reduce intracellular GSH levels and inhibit various enzymes that require GSH as a cofactor (66). Besides, (14) reported that, a reduction in GSH content and in the activity of antioxidant enzymes in the liver of rats exposed to SF indicating an impaired function of the hepatic antioxidant defense system (67) associated to an increase of LPO (56). This deterioration overlaps with the elimination of H₂O₂ and LPO products, cause their accumulation in the cells leading to the damage of cell membranes and may affect the activity of these enzymes which constituting the cell anti-oxidative system (68). Besides, glucose-6 fluoride inhibits phosphates dehydrogenase (G6PD) by an oxidative damage, and then subsequent decrease of pentose phosphate pathway flow could make the cell unable to maintain the normal GSH/GSSG ratio, which is lowered by fluoride (69).

Peroxynitrite is an oxidant agent, and its formation in vivo had been ascribed to the reaction between radicals of superoxide and nitric oxide causing destruction of cellular constituents, dysfunction of cellular processes, then induction of cell death through both necrosis and apoptosis with depletion of antioxidant enzymes (70 and 71). so, such results could be responsible for histopathological changes of liver. As shown in the current study, the antioxidant protective activity of PSO was documented in groups T2 and T3 appeared improvement an of to oxidant/antioxidant status (27 and 44) via reducing the LPO (72) which having an effect on the scavenging capacity of superoxide anion and hydrogen peroxide (73 and 74). Thus, it could be concluded that the the beneficial effect of PSO against the deleterious effects of SF on liver functions of adult female rats.

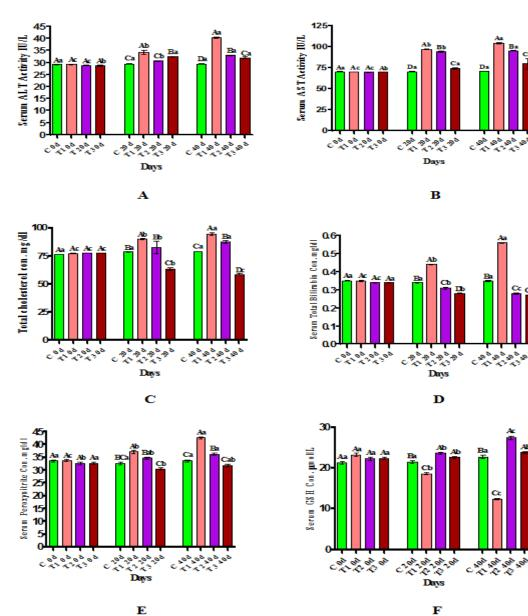

Figure (2): Effect of pomegranate seed oil (PSO) on serum biochemical tests in female rats treated with sodium fluoride.

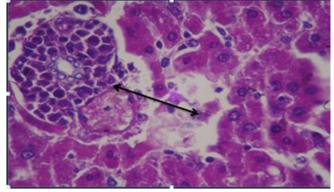

Figure,3: Photomicrographs showing histology of liver tissue from group T1 showed MNCs

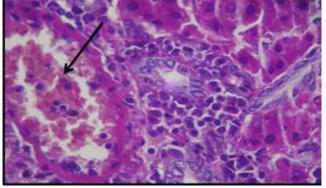

Figure,4: Photomicrographs showing histology of liver tissue from group T1 showed presence

aggregation around bile duct with necrosis of surrounding hepatocytes(H/E X 40).

Figure-5: Photomicrographs showing histology of liver tissue from group T1 showed presence of PMNCs in the dilated and congested blood vessels mainly in portal area (H/E X 40).

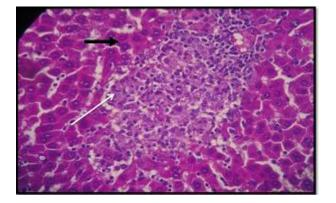

Figure,7: Photomicrographs showing histology of liver tissue from group T2 showed MNCs infiltration in liver parenchyma consist mainly of macrophage (H -E X 10).

of PMNCs in the dilated and congested blood vessels mainly in portal area (H /E X 40).

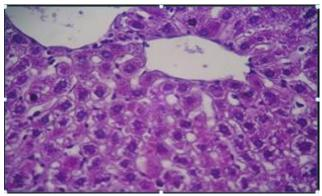

Figure,6: Photomicrographs showing histology of liver tissue from control rat. Note normal characteristics feature of the liver (H -E X 40).

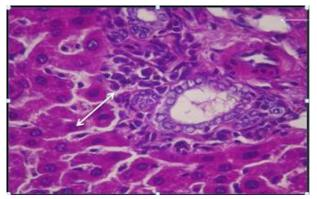

Figure,8: Photomicrographs showing histology of liver tissue from group T2 showed focal MNCs periductal aggregation consistmainly of macrophage with slight kupffer cells proliferation (H - E X 40).

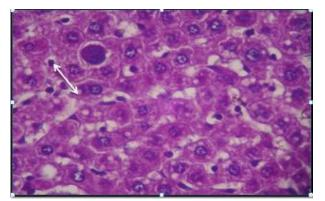

Figure,9: Photomicrographs showing histology of liver tissue from group T3 showed proliferation of kupffer cell accompanied with appearance of megakaryocyte in hepatic parenchyma (H/E X40).

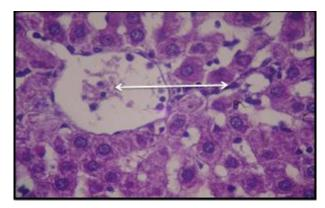

Figure,10: Photomicrographs showing histology of liver tissue from group T3 showed few inflammatory cells in blood vessels with proliferation of kupffer cells(H-E X 40).

References

- 1. Environmental Protection Agency (EPA). (2007). Reregistration eligibility decision sodium fluoride. Washington, D.C. 20460.
- 2. Mueller, W.H. (2001). Fluoride compounds, inorganic, sodium. Encyclopedia of chemical Technology. John Wiley and Sons, inc.
- **3.** Community Water Fluoridation: "Frequently Asked Questions" .(2013).Centers for Disease Control and Prevention, 6.
- 4. Villa, A.; Cabezas, L.; Anabalon, M. and Garza, E. (2004).The fractional urinary fluoride excretion of adolescents and adul ts under customary fluoride intake conditions, in a community with 0.6-mg F/L in its drinking water.Com. Dent. Health, 21: 11–18.
- **5.** Featherstone, J.D.B. (2000). The science and practice of caries prevention. J Am Dent Assoc., 131:887–899.
- Ten Cate, F.M. (2013). Contemporary perspective on the use of fluoride products in caries prevention. British Dental Journal 214, 161 – 167.
- Waugh, D.T; Potter, W.; Limeback, H. and Godfrey, M. (2016).Risk Assessment of fluoride intake from tea in the republic of Ireland and its implications for public health and water fluoridation. Int. J. Environ. Res. Public Health. 13,259; doi: 10.3390/ijerph 1303259.
- 8. Susheela, A.K.; Bhatnagar, M.; Vig, K. and Mondal, N.K. (2005). Excess fluoride ingestion and thyroid hormone derangements in children living in Delhi, India. Fluoride, 38: 98-108.
- 9. Roy, S. and Dass , G. (2013). Fluoride Contamination in Drinking Water – A Review Resources and Environ ment., 3(3): 53-58.
- Ulemale, A.H.; Kulkarni, G.B.; Yadav, S.R.; Samant, S.J.; Komatwar and Khanvilkar, A.V. (2010). Fluorosis in Cattle. Veterinary World. 3(11):526-527.
- Hordyjewska, A. and Pasternak, K., (2004). Influence of fluoride on organism of human. J. Elementol. 9 (4):883–987.
- 12. Yadavi, S.S.; Kumar, R.; Khare, P. and Tripathi, M.(2015). Oxidative Stress Biomarkers in the Freshwater Fish, Heteropneustes fossilis (Bloch) Exposed to

Sodium Fluoride: Antioxidant Defense and Role of Ascorbic Acid Toxicol Int., 22(1): 71–76. doi:10.4103/0971-6580.172261

- **13.** Shanmugam, K.R. and Srinivas, Reddy A.(2015). Protective effect of vitamin C in sodium fluoride (NAF) induced toxicity in fishes: a study with reference to lipid metabolic profiles and liver markers. Indian Journal of Fundamental and Applied Life Sciences. 5 (4):1-5.
- Abdel-Wahab, W.M.(2013). Protective effect of thymoquinone on sodium fluoride-induced hepatotoxicity and oxidative stress in rats. The Journal of Basic & Applied Zoology, 66: 263–270.
- **15.** Jha, A.; SHAH, K. and VERMA, R. (2012).Effects of sodium fluoride on DNA, RNA and protein contents in liver of mice and its amelioration by Camellia Sinensis. Acta Poloniae Pharmaceutica-Drug Research, 69(3): 551-555.
- **16.** Ali, E.H. and Al-Okaily,B.N. (2016). The protective role of pomegranate seed oil (Pometone) on serum protein in sodium fluoride treated female rats.(Part I). IJVM. 39 (2):61-68.
- 17. Jing, P.; Ye, T.; Shi, H.; Sheng, Y.; Slavin, M.; Gao, B.; Liu, L. and Yu, 1.(2012).Antioxidant properties and phytochemical composition of China-grown pomegranate seeds. Food Chemistry.132, (3):1457–1464.
- **18.** Dipak,G.; Axay, P.; Chakraborty Manodeep, CM. and Kamath J.V.(2012).Phytochemical and pharmacological profile of Punica granatum : an overview. IRJP,3 (2):65.
- **19.** Fadavi, A.;Barzegar, M.; Azizi, M.H. and Bayat, M. (2005). Note.Physico -chemical composition of ten pomegranate cultivars (Punica granatum L.) grown in Iran Food Science and Technology International, 11: 113–119.
- 20. Sumner, M.D.; Elliott-Eller, M.; Weidner, G.; Daubenmier, J.J.; Chew, M.H.; Marlin, R.; Raisin, C.J. and Ornish, D., (2005). Effects of pomegranate juice consumption on myocardial perfusion in patients with coronary heart disease. The American Journal of Cardiology, 96:810-814.
- **21.** Singh, M.; Arseneault, M.; Sanderson, T.; Murthy, V. and Ramassamy, C. (2008).

Challenges for research on polyphenols from foods in alzheimer's disease: bioavailability, metabolism, and cellular and molecular mechanisms. Journal of Agricultural and Food Chemistry, 56, 4855-4873.

- 22. Bhowmik, D.; Gopinath, H.; Kumar, P.; Duraivel, S.; Aravind, G. and Kumar, K.P.S. (2013). Medicinal uses of Punica granatum and its health benefits. J Pharmacognosy and Phytochemistry. 1 (5): 28-35.
- 23. Boroushaki, M.T.; Mollazadeh, H. and Amir Reza Afshari, A.R. (2016). Pomegranate seed oil: A comprehensive review on its therapeutic effects. IJPSR, 7(2): 1000-13.
- 24. Miguel, M.G.; Neves, M.A. and Antunes, M.D. (2010). Pomegranate (Punica granatum): A medicinal plant with myriad biological properties A short review. J of Medicinal Plants Research, 4: 2836-2847.
- **25.** Gram DY, Atasever A, Eren M.(2018). Effect of pomegranate (Punica granatum) seed oil on carbon tetrachloride-induced acute and chronic hepatotoxicity in rats. Phcog Res., 16 (10) :124-9.
- **26.** Medjakovic, S. and Jungbauer, A. (2013). Pomegranate: a fruit that ameliorates metabolic syndrome. Food Funct, 4: 19-39.
- 27. Abdullah,L.N. and AL-Okaily,B.N. (2014).Cardioprotective role of Pometone(pomegranate seed oil) on electrocardiography in methionine over load rabbits.(Part-I).Internat. Interdisciplinary J.6: 21-36.
- 28. Reitman, S. and Frankel, S.(1957).A colorimetric method for the determination of serum glutamic oxalacetic and glutamic pyruvic transaminases. AM J Pathol .,28(1):56-63.
- **29.** Ellefson, R. and Garaway, W. (1976). Lipids and lipoproteins. In: Fundamentals of Clinical Chemistry. Tietz, N.W(Ed) Chap. 10: 512-514.
- **30.** Pearlman, F.C. and Lee, R.T.Y. (1974). Detection and measurement of total bilirubin in serum, with use of surfactants as solubilizing agents. Clin Chem., 20: 447-453.
- **31.** Vanuffelen, B. E.; Van Der Zee, J.; De Koster, B .M.; Vansteveninck, J. and Elferink, J.G. (1998). Intracellular but not extracellular conversion of nitroxyl anion into nitric oxide leads to stimulation of

human neutrophil migration. Biochem J., 330(2):719-722.

- **32.** Burtis, C. and Ashwood, E. (1999). Text Book of Clinical Chemistry. 3rd ed. London. Vol.2 Chapter. (33): 1145-1150.
- **33.** Lee, G. and Luna, L.G. (1968).Manual of histological staining methods of Armed Forces institutes of pathology. 3rded. Mc Grow-Hill Book Company. New York. Pp: 12-31.
- **34.** Snedecor, G.W and Cochran, W.G. (1973).Statistical Methods. 6th the Iowa state University press., : 238-248.
- **35.** Nabavi, S.M.; Nabavi, S.F.; Eslami, S. and Moghaddam, A.H. (2012).In vivo protective effects of quercetin against sodium fluorideinduced oxidative stress in the hepatic tissue. Food Chem. 132: 931–935.
- **36.** Kushwah, D.S. (2014). Comparison of Ameliorative effects of essential oil and ethanolic extract of Nigella sativa seed in acetaminophen induced liver damage. Int J Pharm Bio Sci., 5(3):466 471.
- **37.** Maiti, S.K. and Das, P.K. (2004).Biochemical changes in endemic dental fluorosis in cattle. Indian J Anim Sci., 74: 169.
- **38.** Singh, R. P.; Chidambara, M.K.N. and Jayaprakasha, G. K. (2002). Studies on the antioxidantactivity of pomegranate (Punica granatum) peel and seed extracts using in vitro models. JAgric Food Chem., 50: 81–86.
- **39.** Al-Harbi, M. S.; Hamza, R. Z. and Daway, A.A. (2014). Ameliorative effect and curcumin on sodium fluoride induced hepatotoxicity and oxidative stress in male mice. J Chemical and Pharmaceutical Res., 6 (4): 984-998.
- **40.** Gutowska, I.; Baranowska-Bosiacka, I.; Baśkiewicz, M.; Milo, B.; Siennicka, A.; Marchlewicz, M. and et al. (2010). Fluoride as a pro-inflammatory factor and inhibitor of ATP bioavailability in differentiated human THP1 monocytic cells. Toxicol. Lett. 196: 74-79.
- **41.** Jacinto-Alemán, L.F.; Hernández-Guerrero, J.C.; TrejoSolís, C.; Jiménez-Farfán, M.D. and FernándezPresas, A.M.(2010). In vitro effect of sodium fluoride on antioxidative enzymes and apoptosis during murine odontogenesis. J. Oral Pathol Med., 39: 709-714.

- **42.** Barbier, O.; Mendoza, L.A. and DelRazo, L.M. (2010). Molecular mechanisms of fluoride toxicity. Chem- Biol Interact., 188, 319-333.
- **43.** Azab, A.E.; Albasha, M.O.; Jbireal, J.M. and Adwas, A.A. (2018) Sodium Fluoride Induces Hepato-Renal Oxidative Stress and Pathophysiological Changes in Experimental Animals. Open Journal of Apoptosis, 7, 1-23. https://doi.org/10.4236/ojapo.2018.71001.
- 44. Osman, M.; Ahmed, M.; Mahfouz, S. and Elaby, S. (2011). Biochemical Studies on the hepatoprotective effects of pomegranate and guava ethanol extracts. New York Science Journal, 4 (3).
- **45.** Middha, S.K.; Usha, T. and Pande, V. (2013). A review on antihyperglycemic and antihepatoprotective activity of eco-friendly Punica granatum peel waste. Evidence-Based Complementary and Alternative Medicine, Vol. 2013:10.
- **46.** Al-Attar, A.M. (2015). Effect of grape seed oil on diazinon-induced physiological and histopathological alterations in rats. Saudi Journal of Biological Sciences, 22 (3): 284–292.
- **47.** Khudair, K.K. and Aldabaj, A.M.A. (2014). Effect of high concentration of sodium fluoride on serum lipid profile of male rabbits: Hypolipidemic effect of grape seed oil. Online Int Interdisciplinary Res J., IV: 17-24.
- **48.** Czerny, B.; Put, A.; Mysliwiec, Z. and Juzyszyn, Z. (2000).The influence of quercetin on some parameters of lipid metabolism in rats chronically exposed to ammonium fluoride. Fluoride, 33: 127–132.
- **49.** Rupal A. Vasant, Narasimhacharya AVRL (2012) Ameliorative effect of tamarind leaf on fluoride-induced metabolic alterations. Environ Health Prev Med. 17:484–493.
- **50.** Easterbauer H, Gebick J, Phal H, Jurgens G (1992) the role of lipidperoxidatio- nand antioxidants in the oxidative modifications of LDL. Free Radic. Biol. Med 13: 341–390.
- **51.** Machoy-Mokrzynska, A.;Put, A.; Ceglecka, M. and Mys'liwiec, Z.(1994).Influence of essential phospholipids on selected biochemicalparameters of lipid metabolism in rats chronically exposed toammonium fluoride vapours. Fluoride 27 (4):201–204.

- 52. Mirmiran, P.; Mohammad, R.F.; Golaleh, A.; Abbas, S and Fereidoun, A (2010).Effect of pomegranate seed on hyperlipidaemic subjects: A double-blind placebo-controlled clinical trial. Br J Nutr 104(3):402–406.
- **53.** Esmaillzadeh, A.; Tahbaz, F.; Gaieni, I.; Alavi-Majd, H. and Azadbakht, L. (2006). Cholesterol-lowering effect of concentrated pomegranate juice consumption in type II diabetic patients with hyperlipidemia, Int J Vitam Nutr Res., 76: 147-151.
- 54. Rao, MV.; Vyas, DD.; Meda, RB. and Chawla, SL.(2011). In vitro protection by melatonin against F-induced hemolysis of RBCs. Fluoride 44(2):77–82.
- **55.** Gutierrez-Salinas, J.; Zentella, D. M. and Pina .E. (1993). Acute ethanol intake produce lipid peroxidation in rat red blood cells nembranes . Biochem Mol Biol Inter., 29:263-270.
- 56. Yamaguti, M.P.; Simões, A.; Ganzerla, E.; Souza, N.D.; Nogueira, N.F.and Nicolau, J. (2013). Effects of single exposure of sodium fluoride on lipid peroxidation and antioxidant enzymes in salivary glands of rats. Oxidative Medicine and Cellular Longevity, Vol 2013:7.
- **57.** Sharma, A. and Chinoy, N.J. (1998). Role of free radical in fluoride-induced toxicity in liver and kidney of mice and its reversal. Fluoride. 31: S26.
- **58.** Grabowska M, Gumińska M.(1985). Effect of sodium fluoride on magnesium-activated ATPase from human erythrocyte membranes. Folia Med Cracov., 26:29-33.
- **59.** Bekir, J.; Mars, M.; Vicendo, P.; Fterrich, A. and Bouajila, J. (2013). Chemical composition and antioxidant, antiinflammatory, and antiproliferation activities of pomegranate (Punica granatum) flowers. J Med Food., 16(6):544-50.
- **60.** Kaur, G.; Jabbar, Z.; Athar, M and Alam, M.S. (2006). Punica granatum (pomegranate) flower extract possesses potent antioxidant activity and abrogates Fe-NTA induced hepatotoxicity in mice. Food Chem. Toxicol.; 44: 984-993.
- **61.** Yehia, H.M.; Al-Olayan, E.M. and Elkhadragy, M.F. (2013). Hepatoprotective role of pomegranate (punica granatum) juice on carbon tetrachloride-induced oxidative in rats. Life Sci J. 10(4): 1534-1544.

- 62. Gumus, M.; Tekin, R.; Firal, u.; Onder, A.; Kapan, A.; Boyuk, M.; Aldmir,M. and Kiling, C. (2013). The effect of pomegranate on bacterial translocation in rats with obstructive jaundice. Eur Rev Med Pharmacol Sci., 17(11): 1488-1494.
- **63.** Toklu, H.Z.; Dumlu, M.U.; Sehirli, O.; Ercan, F.; Gedik , N.; Gokmen, V and Sener, G.(2007). Pomegranate peel extract prevents liver fibrosis in biliary obstructed rats .J Pharmacy and Pharmacology, 59(9): 1287-1295.
- **64.** Kumar, D.; Singh, S.; Singh, A.K. and Rizvi, S.I. (2013). Pomegranate (Punica granatum) peel extract provides protection against mercuric chloride-induced oxidative stress in wistar strain rats. Pharm Biol., 51 (4): 441-446.
- **65.** Ashoush, I.S.; El-Batawy, O.I. and El-Shourbagy, GA. (2013) Antioxidant activity and hepatoprotective effect of pomegranate peel and whey powders in rats. Annal Agri Sci., 58(1):27-32.
- 66. Vassant, R.A.; Khajuria, M.C. and Narasimhacharya, A.V. (2011). Antioxidant and ACE enhancing potentialof Pankajakasthuri in fluoride toxicity: an invitro study on mammalian lungs. Toxicol IndHealth., 27 (9):793-801.
- **67.** Hassan, H. A. and Yousef, M. I. (2009). Mitigating effects of antioxidant properties of black berry juice on sodium fluoride induced hepatotoxicity and oxidative stress in rats. Food and Chemical Toxicology, 47 (9): 2332-2337.
- 68. Lu., j.; Lin, PH.; Yao, Q. and Chen, c.(2010).Chemical and molecular mechanisms of antioxidants: experimental approaches and model systems. J Cell Mol Med. ,14(4): 840–860. doi: 10.1111/j.1582-4934.2009.00897.x.
- **69.** Bergandi, L.; Aina, V.; Garetto, S.; Malavasi, G.; Aldieri, E.; Laurenti, E.; Matera, L.; Morterra, C. and Ghigo, D. (2010).Fluoride-containing bioactive glasses inhibit pentose phosphate oxidative pathway and glucose 6-

phosphate dehydrogenase activity in human osteoblasts. Chem. Biol. Int., 183: 405–415.

- **70.** Szabo, C.; Ischiropoulus, H. and Radi, R.(2007). Peroxynitrite: biochemistry, pathophysiology and development of therapeutics. Nat Rev.,6:662–679.
- **71.** Pacher, P.; Beckman, J.S and Liaudet, L. (2007): Nitric oxide and peroxynitrite in health and disease. Physiol. Rev.; 87(1): 315-424.
- 72. Moneim, E.A. (2012). Antioxidant activities of Punica granatum (pomegranate) peel extract on brain of rats. Journal of Medicinal Plants Research,6(2): 195-199.
- 73. Matthaiou, M.C.; Goutzourelas, N.; Stagos, D.; Sarafoglou, E.; Jamurtas, A.; Koulocheri, S.D.; Haroutounian, S.A.; Tsatsakis, M.A. and Kouretas, D. (2014). Pomegranate juice consumption increases GSH levels and reduces lipid and protein oxidation in human blood. Food and Chemical Toxicology, 73 (2014): 1–6.
- 74. Ammar, A.; Turki, M.; Hammouda, O.; Chtourou , H.; Trabelsi, K.; Bouaziz, M.;Abdelkarim, O.; Hoekelmann, A.; Ayadi , F.; Souissi, N.; Bailey, S.J.; Tarak Driss , T. and Yaich, S. (2017). Effects of Pomegranate Juice Supplementation on Oxidative Stress Biomarkers Following Weightlifting Exercise. Nutrients 2017, 9, 819; doi:10.3390/nu9080819.

تأثير زيت بذور الرمان (PSO) ضد السمية الكبدية - الناجم عن فلوريد الصوديوم في الجرذان البالغة من الثير زيت بذور الرمان (PSO)

براء نجم العقيلي وإيلاف حسين علي فرع الفسلجه ،الكيمياء الحياتيه والدويه ، كلية الطب البيطري ، جامعة بغداد ، العراق. البريد الإلكتروني : najimbaraa@gmail.com

الخلاصة

(PSO) في حماية الكبد ضد السمية الناجمة عن فلوريد تم تصميم هذه التجربه لتقييم الدور الوقائي لزيت بذور الرمان الصوديوم (SF) في الجرذان. قسمت عشرون من اناث الجرذان البالغات إلى أربع مجموعات متساوية وعوملت يوميا لمدة 40 يوما على النحو التالي: مجموعه السيطرة C اعطيت ماء الحنفيه ، المجموعه الثانيه T1 تلقت فلوريد الصوديوم 120 جزء في المليون في مياه الشرب ، المجموعة الثالثه T2 اعطيت كلا من فلوريد الصوديوم 120 جزء في المليون في ماء الشرب وزيت بذور الرمان عن طريق الفم 30 ملغم / كغم من وزن الجسم في حين جرعت المجموعة الرابعه T3 زيت بذور الرمان شفويا بنفس الجرعه كما في T2 . بعد تصويم الحيوانات ، جمعت عينات الدم للايام 0 و 20 و 40 يوما لتقدير بعض المعابير الكيموحيويه وبعض المؤشرات الحيوية للاجهاد التأكسدي. بالإضافة إلى ذلك ، أخذت أجزاء من الكبد في نهاية التجربة للدراسة النسيجية. أوضحت النتائج أن SF (المجموعة (T1 تسبب في زيادة معنوية في نشاط ALT، AST ،الكولسترول الكلي ،البيليروبين الكلي وتركيز جذر البيروكسي نايتريت ، في حين كان هناك انخفاض ملحوظ في تركيز GSH. تسبب PSO في التخفيف من الخلل الكبدي الناجم عن فلوريد الصوديوم في المجموعة T2 حيث تجلى ذلك من خلال الارتفاع المعنوي في تركيز GSH ، بالإضافة إلى ذلك ،لوحظ انخفاض معنوي في نشاط انزيمات الترانساميناسات فى المصل ، الكوليسترولُ الكلى ، تركيزات البيليروبين الراديكالية والبيليروبين الكلي. في المقابل ، أدى تناول زيت بذور الرمان لوحده في المجموعة الرابعه الى عدم حدوث تغييرات في مستوى المعايير المدروسه وكانت قريبه إلى مستويات السيطرة أو أدنى. علاوة على ذلك ، فإن فحص الأنسجة الكبدية للمجموعة T1 أظهرت وجود الخلايا أحادية النواة (MNCs) ، تكاثر الخلايا الكبدية ، قطيرات الدهون السيتوبلازمية ، والأفات الحبيبية المتكونه من تكتل البلعم والخلايا اللمفاوية. تم تعديل كل هذه التغييرات النسيجيه في الكبد عن طريق معاملة الفئران بزيت بذور الرمان) مجموعة (T2 وتم الإبلاغ عن أي أفة الباثولوجية واضحة في المجموعة T3 تلقى PSO. في الختام ، وثقت هذه الدراسة تأثير مفيد PSO ضد الآثار الضارة لفلوريد الصوديوم على وظائف الكبد في اناث الجرذان .

الكلمات المفتاحية: زيت بذور الرمان ، فلوريد الصوديوم ، اختبارات وظائف الكبد ، GSH ، بيروكسينيتريت.