Role Of Pomegranate Seed Oil (PSO) Against Hepatotoxicity Induced By Sodium Fluoride In Adult Female Rats (Part II)

* Baraa Najim Al-Okaily Ellaf Hussian Ali

*Department of Physiology and Pharmacology, College of Veterinary Medicine ,University of Baghdad, Iraq.

Corresponding author: Baraa Najim Al-Okaily E.mail:najimbaraa@gmail.com

Abstract

This work was designed to evaluate the hepatoprotective effects of pomegranate seed oil (PSO) against toxicity induced by sodium fluoride (SF) in adult female rats. Twenty female rats were divided into four equal group and treated daily for 40 days as follows: Group C administered tap water and served as control, group T1: received sodium fluoride (120mg/liter) in drinking tap water, group T2: received both sodium fluoride (120mg/liter) in drinking water and administered orally pometone (PSO) 30mg/kg B.W. and group T3: administered PSO 30mg/kg B.W. orally. Fasting blood samples were collected at 0, 20 and 40 days to estimation of some biochemical parameters and oxidative stress biomarkers. In addition, sections from liver were taken at the end of the experiment for histopathological study. The results revealed that SF treated group caused a significant increase in serum aminotransferases (ALT and AST) activity, total cholesterol total bilirubin and peroxynitrite radical concentrations, while GSH concentration was a significantly decrease. PSO caused an alleviation to the hepatic dysfunction induced by sodium fluoride manifested through significant elevation of GSH concentration, in addition, a significant reduction in serum transaminases activity, total cholesterol, peroxynitrite radical and total bilirubin concentrations. In contrast, administration of PSO (group T3) restored almost most of these parameters to near or below to normal levels. Furthermore histopathological examination of liver tissues of group T1 manifested aggregation of mononucleated cells (MNCs), proliferation of hepatocyte, cytoplasmic fat droplet and granulomatous lesion consists of aggregation of macrophage and lymphocyte. All these alteration in liver histology were modified by treatment of rats with PSO. No clear pathological lesion was reported in group T3 received PSO. On conclusion, this study documented the beneficial effect of PSO against the deleterious effects of SF on liver functions of adult female rats.

Key Words: Pomegranate seed oil, Sodium fluoride, liver functions tests, GSH, peroxynitrite, rats.

دور زيت بذور الرمان ضد التسمم الكبدي الناجم عن فلوريد الصوديوم في في اناث الجرذان المعامله براء نجم العقيلي*

*فرع الفسلجة والأدويه/كلية الطب البيطري -جامعة بغداد

المستخلص

لقد تم تصمم هذا العمل لتقييم التأثير الواقي للكبد لزبت بذور الرمان (PSO) ضد التسمم الناجم عن فلوريد الصوديوم (SF) في إناث الفئران البالغه. تم تقسيم عشرين من إناث الفئران البالغه الى أربع مجاميع متساوية وعوملت يوميا لمدة 40 يوما على النحو التالي: المجموعة C اعطيت ماء الصنبور، وعدت كمجموعه سيطرة، مجموعة T1: أعطيت فلوريد الصوديوم (120ملغم / لتر) مع مياه شرب الحنفية، مجموعة T2: اعطيت كل من فلوريد الصوديوم (120ملغم / لتر) مع مياه شرب الحنفية و زبت بذور الرمان بتركيز 30 ملغم /كغم من وزن الجسم اما المجموعة T3: زيت بذور الرمان بتركيز 30 ملغم /كغم من وزن الجسم. تم جمع عينات الدم بعد تجويع الحيوانات للايام 0، 20 و 40 يوما من التجربه لتقدير بعض القياسات البيوكيميائية والمؤشرات الحيوبة الاكسدة. اضافة إلى ذلك، في نهاية التجربة تم اخذ عينات من الكبد للدراسة النسيجة المرضية. اظهرت النتائج أن فلوريد الصوديوم في المجموعة T1 تسبب في زيادة كبيرة في نشاط الأنزيمات الناقله اللأمين (ALT و AST) ،وتركيز الكولسترول الكلي، البيليروبين الكلي والبيروكسي نايتريت في مصل الدم ، بينما كان تركيز الكلوتاثايون منخفظا. على النقيض من ذلك تسبب زيت بذور الرمان في التخفيف من وطأة القصور الوظيفي الكبدي الناجم عن فلوريد الصوديوم في مجموعة T2 حيث تجلى ذلك من خلال ارتفاع كبير في تركيز الكلوتاثايون ، بالإضافة إلى انخفاض كبير في نشاط الأنزيمات الناقله اللأمين ،وتركيز الكولسترول الكلي، والبيروكسي نايتريت والبيليروبين الكلي في المصل . في المقابل، إدى زيت بذور الرمان (مجموعة T3) استعادة ما يقارب اغلب هذه المعايير إلى مستويات قريبه او أدنى من المستويات الطبيعيه. فضلا عن ذلك اظهر الفحص النسجي للكبد في المجموعه T1 تجميع الخلايا المتعددة النواة ، تكاثر خلايا الكبد، قطرات دهنيه في الهيولي مع تجميع الخلايا اللمفاوية والبلعميه. كل هذه التغييرات تم تحويرها في انسجة كبد المجموعة T2 نتيجة لمعاملة الفئران بزبت بذور الرمان .في حين لم تلاحظ افات مرضية واضحة في المجموعه T3 . يستنتج من نتائج هذه الدراسة الني وثقت الأثر المفيد لزيت بذور الرمان ضد الآثار الضارة لفلوريد الصوديوم على وظائف الكبد في اناث الفئران البالغه.

الكلمات المفتاحية : زيت بذور الرمان ، فلوريد الصوديوم ، اختبارات وظائف الكبد ، الكلوتاثايون ، بيروكسي نايريت،الجرذان . Introduction

Sodium fluoride (SF) was originally used in the 1930s as a wood preservative (18), in pesticides, various types of adhesives and glues (46). The adverse effects of SF are possible at fluoride levels far above the recommended dosage (13). In contaminated areas, fluoridated water is the major source of fluoride, after absorption the fluoride cleared by the kidneys (68). The compounds of sodium fluoride in the vari-

ous formulations have several caries-protective mechanisms (21)) also fluoride reduces the decay of teeth enamel by remineralization of enamel and teeth (64).

Recent evidence suggested that excessive fluoride intake may be contributing to a wide range of adverse health effects (70). As the fluoride cross the cell membranes causing structural and functional changes leading to fluorosis of bones associated with bone cancer (62) and dental and skeletal fluorosis (54). At the same time, (50) explained that cattle and buffalo suffering from signs of dental discoloration and bony lesions when browse in area contaminated with fertilizer. Evidently, fluoride inhibits some enzymes involved in metabolic pathways and fatty acid oxidation (28), as well as, fluoride cause change of lipid peroxidation (LPO) (71), lipids profile (56) and inhibits certain total antioxidants capacity with increase generation of oxygen free radicals (1). Moreover, some studies reported that SF caused a decreased protein content in liver and serum of mice and rats exposed to SF (5 and 30).

Pomegranate (*Punica granatum L.*) is used in folkloric medicine for treatment of different diseases and has gained an attention in complementary and alternative medicine due to pomegranate have a wide range of phytochemicals (31) which including: flavonoids, proanthocyanidins and hydrolysable tannins, sterols, triterpenoids, and alkaloids (15).Besides (20) reported that pomegranate seed oil (PSO) is a major source of polyunsaturated fatty acids (PUFAs) with a low saturated fatty acid which is an important for therapeutic uses. However, pomegranate juice (PJ) supplementation has been shown to alleviating the coronary heart disease (61), Alzheimer's disease (59), against diarrhea and intestinal parasites (11), to prohibit prostate cancer metastasis(69) and used as anti-inflammatory, hepatoprotective activities, improved lipid profile and glucose metabolism (26,41 and 43) as well as a cardioprotective effects of PSO in methionine overload rabbits (2). Therefore, this study was aimed to investigate the hepatoprotective effect of pomegranate seed oil through alleviating the deleterious effects of sodium fluoride in female rats.

Materials and Methods

Twenty female adult Wistar rats weighed 219.5 - 250.1 g. were used in this investigation . Animals were obtained from the animal house of the College of Veterinary Medicine , University of Baghdad. They were housed in plastic cages in a conditioned room (22-25 °C) in the animal house of the College of Veterinary Medicine - University of Baghdad. They were left for two weeks for adaptation with the experimental conditions. Animals had free access to water and standard pellets diet along and were divided randomly into four equal groups (5/group), rats were treated daily as follows for 40 days :Group C: rats were administered distilled water, serving as control group, group T1: rats were received sodium fluoride 120 mg/liter in tap water , group T2: rats were subjected to sodium fluoride 120 mg/liter in tap water plus administered PSO (Pometone-Vita) 30mg/kg BW. orally and rats in group T3 rats received pometone 30mg/kg BW. orally. Fasting blood samples was drawn by cardiac puncture from anesthetized rats (by using ketamine 90 mg/kg B.W and xylazin 40

mg/kg B.W.) at 0, 20 and 40 days of the experimental in gel tubes, then serum samples was isolated and frozen at -18 °C until determination of: serum alanine aminotransferase (ALT) and aspartate aminotransferase (AST) activities was determined calorimetrically (53) using enzymatic kit (Bio system, Spain), total cholesterol (TC) was measured using enzymatic assay kit according to (17) total bilirubin (TB) was measured using bilirubin kit (Bio System, Spain) according to (51), peroxynitrite radical was evaluated as described by (66) and reduced glutathion (GSH) was determined according to (12) using standard GSH curve (figure-1). At the end of experiment rats were anesthetized, sacrificed, then livers were preserved in 10% neutral formalin buffer solution. Several tissue sections were prepared from the liver of individual rats and stained with Hematoxylin – Eosin stain according to (36).

Statistical analysis

Collected data were subjected to Two-Way (ANOVA) followed by Least significant differences test (LSD) using of SAS® software (SAS, 13). All values are expressed as mean \pm SE and a significant were tested at P < 0.05(60).

Standard GSH Curve:

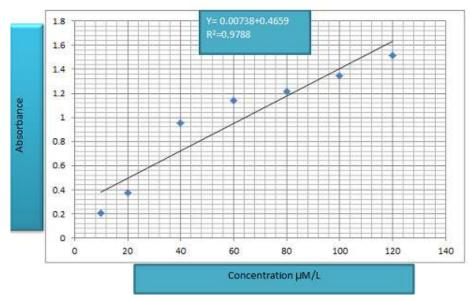

Figure (1): Standard GSH curve

Results

A markedly increase (P<0.05) in serum aminotransferase (ALT and AST) activity were showed after 20 and 40 days post SF administration in T1 group as compared with control, T2 and T3 groups (figures - 2A and 2B). Comparing to group T1, exposure of female rats with SF in drinking water concurrently with oral intubation of PSO for 40 day caused a marked significant (P<0.05) decrease in serum ALT and AST activity along the experiment. The result also revealed that rats received PSO alone afforded a slight significant (P<0.05) increase in these parameters during two experimental periods compared to the control group. Treatment of normal rats with SF (group T1) for 20 and 40 successive days elicited a significant increase (P<0.05) in serum TC concentration as compared to group T2, T3 and control groups. Meanwhile, at the end of the experiment rats treated with SF and PSO exhibited a significant (P<0.05) decrease in TC concentration as compared to group T1 (figure- 2C). Administration of PSO to female rat caused a significant (P<0.05) decrease in TC concentration at 20 and 40 days of the experiment as compared with other treated groups.

A significant (P<0.05) increase in serum total bilirubin concentration was reported at 20 and 40 day in T1 group as compared with control, T2 and T3 groups. Meanwhile, oral intubation of rats with PSO concurrently with SF along the experimental period caused a significant (P<0.05) decrease in this parameter in group T2 comparing to T1 and control groups (figure-2D). With exception of T2, PSO caused a significant (P<0.05) differences in serum TB in T3 group after 40 day of the experiment as compared to control and T1 groups. As shown in figure-2E, serum peroxynitrite radical concentration recorded a significant (P<0.05) elevation in group T1 versus baseline in control, T2 and T3 groups. Besides, serum peroxynitrite concentration reduced significantly (P<0.05) in group T2 at two treated periods compared to T1 group. While a low significant reduction (P<0.05) in this parameter was observed in group T3 at the end of the experiment. Figure (2F) clarified a significant (P< 0.05) decrease GSH concentration in group T1 at days 20 and 40 of the experiment as compared with control and other treated groups. In the same figure, the results showed a non-significant (P>0.05) differences between T2 and T3 as compared between each other's, which indicate the beneficial effect of PSO against SF.

Liver sections of rats received SF(group T1) showing aggregation of mononuclear cells (MNCs) around the bile duct associated with necrosis of surrounding hepatocyte (figure-4) with polymorphonuclear cells (PMNCs) in congested blood vessels (figure-5) and mild cytoplasmic fat droplets in hepatocyte with vaculation around dark nuclei granulomatous lesion was also seen (figure-6) as compared to control (figure-3). Whereas liver sections of rats treated with SF plus PSO showing moderate infiltration of MNCs in liver parenchyma with granulomatous lesion consists mainly of macrophage were reported (figure-7,8). As well as, aggregation of magrophages with slight Kupffer proliferation was reported. However, in this area treated of rats with PSO showed appearance of megakaryocytes accompanied with moderate prolifera-

tion of Kupffer cells (figure-9) ,besides no pathological lesions were noted in other sections (figure10) .

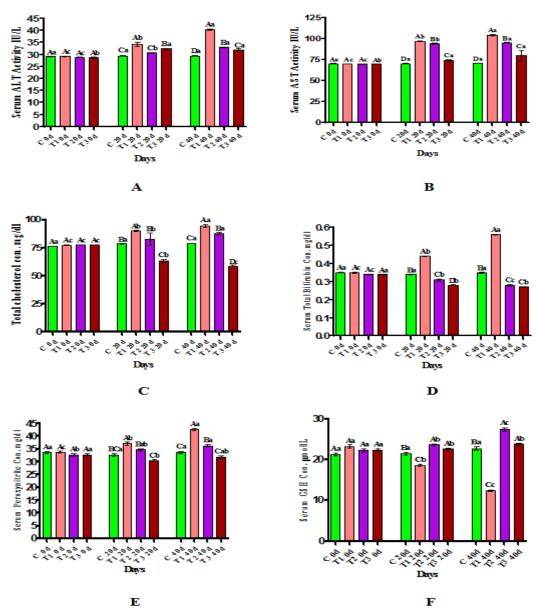

Figure (2): Effect of pomegranate seed oil (PSO) on serum biochemical tests in female rats treated with sodium fluoride.

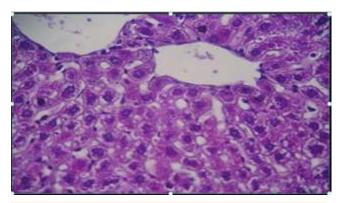

Figure-3: Photomicrographs showing histology of liver tissue from control rat. Note normal characteristics feature of the liver (H -E $^{\rm X}$ 40).

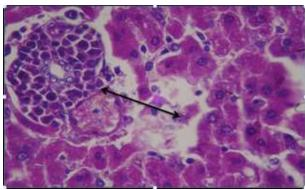

Figure-4: Photomicrographs showing histology of liver tissue from group T1 showed MNCs aggregation around bile duct with necrosis of surrounding hepatocytes ← → (H/E X 40)

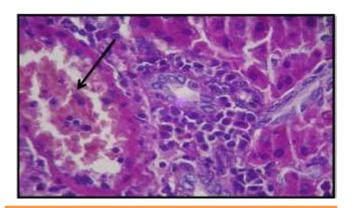

Figure-5: Photomicrographs showing histology of liver tissue from group T1 showed presence of PMNCs in the dilated and congested blood vessels mainly in portal area (H /E X 40).

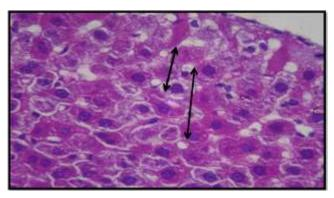

Figure-6: Photomicrographs showing histology of liver tissue from group T1 showed cytoplasmic fat droplet in the hepatocyte seen around dark nuclei (H -E X 40).

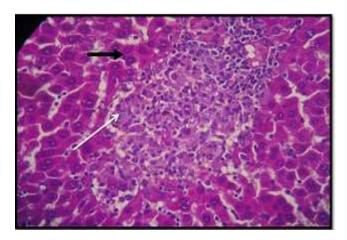

Figure-7: Photomicrographs showing histology of liver tissue from group T2 showed moderate MNCs infiltration in liver parenchyma consist mainly of macrophage \longrightarrow (H -E X 10).

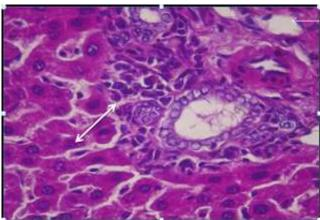

Figure-8: Photomicrographs showing histology of liver tissue from group T2 showed focal MNCs periductal aggregation consistmainly of macrophage with slight kupffer cells proliferation

(H - E \times 40). \leftarrow

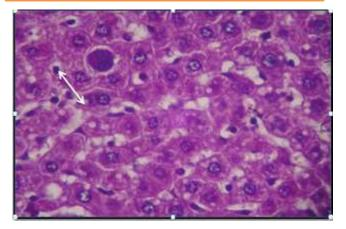

Figure-9: Photomicrographs showing histology of liver tissue from group T3 showed proliferation of kupffer cell accompanied with appearance of megakaryocyte in hepatic parenchyma ← → (H/E X40)

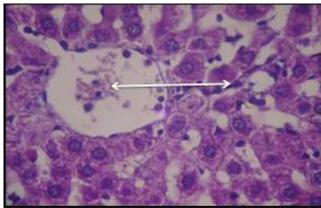

Figure-10: Photomicrographs showing histology of liver tissue from group T3 showed few MNCs proliferation in the dilated sinusoid and central vein ← (H-E X 40).

Discussion

Elevation in serum aminotransferases (ALT and AST) coupled with a decrease in GSH level and changes in hepatic functions was observed in group T1 as compared with other groups. The catalysis of aminotransferase reactions is considered to be a marker of hepatocellular dysfunction. The result of the current study is in agreement with other studies such as (35 and 47). Moreover, the fluoride toxicity was found to cause a significant increase in aminotransferase activity, as reported in Cattle (39) and in goat (58). SO these elevation could be due to a secondary event following SF induced LPO of hepatocyte membranes with the subsequent increase in the leakage

Journal of Kerbala for Agricultural Sciences (Proceedings of the Third Scientific Conference of the Faculty of Veterinary Medicine / University of Kerbala on $10^{\rm th}$ April 2017)

of these biomarkers from the liver tissue (4). However, an increase of apoptosis consequent to the exposure of fluoride has been reported in various mammalian cells (25 and 29) as well as, the increase in the cytochrome C release from mitochondria and the activation of both the intrinsic and extrinsic pathway of cell death have been reported in SF exposure (8), which was accompanied with a decrease in the antioxidant status of liver leading to impairment of its function (7). The present study revealed the hepatoprotective activity of PSO via a decrease in the ALT and AST level in group T2 as compared with SF treated rats and returned to normal range. This result in agreement with (42 and 48). Thus, it could be concluded that PSO protects hepatocyte from the dangerous effects of SF and decrease leakage of theses enzymes may be due to a specific modulation of hepatocytes and/or enzymes by its phytochemical compounds (3).

The results showed a significant elevation in serum TC in SF treated group (T1) indicated hepatotoxicity with degenerative and hepatic cells necrosis. The result of this study agrees with that of other researchers (1 and 33). It has been found that fluoride inhibit the activity of lipases enzymes such as triglyceride lipase, unspecific esterase and pyrophosphates leading to changes in lipid metabolic profile (14), moreover, fluoride intoxication in rats caused an increased in the activity of HMG-CoA reductase due to deficiency of insulin (55) leading to excessive production and accumulation of cholesterol resulting in the formation of foam cells (16). Furthermore, administration of SF caused an increase in LPO (71) which might be important determinants of altered lipid metabolism and associated with the hyperlipidemia. Hence, abnormal enzyme activities seem to be one of the major factors responsible for the rise in serum cholesterol and triglycerides (38). In agreement with (2 and 44), serum TC was decreased in PSO treated group indicating its hypolipidemic effects through decreased total and LDL-cholesterol versus baseline (19).

An increase in serum bilirubin concentration in SF treated rats could be due to the destruction of R.B.Cs and /or damage of liver tissues (52). Because cell membranes of the erythrocytes are sensitive to the presence of free radicals thus, used as an oxidative stress biomarker (24). Excessive evidence demonstrated that SF initiates and produce LPO (as mentioned above) of plasma membrane leading to hepatocytes injury accompanied with alteration in antioxidant enzymes (72) and an increase in MDA level of these tissues (57). Therefore, liver injury and hemolysis of RBCs (22) in group Tl may lead to hyperbilirubinemia. However, the mechanism by which SF caused an increase in serum bilirubin still unknown. Overall, this study findings that PSO supplementation caused a significant decrease in serum bilirubin in T2 and T3 treated groups versus control. Many studies reported that pomegranate is an important source of anthocyanin, ellagic acid, gallic acid, vitamin C and flavonoids (9) exhibited a protective effects against oxidative damage and considered to be as hepatoprotective (32 and 73), improve the intestinal barrier functions in obstructive jaundice (62) and protects liver from fibrosis due to biliary obstruction (65) through augmented the antioxidant defense mechanism and increases the erythrocyte activity (34). Herein, the ameliorative effect of PSO against SF toxicity may be maintained

Journal of Kerbala for Agricultural Sciences (Proceedings of the Third Scientific Conference of the Faculty of Veterinary Medicine / University of Kerbala on 10th April 2017)

the structural integrity of liver cells membrane, documented by the absence of histopathological changes in treated groups (6).

The results also showed changes in biomarkers of oxidative stress as evidenced by a decrease of reduced glutathione and an increase in peroxynitrite concentrations. Fluoride is known to reduce intracellular GSH levels and inhibit various enzymes that require GSH as a cofactor (67).Besides, (1) reported that, a reduction in GSH content and in the activity of antioxidant enzymes in the liver of rats exposed to SF indicating an impaired function of the hepatic antioxidant defense system (27) associated to an increase of LPO (72). This deterioration overlaps with the elimination of H₂O₂ and LPO products and causes their accumulation in the cells leading to the damage of cell membranes and may affect the activity of these enzymes which constituting the cell anti-oxidative system (37). Besides, fluoride inhibits glucose-6 phosphates dehydrogenase (G6PD) by an oxidative damage, and then subsequent decrease of pentose phosphate pathway flow could make the cell unable to maintain the normal GSH/GSSG ratio, which is lowered by fluoride (10).

Peroxynitrite is an oxidant agent, formation of peroxynitrite *in vivo* has been ascribed to the reaction of the free radical superoxide with the free radical nitric oxide (63). So after long periods of time will resulted in destruction of cellular constituents leading to the dysfunction of cellular processes, then induction of cell death through both necrosis and apoptosis (49) lead to the depletion of anti-oxidant enzymes (63). So, such results could be responsible for histopathological changes. As shown in the current study, the antioxidant protective activity of PSO was documented in groups T2 and T3 appeared to an improvement of oxidant/antioxidant status (2 and 48) via reducing the LPO (45) which having an effect on the scavenging capacity of superoxide anion and hydrogen peroxide (40). Thus, it could be concluded that the presence of polyphenolic compounds in the pomegranate could be act as a potent antioxidant agents and may be responsible to maintain membrane integrity and prevent liver injury against SF.

References

- 1- Abdel-Wahab, W.M.(2013). Protective Effect Of Thymoquinone On Sodium Fluoride-Induced Hepatotoxicity And Oxidative Stress In Rats. The J Basic & Applied Zoology, 66: 263–270.
- 2- Abdullah, L.N. And Al-Okaily, B.N. (2014). Cardioprotective Role Of Pometone (Pomegranate Seed Oil) On Electrocardiography In Methionine Over Load Rabbits. (Part-I). Interdisciplinary Res J.6: 21-36.
- 3- Al-Attar, A.M. (2015). Effect Of Grape Seed Oil On Diazinon-Induced Physiological And Histopathological Alterations In Rats. Saudi J Biol Sci., , 22 (3): 284–292.
- **4-** Al-Harbi, M. S.; Hamza, R. Z. And Daway, A.A. (2014). Ameliorative Effect And Curcumin On Sodium Fluoride Induced Hepatotoxicity And Oxi-

- dative Stress In Male Mice. J Chemical And Pharmaceutical Res., 6 (4): 984-998.
- 5- Ali, E.H. And Al-Okaily, B.N. (2016). The Protective Role Of Pomegranate Seed Oil (Pometone) On Serum Protein In Sodium Fluoride Treated Female Rats. (Part I). IJVM., 39 (2):61-68.
- 6- Ashoush, I.S.; El-Batawy, O.I. And El-Shourbagy, Ga. (2013)Antioxidant Activity And Hepatoprotective Effect Of Pomegranate Peel And Whey Powders In Rats. Annal Agri Sci., 58(1):27-32.
- 7- Atmaca, N.; Atmaca, H.T.; Kanici, A. And Anteplioglu, T. (2014). Protective Effect Of Reveratol On Sodium Fluoride-Induced Oxidative Stress, Hepatotoxicity And Neurotoxicity In Rats. Food Chem Toxicol., 70: 191-197.
- 8- Barbier, O.; Mendoza, L.A. And Delrazo, L.M. (2010). Molecular Mechanisms Of Fluoride Toxicity. Chem-Biol Interact., 188, 319-333.
- 9- Bekir, J.; Mars, M.; Vicendo, P.; Fterrich, A. And Bouajila, J. (2013). Chemical Composition And Antioxidant, Anti-Inflammatory, And Antiproliferation Activities Of Pomegranate (Punica Granatum) Flowers. J Med Food., 16(6):544-50.
- 10- Bergandi, L.; Aina, V.; Garetto, S.; Malavasi, G.; Aldieri, E.; Laurenti, E.; Matera, L.; Morterra, C. And Ghigo, D. (2010). Fluoride-Containing Bioactive Glasses Inhibit Pentose Phosphate Oxidative Pathway And Glucose 6-Phosphate Dehydrogenase Activity In Human Osteoblasts. Chem. Biol. Int., 183: 405–415.
- 11- Bhowmik, D.; Gopinath, H.; Kumar, P.; Duraivel, S.; Aravind, G. And Kumar, K.P.S. (2013). Medicinal Uses Of *Punica Granatum* And Its Health Benefits. J Pharmacognosy And Phytochemistry. 1 (5): 28-35.
- **12-** Burtis, C. And Ashwood, E. (1999). Text Book Of Clinical Chemistry. 3rd Ed. London. Vol.2 Chapter., (33): 1145-1150.
- **13-** Community Water Fluoridation: "Frequently Asked Questions" .(2013).Centers For Disease Control And Prevention, 6.
- **14-** Czerny, B.; Put, A.; Mysliwiec, Z. And Juzyszyn, Z. (2000). The Influence Of Quercetin On Some Parameters Of Lipid Metabolism In Rats Chronically Exposed To Ammonium fluoride. Fluoride., 33: 127–132.
- 15- Dipak,G.; Axay, P.; Chakraborty Manodeep, Cm. And Kamath J.V.(2012). Phytochemical And Pharmacological Profile Of *Punica Granatum*: An Overview. Irjp,3 (2) Page 65. Issn 2230-8407.
- **16-** Easterbauer H, Gebick J, Phal H, Jurgens G (1992) The Role Of Lipidperoxidatio- Nand Antioxidants In The Oxidative Modifications Of Ldl. Free Radic. Biol. Med., 13: 341–390.
- 17- Ellefson, R. And Garaway, W. (1976). Lipids And Lipoproteins. In: Fundamentals Of Clinical Chemistry. Tietz, N.W(Ed) Chap. 10: 512-514.
- **18-** 18. Environmental Protection Agency (Epa). (2007). Reregistration Eligibility Decision Sodium Fluoride. Washington , D.C. 20460.

- 19- Esmaillzadeh, A.; Tahbaz, F.; Gaieni, I.; Alavi-Majd, H. And Azadbakht, L. (2006). Cholesterol-Lowering Effect Of Concentrated Pomegranate Juice Consumption In Type Ii Diabetic Patients With Hyperlipidemia, Int J Vitam Nutr Res., 76: 147-151.
- **20-** Fadavi, A.;Barzegar, M.; Azizi, M.H. And Bayat, M. (2005). Note.Physico Chemical Composition Of Ten Pomegranate Cultivars (*Punica Granatum* L.) Grown In Iran Food Science And Technology International, 11: 113–119.
- **21-** Featherstone, J.D.B. (2000). The Science And Practice Of Caries Prevention. J Am Dent Assoc., 131:887–899.
- 22- Grabowska M, Gumińska M.(1985). Effect Of Sodium Fluoride On Magnesium-Activated Atpase From Human Erythrocyte Membranes. Folia Med Cracov.,26:29-33.
- 23- Gumus, M.; Tekin, R.; Firal, U.; Onder, A.; Kapan, A.; Boyuk, M.; Aldmir, M. And Kiling, C. (2013). The Effect Of Pomegranate On Bacterial Translocation In Rats With Obstructive Jaundice. Eur Rev Med Pharmacol Sci., 17(11): 1488-1494.
- **24-** Gutierrez-Salinas ,J.; Zentella, D. M. And Pina .E. (1993). Acute Ethanol Intake Produce Lipid Peroxidation In Rat Red Blood Cells Nembranes . Biochem Mol Biol Inter. ,29:263-270.
- **25-** Gutowska, I.; Baranowska-Bosiacka, I.; Baśkiewicz, M.; Milo, B.; Siennicka, A.; Marchlewicz, M. And *Et Al.* (2010). Fluoride As A Pro-Inflammatory Factor And Inhibitor Of Atp Bioavailability In Differentiated Human Thp1 Monocytic Cells. Toxicol. Lett. 196: 74-79.
- 26- Hamza, R.Z.; Hussien, N.A. And Abd El-Aziz.(2014). Hepatoprotective And Nephroprotective Effects Of Al-Taif Pomegranate (Punicagranatum L.) Extract Against Toxicity Induced By Atrazine And Malathion Pesticides In Male Albino Mice. J Chem Pharm Res., 6 (10): 807-817.
- 27- Hassan, H. A. And Yousef, M. I. (2009). Mitigating Effects Of Antioxidant Properties Of Black Berry Juice On Sodium Fluoride Induced Hepatotoxicity And Oxidative Stress In Rats. Food And Chemical Toxicology., 47 (9): 2332-2337.
- **28-** Hordyjewska, A. And Pasternak, K., (2004). Influence Of Fluoride On Organism Of Human. J. Elementol. 9 (4), 883–987.
- 29- Jacinto-Alemán, L.F.; Hernández-Guerrero, J.C.; Trejosolís, C.; Jiménez-Farfán, M.D. And Fernándezpresas, A.M.(2010). In Vitro Effect Of Sodium Fluoride On Antioxidative Enzymes And Apoptosis During Murine Odontogenesis. J. Oral Pathol Med., 39: 709-714.
- 30- Jha, A.; Shah, K. And Verma, R. (2012). Effects Of Sodium Fluoride On Dna, Rna And Protein Contents In Liver Of Mice And Its Amelioration By Camellia Sinensis. Acta Poloniae Pharmaceutica-Drug Research, 69(3): 551-555.

- 31- Jing, P.; Ye, T.; Shi, H.; Sheng, Y.; Slavin, M.; Gao, B.; Liu, L. And Yu, L.(2012). Antioxidant Properties And Phytochemical Composition Of China-Grown Pomegranate Seeds. Food Chemistry. 132, (3):1457–1464.
- 32- Kaur, G.; Jabbar, Z.; Athar, M And Alam, M.S. (2006). *Punica Granatum* (Pomegranate) Flower Extract Possesses Potent Antioxidant Activity And Abrogates Fe-Nta Induced Hepatotoxicity In Mice. Food Chem. Toxicol., 44: 984-993.
- 33- Khudair, K.K. And Aldabaj, A.M.A. (2014). Effect Of High Concentration Of Sodium Fluoride On Serum Lipid Profile Of Male Rabbits: Hypolipidemic Effect Of Grape Seed Oil. Online Int Interdisciplinary Res J., Issn 2249-9598 (Iv): 17-24.
- 34- Kumar, D.; Singh, S.; Singh, A.K. And Rizvi, S.I. (2013). Pomegranate (Punica Granatum) Peel Extract Provides Protection Against Mercuric Chloride-Induced Oxidative Stress In Wistar Strain Rats. Pharm Biol., 51 (4): 441-446.
- 35- Kushwah, D.S. (2014). Comparison Of Ameliorative Effects Of Essential Oil And Ethanolic Extract Of Nigella Sativa Seed In Acetaminophen Induced Liver Damage. Int J Pharm Bio Sci., 5(3): (P) 466 471.
- 36- Lee, G. And Luna, L.G. (1968). Manual Of Histological Staining Methods Of Armed Forces Institutes Of Pathology. 3rded. Mc Grow-Hill Book Company. New York. Pp. 12-31.
- 37- Lu., J.; Lin, Ph.; Yao, Q. And Chen, C.(2010). Chemical And Molecular Mechanisms Of Antioxidants: Experimental Approaches And Model Systems. J Cell Mol Med., 14(4): 840–860.
- 38- Machoy-Mokrzynska, A.;Put, A.; Ceglecka, M. And Mysliwiec, Z.(1994).Influence Of Essential Phospholipids On Selected Biochemical Parameters Of Lipid Metabolism In Rats Chronically Exposed To Ammonium Fluoride Vapours. Fluoride., 27 (4): 201–204.
- **39-** Maiti, S.K. And Das, P.K. (2004).Biochemical Changes In Endemic Dental Fluorosis In Cattle. Indian J Anim Sci., 74: 169.
- 40- Matthaiou, M.C.; Goutzourelas, N.; Stagos, D.; Sarafoglou, E.; Jamurtas, A.; Koulocheri, S.D.; Haroutounian, S.A.; Tsatsakis, M.A. And Kouretas, D. (2014). Pomegranate Juice Consumption Increases Gsh Levels And Reduces Lipid And Protein Oxidation In Human Blood. Food And Chemical Toxicology., 73 (2014): 1–6.
- **41-** Medjakovic, S. And Jungbauer, A. (2013). Pomegranate: A Fruit That Ameliorates Metabolic Syndrome. Food Funct, 4: 19-39.
- 42- Middha, S.K.; Usha, T. And Pande, V. (2013). A Review On Antihyperglycemic And Antihepatoprotective Activity Of Eco-Friendly *Punica Granatum* Peel Waste. Evidence-Based Complementary And Alternative Medicine, Volume 2013, Article Id 656172, 10 Pages.

- **43-** Miguel, M.G.; Neves, M.A. And Antunes, M.D. (2010). Pomegranate (*Punica Granatum*): A Medicinal Plant With Myriad Biological Properties A Short Review. J Of Medicinal Plants Research, 4: 2836-2847.
- 44- Mirmiran, P.; Mohammad, R.F.; Golaleh, A.; Abbas, S And Fereidoun, A (2010).Effect Of Pomegranate Seed On Hyperlipidaemic Subjects: A Double-Blind Placebo-Controlled Clinical Trial. Br J Nutr., 104(3):402–406.
- **45-** Moneim, E.A. (2012). Antioxidant Activities Of *Punica Granatum* (Pomegranate) Peel Extract On Brain Of Rats. Journal Of Medicinal Plants Research., 6(2): 195-199.
- **46-** Mueller, W.H. (2001). Fluoride Compounds, Inorganic, Sodium. Encyclopedia Of Chemical Technology. John Wiley And Sons, Inc.
- 47- Nabavi, S.M.; Nabavi, S.F.; Eslami, S. And Moghaddam, A.H. (2012).In Vivo Protective Effects Of Quercetin Against Sodium Fluoride-Induced Oxidative Stress In The Hepatic Tissue. Food Chem. 132, 931–935.
- 48- Osman, M.; Ahmed, M.; Mahfouz, S. And Elaby, S. (2011). Biochemical Studies On The Hepatoprotective Effects Of Pomegranate And Guava Ethanol Extracts. New York Sci J., 4 (3).
- **49-** Pacher, P.; Beckman, J.S And Liaudet, L. (2007): Nitric Oxide And Peroxynitrite In Health And Disease. Physiol. Rev., 87(1): 315-424.
- **50-** Patra, R.C.; Dwived, S.K; Bhardwaj, B. And Swarup, D. (2000). Industrial Fluorosis In Cattle And Buffaloaround Udaipur, India. Science Of The Total Environment. 253 (1-3): 145-150.
- **51-** Pearlman, F.C. And Lee, R.T.Y. (1974). Detection And Measurement Of Total Bilirubin In Serum, With Use Of Surfactants As Solubilizing Agents. Clin Chem., 20: 447-453.
- 52- Rao, Mv.; Vyas, Dd.; Meda, Rb. And Chawla, Sl.(2011). In Vitro Protection By Melatonin Against F-Induced Hemolysis Of Rbcs. Fluoride., 44 (2): 77–82
- 53- Reitman, S. And Frankel, S.(1957). A Colorimetric Method For The Determination Of Serum Glutamic Oxalacetic And Glutamic Pyruvic Transaminases. Am J Pathol .,28(1):56-63.
- 54- Roy, S. And Dass, G. (2013). Fluoride Contamination In Drinking Water A Review Resources And Environ., 3(3): 53-58.
- 55- Rupal A. Vasant, Narasimhacharya Avrl (2012) Ameliorative Effect Of Tamarind Leaf On Fluoride-Induced Metabolic Alterations. Environ Health Prev Med., 17:484–493.
- 56- Shanmugam, K.R. And Srinivas, Reddy A.(2015). Protective Effect Of Vitamin C In Sodium Fluoride (Naf) Induced Toxicity In Fishes: A Study With Reference To Lipid Metabolic Profiles And Liver Markers. Indian Journal Of Fundamental And Applied Life Sciences. 5 (4) Pp:1-5. Issn: 2231-6345.

- 57- Sharma, A. And Chinoy, N.J. (1998). Role Of Free Radical In Fluoride-Induced Toxicity In Liver And Kidney Of Mice And Its Reversal. Fluoride., 31: S26.
- **58-** Singh, R. P.; Chidambara, M.K.N. And Jayaprakasha, G. K. (2002). Studies On The Antioxidantactivity Of Pomegranate (*Punica Granatum*) Peel And Seed Extracts Using In Vitro Models. Jagric Food Chem., 50: 81–86.
- 59- Singh, M.; Arseneault, M.; Sanderson, T.; Murthy, V. And Ramassamy, C. (2008). Challenges For Research On Polyphenols From Foods In Alzheimer's Disease: Bioavailability, Metabolism, And Cellular And Molecular Mechanisms. J Of Agricultural And Food Chemistry, 56, 4855-4873.
- **60-** Snedecor, G.W And Cochran, W.G. (1973). Statistical Methods. 6th The Iowa State University Press., : 238-248.
- 61- Sumner, M.D.; Elliott-Eller, M.; Weidner, G.; Daubenmier, J.J.; Chew, M.H.; Marlin, R.; Raisin, C.J. And Ornish, D., (2005). Effects Of Pomegranate Juice Consumption On Myocardial Perfusion In Patients With Coronary Heart Disease. The American Journal Of Cardiology, 96:810-814.
- 62- Susheela, A.K.; Bhatnagar, M.; Vig, K. And Mondal, N.K. (2005). Excess Fluoride Ingestion And Thyroid Hormone Derangements In Children Living In Delhi, India. Fluoride, 38: 98-108.
- **63-** Szabo, C.; Ischiropoulus, H. *And* Radi, R.(2007). Peroxynitrite: Biochemistry, Pathophysiology And Development Of Therapeutics. Nat Rev.,6:662–679.
- **64-** Ten Cate,F.M.(2013). Contemporary Perspective On The Use Of Fluoride Products In Caries Prevention. British Dental Journal 214, 161 167.
- 65- Toklu, H.Z.; Dumlu, M.U.; Sehirli, O.; Ercan, F.; Gedik, N.; Gokmen, V And Sener, G.(2007). Pomegranate Peel Extract Prevents Liver Fibrosis In Biliary Obstructed Rats .J Pharmacy And Pharmacology., 59(9): 1287-1295.
- 66- Vanuffelen, B. E.; Van Der Zee, J.; De Koster, B.M.; Vansteveninck, J. And Elferink, J.G. (1998). Intracellular But Not Extracellular Conversion Of Nitroxyl Anion Into Nitric Oxide Leads To Stimulation Of Human Neutrophil Migration. Biochem J., 330(2):719-722.
- 67- Vassant, R.A.; Khajuria, M.C. And Narasimhacharya, A.V. (2011). Antioxidant And Ace Enhancing Potentialof Pankajakasthuri In Fluoride Toxicity: An *Invitro* Study On Mammalian Lungs. Toxicol Indhealth., 27 (9):793-801.
- 68- Villa, A.; Cabezas, L.; Anabalon, M. And Garza, E. (2004). The Fractional Urinary Fluoride Excretion Of Adolescents And Adul Ts Under Customary Fluoride Intake Conditions, In A Community With 0.6-Mg F/L In Its Drinking Water. Com. Dent. Health, 21: 11–18.

Journal of Kerbala for Agricultural Sciences (Proceedings of the Third Scientific Conference of the Faculty of Veterinary Medicine / University of Kerbala on 10th April 2017)

- **69-** Wang, L. And Martins-Green, M.(2014) Pomegranate And Its Components As Alternative Treatment For Prostate Cancer. Int. J. Mol. Sci. 2014, 15: 14949-14966; Doi:10.3390/Ijms150914949.
- 70- Waugh, D.T; Potter, W.; Limeback, H. And Godfrey, M. (2016). Risk Assessment Of Fluoride Intake From Tea In The Republic Of Ireland And Its Implications For Public Health And Water Fluoridation. Int. J. Environ. Res. Public Health. 13,259; Doi:10.3390/Ijerph 1303259.
- 71- Yadavi, S.S.; Kumar, R.; Khare, P. And Tripathi, M.(2015). Oxidative Stress Biomarkers In The Freshwater Fish, *Heteropneustes Fossilis* (Bloch) Exposed To Sodium Fluoride: Antioxidant Defense And Role Of Ascorbic Acid Toxicol Int., 22(1): 71–76. Dio:10.4103/0971-6580.172261
- 72- Yamaguti, M.P.; Simões, A.; Ganzerla, E.; Souza, N.D.; Nogueira, N.F.And Nicolau, J. (2013). Effects Of Single Exposure Of Sodium Fluoride On Lipid Peroxidation And Antioxidant Enzymes In Salivary Glands Of Rats. Oxidative Medicine And Cellular Longevity., Volume 2013, Article Id 674593, 7 Pages
- 73- Yehia, H.M.; Al-Olayan, E.M. And Elkhadragy, M.F. (2013). Hepatoprotective Role Of Pomegranate (*Punica Granatum*) Juice On Carbon Tetrachloride-Induced Oxidative In Rats. Life Sci J., 10(4): 1534-1544.