Histological changes in pituitary-testes axis in rats exposed to cadmium chloride: Protective role of Eruca sativa seeds

Baraa Najim Al-Okaily¹ and Zenah Mohammed Al-Shammari²

¹Department of Physiology and Pharmacology, College of Veterinary Medicine, Baghdad University, ²Department of Biology, College of Basic Education, Wassit University, Iraq. E-mail: najimbaraa@gmail.com

Received: 3/8/2016

Accepted: 30/11/2016

Summary

The present study was carried out to investigate the protective effect of Eruca sativa seeds against changes of pituitary and testes in cadmium treated rats. Forty adult male albino rats were used and divided into 4 equal groups and treated for 8 weeks as follows: The first group was given distilled water and used as a control group. The second group (G1) was administered with tap water containing 30 ppm/ L of cadmium chloride. Animals in third group (G2) received tap water containing Cadmium chloride as in G1 plus 250 mg/Kg B.W ethanolic extract of Eruca sativa seeds, while rats in fourth group (G3) were administered 250 mg/Kg B.W of ethanolic extract of Eruca sativa seeds only. After 8 weeks of experiment the animals were anesthetized, the pituitary and testes were excised for histological studies. Results showed that cadmium chloride intake caused severe alterations in the pituitary gland manifested by a marked apoptotic cells of pars distalis, accompanied with marked necrosis leading to left large multiple spaces in their parenchyma. Whereas testes revealed shrinkage, irregular arrangement of seminiferous tubules and increased intertubular spaces. A considerable change was also found in the seminiferous tubules with the loss of most of their epithelial layer and filled with cellular debris, incomplete spermatogenesis, congested blood vessels and few Leydig's cells. Administration of Eruca sativa extract reduced the deleterious effects of cadmium chloride on pituitary gland as well as more or less complete spermatogenesis process with thickness of interstitial tissue in most of seminiferous tubules. It could be suggested that the antioxidant properties of Eruca sativa extract protects the deleterious histological damage induced by cadmium chloride in adult rats.

Keywords: Cadmium chloride, Pituitary gland, Testes, Eruca sativa, Rats. _____

Introduction

Cadmium (Cd) is known as an inorganic highly toxicant and widely distributed in the environment and causes various disease conditions (1). It is well known that smoking remain a major health problem causing lung disease and cancer may be more serious than cadmium in food (2). (3) Stated that drinking water contaminated with Cd, regarded as the most important source of human exposure to Cd. Some studies reported that the level of cadmium exceeded the acceptable limit, as in Shatt Al-Hilla River (4) and in Al-Wihda and Al-Qadisiya units for water treatment (5) in Iraq. Thus, cadmium toxicity could be due to ingestion of the contaminated fishes (6). High levels of cadmium were found in algal formulations, fungi, seaweeds and some oil seeds (7), leafy vegetables, potatoes, tomatoes (8) and sunflower oil (9). Another researcher (10) showed that metals may have an effect on the male reproductive system directly or

indirectly when they act on the neuroendocrine system causing an endocrine disruptor and disorder in oxidant/ antioxidant status leading to oxidative stress (11). Long-term exposure to low doses of Cd caused spermatogenic damage and histological alteration in testes of rats (12). It is noteworthy that cadmium can cause testicular injury via their initial action at the blood-testis-barrier (BTB) (13) and induced destruction of seminiferous tubules with sever necrotic area in birds and mammals (14) and thereby leading to infertility

In fact, small amounts of reactive oxygen species (ROS) are necessary for normal functions of spermatozoa like capacitation and fertilization (15). Whereas, an increase production of ROS has an effect on the sperm axoneme as a result of ATP depletion (16), inhibit both of mitochondrial functions (17) and synthesis of DNA (18). Consequently excessive production of ROS might be one major factors of infertility (15), as well as (19)

showed that Cd may induce apoptosis through altered activity of protein kinases, transcription factors and activation caspase (20).

Antioxidants are substances that either directly or indirectly protects cells against the adverse effects of xenobiotic, drugs and toxic radical reactions through simple or complex mechanisms, including radical scavenging or binding of metal ions (21). Eruca sativa that is often known as rocket is utilized in this study. Analysis of Eruca sativa seed oil proved the presence of fatty acids, saturated acids, erucic acid, oleic acid, linoleic acid and linolenic acid (22), Furthermore, phytochemical analysis of Eruca seeds indicates that alkaloids, cardiac glycosides, flavonoids, phenolics, ascorbic acid and saponins are present in the seed (23). The beneficial effects of Eruca sativa have been attributed to the range of phytochemicals constituents such as vitamins A and C, erucin glucosinolates (24). Therefore, the and objective of this study was to explore the protective effect of Eruca sativa seeds extract on pituitary-testes axis against cadmium chloride in adult rats.

Materials and Methods

The seeds of Eruca sativa were purchased from the local market (Shorje in Baghdad) and certified in the Iraqi National Herbarium, in Abu Ghreb, at the Ministry of Agriculture. The seed of Eruca sativa were ground into a fine powder using coffee grinder and weighting crushed seeds powder 100 g then put it in a volumetric conical flask, then 1000 ml of 70 % ethyl alcohol was added to the powder which makes the ratio (1/10) (W/V). After that the solution was mixed by using magnetic stirrer apparatus for 24 hrs., the mixture was filtered by using 4 layers of medical gauze, then was filtered again using Whatman (No.1) filter paper. The filtered mixture was concentrated by using incubator at 40°C for 72 hrs. to obtain crude extract. The yield equal to 3 g. The extract was stored in a dark bottle at 4°C until used (25).

Forty adult male rats were randomly divided to four equal group and handled as follows for 8 weeks: Control group administered tap water; group G1 administered tap water containing 30 ppm/ L of cadmium chloride; group G2 received tap water containing 30 ppm/ L of cadmium chloride and administered 250 mg/Kg B.W of ethanolic extract of *Eruca sativa* seeds; group G3 administered 250 mg/Kg B.W of ethanolic extract of *Eruca sativa* seeds only. At the end of experiment, after sacrificed the rats, testis and pituitary gland were excised and fixed in 10% formalin buffer solution. Several tissue sections with thickness 5-6 μ of the testis and pituitary gland were prepared and stained with hematoxylin-Eosin stain (H and E) according to (26) for study the histological changes.

Results and Discussion

Histological examination of pitutary gland sections in cadmium treated group (G1) showed marked apoptotic cells of pars distalis characterized by multiple spaces in their parenchyma (Fig.1) accompanied with marked depletion of the cells in pars distalis due to necrosis and apoptosis leading to left large multiple spaces in their parenchyma (Fig. 2) comparing to control (Fig. 3 and 4). While section of pituitary gland of rats treated with cadmium and ED50 of Eruca Sativa (group G2) showed few vacuolation in the pars distalis (Fig.5), together with clear chromophobes cells and chromophils cells (Fig. 6). In (G3), microscopic examination of pituitary gland shows active cellular composition of the pars distalis (chromophobes cells and chromophils cells) and no clear lesions. Also there was no abnormality was detected in other sections (Fig. 7 and 8) as compared to control (Fig. 3 and 4).

Group 1 showed marked histological alterations in architecture of pars distalis of pitutary gland. The results of the current study agreement with other research suggest that cadmium toxicity induce changes in morphology of the pituitary gland the characterized by perivascular inflammatory cells and vacuolation with accumulation of this metal in the brain and alteration of the normal function of the pituitary gland (27). Many studies described that pituitary secretions activity has been shown to be affected by metals and this endocrine gland is a particularly sensitive target to cadmium toxicity (28). Another study (29) explained that Cd may be cause modification in lipid contents of pituitary gland and directly or indirectly alteration the levels of prolactin (PRL) and growth (GH) hormones in serum or a decrease in the content of glutamate and aspartate in anterior hypothalamus may be partially explained the inhibitory effect of cadmium on PRL and luteinizing hormone (30 and 31) reported that Cd modifies the lactotrophs activity of pituitary gland through genomic and morphological changes. consequently leading to pituitary dysfunction. Whereas, some research indicate that cadmium could compete with calcium at the pituitary gland cell membrane and subsequently alters the cytoarchitectural integrity of the gland (32).

The well fact that an accumulation of ROS exerts a potent damag effects on the cells especially phospholipids, proteins and DNA. The most affected organelles in the pars distalis cells were the mitochondria, which might explain the subsequent increase in ROS generation mechanism (33). Therefore, in the present study lesions may be result from free radical generated from CdCL2 through binds with polyunsaturated fatty acid to produce alkoxy (R*) and proxy radicals (ROO*), that in turn, generate lipid peroxidation and finally induce injury or necrosis (34). Further researches are however certainly required to illustrate the mechanism of cytotoxic action of cadmium on the pituitary cells. From the results of the present study Eruca sativa extract caused ameliorating the unfavorable effects produced in the pituitary gland by CdCl₂. Eruca sativa (ES) act as antioxidant and play important role in reduction of oxidative stress (35). Researchers (36) reported that polyphenols found in ES have powerful antioxidant activity. more It enhances the expression of intracellular endogenous antioxidants such as glutathione, glutathione peroxidase, glutathione peroxidase catalase by reducing the generation of reactive radicals (37), therefore, the histological examination of pituitary gland of rats in G2 pointed a modifications in the pars distalis together with few vacuolation, as well as, an improvement of the cell membranes destructed by CdCl₂ (15) and inhibits irregular cell growth and apoptosis via modulation of proteins regulating apoptosis (38). So, ES

probably arrest the harmful mechanism of pituitary injury through protection of cells and tissues from oxidative damage by scavenging free radicals and stimulate the regeneration of damaged tissues and cells.

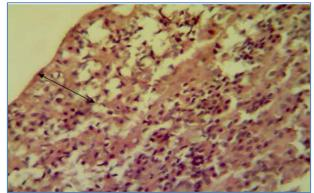

Figure, 1: Section in pituitary gland of animal treated with cadmium chloride (G1) shows marked apoptotic cells of pars distalis characterized by multiple spaces in their parenchyma (\checkmark), (H and E stain 40X).

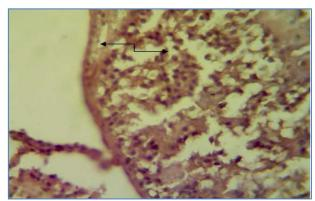

Figure, 2: Section in pituitary gland of animal treated with cadmium chloride (G1) shows marked depletion of the cells of pars distalis due to necrosis and apoptosis left large multiple spaces in their parenchyma ($\downarrow \downarrow \downarrow$), (H and E stain 40X).

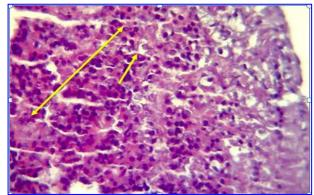

Figure, 3: Section in pituitary gland of control group shows normal structure of cellular composition of the pars distalis, chromophobes cells (\checkmark) and chromophils cells (\checkmark) (H and E stain 10X).

2017

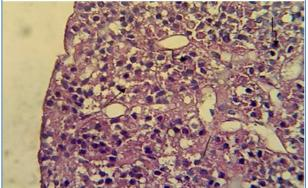

Figure, 4: Section in pituitary gland of control group shows normal structure of cellular composition of the pars distalis, chromophobes cells (\checkmark) and chromophils cells (\checkmark) (H and E stain 40 X).

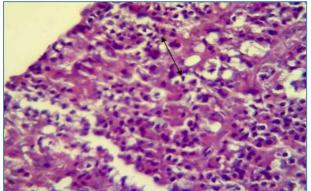

Figure, 5: Section in pituitary gland of animal treated with cadmium chloride and *Eruca Sativa* (G2) shows few vacuolation in the pars distalis (), (H and E stain 10X).

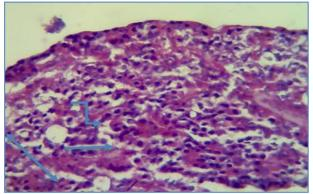

Figure, 6: Section in pituitary gland of animal treated with cadmium chloride and *Eruca Sativa* (G2) shows few vacuolation in the pars distalis (\frown) with clear chromophobes cells (\checkmark) and chromophils cells (\checkmark) (H and E stain 40X).

Comparing to the control (Fig. 9 and 10) which showed no pathological lesions, testicular sections of rats treated with CdCl₂ (G1) revealded shrinkage, irregular arrangement of seminiferous tubules and increase intertubular spaces (Fig. 11).

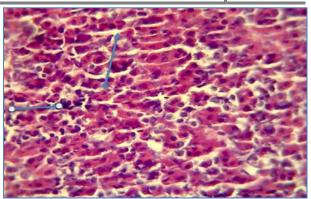

Figure, 7: Section in pituitary gland of animal treated with *Eruca Sativa* (G3) shows normal cellular composition of the pars distalis, chromophobes cells (\checkmark) and chromophils cells (\checkmark) (H and E stain 40X)

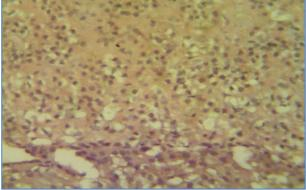

Figure, 8: Section in pituitary gland of animal treated with *Eruca Sativa* (G3) shows no clear lesions (H and E stain 40X).

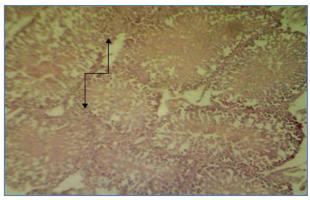

Figure, 9: Section in testis of control group shows normal architecture of seminiferous tubules () (H and E stain 10X).

A considerable changes was also found in the seminiferous tubules with loss most of their epithelial layer and filled with fluid and cellular debris (Fig. 12), the seminiferous tubules expressed thickness of basement membrane lined only by Sertoli cells with congested blood vessels and few Leydigs cells and filled with cellular debris (Fig. 13). In other section, deformity seminiferous expressed one part with incomplete spermato -genesis process was seen (Fig. 14). More so,

2017

histological section in testis of animal treated with cadmium chloride and Eruca sativa G2 normal arrangement of seminiferous shows tubules (Fig. 15), complete spermatogenesis process (Fig. 16), thickness of interstitial tissue with complete spermatogenesis process in most seminiferous tubules but few of them expressed incomplete spermatogenesis process (Fig. 17). However, Eruca Sativa extract treatment (G3) showed normal arrangement of seminiferous tubules with complete spermato -genesis and filled their lumen with sperms (Fig. 18 and 19) and proliferation of Leydig's cells as compared to control.

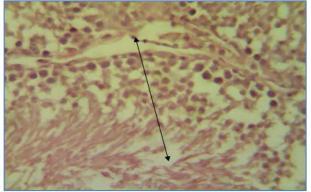

Figure, 10: Section in testis of control group shows normal structure of seminiferous tubules (◀ →), (H znd E stain 40X)

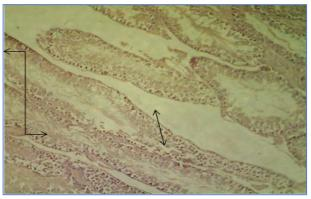

Figure, 11: Section in testis of animal treated with cadmium chloride (G1) shows most of them were shrinkage, irregular arrangement of seminiferous tubules ((\clubsuit)) and increase intertubular spaces ((\clubsuit)) (H and E stain 10X).

Herein study indicated that histological examination of the testes treated with cadmium chloride 30 ppm/l in the drinking water showed a sharp occurrence of histopathological changes. Cadmium can negatively affect the male reproductive system via degenerative changes in testes, epididymis and seminal vesicles. The results regarding the effect of cadmium in the current study is in accordance with other studies (12 and 39). Acute Cd exposure has a susceptibility to cross the endothelial cell layers of the blood-testis barrier and to drastically increase the vascular permeability of testis, which overwhelms the draining function of the lymphatic system causing interstitial edema, hemorrhage, ischemia, necrosis (40) and finally testicular atrophy (41) due to circulatory vascular failure.

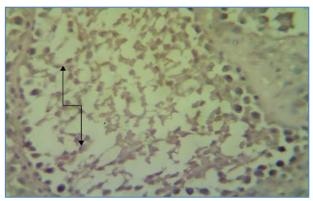

Figure, 12: Section in testis of animal treated with cadmium chloride (G1) shows that seminiferous tubules were loss most of their epithelial layer and filled with fluid and cellular debris (\frown) (H and E stain40X).

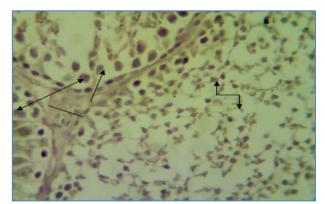

Figure, 13: Section in testis of animal treated with cadmium chloride (G1) shows that seminiferous expressed thickness of basement membrane (\checkmark) line only by Sertoli cells (\checkmark) with congested blood vessels and few Leydig cells (\checkmark) and filled with cellular debris (\frown), (H and E stain40X).

It was supposed that there is a correlation between the histological changes and oxidative status induced by $CdCl_2$ in the present study .So a case of oxidative stress associated to induced lipid peroxidation (LPO) after Cd exposure could be attributed to findings of this research with a serious damage in testicular tissue (12) and incomplete spermatogenesis may be due to an increase production of ROS (42) by inducing LPO and DNA damage (43) and such degenerative changes leads to cell

2017

necrosis and atrophy of testicular tissue (44). Accordingly, could be postulated that a decrease in LPO in $CdCl_2$ plus *Eruca sativa* treated group compared with cadmium treated group (G1) due to its antioxidant activities (45) could lead to improvement in processes of spermatogenesis.

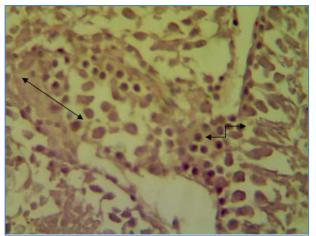

Figure, 14: Section in testis of animal treated with $CdCl_2$ (G1) shows deformity Seminiferous expressed one part with incomplete spermatogenesis () process (), (H and E stain40X).

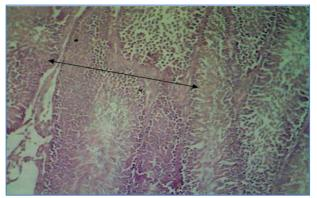

Figure, 15: Section in testis of animal treated with $CdCl_2$ and *Eruca Sativa* (G2). Shows normal arrangement of seminiferous tubules ($\leftarrow \rightarrow$) (H and E stain 10X).

It has been proved that Eruca sativa antioxidant contains agents including glucosinolate, polyphenolic compounds, saponins and a crude gonadotrophic substance which increase FSH and (46)LH concentrations lead to improved Leydigs cells maturation (47). Therefore, the modification of hormonal profile can stimulate the spermato -genesis, may increase sperm concentration in the center of seminiferous tubules (48). Also, the presence of bio-active isthiocyanates in Eruca sativa extract which results from glucosinolate (49) have antioxidant properties and induce metabolizing enzymes such as

glutathione-s-transferase and NADPH, which play an important role in detoxification and protection against oxidative stress (35). So it can be suggested that the component of *Eruca sativa* extract have a potential role to improvement male reproductive functions attributed to its antioxidant and androgenic properties.

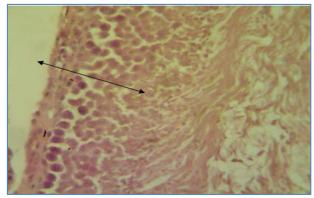

Figure, 16: Section in testis of animal treated with $CdCl_2$ and *Eruca Sativa* (G2) shows complete spermatogenesis process (\checkmark), (H and E stain 40X)

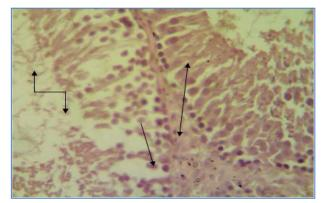

Figure, 17: Section in testis of animal treated with $CdCl_2$ and *Eruca Sativa* (G2) shows thickness of interstitial tissue (\longrightarrow) with complete Spermatogenesis process in most seminiferous tubules (\longleftarrow) but few of the expressed incomplete spermatogenesis process (\checkmark), (H and E stain 40X).

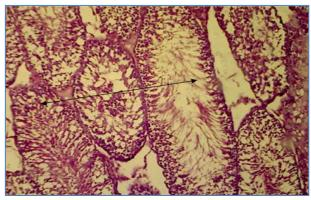

Figure, 18: Section in testis of animal treated with *Eruca Sativa* (G3). Shows normal arrangement of seminiferous tubules (\checkmark) with complete spermatogenesis (H and E stain 10X).

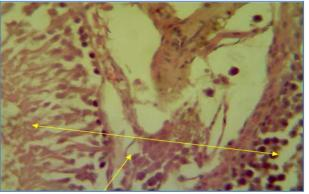

Figure, 19: Section in testis of animal treated with *Eruca* Sativa (G3) shows normal arrangement of seminiferous tubules with complete spermatogenesis (\checkmark) and proliferation of Leydig cells (\longrightarrow) (H and E stain 40X).

References

- Mendiola, J.; Moreno, J.; Roca, M.; Vergara-Juárez, N.; Martínez-García, M.; García-Sánchez, A.; Elvira-Rendueles, B.; Moreno-Grau, S.; Ten, J.; Bernabeu, R.; and Torres-Cantero, A. (2011). Relationships between heavy metal concentrations in three different body fluids and male reproductive parameters: a pilot study. Environ. Health., 10:6.
- 2. Kirschvink, N.; Martin, N.; Fievez , L.; Smith, N.; Marlin, D. and Gustin, P. (2006). Airway inflammation in cadmium-exposure rats is associated with pulmonary oxidative stress and emphysema. Free. Radic. Res., 40(3): 241-250.
- 3. DeBurbure, C.; Buchet, J. B.; Leroyer, A.; Nisse, C.J.M.; Haguenoer, A.; Mutti, Z.; Smerhovsky, C.M.; Ochocka, T.M.: Razniewska, G.; Jakubowski, and M. Bernard, A. (2006). Renal and neurologic effects of cadmium, lead, mercury and arsenic in children: evidence of early effects and multiple interactions at environmental exposure levels. Environ. Health. Perspect., 114:584-90.
- Al-Taai, M.S. (1999). Trace metals in water, sediments, fishes, and aquatic plants of Shatt Al-Hilla. Ph.D. Thesis, College of Science. University of Babylon- Iraq.
- 5. Barakat, N.T. (2007). Measurement pollutant of drinking water in some regions of Baghdad. Ph.D. Thesis. College of Sciences-University of Baghdad-Iraq.
- 6. Jarup, L.; Berglund, M.; Elinder, C. G.; Nordberg, G. and Vahter, M. (1998): Health effects of cadmium exposure – a review of the literature and a risk estimate.

Scandinavian. J. Work. Environ. Health., 24(3):240.

- 7. European Food Safety Authority (EFSA). (2012). Cadmium dietary exposure in the European population. EFSA. J., 10(1):2551.
- Mitchell, A. E.; Hong, Y. J.; Koh, E.; Barrett, D. M.; Bryant, D.E.; Denison, R.F. and Kaffka, S. (2007). Ten-year comparison of the influence of organic and conventional crop management practices on the content of flavonoids in tomatoes. J. Agric. Food. Chem., 55(15):6159-6159.
- **9.** Tahsin, N. and Yankov, B. (2007). Research on accumulation of zinc and cadmium in sunflower oil. J. Tekirdag. Agricultural Faculty., 4(1):109.
- Jacquillet, G.; Barbier, O.; Rubera, I., Tauc, M.; Borderie, A.; Namorado, M. C.; Martin, D.; Sierra, G.; Reyes, J. L.; Poujeol, P. and Cougnon, M. (2007). Cadmium causes delayed effects on renal function in the offspring of cadmium- contaminated pregnant females rats. Am. J. Physiol. Renal physiol., 293:1450-1460.
- **11.** Vestena, S.; Cambraia, J.; Ribeiro, C.; Oliveira, J. A. and Oliva, MA. (2011). Cadmium induced oxidative stress and antioxidative enzyme response in water Hyacinth and Salvinia. Brazilian J. Plant Physiol., 23:131-139.
- 12. Sayed, M. M.; Khaled, M. A.; Hassanein, K. M. A. and Waleed, S. W. (2014). Protective effects of thymoquinone and I-cysteine an cadmium-induced toxicity in rats. Toxicol. Reports, (1):612-620.
- 13. Minutoli, L.; Micali, A.; Pisani, A.; Puzzolo, D.; Bitto, A.; Rinaldi, M.; Pizzino, G.; Irrera. N.; Galfo, F.; Arena, S.; Pallio, G.; Mecchio, A.; Germanà, A.; Bruschetta, D.; Laurà, R.; Magno, C.; Marini, H.; Squadrito, F. and Altavilla, D. (2015). Research article flavocoxid protects against cadmium-induced disruption of the blood-testis barrier and improves testicular damage and germ cell impairment in mice. Toxicol. Sci., 148(1): 311-329.
- Marettová, E.; Maretta, M. and Legáth,J. (2015). Toxic effects of cadmium on testis of birds and mammals: a review. Anim. Reprod. Sci., 155:1-10.
- **15.** Agarwal, A.; Virk, G.; Ong, C. and du Plessis, S. S. (2014). Effect of oxidative

stress on male reproduction. World. J. Men's Health., 32(1):1-17.

- 16. De Lamirande, E. and O'Flaherty, C. (2008). Sperm activation: role of reactive oxygen species and kinases. Biochim. Biophys. Acta., 1784:106-115.
- **17.** Chou, T. S.; Chao, Y.Y. and Kao, C. H. (2012). Involvement of hydrogen peroxide in heat shock- and cadmium-induced expression of ascorbate peroxidase and glutathione reductase in leaves of rice seedlings. J. Plant. Physiol., 169:478-486.
- Aitken, R. J.; Irvine, D. S. and Wu, F. C. (1991). Prospective analysis of spermoocyte fusion and reactive oxygen species generation as criteria for the diagnosis of infertility. Am. J. Obstet. Gynecol., 164:542-551.
- **19.** Yamazaki, T.; Ohmi, A.; Kurumaya, H.; Kato, K.; Abe, T. R.; Okawa, Y.; Takahashi, S. and Takahashi, Y. (2010). Regulation of the human CHOP gene promoter by the stress response transcription factor ATF5 via the AARE1 site in human hepatoma HepG2 cells. Life. Sci., 87:294-301.
- 20. Othman, M. S.; Nada, A.; Zaki, H. S. and Abdel Moneim, A. E. (2014). Effect of *Physalis Peruviana* L. on cadmium-induced testicular toxicity in rats. Biological Trace. Element. Res., 159(1):278-287.
- **21.** Siddique, N. A.; Mujeeb, M.; Najmi, AK. and Akram, M. (2010). Evaluation of antioxidant activity, quantitative estimation of phenols and flavonoids in different parts of *Aegle marmelos*. Afr. J. Plant. Sci., 4:1-5.
- 22. Gulfrazi, M.; Sadiq, A.; Tariq, H.; Imran, M.; Qureshi, R. and Zeenat, A. (2011). Phytochemical analysis and antibacterial activity of *Eruca sativa* seed. Pak. J. Bot., 43(2):1351-1359.
- **23.** Ettebong, E. and Nwafor, P. (2009). *In vitro* antimicrobial activities of extracts of *Caepolobia lutea* root. Pak. J. Pharm. Sci., 22(3):335-338.
- 24. Azarenko, O.; Jordan, M. A. and Wilson, L. (2014). Erucin, the major isothiocyanate in Arugula (*Eruca Sativa*), inhibits proliferation of MCF7 tumor cells by suppressing microtubule dynamics. PLoS One., 9(6): 100599.
- **25.** Kothari, V.; Gupta, A. and Naraniwal, M. (2012). Comparative study of various methods for extraction of antioxidant and

antibacterial compounds from plant seeds. J. Natural. Remedies., 12(2):162-173.

- 26. Luna, L. G. (1968). Manual of histology staining. Methods of armed forces. Institute of Pathology. 3rd edition. McGraw-Hill Book Company, New York and London.
- 27. Ekpenyong, E. E.; Anderson, E. L.; Abdullateef, T. A.; Modupe, A. A. and Eunice, K. O. (2015). The impact of *Mimosa pudica* on the histoarchitecture of hypothalamic-pituitary testicular axis in cadmium treated rats. J. Pharm. Pharma. Sci., 4(10):163-179.
- **28.** Cano, P., Poliandri, A., Jimenez, V., Cardinali, D. and Esquifino, A. (2007). Cadmium-induced changes in Per 1 and Per 2 gene expression in rat hypothalamus and anterior pituitary: Effect of melatonin. Toxicol. Lett., 172:131-136.
- **29.** Calderoni, A. M.; Oliveros, L.; Jahn, G.; Anton, R.; Luco, J. and Gimenez, M. S. (2005). Alterations in the lipid content of pituitary gland and serum prolactin and growth hormone in cadmium treated rats. Biometals., 18:213-220
- **30.** Lafuente, A.; Gonzalez-Carracedo, A.; Romero, A.; Cabaleiro, T. and Esquifino, A. I. (2005). Toxic effects of cadmium on the regulatory mechanism of dopamine and serotonin on prolactin secretion in adult male rats. Toxicol. Lett., 155:87-96.
- Calderoni, A. M.; Biaggio, V.; Acosta, M.; Oliveros, L.; Mohamed, F. and Gimenez, M. S. (2010). Cadmium exposure modifies lactotrophs activity associated to genomic and morphological changes in rat pituitary anterior lobe. Biometals., 23:135-143.
- **32.** Cooper, R., Goldman, J., Rehnberg, G., McElroy, W. and Hein, J. (1987). Effects of metal cations on pituitary hormone secretion *in vitro*. J. Biochem. Toxicol., 2:241-249.
- **33.** Szewczyk, A. and Wojtczak, L. (2002). Mitochondria as a pharmacological target. Pharmacol Rev., 54(1):101-127.
- 34. Aprioku, J. S. (2013). Pharmacology of free radicals and the impact of reactive oxygen species on the testis. J. Reprod. Infertil., 14(4):158-172.
- 35. Khoobchandani, M.; Ojeswi, B. K.; Ganesh, N.; Srivastava, M. M. and Gabbanini, S. (2010). Antimicrobial properties and analytical profile of traditional *Eruca sativa*

seed oil: Comparison with various aerial and root plant extracts. Food. Chem., 120:217-224.

- **36.** Sadiq, A.; Hayat, M. Q. and Mall, S. M. (2014). Qualitative and quantitative determination of secondary metabolites and antioxidant potential of *Eruca sativa*. Nat. Prod. Chem. Res., 2(4):137.
- 37. Heimler, D.; Isolani, L.; Vignolini, P.; Tombelli, S. and Romani, A. (2007). Polyphenol content and antioxidative activity in some species of freshly consumed salads. J. Agric. Food. Chem., 55:1724-1729.
- **38.** Bajilan, S. and Al-nageeb, A. A. (2011). Effect of the aqueous extracts of rocket (*Eruca sativa*) leaves on the histological structure of some organs in male mice. J. Eudica., 70:88-98. (IVSL).
- **39.** Zakaria, A. and Al-Busadah, K. (2015). Pentoxifyllin efficiency in protecting testes against cadmium toxicity. J. Anim. Vet. Adv., 14(1):18-29.
- 40. Wong, C. H.; Mruk, D. D.; Lui, W. Y. and Cheng, C. Y. (2004). Regulation of blood – testis barrier dynamic: An *in vivo* study. J. Cell. Sci., 11:783-798.
- **41.** Ekhoye, E. I.; Nwangwa1, E. K. and Aloamaka, C. P. (2013). Changes in some testicular biometric parameters and testicular function in cadmium chloride administered Wister rats. BJM. Med. Res., 3(4):2031-2041.
- **42.** Niknafs, B.; Salehnia, M. and Kamkar, M. (2015). Induction and determination of apoptotic and necrotic cell death by cadmium chloride in testis tissue of mouse. Reprod. Infertil., 16(1):24–29.

- **43.** Alvarez, J. G.; Sharma, R. K.; Ollero, M.; Saleh, R. A. and Lopez, M. C. (2002). Increased DNA damage in sperm from leukocytospermic semen samples as determined by the sperm chromatin structure assay. Fertil. Steril., 78:319-329.
- 44. Sharma, S. and Kaur, S. (2012). Histopathological effects of acute and chronic doses of cadmium on testes of albino mice. J. Exp. Zool .,15(1):107–111.
- **45.** El-Gayar1, H. A.; El-Habibi, E. M.; Edrees, G. M.; Salem, E. T. and Gouida, M. S. (2016). Role of alcoholic extracts of *Eruca* sativa or *Petroselinum crispum* on dioxininduced testicular oxidative stress and apoptosis. IJSR., 5(1):1415-1421.
- **46.** Alam, M. S.; Kaur, G.; Jabbar, Z.; Javed, K. and Athar, M. (2007). *Eruca sativa* seeds possess antioxidant activity and exert a protective effect on mercuric chloride induced renal toxicity. Food. Chem. Toxicol., 45:910-920.
- **47.** Hussein, Z. F. (2013). Study the Effect of *Eruca Sativa* leaves extract on male fertility in albino mice. J. Al-Nahrain University., 16 (1):143-146.
- **48.** Ramesh, S. B.; Sadhnani, M. D.; Swarna, M.; Padmavathi, P. and Reddy, P. P. (2004). Evaluation of FSH, LH and testosterone levels in different subgroups of infertile males. Indian. J. Clin. Bioch., 19(1):45-49.
- **49.** Hanafi, E. M.; Hegazy, E. M.; Riad, R. M. and Amer, H. A. (2010). Bio-protective effect of *Eruca sativa* seed oil against the hazardus effect of aflatoxin B1 in male rabbits. J. Acad. Res., 2(2):670-674.

التغيرات النسجية في محور النخامية – الخصى للجرذان المعرضة لكلوريد الكادميوم: الدور الوقائي لبذور الجرجير 2

العبرجير براء نجم العقيلي¹ وزينه محمد الشمري² أفرع الفسلجة والأدوية، كلية الطب البيطري، جامعة بغداد، ²قسم علوم الحياة، كلية التربيه ألأساسية، جامعة واسط، العراق. E-mail: <u>najimbaraa@gmail.com</u>

الخلاصة

أجريت هذه الدراسة لمعرفة مدى التأثير الوقائي لبذور الجرجير كمادة مضادة للاكسدة وللحد من التأثيرات الضارة على محور الغدة النخامية - الخصي الناتجة عن كلوريد الكادميوم. استعمل 40 جرذ بالغ، قسمت إلى أربع مجاميع متساويةً وعوملت لمدة 8 أسابيع كالأتي: جرّعت المجموعة الأولى الماء المقطر واعتبرت مجموعة سيطرة، أما المجموعه الثانية فقد أعطيت كلوريد الكادميوم في ماء المقطر واعتبرت مجموعة سيطرة، أما المجموعه الثانية فقد أعطيت كلوريد الكادميوم. استعمل 40 جرذ بالغ، قسمت إلى أربع مجاميع متساويةً وعوملت لمدة 8 أسابيع كالأتي: جرّعت المجموعة الأولى الماء المقطر واعتبرت مجموعة سيطرة، أما المجموعه الثانية فقد أعطيت كلوريد الكادميوم بتركيز 00 جزء بالمليون/ لترمن ماء الشرب. في حين أعطيت حيوانات المجموعة الثالثة كلوريد الكادميوم في ماء الشرب كما في الجموعة الأولى فضلاً عن تجريعها المستخلص الكحولي لبذور الجرجير بجرعه 200 ملغم/ كغم من وزن الجسم في حين جرعت المجموعة الرابعة بالمستخلص الكحولي لبذور الجرجير بجرعة 250 ملغم/ كغم من وزن الجسم في حين جرعت المجموعة الرابعة بالمستخلص الكحولي لبذور الجرجير بحرعة 250 ملغم/ كغم من وزن الجسم في حين جرعت المجموعة الرابعة بلائية كلوريد الكادميوم في ماء الشرب كما في الجموعة الرابعة بالمستخلص الكحولي لبذور الجرجير بجرعة 250 ملغم/ كغم من وزن الجسم بعد ثمانية في حين جرعت المجموعة الرابعة بالمستخلص الكحولي لبذور الجرجير بجرعة 250 ملغم/ كغم من وزن الجسم بعد ثمانية أسابيع من التجربة خُدرت الحيوانات وأخذت الغدة النخامية والخصى وعمل لها مقاطع لدراسة التغيرات النسجية. أظهرت نتائج أسابيع من التجربة خُدرت المعاملة بكلوريد الكادميوم إنها تسبب في حدوث تغيرات حادة في الخراني المعاملة بكلوريد الكادميوم إنها تسبب في حدوث تغيرات حادة النامية الذي يتائي أظهرت نتائج أسابيع من التجرين الحدون المعاملة بكلوريد الكادميوم إنها تسبب في حدوث تغيرات حادة في الخرة النخامية الذي يتائب النسجية. الخران المعاملة بكلوريد الكادميوم إنها تسبب في حدوث تغيرات حادة في الخدة النادي تبابي الغرب التغذم النابعة الذي المعاملة بكلوريد الكادميوم إنها تسبب في حدوث تغيرات حادة في الخرة الذي يتائب مليمية الذي الخرب الغرب المولي المولي المولي المولي المولي النوب ملولي معمول الفولي المولي المولي المولي ملولي المولي المولي مالي ماليب ملولي المولي مليم

The Iraqi Journal of Veterinary Medicine, 41(1):76-85.

2017

ملحوظة في الموت المبرمج لخلايا الجزء القاصي، ترافق مع نخر ملحوظ مؤديا إلى ترك مساحات كبيرة متعددة في متن الغدة. في حين بين الفحص النسجي للخصى وجودانكماش، وعدم الانتظام في ترتيب النبيبات المنوية وزيادة المساحات بين النبيبات، تغيرات كبيرة أيضا في النبيبات المنوية وزيادة المساحات بين النبيبات، تغيرات كبيرة أيضا في النبيبات المنوية وزيادة المساحات بين النبيبات، تغيرات كبيرة أيضا في النبيبات المنوية وزيادة المساحات بين النبيبات، تغيرات كبيرة أيضا في النبيبات المنوية وزيادة المساحات بين النبيبات، تغيرات كبيرة أيضا في النبيبات المنوية مع فقدان معظم طبقات الخلايا الظهارية ومليئة بالبقايا الخلوية، عملية تكويت الحيامن غير مكتملة، احتقان في الأوعية الدموية وعدد ضئيل جداً من خلايا ليدك. وعلاوة على ذلك، فقد بينت النتائج الدور الأيجابي المستخلص الكحولي لبذور الجرجير في تقليل حدة الأثار الضارة لكلوريد الكادميوم على الغدة النخامية، فضلاً عن أن عملية تكوين الحيامن قد كانت أكثر أو أقل اكثرار أو أقل اكتمالاً مع سمك النسيج الخلالي في معظم البيبات المنوية، عملية بالبقايا الخلوية، عملية بالبقاي الخلوية، عملية بالمان غير مكتملة، احتقان في الأوعية الدور الأيجابي المستخلص الكحولي لبذور الجرجير في تقليل حدة الأثار الضارة لكلوريد الكادميوم على الغدة النخامية، فضلاً عن أن عملية تكوين الحيامن قد كثن أكثر أو أقل اكتمالاً مع سمك النسيج الخلالي في معظم انبيبات المنوية. إذا يمكن أن نستنتج أن المستخلص الكحولي لبذور وربيستاكثر أو أقل اكتمالاً مع سمك النسيج الخلالي في معظم انبيبات المنوية. إذا يمكن أن نستنتج أن المستخلص الكحولي لبذور الجرجير يمتاك خصائص مصادة للأكسدة ضد الضرر الناجم عن كلوريد الكادميوم.

الكلمات المفتاحية: كلوريد الكادميوم، الغدة النخامية، الخصى، الجرجير، الجرذان.