The natural courses of keratometric, pachymetric and visual acuity outcomes during 1year follow up after corneal collagen cross-linking

Suzan Amana Rattan*, Mahir Kadhim Mutashar** * Al-Kindy Medical College, ** Eye Specialty Privet hospital Baghdad University Baghdad, Iraq (Received 30/ 9 /2015), Accepted 26 / 10 / 2015)

هدف الدراسة : لمعرفة نتائج التغييرات الحاصله في قراءات خارطة القرنيه وحدة البصر خلال سنه واحده من اجراء عملية تصليب القرنية للمرضى المصابين بتحدب القرنيه المتدهور <u>طريقة البحث</u>: اجريت عملية تصليب القرنية ل 45 عين ل 30 مريض وقد تم متابعة ومقارنة القراءات التاليه قبل العمليه وبعد مرور امريت عملية تصليب القرنية ل 45 عين ل 30 مريض وقد تم متابعة ومقارنة القراءات التاليه قبل العمليه وبعد مرور المريت عملية تصليب القرنية ل 45 عين ل 30 مريض وقد تم متابعة ومقارنة القراءات التاليه قبل العمليه وبعد مرور النتائج: قراءات درجة تحدب القرنيه، سمك القرنيه، نقاط الارتفاع الاماميه والخلفيه و حدة البصر. و 13 بعد مرور سنه وجدنا ان هناك تسطح بمقدار 2.12 وحدة بؤريه في بعد مرور سنه وجدنا ان هناك تسطح بمقدار 2.12 وحدة بؤريه في بعد مرور سنه وجدنا ان هناك تسطح بمقدار 5.12 وحدة بؤريه في بعد مرور سنه وجدنا ان هناك تسطح بمقدار 5.2 وحدة بؤريه في مدة البصر بانظاره قد تحسنت بمقدار خط واحد (1,80 لوحدة بؤريه في مدة البصر بدون نظاره تحسنت بمقدار 3.5 خطوط. مسك القرنيه الاقل المقاس بو اسطة جهاز القرنيه اقل مقدار 5,7 مايكر ومتر من السمك قبل العمليه. ونقاط الارتفاع الاماميه لم تحدث هناك اي تغير مؤثر ملحوظ ،بينما هناك زياده مؤثره احصائيا في نقاط الارتفاع الموض المراد م المعود بون يقل العمليه. مدة البصر بدون نظاره تحسنت بمقدار 3,3 خطوط. مسك القرنيه الاقل المقاس بو اسطة جهاز القرنيه اقل بمقدار 5,7 مايكر ومتر من السمك قبل العمليه.

<u>الاستنتاح</u>:عملية تصليب القرنيه عملية مؤثره في ايقاف وتقليل تدهور القرنيه المخروطيه وقد لاحظنا خلال سنة من المتابعه ان هناك تدهور في القراءات المقاسه خلال الشهر الاول بعد عملية تصليب القرنيه يتبعه تحسن ملحوظ من الشهر الثالث الى سنه بعد العمليه.

Abstract:

Background:

As photochemical reaction that can stiffen the cornea, CXL is the only promising method of preventing progression of keratectasia such as KC and secondary ectasia following refractive surgery. The aim of CXL is to stabilize the underlying condition with a small chance of visual improvement.

Setting: Lasik specialty center /Baghdad/Iraq.

Purpose: To show the sequences of changes in visual acuity and topographic outcomes during 1 year post CXL for patients with progressive Keratoconus.

Patients and methods:

CXL procedure was done for 45 eyes with progressive KC. The following parameters had been monitored pre operatively, 1, 3, 6 and 12 months postoperatively: K apex, K2, corneal thickness at thinnest location, anterior and posterior elevation points, BCVA and UCVA. Placido –Scheimpflug topography (Sirius) device had been used to monitor the corneal parameters of the study. One –way ANOVA and Paired sample T test was used for statistical analysis.

Results: At 1 year, an averages flattening of (**2.11 D**) diopter in K2 and (**1.88 D**) diopter in K apex were found. Mean BCVA improved by **1** line from (**0.18**) Log MAR to (**0.13**) Log MAR and mean UCVA improved by **3.5** lines from (**0.89**) to (**0.64**) log MAR. The corneal thickness at thinnest location was **5.71** Mm less than the baseline. All the above mentioned parameters showed a trend of worsening between the baseline and 1 month, and improvement

thereafter. We found no statistically significant changes in the anterior elevation points while the posterior elevation point changed (increased) significantly.

Conclusions: Corneal collagen cross-linking seems to be effective in decreasing progression of KC , with improvements in optical measures in many patients. Post operative parameters discussed within this review followed a seemingly reproducible trend in there natural course over 12 months .Generally, the trend that observed was immediate worsening between baseline and 1 month resolution at approximately 3 months, and improvement thereafter.

Key words: Keratoconus, collagen cross-linking, K apex: keratometric value at the apex of the cone, K2: the steepest simulated K reading.

Abbreviation: BCVA: best corrected visual acuity, UCVA: uncorrected visual acuity, KC: Keratoconus, CXL: collagen crosslinking.

Introduction:

Keratoconus is a degenerative, non inflammatory ectasia of the cornea with documented changes in the corneal epithelial basement membrane structure¹⁻³, in stromal composition, distribution collagen and organization leading to lamellar and /or fibrillar slippage²⁻⁵, in extracellular matrix component ³, and in keratocyte morphology and cell -matrix interactions $^{6-8}$. In addition, collagen loss, proteoglycan changes and up regulation of degenerative enzymes⁸ has been shown in KC, all these changes lead to biomechanical instability and make it a progressive disease.

Manifestations of the disease vary from slight irregular astigmatism to visual impairment secondary to corneal scarring. Progressive distortion and bowing of the cornea result in optical aberrations and in some cases inability to achieve functional vision 9 .

Treatment option of KC based on refractive correction with spectacles, contact lens , intracorneal ring implantation to correct astigmatism and restore visual acuity such modalities doesn't stop ectatic progression and further visual deterioration will ultimately necessitate corneal transplant in 10-20 % of cases¹⁰.

Corneal CXL using UV-A and riboflavin was first introduced by Wollensak et al. in 2003 as a method to halt progression of the disease.

The mechanism of CXL is that riboflavin as a photosensitizer which saturated cornea is exposed to UV-A light irradiation and excited into an activate state

generating some reactive oxygen species which lead to formation of covalent bonds between collagen molecules that increase the stiffness the cornea ^{11'}¹².

It had been estimated that CXL result in strengthening of the human cornea by 328.9%. A beneficial side effect of CXL in many patients is flattening and regularization of conic corneal shape which in turn can cause reduction of myopia and astigmatism¹³⁻¹⁶.

Given its relatively low treatment failure and complication rates , CXL has become widely accepted internationally ,as one of the front line treatment option for KC and postoperative ectasia .

The current study aimed to show the natural courses of keratometric, pachymetric and visual acuity outcomes during 1 year follow up after CXL.

Patients and methods:

Forty five eyes of 30 patients with progressive KC were enrolled in this prospective study; they were documented as having progressive KC as they had one or more of the following changes over 6 months period:

An increase of 0.5 diopter (D) or more in the steepest simulated K value (K2) ,an increase of 0.25 diopter (D) or more in the manifest spherical equivalent or an increase of 0.5 diopter (D) or more in the manifest cylinder and decrease in patient's visual acuity by 1 or more Log MAR lines.

For those under 20 years old no such documentation was required and they were considered as progressive solely on the basis

Vol.11 No.20

of their age as major determinant of KC progression.

All patient provided informed consent . Inclusion criteria:

1. Age from 11 to 40 years.

2. No corneal opacities or scaring on slit lamp

3. Pachymetry reading >400 Mm at thinnest point of the cornea as measured by the corneal topography.

Exclusion criteria:

1. Pregnancy or nursing

2. Background systemic disease such as diabetes or collagen tissue diseases.

3. Any other previous or current treatment(s) for keratoconus except contact lens.

4. Unwilling patient to enroll into the study.

The following parameters were examined preoperatively and at 1, 3, 6 and 12 months postoperatively :

UCVA, BCVA and topographic analysis by Scheimpflug-Placido corneal topography included: the steepest simulated keratometry (**K2**), apex keratometry (**K apex**), corneal thickness at thinnest (within 9 mm area) point of the cornea, anterior and posterior elevation points values.

CXL Treatment Protocol:

We treated all the 45 eyes using the surgical protocol first described by Wollensak et al ¹⁴. After application of topical anesthesia, mechanical debridement of corneal epithelium was performed over the central 9mm zone.

Initial loading dose of riboflavin (0.1 % in 20% Dextran T500 solution; PESCHKE Miditrade GmbH, Switzerland) by applying topical riboflavin in 2 -min interval during the initial 30 min. At conclusion of the

loading phase stromal riboflavin saturation was confirmed by slit lamp examination.

For those eyes with CCT <400 Mm after epithelial removal hypotonic riboflavin used (0.1% riboflavin in sterile water; PESCHKE hypotonic) it was installed each 10 -s intervals over 2-min session and can repeated until US pachymetry at thinnest location measured 400 Mm .Once adequate thickness confirmed corneal treatment zone was exposed to UVA source emitting selective WL of 365 nm at irradiance 9mW/cm² for 10 minutes (PESCHKE Miditrade CCL-VARIO Cross-linking).

At the end of treatment antibiotic-steroid; tobramycin-dexamethasone eye drops (tobradex) installed before placement of bandage contact lens which was removed at 5^{th} post-operative day .While the antibiotic-steroid eye drop continues for 2 weeks 4 times daily.

Statistical analysis:

Statistical data are presented as mean \pm SD. Statistical analysis was performed using Minitab17. P value less than 0.05 was considered to be of significance. Preoperative (baseline) and postoperative parameters were compared by using Oneway ANOVA, then the baseline and the 12 months outcome parameters compared by using paired -T- test.

<u>Results:</u> Demographics: forty-five eyes of 30 patients were enrolled in this study .Out of 30 patients: 17 were female and 13 were male .The mean age of the patients was 25.26 ± 6.11 (range 11 to 40 years): Table 1 showed the patients preoperative and postoperative parameters.

Table 1 : visual acuity and topographic parameters at baseline and during follow- up							
parameters	baseline	1 month	3 months	6 months	12 months		
K apex(D)	53.30±6.26	54.46±7.08	52.39±6.90	51.70±5.68	51.40±5.55		
K2(D)	49.06±3.56	50.12±3.73	48.04±3.80	47.32±3.88	46.94±3.83		
Pachymetry(Mm)	469±30.72	441.82±34.02	456.65±31.94	462.39±29.24	463.29±30.02		
Ant.elevation (Mm)	34.17±13.61	34.75±14.74	34.70±14.23	34.80±15.20	34.23±13.55		
Post.elevation(Mm	74.11±25.71	78.81±23.44	78.99±.24.45	80.82±25.66	80.39±24.33		
UCVA (Log MAR)	0.89±0.58	1.08±0.54	0.81±0.52	0.68±0.45	0.64±0.43		
BCVA (Log MAR)	0.18±0.21	0.37±0.23	0.19±0.20	0.15±0.18	0.13±0.17		
K apex :keratometric value at apex of the cone ,K2: steepest simulated k, pachymetry: thickness at thinnest corneal location, BCVA: best corrected visual acuity, UCVA: un corrected visual acuity							

AL-(Qadisi	ya Medic	al Journal	
------	--------	----------	------------	--

Vol.11 No.20

Topographic outcomes:

Keratometric data that collected by Scheimpflug-Placido topography across all time period (baseline, 1 month,3 months,6 months and 12 months) included K apex and K2.

We noticed a statistically significant changes K apex and K2 during the whole follow up period P value 0.005, 0.001 respectively.

A significant steepening in K apex and K2 at 1 month post CXL by 1.16 D and 1.06 D respectively with p value(<0.005) for both. This steepening succeeded by significant keratometric flattening between the study interval 1 to 3 months,3 to 6 months and 6 to 12 months.

The mean flattening of K apex at 12 months post CXL was 1.88 D which was statistically significant reduction (p value =0.000).

While the mean flattening of K2 at 12 months post CXL was 2.11 D which was statistically significant reduction p value=0.000.

The natural course in keratometric values can be shown in figures 1 and 2

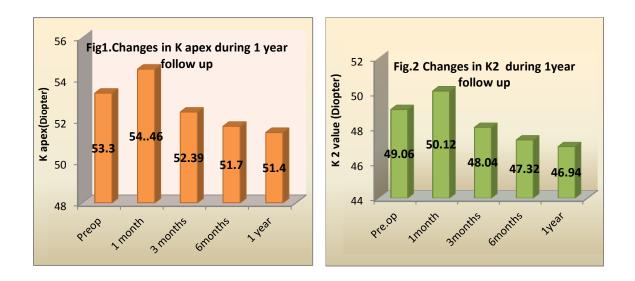

Corneal thickness outcomes:

A statistically significant thinning (P value =0.000) was found at 1 month which was followed by a meaningful corneal thickening was observed between 3 and 6 months (p=0.001)

While no statistical significant difference in pachymetry at interval between 6 to 12 months (p value=0.17).

It was noticed that pachymetry data at 1 year remained slightly decreased compared to the base line pachymetry (p value 0.000).

The trend of natural pachymetry course can be seen in figure3.

AL-Qadisiya Medical Journal Vol.11 No.20

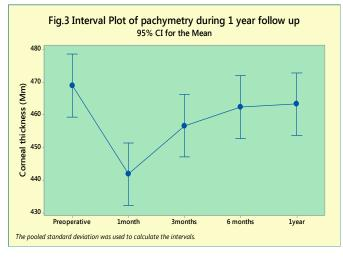

Elevation points changes:

Anterior elevation point values at 1 year not changed significantly (p value =0.142) from the baseline while the posterior elevation points changed significantly (increased) with p value=0.000

Visual acuity outcomes:

The mean BCVA improved by (1 line) from 0.18 Log MAR at baseline to 0.13 log MAR at 12 months post CXL. Which reached a statistical significance p value =0.001.

MAR at 12 months (P= 0.000) post CXL.

The time course of UCVA mirrored the trend of BCVA, where a statistical significant worsening at 1month (p = 0.000) followed

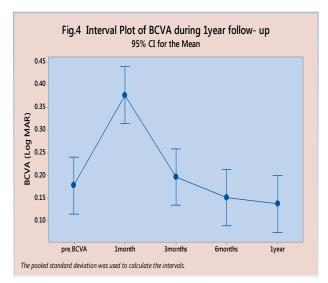

A review of BCVA time course (fig.4) showed a statistically significant worsening (2 lines decrease) at 1month (p =0.000) followed by significant improvement between study intervals 3 to 6months (p =0.000) and 6 to 12 months (p =0.013).

There was an average (3.5 lines) lineimprovement in UCVA from 0.89 log MARatbaselineto0.64Log

by improvement thereafter as figure 5 showed

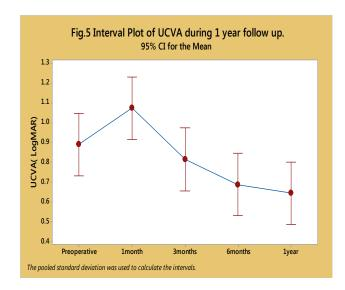

2015

Vol.11 No.20

Discussion:

Though not approved by FDA in the United States, corneal collagen-cross linking, internationally, has emerged as a frontline treatment option for KC and ectasia, particularly patients in those with documented disease progression. Corneal collagen-cross linking has been purported to enhance corneal biomechanics¹³,¹⁷ and stabilize these corneal ectatic disorders with good safety profile14.12.18.19

Improvement in topographic , visual , refractive and aberrometric parameters have also been reported ;notwithstanding ,continual disease progression and further loss of vision have been observed in some patient after CXL treatment.^{15'16' 20- 22}

According to the results of the current study an average of (2.11 D),(1.88 D) flattening in K 2 and K apex respectively were found at 1year.Ourfinding support findings of other studies that also have reported K apex flattening ranging from 1.42 to 2.01 $\dot{D}^{14'}$ 16'23.

While monitoring the course of postoperative keratometric responses in this study, we further observed a trend of significant steepening in K2 and K apex at 1month that was succeeded by significant flattening between 1 to 3 months, 3 to 6 months and 6 to 12 months. This is in agreement with findings reported by Raiskup –Wolf et al .¹⁶, and Caporossi et al ²². Who described continual flattening of K values even beyond 1 year and in contrast to result reported by Chang CY et al ²⁴ who described no further changes in k readings after 6months.

Visual acuity outcomes: Clinical studies have shown that CXL may

also ameliorate VA in addition to topographic and aberrometric outcomes $1^{6^{\circ}2^{0^{\circ}}}$

Changes in visual outcomes were carefully documented over time because a comprehensive understanding of postoperative time course in visual responses will greatly help physicians in setting realistic patient expectations after CXL.

The time courses of UCVA and BCVA mirrored each other; again, both followed a

similar trend as other postoperative parameters discussed earlier .Worsening in VA can be observed at 1month;thereafter ,a trend of significant improvement was observed between 1 to3 months,3 to 6months and 6 to 12 months thus we found continual improvement after 1month post CXL treatment.

Corneal thickness:

Progressive corneal thinning has generally been regarded as a sign of worsening in keratectatic diseases, and yet, such events have been described in many cases after CXL treatment ^{19'20'22'25}.

Therefore understanding the natural history of corneal pachymetry after CXL can serve as foundation for proper evaluations of this procedure's efficacy and safety.

The natural course of the pachymetric changes across the 12months corresponded well with the time courses of corneal haze :significant thinning between base line and 3 months with significant improvement between 3 to 12 months ;however, pachymetric data at 1 year still remained lower than the baseline .The underlying mechanisms of corneal thickness changes in its postoperative course are yet unclear but it attributed to corneal demay be epithilization that was performed during the procedure, postoperative operative keratocyte apoptosis and structural changes in collagen fibrils and extracellular matrix²⁶.

Our result similar to that conducted by Caporossi et al .²² and Chang CY et al ²⁴.

Topographic analysis of anterior elevation points values showed no significant change but the posterior elevation points values changed significantly (increased) provided that the elevation data gained by the optical devices may not be reliable after CXL procedure .The corneal haze and demarcation line present after the procedure may disturb data acquisition by the instrument as Koller et al ^{'25' 27} had shown.

These data acquisition artifacts may also affect pachymetric measurement as well. Beside, US pachymetry in these instances, is not absolutely valid as thickness measurements are questionable in moderate and sever KC which had been shown in various studies.^{25'28'29}

Our results in topographic analysis of the elevation points post CXL support the results of Mirzaei M et al. ³⁰ while Grewal et al ³¹. didn't observe significant changes in anterior or posterior elevation points.

Conclusions :to conclude, from our study, we reached an understanding that CXL provides a new hope for patients with progressive KC. There is increases evidence that CXL not only halt the progression in the keratoconic eye by corneal tissue strengthening, but also improve visual outcomes.

Recommendations: CXL is the only treatment aimed to the original pathology in these patients; thus, we think that it should be performed as a standard treatment for all cases provided following the exclusion criteria mentioned before .As proved by our study visual acuity and corneal shape still didn't reach the normal standards; we thus recommended combining CXL with other procedures such as corneal ring insertion or newly arouse topography-guided the photorefractive keratectomy with CXL according to need. A longer duration of follow- up is recommended for any further studies, which will help further validate the results.

References:

1.Tuori AJ,Virtanen I,Aine E, et al. The immunohistochemical composition of epithelial basement membrane in Keratoconus . Curr Eye Res.1997; 16: 729-801.

2.Cheng EL,Maruyama I,Sundar Raj N, et al. Expression of the type XII-collagen and hemi desmosome-associated protein in Keratoconus corneas. Curr Eye Res.2001; 22: 333-340

3. Kenney MC , Nesburn AB,Burgeson RE, et al .Abnormalities of extracellular matrix in Keratoconus corneas.Cornea.1997;16:345-351.

4. Daxer A, Fratzel P, et al .Collagen fibril orientation in the human corneal stroma and its implication in Keratoconus. Invest Opthalmol VisSci .1997; 38 :121-129.

5. Rander W, Zehetmayer M, Skorpik C, et al. Altered organization of collagen in the apex of the Keratoconus corneas .Ophthalmic Res .1998; 30: 327-332.

6. Kaldawy RM, Wagner J, Ching S, et al .Evidence of apoptotic cell death in Keratoconus. Cornea .2002; 21:206-209. 7. Rock ME, Moore MN, Anderson JA, et al. 3-D computer model of human keratocyte .CLAO J.1995;21:57-60.

8. Yue BY, Baum JL, Smith BD, et al. Identification of collagens synthesized by culture of normal human corneal and Keratoconus stromal cells. Biochim Biophys Acta.1983; 755: 318-325.

9.Caporossi A, Biaocchi S, Mazzota C, Traversi , Caporossi T, et al .Para surgical therapy for Keratoconus by riboflavin –ultraviolet light A rays induced cross- linking of corneal collagen : preliminary refractive results in an Italian study. J Cataract Refract Surg 2006; 32(5):837-845.

10. Goldich Y, Barkana Y, Wussuku Lior O, et al. Corneal collagen cross linking for treatment of progressive Keratoconus: 3- year prospective outcome. Can J Ophthalmol 2014; 49:54-59.

11. Raiskup F, Spoerl E.et al. Corneal crosslinking with riboflavin and ultraviolet A. I.Priceples.Ocul Surf 2013; 11(2):65-74.

12.McCall AS, Kraft S, Edelhauser HF, Kidder GW, Lundquist RR, et al .Mechanisms of corneal tissue cross- linking in response to treatment with topical riboflavin and long –wave ultraviolet radiation(UVA).Invest Opthalmol VisSci 2010;51(1):129-138.

13.Wollensak G,Spoerl E,Seiler T, et al. Stress-Strain measurements of human and porcine corneas after riboflavin –ultraviolet –A-induced cross linking .J Cataract Refract Surg .2003 ;29:1780-1785.

14. Wollensak G , Spoerl E ,Seiler T, et al. Riboflavin/ultraviolet -A-induced collagen crosslinking for treatment of Keratoconus. Am JOphthalmol.2003; 135:620-627.

15. Hersh PS, Greenstein SA, Fry K, et al. Corneal collagen cross linking for Keratoconus and keratectasia: 1 year results .J Cataract Refract Surg .2011;37: 149-160.

16. Raiskup-Wolf, Hoyer A, Spoerl E, et al. Collagen crosslinking with riboflavin and ultraviolet-Alight in Keratoconus: long term results. J Cataract Refract Surg .2008; 34:796-801.

17.AhearneM,YangY ,Then KY, et al .Nondestructive mechanical characterization of UVA/riboflavin cross linked collagen hydrogel .Br .J Ophthalmol 2008;92:268-271 .

18.Hafezi F ,Kanellopoulos J,Wiltfang R, et al. Corneal collagen crosslinking with riboflavin and ultraviolet A to treat keratectasia after Laser in situ keratomileusis . J Cataract Refract Surg2007;33: 2035-2040.

19. Vinsiguerra P, Camesasca FI, Albe E, et al. Corneal collagen crosslinking for ectasia after excimer laser refractive surgery:1-year results .J Refract Surg 2010;26 :486-4978.

20. Vinsiguerra P ,Albe E, Trazaa S, et al. Refractive, topographic ,tomographic, and aberrometric analysis of keratoconic eyes undergoing corneal crosslinking .Ophthalmology 2009;116:369-378.

2015

21.Koller T ,Mrochen M, et al. Complication and failure rates after corneal crosslinking J Cataract Refract Surg 2009;35:1358-1362.

22. Caporossi A, Mazzotta C, Baiocchi S, et al .Long term results of riboflavin ultraviolet A corneal collagen crosslinking for Keratoconus in Italy :The Siena Eye Cross Study .Am J Opthalmol 2010;149:585-593.

23. Greenstein SA, Fry KL, Bhatt J ,et al .Natural history of corneal haze after corneal collagen crosslinking for Keratoconus and corneal ectasia. : Scheimpflug and biomicrscopic analysis. J Cotaraet Pofraet Surg 2010; 36: 2105-2114

Cataract Refract Surg 2010; 36: 2105-2114.

24. Chang CY , Hersh PS et al .Corneal collagen cross linking :A Review of 1 Year outcomes. Eye and Contact Lens 2014; 40: 345-352 .

25. Koller T, Iseli HP, Hafezi F , et al .Scheimpflug imaging of corneas after cross-linking. Cornea 2009; 28 :510-515.

26.Krantiz K ,Kovacs I,Mihaltz ,et al .Corneal changes in progressive Keratoconus after crosslinking assessed by Scheimpflug camera .J Refract Surg 2012;28:645-649.

27. Koller T , Pajic B Vinciguerra P, Seiler T et al. Flattening of the cornea after collagen crosslinking for Keratoconus .J Cataract Refract Surg 2011; 37: 1488-1492.

28. Gherahel D, Hosking SL, Mantry S, Naroo SA, et al .Corneal pachymetry in normal and Keratoconus eyes. Orbscan II versus ultrasound . J Cataract Refract Surg 2004; 30:1272-1277.

29. Ucakhan OO, Ozakan M, Kanpolat A et al. Corneal thickness measurements in normal and keratoconic eyes: Pentacam comprehensive eye scanner versus non contact specular microscopy and ultrasound pachymetry. J Cataract Refract Surg 2006;32: 970-977.

30. Mirzaei M , Mortazavi SZ, Taheri N ,Najafi A, at al. Effect of collagen crosslinking on corneal Optical and Topographic Characteristics in Progressive Keratoconus. Adv Ophthalmol Vis Sys 2015 ; 2:43-48.

31. Grewal DS ,Brar GS ,Jain R, Sood V,Singla M ,et al .Corneal collagen crosslinking using riboflavin and ultraviolet- A light for Keratoconus :one –year analysis using Scheimpflug imaging 2009;35:425-432.