Histopathological study of cecal tonsils in broilers exposed to heat stress after treatment with lactobacillus acidophilus

Balqees, H. A.; Ebtasam, J. A. and Nawals, J.

Department of Pathology and Poultry Disease, College of Veterinary Medicine, Baghdad

University, Iraq.

E-mail: <u>lbc_lg@yahoo.com</u>

Accepted: 02/04/2015

Summary

This study was designed to investigate the effect of Lactobacillus spp on the histology of cecal tonsils in broiler chicks exposed to heat stress. eighty broiler chicks were divided randomly into four groups equally and treated as follows: 1st group was administred orally with 1×108/0.1 CFU/ml of (L.B.) at one day old, 2nd group was treated as 1st group but at 21 days old, and 3rd group (control positive), all three groups were exposed to heat stress (38-40C°) for period 10 days for three hours continuously, 4th group (control negative) was kept under natural condition. Organ samples from cecal tonsils were taken for histopathological test after 48 hrs., 120 hrs. and 240 hrs. of exposure to heat stress. The result revealed that most important lesions in 3rd group occur after 48 hrs. Cellular debri and marked cellularity (inflammatory cell) occur after 120hrs. was vacculation and degeneration of epithelial layer cell. While the first 1st group after 48 hrs. showed moderate cellularity, after 120 hrs. showed marked lymphocyte proliferation and after 220 hrs. Increased goblet cell in the epithelial cell and 2nd group showed after 48 hrs. mild cellarity of lamina properia, and after 120 hrs. showed moderate lymphocytic hyperplasia. In conclusion exposure to heat stress caused destructive lesion in the cecal tonsil especially after 48 hrs. and 120 hrs. and gave lactobacillus acidophilus at 21 days more effective that at one day in reducing the effect of heat stress on histology of cecal tonsils.

Keywords: Cecal tonsils, Broilers, Heat stress, Lactobacillus acidophilus.

Introduction

Heat stress is a common wide problem in poultry production, high temperature reduce feed intake, body weight gain and increased feed conversion ratio (1). Heat stress decreased the immune response and ratio of bursa, thymus and spleen to body weight of the birds (2). Antibody response also reduged as well as phagocytic ability of macrophage in broiler under heat stress (3 and 4). Use of vitamin C and E with selenium (5 and 6), antibiotic and probiotic (7) as additives in feed was aimed to reduce the heat stress in the birds, the evidence is presented showing that treatment with probiotic protection occurs whether the disease is induced by an nutritional environmental. microbial or stresses (8). Probiotics are defined as live microorganisms (Lactobacillus like acidophilus) when administrated in adequate amounts confer a healthy effect on the host through improvements to the intestinal microbial balance (9), improve immunity; live weight gain, rates of feed conversion and decreased mortality of broiler (10 and 11). The

intestinal microbiota is in constant contact with cells of gut associated lymphoid tissue (GALT), which includes professional antigen_ presenting cells, B-cells, T-cells and intestinal epithelial cells. In the case of the chicken, cecal tonsils are the major lymphoid tissues within the GALT, they are located at the proximal region of the cecum (12) chicken cecal tonsils contain germinal centers and IgA, positive B-cells (13) The interaction of cells from the GALT with commensal bacteria is thought to be critical for establishment and maintenance of intestinal homeostasis.In this study, the aim was to determine the probiotic (lactobacillus acidophilus) effect and heat stress on the histology of cecal tonsils of broiler in different periods.

Materials and Methods

The experiment was carried out in the poultry house of Pathology and Avian diseases department/ College of Veterinary Medicine/ University of Baghdad. Poultry house was cleaned and disinfected before chicks admittance, chicks were provided with free access to water and feed. *Lactobacillus acidophilus* isolate was obtained from College of Agriculture/ University of Baghdad; Dr. Bushra Saady with concentration $1 \times 10^8/0.1$ CFU and gavages (1ml) into crop.

Eighty one day old Rose broiler chicks from a commercial broiler breed (Rose, Jordan origin) were divided randomly into four groups 20 chicks to each one as following: 1st group was given Lactobacillus acidophilus in one day old only, 2nd group was given Lactobacillus acidophilus in 21 days old only, 3rd group was not given Lactobacillus acidophilus but this group and the groups 1st and 2nd were carried out under heat stress condition (38-40 C°) for 3 hrs. in a day for long a period of 10 days, starting in 21 day old, 4th group was given normal saline (-ve control). Specimens were taken from internal organs including cecal tonsils after (48 hrs., 120 hrs. and 240 hrs.) after exposure to heat stress. These tissues were fixed into 10% buffer formaldehyde solution immediately after removal. The processing was routinely done and then slides were stained with H and E stain (14 and 15) and histopathological changes were observed under light microscope.

Results and Discussion

The histopathological changes in the cecal tonsils occur after 48, 120 and 240 hrs. of exposure to heat stress for all groups of this study, In 1st group after 48 hrs. the section showed moderate inflammatory (mononuclear) cells infiltration in the subepithelial layer. (Fig. 1). After 120 hrs., the section showed marked lymphocyte proliferation in the submucosa (Fig. 2) and after 240 hrs. it showed moderate cellularity with increase goblet cells in the epithelial layer (Fig. 3). In 2nd group after 48 hrs. showed mild cellularity of lamina properia (Fig. 4). After 120 hrs. showed moderate lymphocyte hyperplasia in the lamina propria (Fig. 5), while after 240 hrs. no clear lesion was seen. (Fig. 6). In 3rd group (control positive) after 48 hrs. was cellular debris in their lumen and marked cellularity of the lamina properia with vacculation of lining epithelial cells (Fig. 7) after 120 hrs. showed inflammatory cells infiltration in the subepithelial layer with vacuolar degeneration of epithelial layer cells (Fig. 8).

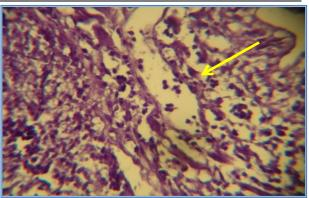

Figure, 1: Cecal tonsil of 1^{st} group after 48hr heat exposure shows moderate mononuclear cells infiltration in the subepithelial layer (H and E stain 400X).

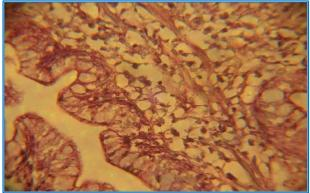

Figure, 2: Intestine of 1^{st} group after 120hrs. heat exposure shows marked lymphocytes proliferation in the submucosa (H and E stain 400X).

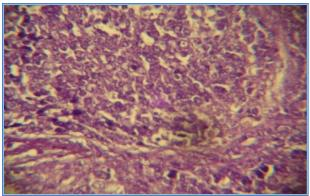

Figure, 3: Cecal tonsil of 1st group after 240 hrs. heat exposure showed moderate cellularity in lamina propria (H and E stain 400X).

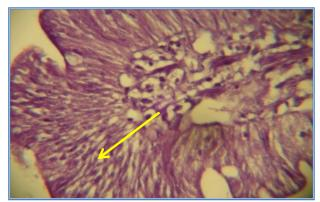

Figure, 4: Intestine of 2nd group after 48hrs. heat exposure showed mild cellularity of the lamina propria (H and E stain 400 X).

2015

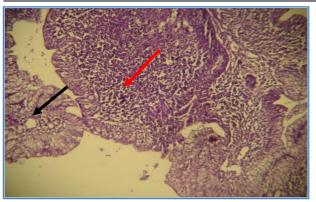

Figure, 5: Intestine of 2ndgroup after 120hrs. heat exposure showed moderate lymphocytic hyperplasia in the sub - epithelial layer (---->) and moderate cellularity of lamina propria (---->) (H and E stain 100X).

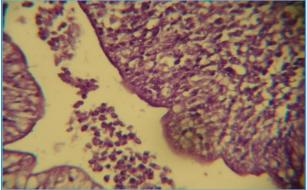

Figure, 6: Intestine of 2nd group after 240hrs. heat exposure no clear lesion seen. (H and E stain 400X).

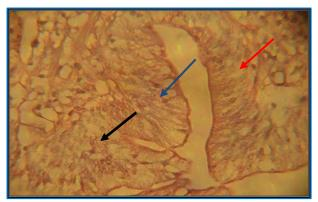

While after 240 hrs. it showed increased cells infiltration mononuclear in the subepithelial layer and hyperplasia of epithelial cell and marked cellularity of lamina propria (Fig. 9). The 4th group (control negative) revealed no clear lesion (Fig. 10). Present result Indicated that the effect of heat stress was seen in 3rd group (control positive) after 48hr and 120 hrs.of exposure to heat stress by presence of cell debris, vacculation

and degeneration of epithelia cells and these effect result from that the heat stress reduced blood flow to the periphery resulting in local deprivation of oxygen and energy (16), While after 240hrs. it showed increased mononuclear cells infiltration in the subepithelial layer and hyperplasia of epithelial cell and marked cellularity of lamina propria (Fig. 9).

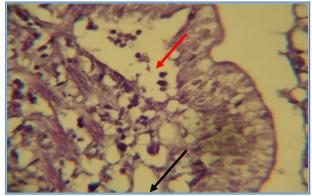

Figure, 8: Histological section in the intestine of 3rd group after 120hrs. heat exposure (\longrightarrow) shows inflammatory cells infiltration in the subepithelial layer (\longrightarrow) with vacuolar degeneration of epithelial layer cell. (H and E stain 400X).

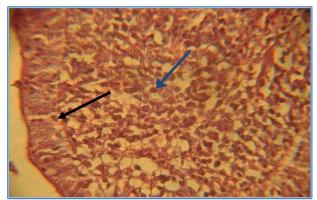

Figure, 9: Intestine of 3rd group (control positive) after 240hrs. heat exposure showed(-->)marked mononuclear cell infiltration in the sub epithelial layer and around mucosa gland which showed of epithelial lining cell and marked cellularity of hyperplasia Lamina propria (--->) (H and E stain, 400X).

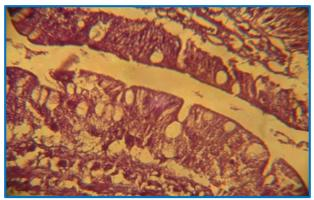

Figure 10: Intestine of 4th group (control negative) revealed no clear lesion. (H and E stain, 400X).

The 4th group (control negative) revealed no clear lesion (Fig. 10). Present result Indicated that the effect of heat stress was seen in 3rd group (control positive) after 48hr and 120 hrs.of exposure to heat stress by presence of cell debris, vacculation and degeneration of epithelia cells and these effect result from that the heat stress reduced blood flow to the periphery resulting in local deprivation of oxygen and energy (16), this deprivation generates reactive oxygen spegies with in gut cell leading to impaired cell strugture and membrane integrity. Also these result linking to reduged level of thyroid hormones during heat stress are believed to have enterotrophic effect (17) the above lesion was not presented and 2nd groups and this reflected in 1st of given probiotic protective effect lactobacillus acidophilus at one day old and 21 days old improvement or protected the epithelial lining from effect of heat stress and this may be attributed to the increased circulating level of thyroid hormone (18), activation of cell mitosis (19) and increase vascularity of villi in response to the intestinal microbes (20). Stress induced damage to the intestinal mucosa releases pro-inflammatory cytokines leading towards proliferation (21), and infiltration of more inflammatory cells.

In the present study there was marked cellularity and infiltration of inflammatory cell in all period in 3rd group while in 1st group there was mild cellularity and reduction in an inflammatory response triggered by heat stress and this result may be attributed to probioticsinduced reduction in the level of proinflammatory cytokines (21) and this more pronounced after 48 hrs. also the result revealed increase goblet cells in the epithelial layer of cecal tonsils of 1st group compared with 3rd group the goblet cells acts as a barrier between luminal pathogens and under lying vascular supply (22). The heat stress-induced perturbation in the integrity of intestinal epithelium reduces its protective function by loss of mucus producing (goblet cell). The observed increase in goblet cell due to supplementation of probiotic (lactobacillus) can be attributed to their mucin gene regulation acceleration of differentiation and immunostimulatory effect of probiotics (23), the results observed lymphocytic hyperplasia in the subepithelial layer of 2nd group after 120 hrs. compared with 3rd group (control positive) result from the gut colonization by lactobacillus which lead to develop gut associated lymphoid tissue by activation of lymphocyte (24), and probiotic stimulate aprotective immune response sufficiently to enhance resistance to microbial pathogen (25), while in 3rd group exposure to heat stress showed reduced lymphocyte with vaculation and degeneration of lymphocyte specially after 48 hrs. and 120 hrs. These were related to that heat stress stimulates the release corticosteron initated lipid peroxidation and in cell membrane of T and B lymphocyte (26). These result agree with (27) who found that dietary supplementation of lactobacillus may be helpful in alleviation some of the detrimental effects of heat stress on microsturture of the broiler gut. From these results we may conclude that heat stress cause sever histopathological changes after 48 hrs. and 120 hrs. in the cecal tonsil, and giving lactobacillus at 21 days old reduced these effect and activation of the lymphocytic tissue in the cecal tonsils, and in less degree giving lactobacillus at one day old reduced effect of heat stress by increasing goblet cell.

References

- 1. Viola, H. (2009). Management of laying hens to minimized heat stress. Lohmon information, 44(1): 16.
- Naseem, M. T.; Shamoon, M.; Younnus, I.; Zafar, Ch.; Aamir, G.; Asim, A. and Akhter, S. (2005). Effect of potassium chloride and sodium bicarbonate supplementation on theromotolerence of broiler exposed to heat stress. Int. J. Poult. Sci., (4): 891-895.
- 3. Quinteiro Fulho, W. M.; Ribeiro, A.; Ferraz de Plula, V.; Pinheiro, M. L.; Sakai, M.; As, L. R.; Ferreia, A. J. and Palermo Neto, J. (2010). Heat stress impairs performonce parameters, induces intestinal injury, and decrease macrophage activity in broiler chickens. Poult. Sci., 89: 1905-1914.
- **4.** Al Ghamdi, H. Z. (2008). Effects of commulative heat stress on immunoresponse in broiler chickens reared in closed system. Intl. J. Poult. Sci., 7(10): 964-968.
- 5. El Iraqi, G. K.; Abdelgawad, M. E.; Ibrahim, M. H. and EL Sawe, E. A. (2013). Effects of

Gingko Biloba, Dry peppermint and vitamine C as Anti-stress on broiler Welfare during Summer heat stress. Glob. Vet., 10(7): 770-778.

- El Habbak, M. M.; El Ghamry, A. A., El Mallah, M. G.; Younis, H. H. and El Komy, M. E. (2011). Influence of dietary vitamine E and C supplementation on performance and some metabolic response of broiler chicks subjected to heat stress. World J. Agricul. Sci., 7(3): 258-269.
- 7. Al Daraji, J. H. (2013). Effects of liquorice extract, probiotic, potassium choride and sodium bicarbonate on productive performance of broiler exposed to heat stress. Intl. J. Adv. Res., 1: 172-180.
- 8. Dunham, H. J.; Casas, J. A.; Endes, F. W. and Parkhutst, C. R. (1998). Avian growth depression in chickens induced by environmental, microbiological or nutrientional stress in moderate by probiotic administration of Lactobacillus reuteri, biosci, Micro., 17: 133-139.
- Luciana, K. O.; Marcelo, B.; Elis Regina, G. and Maria, L. (2012). Variation on the efficiency of probiotic in poultry, probiotic in animal, Prof. Everlon Rigobelo (Ed.), ISBN: 978-953-51-6777-4, In Techy DOI: 10.5772/ 50058. Available from: <u>http://www.Intech</u> <u>open.Com/books/probioticinanimal/variation-on</u> <u>-the efficiency-of probiotic-in-poultry.</u>
- **10.** Toms, C. and Powvie, F. (2001). Control of intestinal inflammation by regulatory T-cells. Microb. Infect., 3: 929-935.
- **11.** Midilli, M.; Alp, M. and Turan, N. (2008). Effects of dietary probiotic and prebiotic supplementation on growth, performance and serum IgG concentration of broilers, South Africa J. Ani. Sci., 38: 21-27.
- **12.** Bashiro, E.; Sklon, D. and Fried man, A. (2005). Impaired immune responses in broiler hatching hindgut following deleyed access to feed .Vet. Immun. Pathol., 105: 33-45.
- **13.** Bar shira, E.; Sklan, D. and Friedman, A. (2003). Establishment of immune competence in the avian GALT during the immediate post-hatch period. Dev. Comp. Immunol., 27: 147-157.
- 14. Luna, L. G. (1968). Mannal of histologic staining methods of the armed force institute of pathology "3rd Ed. McGram. Hill, New York.

- **15.** Aiken, I. and Survanshe, B. (1976). A procedure for location and removal of the lacrimal and Harderian glands of avian species. Bioch. Physi. 53: 193-195.
- 16. Cornje, P. B. (2007). Gut health, osmoregulation and resilience to heat stress in poultry, Australian Poultry Science Symposium. 9-13 Available at: http:// firefly.
- 17. Sohail, M. U.; Ijaz Yousaf, M. S.; Ashraf, K.; Zaneb, H.; Aleem, M. O. and Rehman, H. (2010). Alleviation of cyclic heat stress in broilers by dietary supplementation of mannan-oligosaccharide and Lactobacillus based probiotic dynamics of cortisol, thyroid hormones, cholesterol, C-reactive protein and humoral immunity. Poul. Sci., 89: 1934-1938.
- **18.** Awad, W. A.; Ghareeb, K.; Abdel-Raheems and Bohm, J. (2009). Effects of dietary inclusion of probiotic and symbiotic on growth performans organ weights, and intestinal histomorphology of broiler chickens. Poul. Sci., 88: 49-55.
- **19.** Holdar, S.; Ghosh, T. K. and Toshiwati Bedfor, M. R. (2011). Effects of yeast protein concentrate on production performance of broiler chickens exposed to heat stress and challenged with *Salmonella enteridis*. Anim. Feed Sci. Tech., 169: 61-71.
- 20. Quinterio Filho, W. M.; Riberio, A.; Ferraz depaula, V.; Mpinheiro, L.; Sakai, M.; Sa, L. R. M.; Ferreria, A. J. P. and Palermo-Neto, J. (2010). Heat stress impairs performance parameters induces intestinal injury and decreases macrophage activity in broiler chickens. Poul. Sci., 84: 1905-1914.
- **21.** Isolauuri, E.; Sulas, Y.; Kaukaanpaa, P.; Arvilommi, H. and Salminen, S. (2001). probiotics effects in immunity. The Am. J. Clin. Nutr., 73: 444-450.
- **22.** Sansonetti, P. (2004). War and peaca at mucosal surfaces, Nature Revi. Immunol., 4: 953-964.
- **23.** Baurhoo, B.; Philli, L. and Ruiz feria, C. A. (2007). Effects of purified linging and mannon oligosaccharides on intestinal integrity and microbial pepulation in the ceca and litter of broiler chickens. Poult. Sci., 87: 1734-1741.
- 24. Jaafar, S. N. (2013). Histological changes of broiler after treated with Lactobacillus

acidophilus under heat stress. Anbar J. Vet. Sci., 6(1): 163-171.

- **25.** Brisbin, J. T.; Parvizi, P. and Sharif, S. (2010). Effects of Lactobacillus on cytokine expression by chicken spleen and cecal tonsil cell. Clin. Vaccine immunol., 17: 1337-1343.
- **26.** Sahin, K. and O. Kucuk, (2003). Heat stress and dietary vitamin supplementation of poultry diets. Department of animal nutrition and nutritional diseases, school of veterinary

medicine, university of firat, Elazig. 23119: 37.

27. Ashraf, S.; Zaneb, H.; Yousaf, S. M; Ijaz, A.; Solail, U. M.; Muti, S.; Usman, M. M.; Ijaz, S. and Rehman, H. (2013). Effects of dietary supplementation of prebiotics and probiotics on intestinal micro architecture in broilers reared under cyctic heat. J. Ani. Physi. Anim. Nutr., 94: 68-73.

دراسة نسجية مرضية للوز الاعورين في دجاج اللحم بعد تعريضه للعصيات اللبنية والاجهاد الحراري بلغي ونوال صالح جعفر

فرع الامراض وأمراض الدواجن، كلية الطب البيطري، جامعة بغداد، العراق. مط بانديس R معني مطعين ما ما يانديس R

E-mail: <u>lbc_lg@yahoo.com</u>

الخلاصة

اجريت الدراسة لمعرفة مدى تأثير العصيات اللبنية والاجهاد الحراري على نسيج لوز الاعورين في افراخ دجاج اللحم، حيث استعملت ثمانين فرخة قسمت عشوائيا الى اربعة مجاميع كالاتي: المجموعة الاولى اعطيت العصيات اللبنية بجرعة (⁸01×1) (CFU/ml) فمويا، المجموعة الثانية اعظيت كالمجموعة الاولى ولكن بعمر 21 يوم. المجموعة الثالثة اعتبرت مجموعة سيطرة موجبة، افراخ المجاميع الثلاثة عرضت الى الاجهاد الحراري (38-40 م⁰) لفترة ثلاث ساعات متواصلة لكل يوم ولمدة عشرة ايام موجبة، افراخ المجاميع الثلاثة عرضت الى الاجهاد الحراري (38-40 م⁰) لفترة ثلاث ساعات متواصلة لكل يوم ولمدة عشرة ايام موجبة، افراخ المجاميع الثلاثة عرضت الى الاجهاد الحراري (38-40 م⁰) لفترة ثلاث ساعات متواصلة لكل يوم ولمدة عشرة ايام منذ عمر ثلاثة اسابيع، المجموعة الرابعة اعتبرت سيطرة سالبة وضعت في ظروف طبيعية اخذت عينات من لوز الاعورين ما حروي نفي المحص النسجي بعد 48 و 120 و 240 ساعة من التعرض الى الاجهاد الحراري وقد اظهرت النتائج ان من اهم الافات للجراء الفحص النسجي بعد 48 و 200 و 240 ساعة من التعرض الى الاجهاد الحراري وقد اظهرت النتائج ان من اهم الافات وفوي لطبقة الخلايا الظهارية. بينما اظهرت المحموعة الأولى بعد 88 ساعة وجود زيادة ما لافات وخوي لطبقة الخلايا الظهارية. بينما اظهرت المجموعة الأولى بعد 88 ساعة وجود زيادة متوسطة في اعداد الخلايا (خلايا النهابية) وبعد 200 ساعة أو دلايا (خلايا (خلايا التهابية) وبعد 200 ساعة أو دلايا (خلايا الماسية وبعد 201 ساعة وجود زيادة في اعداد الخلايا (خلايا (خلايا المهارية. إما اظهرت المجموعة الأولى بعد 48 ساعة وجود زيادة قليلة في اعداد الخلايا (خلايا الكاسية في الخلايا الغارية. إما المجموعة الثانية بعد 48 ساعة اظهر وجود زيادة الهاري في اعداد الخلايا الكاسية وبعد 201 ساعة وجد تنكس وجود زيادة في اعداد الخلايا المالكاسية في اعداد الخلايا التهابية) وبعد 202 ساعة الهر وجود زيادة في اعداد الخلايا الكاسية في الخلايا المفاوية. تستنتج الدا التمابية في اعداد الخلايا الكاسية في الخلايا اللمفارية. إما موجو في اعداد الخلايا اللمفاوية وبعد 202 ساعة اظهر وجود زيادة في اعداد الخلايا اللمفاوية وبعد 202 ساعة الفهر وجود زيادة في اعداد الخلايا المفاوية. تستبم وجود زيادة في اعداد الخلايا اللمفاوية. وما مالا ولايا رحص ووما ومدو وولا وووبي ووولا وعوري خ